

Retrospective Study

Magnetic resonance imaging and Crohn's disease endoscopic index of severity: Correlations and concordance

Nai-Yi Zhu, Xue-Song Zhao, Fei Miao

Nai-Yi Zhu, Xue-Song Zhao, Fei Miao, Department of Radiology, Ruijin Hospital, Shanghai Jiao Tong University School of Medicine, Shanghai 200025, China

ORCID number: Nai-Yi Zhu (0000-0002-2964-8500); Xue-Song Zhao (0000-0003-0414-5381); Fei Miao (0000-0003-4345-7580).

Author contributions: Zhu NY substantial contributions to conception and design of the study, acquisition of data, drafting the article or making critical revisions related to important intellectual content of the manuscript; Zhao XS analysis and interpretation of data; Miao F final approval of the version of the article to be published.

Institutional review board statement: This study was reviewed and approved by the Ethics Committee of the Ruijin Hospital, Shanghai Jiao Tong University School of Medicine.

Informed consent statement: Patients were not required to give informed consent to the study because the analysis used anonymous clinical data that were obtained after each patient agreed to treatment by written consent.

Conflict-of-interest statement: All authors declare that they have no conflicts of interest.

Data sharing statement: No additional data are available.

Open-Access: This article is an open-access article which was selected by an in-house editor and fully peer-reviewed by external reviewers. It is distributed in accordance with the Creative Commons Attribution Non Commercial (CC BY-NC 4.0) license, which permits others to distribute, remix, adapt, build upon this work non-commercially, and license their derivative works on different terms, provided the original work is properly cited and the use is non-commercial. See: <http://creativecommons.org/licenses/by-nc/4.0/>

Manuscript source: Unsolicited manuscript

Correspondence to: Fei Miao, MD, Doctor, Department of Radiology, Ruijin Hospital, Shanghai Jiao Tong University School of Medicine, 197 Ruijin 2nd Rd, Shanghai 200025, China. mfl11066@rjh.com.cn

Telephone: +86-21-64085875

Fax: +86-21-64085875

Received: January 19, 2018

Peer-review started: January 19, 2018

First decision: February 3, 2018

Revised: March 28, 2018

Accepted: April 26, 2018

Article in press: April 26, 2018

Published online: June 7, 2018

Abstract

AIM

To examine the correlation between magnetic resonance imaging (MRI) and endoscopic index of severity (CDEIS) in patients with Crohn's disease (CD).

METHODS

This was a retrospective study of 104 patients with CD that were treated at the Ruijin Hospital between March 2015 and May 2016. Among them, 61 patients with active CD were evaluated before/after treatment. MRI and endoscopy were performed within 7 d. CDEIS was evaluated. MRI parameters included MaRIA scores, total relative contrast enhancement (tRCE), arterial RCE (aRCE), portal RCE (pRCE), delay phase RCE (dRCE), and apparent diffusion coefficient. The correlation and concordance between multiple MRI findings and CDEIS changes before and after CD treatment were examined.

RESULTS

Among the 104 patients, 61 patients were classified as active CD and 43 patients as inactive CD. Gender, age, disease duration, and disease location were not significantly different between the two groups (all $P > 0.05$). CRP levels were higher in the active group than in the inactive group (25.12 ± 4.12 vs 5.14 ± 0.98 mg/L, $P < 0.001$). Before treatment, the correlations between

CDEIS and MaRIAs in all patients were $r = 0.772$ for tRCE, $r = 0.754$ for aRCE, $r = 0.738$ for pRCE, and $r = 0.712$ for dRCE (all MaRIAs, $P < 0.001$), followed by MRI single indexes. Among the active CD patients, 44 cases were remitted to inactive CD after treatment. The correlations between CDEIS and MaRIAs were $r = 0.712$ for aRCE, $r = 0.705$ for tRCE, $r = 0.685$ for pRCE, and $r = 0.634$ for dRCE (all MaRIAs, $P < 0.001$).

CONCLUSION

Arterial MaRIA should be an indicator for CD follow-up and dynamic assessment. CD treatment assessment was not completely concordant between CDEIS and MRI.

Key words: Magnetic resonance imaging; Bowel; Crohn's disease; Crohn's disease endoscopic index of severity; Concordance

© **The Author(s) 2018.** Published by Baishideng Publishing Group Inc. All rights reserved.

Core tip: Magnetic resonance imaging (MRI) is accurate in evaluating Crohn's disease (CD) activity and treatment efficacy, but endoscopy (CD endoscopic index of severity) is still the first choice. There are few available data about the concordance between MRI and endoscopy findings before and after treatment. This study provides evidence that MRI indicators are the most sensitive when the disease progresses.

Zhu NY, Zhao XS, Miao F. Magnetic resonance imaging and Crohn's disease endoscopic index of severity: Correlations and concordance. *World J Gastroenterol* 2018; 24(21): 2279-2290 Available from: URL: <http://www.wjgnet.com/1007-9327/full/v24/i21/2279.htm> DOI: <http://dx.doi.org/10.3748/wjg.v24.i21.2279>

INTRODUCTION

Crohn's disease (CD) is an inflammatory bowel disease that may involve the entire gastrointestinal tract^[1]. The morbidity of CD has increased in recent years^[2]. CD is characterized by segmental and transmural inflammation with nearly 70% involvement of the small bowel, particularly the terminal ileum^[3,4]. Since CD can easily recur, accurate and comprehensive evaluation and follow-up are essential to design an individualized treatment program^[5].

Magnetic resonance imaging (MRI) of bowels can not only display eventual lesions in the bowel mucosa and sub-mucosa, but also show mesenteric vessel changes and complications. MRI is an important method in the non-invasive diagnosis of CD^[6-10]. The Crohn's Disease Endoscopic Index of Severity (CDEIS)^[11] is calculated based on endoscopy findings and can only show mucosal ulcers and stenosis. It is generally used to assess CD activity and the accuracy of MRI indicators. Nevertheless,

there are few available data about the strength of the association between MRI and CDEIS for the evaluation of CD before and after treatment.

It is currently uncertain whether MRI abnormalities are concordant with changes in CDEIS and whether MRI is only a supplementary/accessory assessment method to endoscopy or could be substituted to endoscopy during follow-up. Of course, MRI is a non-invasive examination, improving the patients' quality of life and compliance to follow-up. Tielbeek *et al.*^[12] showed that MRI is fairly reproducible but had a moderate agreement with CDEIS; nevertheless, they did not examine the two examinations during follow-up or before/after treatment. Similar results were observed by Rimola *et al.*^[6,13], but again without follow-up or treatment efficacy assessment.

Therefore, the aim of the present study was to examine the correlation and concordance between multiple MRI findings and CDEIS changes before and after CD treatment. The results could improve our understanding of CD and provide non-invasive modalities for examining the efficacy of treatments.

MATERIALS AND METHODS

Study design and patients

This was a retrospective study of 104 patients with CD and treated at the Ruijin Hospital between March 2015 and May 2016. The project was approved by the ethics committee of the Ruijin Hospital. The need for individual consent was waived because of the retrospective nature of the study.

All patients diagnosed with CD during the study period were included. The exclusion criteria were: (1) Poor MR image quality that could not be used for diagnosis and measurements; or (2) incomplete clinical data. The diagnosis of CD was based on the criteria from the World Health Organization (WHO)^[14]. These criteria are: (1) Non-contiguous/segmental lesions visible by imaging, endoscopy, and/or the resected specimen; (2) manifesting as paving stones/longitudinal ulcer visible by imaging, endoscopy, and/or the resected specimen; (3) inflammatory lesions of the entire wall based on clinical manifestations and/or resected specimen showing abdominal masses, and stenosis visible by imaging and endoscopy; (4) histopathological manifestations of non-cheese-like granuloma; (5) cleft/fistula visible by imaging, endoscopy, and/or the resected specimen; and (6) anal lesions visible by clinical manifestations and/or biopsy/resected specimen. The diagnosis of CD is made in the presence of: (1) Criteria 1+2+3 and any one of 4, 5, or 6; or (2) criterion 4 and any two of 1, 2, or 3^[14].

Endoscopic and MRI examinations were performed within 7 days. The disease course ranged from 1 to 5 years in all patients.

A first MRI and endoscopy were performed in the 104 included patients. According to the CDEIS score^[11] before treatment, the patients were classified as active CD (CDEIS > 6) or inactive CD (CDEIS ≤ 6). A second

MRI and endoscopy were conducted in 61 active CD patients after 24-26 wk of medical therapy with glucocorticoids, infliximab (IFX), or adalimumab (ADA).

Endoscopic examination

Intestinal preparation was performed routinely the night before endoscopy. Double balloon enteroscopy was performed using an oral intubation depth of about 220 cm and a mean anal intubation depth of 120 cm. Colonoscopy was performed by pushing the endoscope from the anus to the distal ileum. All endoscopic examinations were performed by the same two gastroenterologists.

CDEIS

CDEIS was determined as previously reported^[11]: $CDEIS = (12 \times \text{the number of bowel segments with deep ulcers} + 6 \times \text{the number of bowel segments with superficial ulcers} + \text{affected bowel surfaces with no ulcer} + \text{ulcerated surface}) \div \text{the total number of affected segments} + 3 \times \text{the number of ulcerated stenosis} + 3 \times \text{the number of stenosis with no ulcer}$.

MRI

All patients were instructed to fast overnight prior to the MRI examination. The patients were requested to take polyethylene glycol electrolyte powder at 8 PM the day before MRI. Isotonic mannitol solution (2.5%; 2000 mL) was prepared by adding 250 mL of hyperosmotic mannitol solution (0.05 kg of mannitol, concentration of 20%) to 1750 mL of water. Each patient was given three to four 500-mL glasses of isotonic mannitol solution (total, 1500-2000 mL) to optimize the distention of the small bowel. Each glass was given within 10 min. The first glass was given at 40-45 min before MRI. All patients completed bowel preparation before MRI.

All MRI examinations were performed using a 1.5 T MRI unit (GE Signa, HDxt, GE Healthcare, Waukesha, WI, United States). Patients were placed in the supine position with an abdomen coil. MRI was performed with the following sequences: (1) Transverse fast imaging employing steady-state acquisition (FIESTA): Echo time/repetition time (TE/TR) 1.34/3.559 ms, slice thick/gap 5/1 mm, flip angle 55, bandwidth 125, number of excitation (NEX) 1.0, frequency (Freq) 224, field of view (FOV) 40 × 40 cm; (2) coronal T2 Weight Single-Shot Fast Spin Echo (T2WSSFSE): TE/TR 74.56/1800 ms, slice thick/gap 5/1 mm, bandwidth 31.25, Freq 288, FOV 40 cm × 40 cm; (3) coronal FIESTA: TE/TR 1.364/3.285 ms, slice thick/gap 5/1 mm, flip angle 55, bandwidth 125; (4) transverse diffusion weight imaging (DWI): b values were 0, 600 s/mm², TE/TR 67.5/1800 ms, slice thick/gap 5/1 mm, Freq 128, NEX 2.0; and (5) coronal Liver Acquisition with Volume Acceleration (LAVA) dynamic enhanced scan: TE/TR 1.452/3.12 ms, slice thickness/gap 4-4.4/1 mm, flip angle 12, bandwidth 125, Freq 288, FOV 40 cm × 40 cm; contrast agent, Magnevist 0.2 mL/kg, injection rate of 2 mL/s, enhanced scan point of 20, 50, and 90 s after

contrast agent injection.

All MR images were independently reviewed by two experienced gastrointestinal radiologists who were blinded to the CDEIS results. Since the CDEIS represents the worst segment seen during endoscopy, the radiologists selected the worst segment on MRI for analysis. In the present study, each lesion observed during MRI could be matched to the endoscopy findings.

T2WI can show the intestinal wall thickening, serosal edema (T2WI high signal), and mucosal defects suggesting ulcers^[6-11,15]. For each individual, bowel thickness was measured using the T2WI sequence. Wall edema^[6-11,15] (hyperintensity on T2WI of bowel wall relative to the signal of the psoas muscle), ulcer in mucosa^[6] (deep depression in the mucosal surface of a thickened segment), and reactive lymph nodes (enlarged > 1 cm) were observed in T2WI. LAVA dynamic enhanced sequence was used to evaluate^[4,16]: (1) Wall enhancement pattern: layer stratified enhancement or non-layer stratified enhancement; (2) changes in morphology including shortened mesenteric border, pseudodiverticulum, and stenosis; and (3) perienteric exudation, wall edema, ulcer in mucosa, reactive lymph nodes, perienteric exudation, morphological changes, and layer stratified enhancement, each defined as present or absent.

For patients in the active phase, regions of interest (ROIs) of < 0.5-cm² were placed on the mucous layer of the lesion segment. In active CD, the mucous layer can be seen clearly due to edema in the sub-mucous layer. For inactive CD, the ROI was placed on the whole bowel wall since the mucous and sub-mucous layers cannot be differentiated. According to a study by Semelka *et al.*^[17], quantitative measurement of ROIs of wall signal intensity (WSI) was conducted before and after intravenous contrast administration. Relative contrast enhancement (RCE) was calculated according to: $RCE = (WSI_{\text{post-enhancement}} - WSI_{\text{pre-enhancement}}) / (WSI_{\text{pre-enhancement}} \times 100 \times SD_{\text{noise pre-enhancement}} / SD_{\text{noise post-enhancement}})$, where $SD_{\text{noise pre-enhancement}}$ is the average of three standard deviations (SDs) of the signal intensity measured outside of the body before enhancement, and $SD_{\text{noise post-enhancement}}$ presents the same noise after enhancement.

DWI can be used to measure the movement of water molecules in living bodies. In the presence of acute inflammation, the edema, exudation of intestinal wall tissue, and elevated inflammatory cytokine levels limit the movement of the water molecules in tissues and cells (*i.e.*, the diffusion is limited). Hence, the DWI signals increase while apparent diffusion coefficient (ADC) values decrease. Those values are reversed when inflammation improves^[6-11,15]. In DWI sequences, ROIs of ADC placed on the bowel wall of CD lesions were measured using the Functool Software, and the average values were obtained. A simplified Magnetic Resonance Index of Activity (MaRIA) was calculated for each segment using the formula $1.5 \times \text{wall thickness (mm)} + 0.02 \times RCE + 5 \times \text{edema} + 10 \times \text{ulceration}$.

Artery enhancement sequence on T1W1 shows the blood supply of the intestine. aRCE is the enhancement rate during arterial phase and represents the degree of blood supply. pRCE is the blood supply during the portal phase. dRCE is the blood supply during the period of delay. In the presence of acute inflammation, the enhancement rates of the various phases are elevated. If the peak value of the enhancement curve is delayed, the inflammation is likely to be improved or chronic^[6-11,15]. The average RCE (total RCE, tRCE; arterial phase RCE, aRCE; portal phase RCE, pRCE; delay phase RCE, dRCE) and ADC values of the lesions in each patient were obtained. Δ tRCE, Δ aRCE, Δ pRCE, Δ dRCE, Δ ADC, Δ MaRIA, Δ thickness, and Δ CDEIS were defined as Δ CDEIS = (indicators after treatment-indicators before treatment)/indicators before treatment.

If the lesions were improved after medical treatment of CD, the following MRI manifestations could be seen: (1) T2WI showed that the thickening of the intestinal wall was alleviated, edema was alleviated or had disappeared, and mucosal ulcers were healed; (2) dynamic T1W1 enhancement sequence showed that the enhancement of the lesion segment had weakened, and the intestinal wall was no longer stratified; (3) the exudation surrounding the intestines was reduced or had disappeared, and the enlarged lymph nodes surrounding the intestines had shrunk; and (4) DWI sequence showed that the signals of the diseased segment were reduced and ADC values were increased.

Statistical analysis

Statistical analysis was performed using SPSS 19.0 for Windows (IBM, Armonk, NY, United States). Categorical variables (intestinal wall edema, ulcer in mucosa, reactive lymph nodes, perienteric exudation, wall enhancement pattern, and morphological changes) were analyzed using the Spearman correlation. Continuous variables (bowel thickness, tRCE, aRCE, pRCE, dRCE, ADC values, MaRIA) were expressed as mean \pm standard deviation, and the Pearson correlation analysis was performed. Δ MRI indicators were analyzed with Δ CDEIS using the Pearson correlation. An inter-observer agreement evaluation between the two radiologists was performed using the kappa statistics. Two-sided *P*-values < 0.05 were considered statistically significant.

RESULTS

Characteristics of the patients

Table 1 presents the characteristics of the patients. Among the 104 patients, 61 patients (male/female, 36/25; mean age, 27.5 \pm 11.4 years) were classified as having active CD (CDEIS > 6) and 43 patients (male/female, 24/19; mean age, 24.4 \pm 8.0 years) as having inactive CD (CDEIS \leq 6). Gender, age, disease duration, and disease location were not significantly different between the two groups (all *P* > 0.05). C-reactive protein (CRP) levels were higher in the active group

than in the inactive group (*P* < 0.001).

MRI agreement

An inter-observer agreement evaluation between the two radiologists was performed using kappa statistics, which showed a high correlation (0.936) when considering all parameters. Therefore, the average results of the two radiologists were used for evaluation.

Before treatment

Table 1 presents the MRI findings before treatments. Higher proportions of patients in the active group showed edema, mucosal ulcer, enhancement pattern, morphological changes, and perienteric exudation than in the inactive group (all *P* < 0.05).

On MRI and compared with the inactive group, the active group showed lower ADC (*P* = 0.001) and higher thickness, tRCE, aRCE, pRCE, dRCE, and MaRIA (all *P* < 0.05). At endoscopy, the active group showed higher CDEIS scores than the inactive group (*P* = 0.001) (Table 1).

MRI quantitative parameters (ADC value, bowel thickness, tRCE, aRCE, pRCE, dRCE, and MaRIA scores) were significantly correlated with CDEIS. The highest correlation was found between MaRIA and CDEIS with coefficients of *r* = 0.772 for tRCE, *r* = 0.754 for aRCE, *r* = 0.738 for pRCE, and *r* = 0.712 for dRCE, followed by tRCE, aRCE, pRCE, dRCE, bowel thickness, and ADC value (*r* = 0.661, 0.634, 0.518, 0.507, 0.356, and -0.276, respectively) (Table 1).

In the active CD group, CDEIS was significantly correlated with MaRIAs, tRCE, aRCE, pRCE, dRCE, bowel thickness, and ADC, with coefficients of *r* = 0.789, 0.767, 0.745, 0.718, 0.726, 0.548, 0.54, 0.459, 0.311, and -0.207, respectively (Table 2). On the other hand, in the inactive CD group, MaRIA (for tRCE), and tRCE were positively correlated with CDEIS (*r* = 0.746 and 0.718, respectively) (Table 2, and Figures 1 and 2).

After treatment

All 61 patients in the active group underwent MRI and endoscopy examinations after medical treatment. The correlation coefficients between CDEIS and MaRIAs were *r* = 0.771 for MaRIA of aRCE, *r* = 0.755 for MaRIA of dRCE, *r* = 0.740 for MaRIA of pRCE, and *r* = 0.736 for MaRIA of tRCE, which were all higher than that between CDEIS and single MRI parameters. Among single MRI indicators, the highest correlation was found for aRCE. The same correlation order was found between Δ MaRIAs and Δ CDEIS as that between MaRIAs and CDEIS. For single Δ MRI indicators, the correlation was in the order of Δ aRCE > Δ ADC > Δ pRCE > Δ dRCE > Δ tRCE, with *r* = 0.593, -0.545, 0.529, 0.512, and 0.467, respectively (Table 3). No correlation was observed between CDEIS and bowel thickness (Table 3).

After treatment, 17 of the 61 patients remained with active CD. Table 4 presents the characteristics of these patients. Gender, age, disease duration, disease

Table 1 Characteristics of the patients before treatments

	All <i>n</i> = 104	Active <i>n</i> = 61	Inactive <i>n</i> = 43	<i>P</i> value
Gender (M/F)	59/45	36/25	23/20	0.230
Age	31.37 ± 9.56	27.5 ± 11.4	34.44 ± 5.37	0.650
Disease duration	3.5	3.9	3.3	0.550
Disease location				
Rectum	0	0	0	
Sigmoid/left colon	4	2	2	
Transverse colon	14	7	7	
Right colon	16	10	6	
Ileum	70	42	28	
Treatment regimen				
Glucocorticoid	23	23	0	
IFX	18	18	0	
ADA	20	20	0	
Edema	61	61	0	< 0.001
Reactive lymph nodes	25	16	9	0.311
Mucosal ulcer	49	38	11	< 0.001
Enhancement pattern	61	61	0	0.006
Morphological changes	31	12	19	0.023
Perienteric exudation	38	38	0	< 0.001
CRP (mg/L)	18.34 ± 8.45	25.12 ± 4.12	5.14 ± 0.98	< 0.001
ADC (mm ² /s)	1.87 ± 0.471	1.598 ± 0.383	1.949 ± 0.431	0.001
Thickness (mm)	7.89 ± 3.23	9.23 ± 3.36	6.75 ± 2.49	0.001
tRCE (%)	78.34 ± 45.34	92.153 ± 101.34	40.592 ± 11.019	0.017
aRCE (%)	124.45 ± 61.11	181.46 ± 97.80	92.63 ± 45.48	< 0.001
pRCE (%)	254.21 ± 198.22	321.90 ± 231.03	201.32 ± 124.66	0.020
dRCE (%)	377.15 ± 223.21	466.18 ± 260.08	271.91 ± 209.66	0.002
MaRIA				
tRCE	20.37 ± 3.42	26.18 ± 5.02	6.44 ± 1.03	< 0.001
aRCE	18.88 ± 4.11	28.40 ± 4.84	6.43 ± 2.74	< 0.001
pRCE	26.32 ± 2.89	35.09 ± 4.64	6.94 ± 2.58	< 0.001
dRCE	19.26 ± 3.21	36.81 ± 5.11	7.25 ± 2.32	0.001
CDEIS	8.15 ± 4.03	10.57 ± 3.02	3.46 ± 1.23	0.001

IFX: Infliximab; ADA: Adalimumab; CRP: C-reactive protein; ADC: Apparent diffusion coefficient; tRCE: Total relative contrast enhancement; aRCE: Arterial relative contrast enhancement; pRCE: Portal phase relative contrast enhancement; dRCE: Delay phase relative contrast enhancement; MaRIA: Magnetic resonance index of activity; CDEIS: Crohn's disease endoscopic index of severity.

Table 2 Correlations between magnetic resonance indicators and Crohn's disease endoscopic index of severity before treatment in the two groups

	All <i>n</i> = 104		Active group <i>n</i> = 61		Inactive group <i>n</i> = 43	
	<i>r</i>	<i>P</i> value	<i>r</i>	<i>P</i> value	<i>r</i>	<i>P</i> value
ADC	-0.276	0.012	-0.207	0.016	-0.202	0.356
Thickness	0.356	0.001	0.311	0.002	0.952	0.013
tRCE	0.661	< 0.001	0.726	< 0.001	0.718	< 0.001
aRCE	0.634	< 0.001	0.548	< 0.001	0.238	0.274
pRCE	0.519	< 0.001	0.540	< 0.001	0.921	0.022
dRCE	0.507	< 0.001	0.459	< 0.001	0.022	0.920
MaRIA						
tRCE	0.772	< 0.001	0.789	< 0.001	0.746	< 0.001
aRCE	0.754	< 0.001	0.767	< 0.001	0.334	0.288
pRCE	0.738	< 0.001	0.745	< 0.001	0.230	0.471
dRCE	0.712	< 0.001	0.718	< 0.001	0.280	0.378
CDEIS	8.15 ± 4.03		10.57 ± 3.02		3.46 ± 1.23	

ADC: Apparent diffusion coefficient; tRCE: Total relative contrast enhancement; aRCE: Arterial relative contrast enhancement; pRCE: Portal phase relative contrast enhancement; dRCE: Delay phase relative contrast enhancement; MaRIA: Magnetic resonance index of activity; CDEIS: Crohn's disease endoscopic index of severity.

location, and CRP levels were similar between the two groups. The inactive group showed better clinical and MRI performances than the active group after treatments (all *P* < 0.05). In those 17 patients, no statistical correlation was found between endoscopy

score and MRI indicators. The remaining 44 patients remitted into inactive CD. The correlations between CDEIS and MRI parameters in these 44 cases were in the order of MaRIA for aRCE > MaRIA for tRCE > MaRIA for pRCE > MaRIA for dRCE > aRCE > ADC

Table 3 Correlations between magnetic resonance imaging indicators and Crohn's disease endoscopic index of severity in the 61 active Crohn's disease patients after treatment

	CDEIS			ΔCDEIS	
	<i>r</i>	<i>P</i> value		<i>r</i>	<i>P</i> value
ADC	-0.467	< 0.001	ΔADC	-0.545	0.001
Thickness	0.242	0.201	Δthickness	0.407	0.148
tRCE	0.548	0.002	ΔtRCE	0.467	0.018
aRCE	0.619	< 0.001	ΔaRCE	0.593	0.002
pRCE	0.493	0.008	ΔpRCE	0.529	0.004
dRCE	0.490	0.015	ΔdRCE	0.512	0.003
MaRIA			ΔMaRIA		
tRCE	0.736	< 0.001	tRCE	0.724	< 0.001
aRCE	0.771	< 0.001	aRCE	0.781	< 0.001
pRCE	0.740	< 0.001	pRCE	0.724	< 0.001
dRCE	0.755	< 0.001	dRCE	0.760	< 0.001

ADC: Apparent diffusion coefficient; tRCE: Total relative contrast enhancement; aRCE: Arterial relative contrast enhancement; pRCE: Portal phase relative contrast enhancement; dRCE: Delay phase relative contrast enhancement; MaRIA: Magnetic resonance index of activity; CDEIS: Crohn's disease endoscopic index of severity.

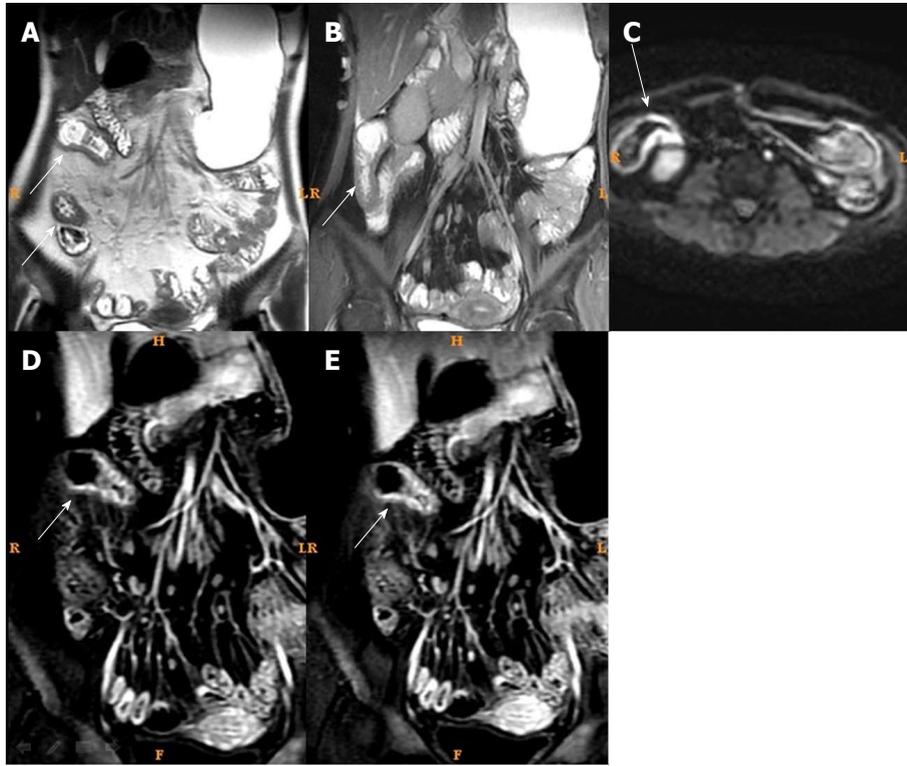

Figure 1 Magnetic resonance imaging of a typical case of active Crohn's disease before treatment. Female, 32 years of age, active Crohn's disease. A: T2WI showed intestinal wall thickening and submucosal edema in the distal ileum; B: Fast imaging employing steady-state acquisition showed intestinal wall thickening and submucosal edema in the distal ileum; C: Diffusion weight imaging showed marked high intensity; D and E: Dynamic enhancement showed obvious layer stratified enhancement.

value > tRCE > pRCE > dRCE, with *r* = 0,712, 0.705, 0.685, 0.634, 0.697, -0.516, 0.420, 0.350, and 0.341, respectively (Table 5).

Among MRI qualitative indicators, statistical analysis could not be done for mucosal ulcer because of its low frequency (16/61). Edema in the submucosa and perienteric exudation were decreased (61/61 and 18/18) after treatment. In addition, the enhancement pattern of the bowel wall in inactive CD patients changed to non-stratified enhancement (44/61), whereas it remained

stratified enhancement in active CD patients (17/61) (Figures 3 and 4).

DISCUSSION

MRI is fairly reproducible but shows only a moderate agreement with CDEIS^[6,12,13]. Furthermore, the concordance of the two examinations during follow-up or before/after treatment remains uncertain. Therefore, this study aimed to examine the correlation and concordance



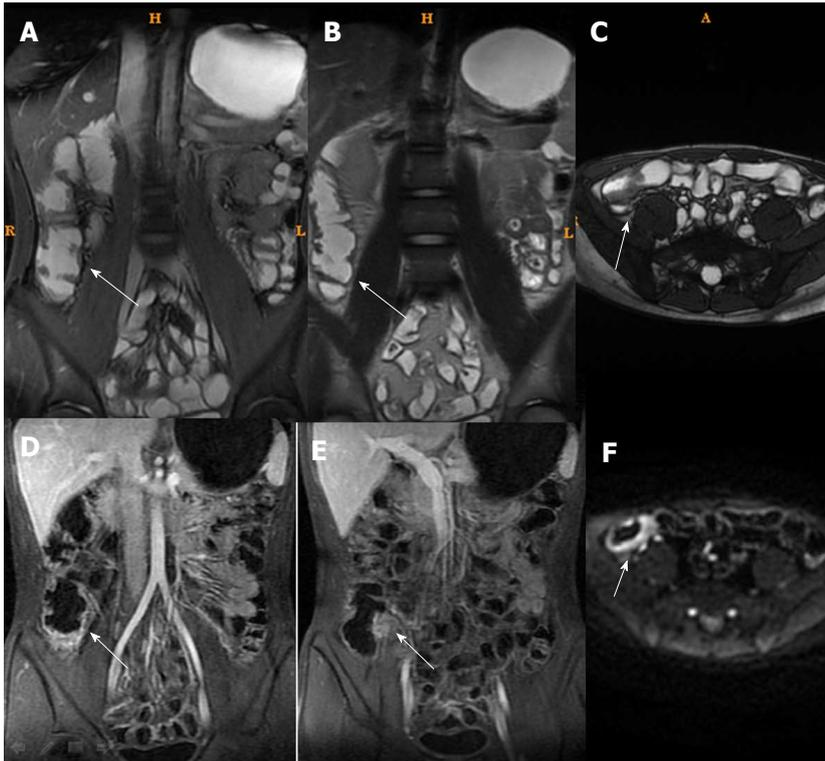

Figure 2 Magnetic resonance imaging of a typical case of active Crohn's disease after treatment (same patient as in Figure 1). She remained in the active Crohn's disease group after treatment. A: T2WI showed intestinal wall thickened and submucosal edema decrease in the distal ileum; B: Fast imaging employing steady-state acquisition showed intestinal wall thickened and submucosal edema decrease in the distal ileum; C: Diffusion weight imaging showed less high intensity; D and E: Dynamic enhancement showed layer stratified enhancement.

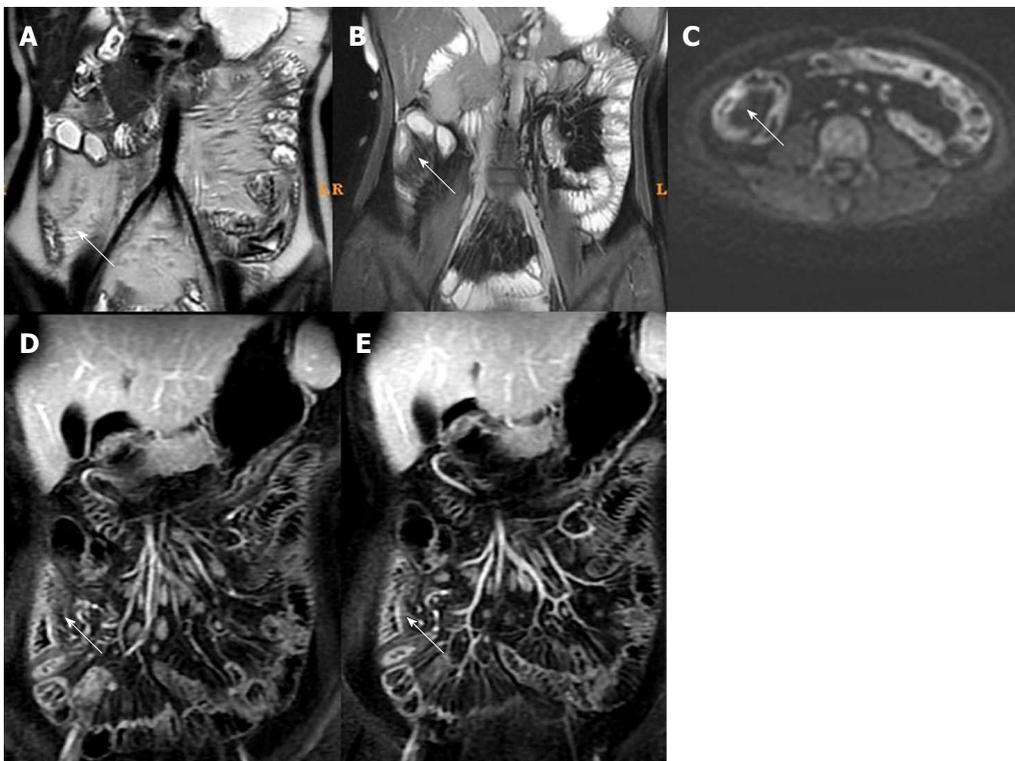

Figure 3 Magnetic resonance imaging of a typical case of active Crohn's disease before treatment. Male, 25 years of age, active Crohn's disease. A: Fast imaging employing steady-state acquisition showed intestinal wall thickening and submucosal edema in the ascending colon; B and C: T2WI showed intestinal wall thickening and submucosal edema in the ascending colon; D and E: Dynamic enhancement showed obvious enhancement; F: Diffusion weight imaging showed marked high intensity.

Table 4 Subgroups in the active Crohn's disease patients according to disease activity after treatments

	Remained active (n = 17)		Improved to inactive (n = 44)		P value
	Pre-treatment	Post-treatment	Pre-treatment	Post-treatment	
Gender (M/F)	10/7		26/18		0.332
Age	30.4 ± 5.5		26.7 ± 10.1		0.563
Disease duration	1-5		1-5		
Disease location					0.916
Sigmoid/left colon	1		1		
Transverse colon	3		4		
Right colon	4		6		
Ileum	14		28		
Treatment regimen					0.292
Glucocorticoids	8		15		
Infliximab	6		12		
Adalimumab	3		17		
CRP	28.01 ± 5.22		20.91 ± 5.45		0.054
CDEIS	12.23 ± 5.12	10.47 ± 3.43	10.12 ± 2.11	3.11 ± 0.21	0.001
CRP	28.01 ± 5.215	15.12 ± 4.32	20.91 ± 5.45	5.84 ± 0.743	0.002
ADC	1.52 ± 0.12	1.44 ± 0.34	1.59 ± 0.17	1.73 ± 0.2	0.001
Thickness	9.12 ± 1.21	7.66 ± 1.41	8.2 ± 2.22	5.42 ± 1.32	0.012
tRCE	89.14 ± 13.33	69.49 ± 12.11	82.11 ± 12.47	45.32 ± 4.53	0.021
aRCE	179.03 ± 20.66	166.16 ± 22.44	181.14 ± 34.1	89.76 ± 12.71	0.001
pRCE	330.02 ± 67.12	285.27 ± 57.71	301.32 ± 54.12	199.23 ± 23.2	0.001
dRCE	453.29 ± 54.05	385.5 ± 45.32	440.18 ± 33.09	257.22 ± 44.13	0.001
MaRIA					
tREC	35.17 ± 5.66	30.12 ± 3.12	26.56 ± 2.90	6.23 ± 1.11	< 0.001
aRCE	28.22 ± 6.76	19.12 ± 4.09	29.47 ± 5.22	6.48 ± 1.38	< 0.001
pRCE	37.79 ± 5.59	29.21 ± 4.21	36.28 ± 4.72	7.11 ± 1.74	< 0.001
dRCE	36.09 ± 8.12	25.2 ± 5.77	27.08 ± 5.79	7.22 ± 1.59	< 0.001
ESR	24.186 ± 3.210	18.28 ± 3.38	21.49 ± 3.33	3.184 ± 0.568	< 0.001

CRP: C-reactive protein; ADC: Apparent diffusion coefficient; tRCE: Total relative contrast enhancement; aRCE: Arterial relative contrast enhancement; pRCE: Portal phase relative contrast enhancement; dRCE: Delay phase relative contrast enhancement; MaRIA: Magnetic resonance index of activity; CDEIS: Crohn's disease endoscopic index of severity; ESR: Erythrocyte sedimentation rate.

Table 5 Correlations between magnetic resonance indicators and Crohn's disease endoscopic index of severity in the active group according to disease activity after treatment

	Remained active n = 17		Improved to inactive n = 44	
	r	P value	r	P value
ADC	-0.219	0.518	-0.516	0.002
Thickness	0.105	0.758	0.170	0.568
tRCE	0.356	0.203	0.420	0.005
aRCE	0.376	0.255	0.697	0.002
pRCE	0.305	0.113	0.350	0.010
dRCE	0.381	0.134	0.341	0.015
MaRIA				
tRCE	0.268	0.400	0.705	< 0.001
aRCE	0.268	0.399	0.712	< 0.001
pRCE	0.306	0.334	0.685	< 0.001
dRCE	0.309	0.329	0.634	< 0.001

ADC: Apparent diffusion coefficient; tRCE: Total relative contrast enhancement; aRCE: Arterial relative contrast enhancement; pRCE: Portal phase relative contrast enhancement; dRCE: Delay phase relative contrast enhancement; MaRIA: Magnetic resonance index of activity.

among multiple MRI findings and CDEIS changes before and after CD treatment. The results strongly suggest that MRI artery phase-enhanced indexes were the most sensitive indicators, especially arterial MaRIA, for CD follow-up and dynamic assessment of the therapeutic effects. CD treatment assessment was not completely concordant between CDEIS and MRI.

The clinical course of CD usually presents an acute-remission-recurrence cycle. Therefore, regular monitoring and

follow-up are needed. The assessment methods for the diagnosis and follow-up include clinical manifestations, endoscopy, histopathology, computed tomography (CT), and MRI^[18]. In clinical practice, there is often a low correlation between clinical symptoms and bowel inflammatory activity. Clinical symptoms may be unrelated to endoscopy and imaging findings^[19,20]. Endoscopy and histopathology exams are the first choice for the diagnosis of CD^[1,18]. Nevertheless, these approaches are invasive

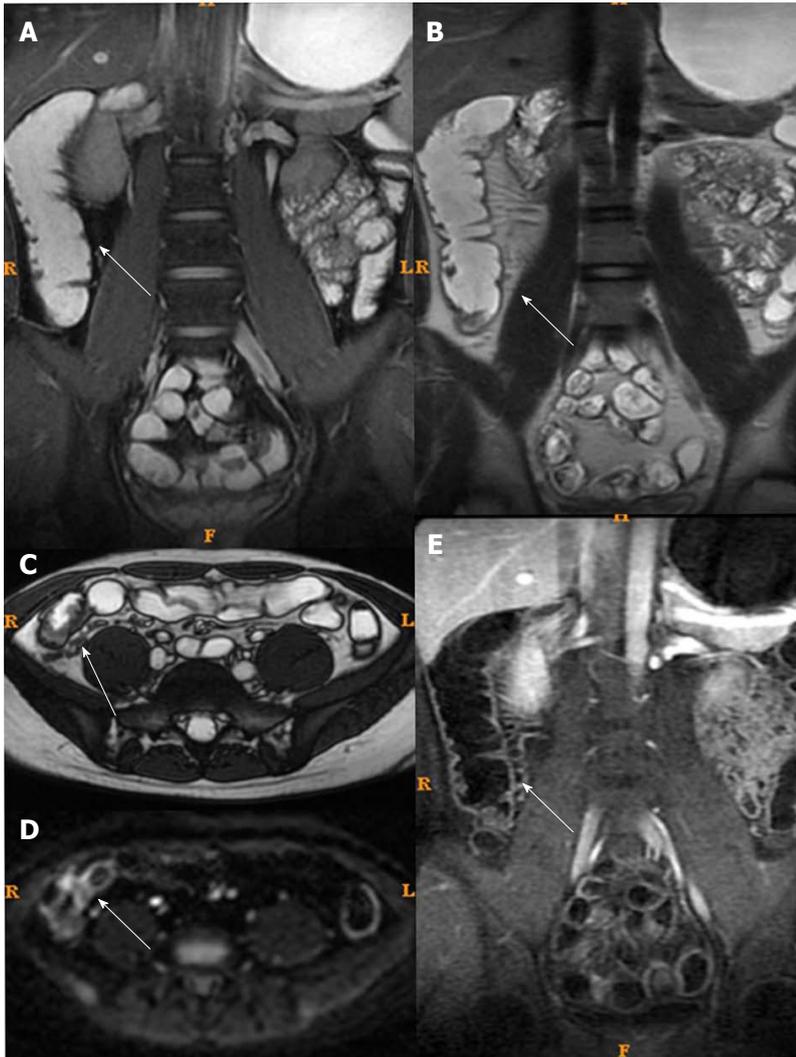

Figure 4 Magnetic resonance imaging of a typical case of active Crohn's disease after treatment (same patient as in Figure 3). The patient was in remission (inactive Crohn's disease) after treatment. A: Fast imaging employing steady-state acquisition showed decreased intestinal wall thickening and no submucosal edema; B and C: T2WI showed decreased intestinal wall thickening and no submucosal edema; D: Diffusion weight imaging showed less high intensity; E: Enhancement showed less enhancement.

and ill-suited for regular monitoring and follow-up. Therefore, MRI is probably one of the most appropriate methods for the long-term evaluation and monitoring of CD.

An early study on the efficacy of CD treatment was reported using MRI enhanced index and bowel thickness^[21]. Other MRI evaluations, such as mucosal ulcer and ADC value, were used in recent studies^[22]. Some studies^[23-27] focused on the accuracy of MRI indicators for the evaluation of CD and the response to medical therapy. One study reported that changes in CD clinical activity were significantly correlated with changes in MRI activity score^[28]. Bowel wall thickening, mesenteric lymphadenopathy, and fat wrapping with vascular proliferation were the MRI parameters that changed significantly after induction and maintenance treatment in responders^[28]. The changes in MRI activity score were mostly pronounced during the first 3 months of treatment compared with long-term treatments (weeks 52-54)^[28]. In the present study, both MRI scores

(MaRIA) and single MRI indicators (ADC, tRCE, aRCE, pRCE, dRCE, and bowel thickness) were evaluated. After treatment, MaRIA scores, ADC, tRCE, aRCE, pRCE, dRCE, Δ ADC, Δ tRCE, Δ aRCE, Δ pRCE, and Δ dRCE remained correlated with CDEIS, but bowel thickness was not, possibly because CD is a chronic and recurrent disease. Both edema and chronic fibrosis can be found in thickened bowel segment. After effective medical therapy, inflammation may be improved and edema may have regressed, but fibrous adipose tissue hyperplasia may be present or become more serious. This may weaken the correlation between bowel thickness and CDEIS. Secondly, compared with other studies, the evaluation timing after treatment was different. Therefore, the decision when to make the MRI evaluation is still an issue. Various MRI assessment timings may produce different results in treatment effect. Thirdly, our sample size was limited. Nevertheless, a recent study supports the use of MaRIA for the evaluation of CD^[29].

In the present study, higher correlations were found

for MaRIA scores than that for single MRI indicators. Among them, the MaRIA score of aRCE showed the best correlation after treatment. Among single MRI indicators, the best correlation was found between aRCE and CDEIS. Possible reasons that MRI artery phase enhanced indexes were the most sensitive for efficacy assessment after CD treatment may be decreased blood supply to mucosal ulcer and improved inflammation.

Nevertheless, each correlation coefficient of enhanced indexes was decreased compared with those before treatment in 61 patients with CD. In general, MRI findings, as a treatment evaluation method, were not completely matched with CDEIS, especially after 24-26 wk of effective treatment. Grouped by treatment effect, good correlation between MRI and CDEIS results was found in active CD patients who experienced remission but not among those who remained with active CD after treatment. This finding may also reflect that time has an impact on the changes between MRI and CDEIS.

DWI has recently been shown to be an appropriate tool for the follow-up of CD^[30,31]. In the present study, the correlation between ADC values and CDEIS after treatment was increased compared with that before treatment, especially Δ ADC. Though ADC value was proved to be a reliable independent indicator for the evaluation of CD and with a similar value to that of enhancement indicators in previous studies^[9,22], the present study showed that it was more valuable and reliable to follow-up the change of ADC values for dynamic monitoring. It had a good value reflecting CD prognosis during periods rather than at specific time point of the disease.

Among qualitative indicators, because of strict requirement for bowel distension, no advantage was shown for MRI detecting mucosal ulcer compared with endoscopy. Other MRI indicators, such as edema, exudation, and enhancement pattern, were sensitive and matched the CDEIS changes before and after treatment. Because these are subjective indicators and may vary among observers, they seem to be less accurate and dependable indicators compared with RCE and ADC values. Nevertheless, a study showed that endoscopy and MRI were concordant, even without bowel preparation^[32]. Additional studies are warranted on this point.

The present study is not without limitations. The sample size was small and from a single center. In addition, the retrospective nature of the study prevented the study of parameters that were not routinely collected. Thirdly, all treated patients were grouped together, but different treatments might have different impact on MRI findings. Finally, MRI T2W1 and T1W1 dynamic enhancement sequences can show intestinal fistula but, in the present study, the frequency of fistula was low. Therefore, reliable statistical analyses could not be performed. Additional studies are necessary to improve upon these results.

In conclusion, MRI indicators were correlated with

CDEIS, but such correlation was decreased in patients with active CD that became inactive after treatment. CD treatment assessment was not completely concordant between CDEIS and MRI. MRI artery phase enhanced indexes seemed to be the most sensitive indicators, especially MaRIA score of aRCE. MaRIA scores were better than single MRI indicators for CD follow-up and dynamic assessment of therapeutic effects.

ARTICLE HIGHLIGHTS

Research background

Crohn's disease (CD) is an inflammatory bowel disease that may involve the entire gastrointestinal tract. CD easily recurs, and accurate and comprehensive evaluation and follow-up are essential to design an individualized treatment program. Crohn's Disease Endoscopic Index of Severity (CDEIS) is generally used to assess CD activity. However, it is currently uncertain whether MRI abnormalities are concordant with changes in CDEIS. In addition, whether MRI is only a supplementary/accessory assessment method to endoscopy or could substitute endoscopy during follow-up remains unclear.

Research motivation

The clinical symptoms of CD may be unrelated to endoscopy and imaging findings. Endoscopy and histopathology are the first methods of choice for the diagnosis of CD. Nevertheless, these approaches are invasive and ill-suited for regular monitoring and follow-up. Therefore, MRI is probably one of the most appropriate methods for long-term evaluation and monitoring of CD.

Research objectives

We hypothesized that CDEIS changes correlated with MaRIA scores as well as individual MRI parameters before and after CD treatment. The present study aimed to help us to understand the pathological changes of CD and provide non-invasive modalities for examining therapeutic effects.

Research methods

One hundred and four patients with CD were analyzed retrospectively. Among them, 61 and 43 patients were considered to have active CD (CDEIS > 6) and inactive CD (CDEIS ≤ 6), respectively. MaRIA scores as well as individual MRI parameters, including total relative contrast enhancement (tRCE), arterial RCE (aRCE), portal RCE (pRCE), delay phase RCE (dRCE), and apparent diffusion coefficient (ADC), were evaluated. Correlation and concordance between multiple MRI findings and CDEIS were examined.

Research results

In the present study, we found that CDEIS had correlations with MaRIAs at baseline in all patients, including tRCE, aRCE, pRCE, dRCE (all MaRIAs, $P < 0.001$), followed by single MRI indexes. Among the 61 active CD patients, 44 cases were remitted to inactive CD after treatment. In the 44 patients who achieved remission, correlations between CDEIS and all MaRIAs remained after treatment. However, the values of the correlation coefficient (r) were decreased. The most significant correlations were found between MaRIAs for aRCE and CDEIS.

Research conclusions

MRI indicators had correlations with CDEIS in patients with active CD before treatment. However the correlations were decreased in patients with active CD that became inactive after treatment. The assessment was not completely concordant between CDEIS and MRI in patient with CD before and after treatment. The MaRIA score of aRCE seemed to be an important indicator. For dynamic assessment of therapeutic effects, MaRIA scores were better than single MRI indicators.

Research perspectives

Endoscopic results were not completely consistent with MR data among CD patients. The most sensitive indicators in evaluating efficacy by MR

were relevant indicators during the MR enhanced arterial phase. The most appropriate timing for performing MR evaluation and monitoring disease conditions after treatment of CD should be explored in the future.

REFERENCES

- Lichtenstein GR**, Hanauer SB, Sandborn WJ; Practice Parameters Committee of American College of Gastroenterology. Management of Crohn's disease in adults. *Am J Gastroenterol* 2009; **104**: 465-83; quiz 464, 484 [PMID: 19174807 DOI: 10.1038/ajg.2008.168]
- Cosnes J**, Gower-Rousseau C, Seksik P, Cortot A. Epidemiology and natural history of inflammatory bowel diseases. *Gastroenterology* 2011; **140**: 1785-1794 [PMID: 21530745 DOI: 10.1053/j.gastro.2011.01.055]
- Zheng JJ**, Zhu XS, Huangfu Z, Shi XH, Guo ZR. Prevalence and incidence rates of Crohn's disease in mainland China: a meta-analysis of 55 years of research. *J Dig Dis* 2010; **11**: 161-166 [PMID: 20579219 DOI: 10.1111/j.1751-2980.2010.00431.x]
- Tolan DJ**, Greenhalgh R, Zealley IA, Halligan S, Taylor SA. MR enterographic manifestations of small bowel Crohn disease. *Radiographics* 2010; **30**: 367-384 [PMID: 20228323 DOI: 10.1148/rg.302095028]
- Ippolito D**, Invernizzi F, Galimberti S, Panelli MR, Sironi S. MR enterography with polyethylene glycol as oral contrast medium in the follow-up of patients with Crohn disease: comparison with CT enterography. *Abdom Imaging* 2010; **35**: 563-570 [PMID: 19582502 DOI: 10.1007/s00261-009-9557-0]
- Rimola J**, Ordás I, Rodríguez S, García-Bosch O, Aceituno M, Llach J, Ayuso C, Ricart E, Panés J. Magnetic resonance imaging for evaluation of Crohn's disease: validation of parameters of severity and quantitative index of activity. *Inflamm Bowel Dis* 2011; **17**: 1759-1768 [PMID: 21744431 DOI: 10.1002/ibd.21551]
- Macarini L**, Stoppino LP, Centola A, Muscarella S, Fortunato F, Coppolino F, Della Valle N, Ierardi V, Milillo P, Vinci R. Assessment of activity of Crohn's disease of the ileum and large bowel: proposal for a new multiparameter MR enterography score. *Radiol Med* 2013; **118**: 181-195 [PMID: 22744346 DOI: 10.1007/s11547-012-0841-7]
- Takenaka K**, Ohtsuka K, Kitazume Y, Nagahori M, Fujii T, Saito E, Naganuma M, Araki A, Watanabe M. Comparison of magnetic resonance and balloon enteroscopic examination of the small intestine in patients with Crohn's disease. *Gastroenterology* 2014; **147**: 334-342. e3 [PMID: 24732015 DOI: 10.1053/j.gastro.2014.04.008]
- Tielbeek JA**, Ziech ML, Li Z, Lavini C, Bipat S, Bemelman WA, Roelofs JJ, Ponsioen CY, Vos FM, Stoker J. Evaluation of conventional, dynamic contrast enhanced and diffusion weighted MRI for quantitative Crohn's disease assessment with histopathology of surgical specimens. *Eur Radiol* 2014; **24**: 619-629 [PMID: 24037299 DOI: 10.1007/s00330-013-3015-7]
- Feng Q**, Ma Z, Zhang S, Wu J. Usefulness of diffusion tensor imaging for the differentiation between low-fat angiomyolipoma and clear cell carcinoma of the kidney. *Springerplus* 2016; **5**: 12 [PMID: 26759751 DOI: 10.1186/s40064-015-1627-x]
- Mary JY**, Modigliani R. Development and validation of an endoscopic index of the severity for Crohn's disease: a prospective multicentre study. Groupe d'Etudes Thérapeutiques des Affections Inflammatoires du Tube Digestif (GETAID). *Gut* 1989; **30**: 983-989 [PMID: 2668130]
- Tielbeek JA**, Makanyanga JC, Bipat S, Pendsé DA, Nio CY, Vos FM, Taylor SA, Stoker J. Grading Crohn disease activity with MRI: interobserver variability of MRI features, MRI scoring of severity, and correlation with Crohn disease endoscopic index of severity. *AJR Am J Roentgenol* 2013; **201**: 1220-1228 [PMID: 24261360 DOI: 10.2214/AJR.12.10341]
- Rimola J**, Rodriguez S, García-Bosch O, Ordás I, Ayala E, Aceituno M, Pellisé M, Ayuso C, Ricart E, Donoso L, Panés J. Magnetic resonance for assessment of disease activity and severity in ileocolonic Crohn's disease. *Gut* 2009; **58**: 1113-1120 [PMID: 19136510 DOI: 10.1136/gut.2008.167957]
- Bernstein CN**, Fried M, Krabshuis JH, Cohen H, Eliakim R, Fedail S, Geary R, Goh KL, Hamid S, Khan AG, LeMair AW, Malfertheiner, Ouyang Q, Rey JF, Sood A, Steinwurz F, Thomsen OO, Thomson A, Watermeyer G. World Gastroenterology Organization Practice Guidelines for the diagnosis and management of IBD in 2010. *Inflamm Bowel Dis* 2010; **16**: 112-124 [PMID: 19653289 DOI: 10.1002/ibd.21048]
- Punwani S**, Rodriguez-Justo M, Bainbridge A, Greenhalgh R, De Vita E, Bloom S, Cohen R, Windsor A, Obichere A, Hansmann A, Novelli M, Halligan S, Taylor SA. Mural inflammation in Crohn disease: location-matched histologic validation of MR imaging features. *Radiology* 2009; **252**: 712-720 [PMID: 19635832 DOI: 10.1148/radiol.2523082167]
- Rodríguez P**, Mendez R, Matute F, Hernandez P, Mendoza JL. Imaging Crohn disease: MR enterography. *J Comput Assist Tomogr* 2014; **38**: 219-227 [PMID: 24625614 DOI: 10.1097/RCT.0000000000000020]
- Semelka RC**, Shoenut JP, Silverman R, Kroeker MA, Yaffe CS, Micflikier AB. Bowel disease: prospective comparison of CT and 1.5-T pre- and postcontrast MR imaging with T1-weighted fat-suppressed and breath-hold FLASH sequences. *J Magn Reson Imaging* 1991; **1**: 625-632 [PMID: 1823167]
- Nikolaus S**, Schreiber S. Diagnostics of inflammatory bowel disease. *Gastroenterology* 2007; **133**: 1670-1689 [PMID: 17983810 DOI: 10.1053/j.gastro.2007.09.001]
- Rogler G**, Vavricka S, Schoepfer A, Lakatos PL. Mucosal healing and deep remission: what does it mean? *World J Gastroenterol* 2013; **19**: 7552-7560 [PMID: 24282345 DOI: 10.3748/wjg.v19.i43.7552]
- Pineton de Chambrun G**, Peyrin-Biroulet L, Lémann M, Colombel JF. Clinical implications of mucosal healing for the management of IBD. *Nat Rev Gastroenterol Hepatol* 2010; **7**: 15-29 [PMID: 19949430 DOI: 10.1038/nrgastro.2009.203]
- Madsen SM**, Thomsen HS, Schlichting P, Dorph S, Munkholm P. Evaluation of treatment response in active Crohn's disease by low-field magnetic resonance imaging. *Abdom Imaging* 1999; **24**: 232-239 [PMID: 10227885]
- Bhatnagar G**, Dikaos N, Prezzi D, Vega R, Halligan S, Taylor SA. Changes in dynamic contrast-enhanced pharmacokinetic and diffusion-weighted imaging parameters reflect response to anti-TNF therapy in Crohn's disease. *Br J Radiol* 2015; **88**: 20150547 [PMID: 26402217 DOI: 10.1259/bjr.20150547]
- Tielbeek JA**, Löwenberg M, Bipat S, Horsthuis K, Ponsioen CY, D'Haens GR, Stoker J. Serial magnetic resonance imaging for monitoring medical therapy effects in Crohn's disease. *Inflamm Bowel Dis* 2013; **19**: 1943-1950 [PMID: 23765176 DOI: 10.1097/MIB.0b013e3182905536]
- Stoppino LP**, Della Valle N, Rizzi S, Cleopazzo E, Centola A, Iamele D, Bristogiannis C, Stoppino G, Vinci R, Macarini L. Magnetic resonance enterography changes after antibody to tumor necrosis factor (anti-TNF) alpha therapy in Crohn's disease: correlation with SES-CD and clinical-biological markers. *BMC Med Imaging* 2016; **16**: 37 [PMID: 27149857 DOI: 10.1186/s12880-016-0139-7]
- Van Assche G**, Herrmann KA, Louis E, Everett SM, Colombel JF, Rahier JF, Vanbeckevoort D, Meunier P, Tolan D, Ernst O, Rutgeerts P, Vermeire S, Aerden I, Oortwijn A, Ochschenkühn T. Effects of infliximab therapy on transmural lesions as assessed by magnetic resonance enteroclysis in patients with ileal Crohn's disease. *J Crohns Colitis* 2013; **7**: 950-957 [PMID: 23411006 DOI: 10.1016/j.crohns.2013.01.011]
- Ordás I**, Rimola J, Rodríguez S, Paredes JM, Martínez-Pérez MJ, Blanc E, Arévalo JA, Aduna M, Andreu M, Radosevic A, Ramírez-Morros AM, Pinó S, Gallego M, Jauregui-Amezaga A, Ricart E, Panés J. Accuracy of magnetic resonance enterography in assessing response to therapy and mucosal healing in patients with Crohn's disease. *Gastroenterology* 2014; **146**: 374-82.e1 [PMID: 24177375 DOI: 10.1053/j.gastro.2013.10.055]
- Eder P**, Michalak M, Katulska K, Lykowska-Szuber L, Krela-

- Kazmierczak I, Stawczyk-Eder K, Klimczak K, Szymczak A, Linke K. Magnetic resonance enterographic predictors of one-year outcome in ileal and ileocolonic Crohn's disease treated with anti-tumor necrosis factor antibodies. *Sci Rep* 2015; **5**: 10223 [PMID: 25993615 DOI: 10.1038/srep10223]
- 28 **Eder P**, Katulska K, Krela-Kaźmierczak I, Stawczyk-Eder K, Klimczak K, Szymczak A, Linke K, Łykowska-Szuber L. The influence of anti-TNF therapy on the magnetic resonance enterographic parameters of Crohn's disease activity. *Abdom Imaging* 2015; **40**: 2210-2218 [PMID: 26048698 DOI: 10.1007/s00261-015-0466-0]
- 29 **Rimola J**, Alvarez-Cofiño A, Pérez-Jeldres T, Ayuso C, Alfaro I, Rodríguez S, Ricart E, Ordás I, Panés J. Comparison of three magnetic resonance enterography indices for grading activity in Crohn's disease. *J Gastroenterol* 2017; **52**: 585-593 [PMID: 27599973 DOI: 10.1007/s00535-016-1253-6]
- 30 **Klang E**, Kopylov U, Eliakim R, Rozendorn N, Yablecovitch D, Lahat A, Ben-Horin S, Amitai MM. Diffusion-weighted imaging in quiescent Crohn's disease: correlation with inflammatory biomarkers and video capsule endoscopy. *Clin Radiol* 2017; **72**: 798.e7-798.e13 [PMID: 28506799 DOI: 10.1016/j.crad.2017.04.006]
- 31 **Kim JS**, Jang HY, Park SH, Kim KJ, Han K, Yang SK, Ye BD, Park SH, Lee JS, Kim HJ. MR Enterography Assessment of Bowel Inflammation Severity in Crohn Disease Using the MR Index of Activity Score: Modifying Roles of DWI and Effects of Contrast Phases. *AJR Am J Roentgenol* 2017; **208**: 1022-1029 [PMID: 28225669 DOI: 10.2214/AJR.16.17324]
- 32 **Dinter DJ**, Chakraborty A, Brade J, Back W, Neff KW, Singer MV, Böcker U. Endoscopy and magnetic resonance imaging in patients with Crohn's disease: a retrospective single-centre comparative study. *Scand J Gastroenterol* 2008; **43**: 207-216 [PMID: 17918002 DOI: 10.1080/00365520701676021]

P- Reviewer: Cheifetz AS, Gassler N, Kreisel W **S- Editor:** Ma YJ
L- Editor: Filipodia **E- Editor:** Huang Y





Published by **Baishideng Publishing Group Inc**
7901 Stoneridge Drive, Suite 501, Pleasanton, CA 94588, USA
Telephone: +1-925-223-8242
Fax: +1-925-223-8243
E-mail: bpgoffice@wjgnet.com
Help Desk: <http://www.f6publishing.com/helpdesk>
<http://www.wjgnet.com>



ISSN 1007-9327

