

Bone metastasis on Tc99-m sestamibi myocardial perfusion scan

Lachin Hatemi, MD, and Feraas Jabi, MD

A 75-year-old woman presented to our department for a stress myocardial perfusion imaging study with Tc99m-sestamibi. Incidental focal uptake, found in the left upper anterior chest, was initially felt to be located in the left breast. After additional single-photon CT imaging was performed the same day, extracardiac foci within the ribs, spine, and left lung (worrisome for active metastases) were shown to be present, with the initial focus located within a left rib rather than a breast. A review of previous radiographic and nuclear imaging studies confirmed metastatic disease from recurrent follicular thyroid cancer. Atypical focal extracardiac activity must be closely scrutinized for the possibility of malignancy, as Tc99m-sestamibi (in addition to being myocardium-avid) is tumor-avid.

Case report

A 75-year-old woman presented to our department to undergo a stress myocardial perfusion imaging study (MPS) with Tc99m-sestamibi as part of cardiac clearance before a diverting end sigmoid colostomy. During the scan, incidental focal uptake was noted in the left upper anterior chest, initially felt to be within the left breast. Single-photon CT images (SPECT) of the chest were subsequently obtained during the same visit for improved localization of this focus. The focus was actually found to be in the left chest wall, likely in the anterior left rib adjacent to the myocardium. Additional foci were noted within the spine, left upper lung, and hilum (Fig. 1).

A review of medical records from another institution, in addition to correlation with outside F18-fluorodeoxyglucose (FDG) positron-emission tomography (PET/CT), MRI, and bone scans performed earlier the same year, indicated that these foci most likely represented metastases from re-

current thyroid cancer (Figs. 2-4). After further in-hospital chart review, the patient was indeed found to have a history of organ-confined follicular thyroid cancer, surgically treated with total thyroidectomy 9 years ago, followed by radioiodine ablation with 75 mCi of I-131 sodium iodide. The patient was subsequently lost to followup.

Discussion

MPS with Tc99m-sestamibi has become one of the most frequently ordered medical imaging studies. This comes as no surprise, considering the high prevalence of coronary artery disease. However, as with all imaging studies, incidental findings must be noted. This is especially true for MPS, knowing that sestamibi is a tumor-imaging agent with applications in mammoscintigraphy, parathyroid imaging, and whole-body tumor imaging in thyroid cancer patients with suspected noniodine-avid disease (1).

The validity of Tc99m-sestamibi for evaluation of recurrent and metastatic differentiated thyroid carcinoma has been well established (2-4). The diagnostic yield for Tc99m-sestamibi whole-body imaging is greatest in the evaluation of patients with suspected recurrent differentiated thyroid carcinoma when the thyroglobulin levels are elevated despite no evidence for recurrence on whole-body radioiodine scan (5). This is in order to exclude evidence of active malignancy that may have evolved into poorly differentiated or dedifferentiated disease, although (given its superior spatial resolution) FDG-PET remains the modality of choice for evaluation of noniodine-avid thyroid cancer recurrence

Citation: Hatemi L, Jabi F. Bone metastasis on Tc99-m sestamibi myocardial perfusion scan. *Radiology Case Reports*. (Online) 2014;10(1):910.

Copyright: © 2014 The Authors. This is an open-access article distributed under the terms of the Creative Commons Attribution-NonCommercial-NoDerivs 2.5 License, which permits reproduction and distribution, provided the original work is properly cited. Commercial use and derivative works are not permitted.

The authors are both in the Department of Nuclear Medicine at the University of Buffalo/State University of New York, Buffalo NY. Contact Dr. Hatemi at lachinhatemi@gmail.com.

Competing Interests: The authors have declared that no competing interests exist.

DOI: 10.2484/rcr.v10i1.910

Bone metastasis on Tc99-m sestamibi myocardial perfusion scan

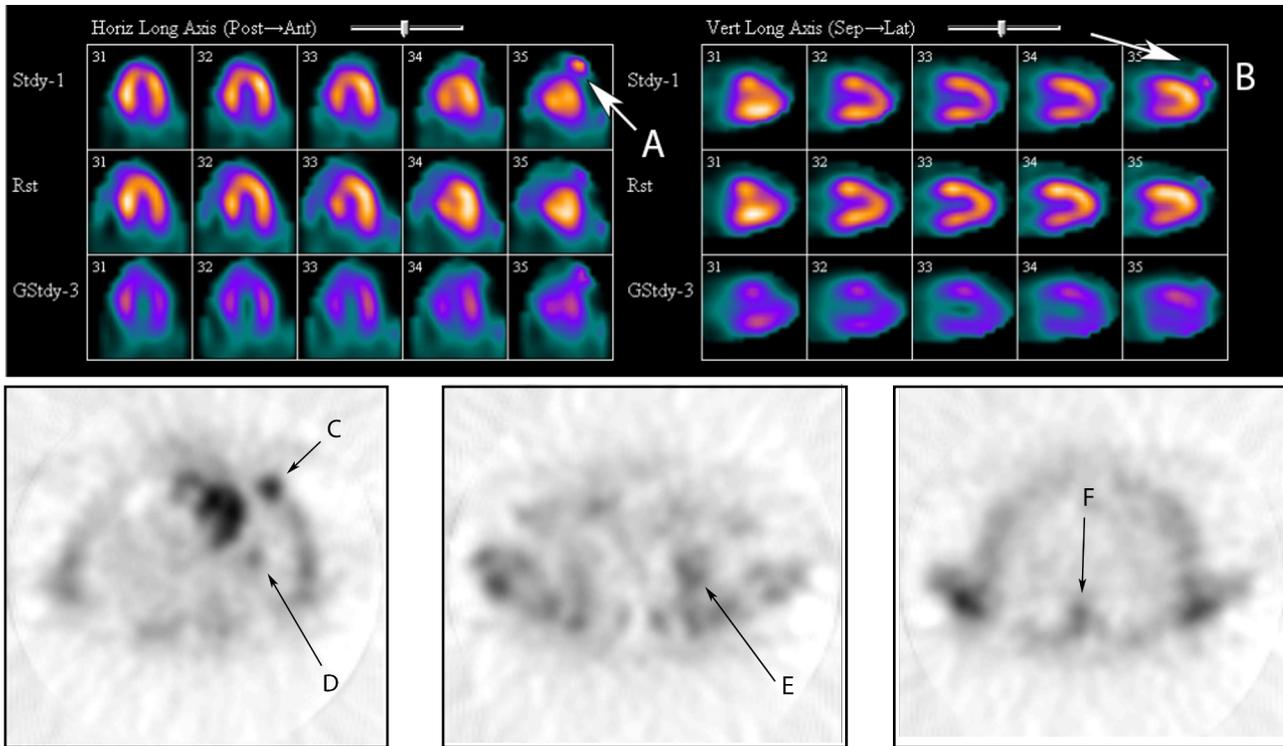

Figure 1. A 75-year-old female was referred to the nuclear medicine department for cardiac evaluation with Tc99m-Sestamibi MPS as part of cardiac clearance before a diverting end sigmoid colostomy. The patient was found to have abnormal focal uptake adjacent to the anterior wall of the left ventricle (A, B, C). Additional SPECT images in the axial, sagittal, and coronal projections were acquired during the same visit. These images localized this focus to the left fifth rib. Additional foci of sestamibi accumulation within the left upper lung field (D), left hilum (E), and right lateral aspect of the T5 vertebra (F) were demonstrated. Correlation with prior CT and FDG18-PET/CT studies confirmed these foci to be aggressive osteolytic bone metastases and lung metastasis.

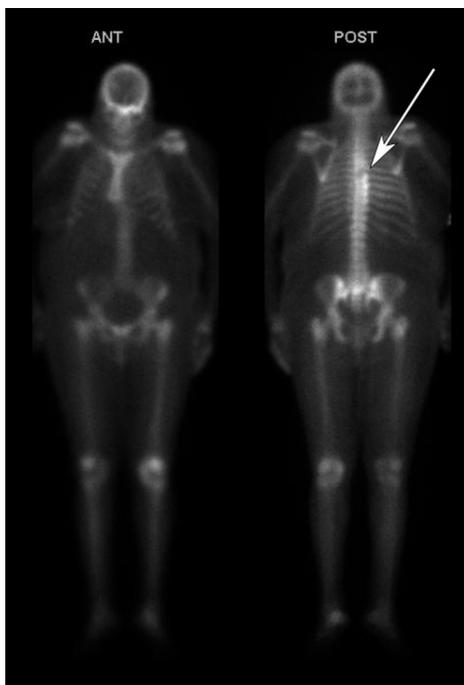

Figure 2. Tc99m-MDP bone scan of the same patient four months before the MPS demonstrated a photopenic focus in the T5 vertebral body (arrow) consistent with local bone destruction. A bone scan failed to demonstrate any bone findings in the left anterior chest.

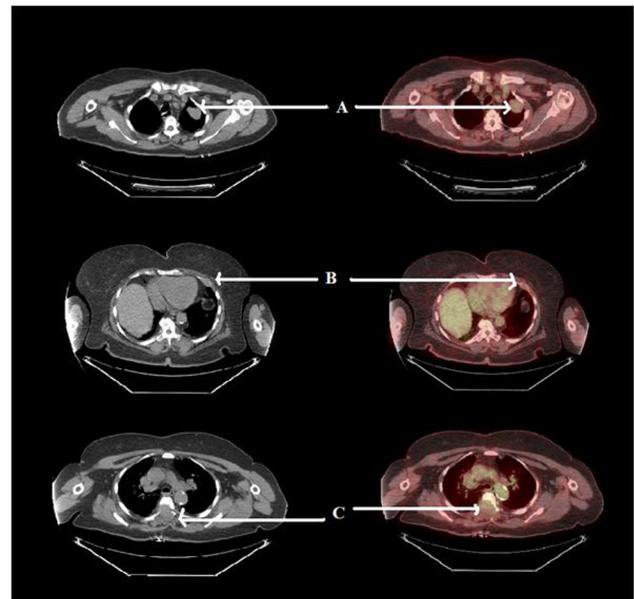

Figure 3. F18-FDG PET/CT study 4 months before the MPS demonstrating the left upper lung (A), left 5th rib (B), and right T5 vertebral lesions (C) with subtle increase in F18-FDG uptake.

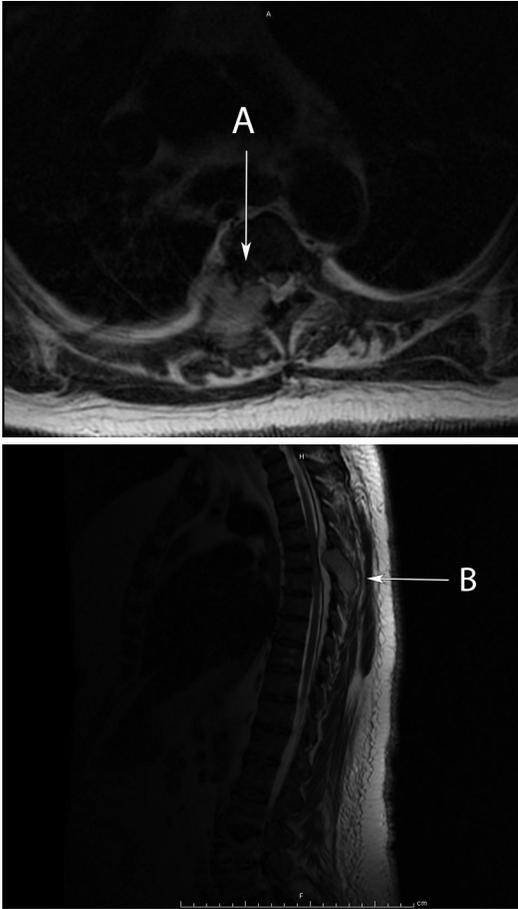

Figure 4. T2-weighted MRI demonstrates the T5 vertebral metastasis with destruction of the body and posterior elements and spinal cord impingement (A, B).

(6). Hence, it should come as no surprise that metastatic thyroid cancer, along with other abnormal foci of extracardiac sestamibi uptake (7), may be visualized on a routine MPS. Therefore, the interpreting radiologist, nuclear medicine physician, or cardiologist should always thoroughly survey the raw images on MPS for unusual focal extracardiac activity, since such a finding could potentially represent incidental malignancy, which unfortunately in this patient was attributed to bone metastasis.

References

- Toombs BD, Kalisher L. Metastatic disease to the breast: clinical, pathologic and radiographic features. *Am J Roentgenol.* 1977;129(4):673-76. [PubMed]
- Amichetti M, Perani B, Boi S. Metastases to the breast from extramammary malignancies. *Oncology.* 1990;47(3):257-60. [PubMed]
- Bohman LG, Bassett LW, Gold RH, Voet R. Breast metastases from extramammary malignancies. *Radiology.* 1982;144(2):309-12. [PubMed]
- McCrea ES, Johnston C, Hancy PJ. Metastases to the breast. *Am J Roentgenol.* 1983;141(4):685-90. [PubMed]
- Vergier B, Trojani M, Mascarel I, Coindre JM, Le Treut A. Metastases to the breast: differential diagnosis from primary breast carcinoma. *J Surg Oncol.* 1991;48(2):112-16. [PubMed]
- Persic M, Roberts JT. Alveolar rhabdomyosarcoma metastatic to the breast: long-term survivor. *Clin Oncol.* 1999;11(6):417-18. [PubMed]
- Sultan I, Qaddoumi I, Yaser S, Rodriguez-Gallindo C, Ferrari A. Comparing adult and pediatric rhabdomyosarcoma in the Surveillance, Epidemiology and End Results program, 1973 to 2005: An analysis of 2,600 patients. *J Clin Oncol.* 2009;27(20):3391-97. [PubMed]
- Dausse F, Balu-Maestro C, Chapellier C, Leblanc-Talant P. Rhabdomyosarcoma of the breast. *Clin Imaging.* 2005;29(5):337-41. [PubMed]
- Newton WA, Gehan EA, Webber BL, et al. Classification of rhabdomyosarcoma and related sarcomas. Pathologic aspects and proposal for a new classification – an Intergroup Rhabdomyosarcoma Study. *Cancer.* 1995;76(6):1073-85. [PubMed]
- Balaji R, Ramachandran K, Somanathan T, Nair SG, Krishnakumar AS, Venugopal M. Breast metastases in an adolescent woman with alveolar rhabdomyosarcoma of the maxillary sinus. *Breast J.* 2007;13(4):426-28. [PubMed]
- Seidal T, Mark J, Hagmar B, Angervall L. Alveolar rhabdomyosarcoma: a cytogenetic and correlated cytological and histological study. *Acta Pathol Microbiol Immunol Scand A.* 1982;90(5):345-54. [PubMed]
- Parham D. Pathologic classification of rhabdomyosarcomas and correlations with molecular studies. *Mod Pathol.* 2001;14(5):506-14. [PubMed]
- Tukel S, Dogan BE, Ozcan H. Alveolar rhabdomyosarcoma metastatic to the breast. *Curr Probl Diagn Radiol.* 2003;32(2):102-04. [PubMed]
- Lee S, Park J, Kook S, Han B, Moon W. Metastatic tumors to the breast: and ultrasonographic findings. *J Ultrasound Med.* 2000;19(4):257-62. [PubMed]
- Perlet C, Sittek H, Forstpointner R, Kessler M, Reiser M. Metastases to the breast from rhabdomyosarcoma: appearances on MRI. *Eur Radiol.* 1999;9(6):1113-16. [PubMed]