

Topical Application of a Bioadhesive Black Raspberry Gel Modulates Gene Expression and Reduces Cyclooxygenase 2 Protein in Human Premalignant Oral Lesions

Susan R. Mallery,^{1,5} Jared C. Zwick,² Ping Pei,¹ Meng Tong,¹ Peter E. Larsen,¹ Brian S. Shumway,⁶ Bo Lu,⁴ Henry W. Fields,² Russell J. Mumper,⁷ and Gary D. Stoner^{3,5}

Departments of ¹Oral and Maxillofacial Surgery, Anesthesiology, and Pathology and ²Orthodontics, College of Dentistry, ³Department of Internal Medicine, College of Medicine, ⁴Division of Biostatistics, College of Public Health, The Ohio State University, ⁵The Ohio State University Comprehensive Cancer Center and Solove Research Institute, Columbus, Ohio; ⁶Department of Surgical and Hospital Dentistry, School of Dentistry, University of Louisville, Louisville, Kentucky; and ⁷Division of Molecular Pharmaceutics, School of Pharmacy, University of North Carolina at Chapel Hill, Chapel Hill, North Carolina

Abstract

Reduced expression of proapoptotic and terminal differentiation genes in conjunction with increased levels of the proinflammatory and angiogenesis-inducing enzymes, cyclooxygenase 2 (COX-2) and inducible nitric oxide synthase (iNOS), correlate with malignant transformation of oral intraepithelial neoplasia (IEN). Accordingly, this study investigated the effects of a 10% (w/w) freeze-dried black raspberry gel on oral IEN histopathology, gene expression profiles, intraepithelial COX-2 and iNOS proteins, and microvascular densities. Our laboratories have shown that freeze-dried black raspberries possess antioxidant properties and also induce keratinocyte apoptosis and terminal differentiation. Oral IEN tissues were hemisected to provide samples for pretreatment diagnoses and establish baseline biochemical and molecular variables. Treatment of the remaining lesional tissue (0.5 g gel applied four times daily for 6 weeks) began 1 week after the initial biopsy. RNA was isolated from snap-frozen IEN lesions for microarray analyses, followed by quantitative reverse transcription-PCR validation. Additional epithelial gene-specific quantitative reverse transcription-PCR analyses facilitated the assessment of target tissue treatment effects. Surface epithelial COX-2 and iNOS protein levels and microvascular densities were determined by image analysis quantified immunohistochemistry. Topical berry gel application uniformly suppressed genes associated with RNA processing, growth factor recycling, and inhibition of apoptosis. Although the majority of participants showed posttreatment decreases in epithelial iNOS and COX-2 proteins, only COX-2 reductions were statistically significant. These data show that berry gel application modulated oral IEN gene expression profiles, ultimately reducing epithelial COX-2 protein. In a patient subset, berry gel application also reduced vascular densities in the superficial connective tissues and induced genes associated with keratinocyte terminal differentiation. [Cancer Res 2008;68(12):4945–57]

Introduction

Oral squamous cell carcinoma (SCC) is a worldwide health problem that is associated with significant morbidity, mortality,

and an economic cost that rivals or exceeds other solid tumors (1–3). Recognized risk factors for the development of oral SCC include tobacco and alcohol use, poor oral hygiene, and potentially high-risk human papilloma virus subtypes (4, 5). Other data also imply a role for sustained inflammation in oral SCC pathogenesis (6, 7). Increased expression of two inflammation-induced proinflammatory enzymes, cyclooxygenase 2 (COX-2) and inducible nitric oxide synthase (iNOS), is associated with malignant transformation of precancerous oral lesions (8–10). Notably, high levels of COX-2- and iNOS-generated reactive oxygen and nitrogen species can promote tumorigenesis by a variety of mechanisms (6, 7). Oxidative and nitrosative stresses can induce nuclear and mitochondrial DNA mutations and inactivation of key cytoprotective enzymes such as manganese superoxide dismutase (11). In addition, increased COX-2 activity is associated with the suppression of apoptosis, oxygenase-mediated bioactivation of carcinogens, and reductase-induced conversion of compounds to potential mutagens (12). iNOS activation induces angiogenesis via nitric oxide's ability to serve as a signaling molecule for vascular endothelial growth factors (VEGF; ref. 13), and up-regulates basic fibroblast growth factor (14). Finally, as nitric oxide directly activates both of the COX isoforms (15), there is a positive correlation between cellular nitric oxide levels and COX function.

Oral intraepithelial neoplasia (IEN), histopathologically described as grades of epithelial dysplasia, is the recognized precursor to oral SCC. Oral IEN lesions present as white, red, or erythro-leukoplakic patches (16). Although up to 36% of oral IEN lesions undergo malignant transformation, we cannot predict which lesions will progress (17). Although complete surgical excision remains the standard of care for advanced lesions, i.e., moderate dysplasia or higher, recurrences of lesional tissue or development of new premalignant lesions are not uncommon (18). Repeated surgeries increase costs and morbidity and negatively affect the ability to conduct clinical exams due to the accumulation of scar tissue.

Chemoprevention is a potential primary or adjunctive oral IEN treatment strategy. Black raspberries are one food that has shown significant chemopreventive efficacy (19–29). Furthermore, the freeze-drying process concentrates black raspberries' bioactive constituents ~10-fold on a weight basis relative to the natural fruit (27). Freeze-dried black raspberries (FBR) contain appreciable quantities of many putative chemopreventive compounds including vitamins A, C, and E, folic acid, calcium, selenium, α and β carotene, ellagic acid, ferulic acid, coumaric acid, and quercetin in addition to multiple anthocyanins and phytosterols (20, 24). Our data show the ability of FBR to suppress redox-mediated

Requests for reprints: Susan R. Mallery, Department of Oral Maxillofacial Surgery and Pathology, College of Dentistry, The Ohio State University, Columbus, OH 43210-1241. Phone: 614-292-5892; Fax: 614-292-9384; E-mail: mallery.1@osu.edu.

©2008 American Association for Cancer Research.
doi:10.1158/0008-5472.CAN-08-0568

Table 1. Patient demographics

(A) Oral IEN patient demographics and histopathologic diagnoses

Patient no.	Age (y)	Patient and lesion characteristics			
		Gender	Smoking*	Alcohol [†]	High-risk site [‡]
1	74	M	Y	N	N
2	75	M	Y	Y	Y
3	59	M	Y	Y	N
5	75	F	Y	N	N
6	44	M	N	Y	N
7	58	M	N	Y	Y
8	76	F	Y	Y	Y
9	26	F	Y**	Y	N
10	66	M	Y	N	Y
11	59	F	Y	N	N
12	56	F	N	N	N
13	59	F	N	Y	Y
14	44	F	N	Y	Y
15	43	M	Y	N	N
17	55	F	Y ^c	Y	N
18	73	F	Y	N	Y
19	64	F	Y	Y	Y
20	62	M	Y	Y	N
21	58	F	Y	Y	N
22	53	F	Y	N	N
	Range	Totals	Totals	Totals	Totals
	26–76 (mean, 59.0)	M = 8/F = 12	Y = 15/N = 5	Y = 12/N = 8	Y = 8/N = 12

(B) Clinical trial disease status follow-up information

Patient no.	Follow-up (mo)	Treatment site ^{† †}	Other oral sites
1	7	Progression to well-differentiated SCC (moderate, focally severe dysplasia)	No other lesions observed
2	23	Mild dysplasia (atypia)	Mild dysplasia at one new site
3	13	Moderate dysplasia (moderate dysplasia)	Developed verrucous carcinoma at two sites
5	18	No recurrence ^{‡ ‡}	Atypia at one new site
7	20	Moderate dysplasia (moderate dysplasia)	No other lesions observed
9	15	No recurrence ^{‡ ‡}	Atypia at one new site
10	16	Mild dysplasia (atypia)	No other lesions observed
14	10	Severe dysplasia (moderate dysplasia posttreatment-former resection site of oral SCC)	Atypia at one new site
15	3	No recurrence ^{‡ ‡}	Atypia at several new sites
19	3	Moderate to severe dysplasia (focally severe dysplasia)	Moderate dysplasia at one new site
21	7	Atypia (moderate dysplasia)	No other oral lesions observed

*"Y", history of smoking; "N", no history of smoking.

† "Y", current alcohol use; "N", no alcohol use.

‡ "Y", Lesion location at high risk for progression to SCC (lateroventral tongue, floor of mouth, tonsillar pillar); "N", lesion location at lower risk for progression to SCC (buccal mucosa, gingiva, hard/soft palate).

§ "Y", multiple IEN lesions observed clinically; "N", isolated clinical disease.

|| "Y", selected site represents recurrent disease; "N", selected site presents new disease.

¶ Pretreatment lesional size.

** Indicates quit smoking ≤1 year ago.

† † For recurrent lesions, the diagnosis at follow-up is listed first and then succeeded by posttreatment diagnosis in parentheses as previously listed in Table 1A.

‡ ‡ No recurrent lesional tissue was identified clinically.

intracellular signaling (21), inhibit survival pathways in transformed cells (19), reduce production of proangiogenic cytokines (22, 25), and stimulate apoptotic and terminal differentiation

pathways (22). *In vivo*, dietary administered FBR suppressed carcinogenesis in both hamster cheek pouch (23) and rat esophageal cancer models (24–26), inhibited the expression of

Table 1. Patient demographics (Cont'd)

Multifocal [§]	Recurrent	Size (cm) [¶]	Histopathologic diagnosis	
			Pretreatment diagnosis	Posttreatment diagnosis
N	N	2.3 × 0.8	Severe dysplasia, can't rule out superficially invasive SCC	Primarily moderate, focally severe
Y	Y	1.8 × 0.8	Mild dysplasia	Hyperparakeratosis, atypia
Y	Y	1.0 × 1.0	Severe dysplasia	Moderate dysplasia
Y	N	0.8 × 0.6	Mild dysplasia	Hyperkeratosis, atypia
N	Y	0.6 × 0.4	Hyperkeratosis, atypia	Hyperorthokeratosis, atypia
N	Y	2.1 × 0.6	Moderate dysplasia	Moderate dysplasia
N	N	1.2 × 0.5	Mild dysplasia	Focal carcinoma <i>in situ</i>
Y	Y	0.3 × 0.3	Hyperkeratosis, atypia	Hyperkeratosis
N	N	2.2 × 1.2	Moderate dysplasia	Hyperparakeratosis, atypia
Y	N	2.0 × 1.0	Hyperkeratosis, atypia	Mild dysplasia
Y	N	1.2 × 1.0	Hyperkeratosis, atypia	Hyperkeratosis, atypia
N	Y	2.2 × 0.6	Hyperkeratosis, atypia	Hyperkeratosis, atypia
Y	Y	2.2 × 0.8	Severe dysplasia	Moderate dysplasia, candida
Y	N	1.2 × 0.5	Hyperkeratosis, atypia,	Hyperkeratosis, atypia,
Y	Y	0.8 × 0.4	Mild dysplasia	Moderate dysplasia
Y	N	2.0 × 1.0	Focal moderate dysplasia	Moderate dysplasia
N	Y	2.5 × 1.5	Focal moderate dysplasia	Focal severe dysplasia
Y	N	2.0 × 1.0	Mild dysplasia	Mild dysplasia
N	N	2.5 × 1.0	Moderate dysplasia	Moderate dysplasia
N	N	1.0 × 1.0	Hyperkeratosis, atypia	Hyperkeratosis, atypia
Totals	Totals		Histopathologic change	
Y = 11/N = 9	Y = 9/N = 11		Decrease in grade = 7 (35%), increase in grade = 4 (20%), stable disease = 9 (45%)	

COX-2 and iNOS (26), and suppressed tumor-associated angiogenesis (25). In addition, phase I human clinical trials have shown that orally administered FBR were well-tolerated (27, 28) and also showed the potential for FBR metabolism following oral administration by the detection of berry metabolites in the urine (29). Recently, our laboratories formulated a 10% FBR (w/w) bioadhesive berry gel for application to the human oral mucosa (30). Results from this clinical trial show that berry gel topical application significantly reduces loss of heterozygosity (LOH) indices at chromosomal loci associated with tumor suppressor genes in human oral IEN lesions without induction of any deleterious side effects (31).

We hypothesized that due to the anti-inflammatory and antioxidant properties of FBRs and their ability to suppress redox-mediated cell signaling, FBR gel application would be clinically active in oral IEN lesions. Accordingly, this study evaluated the effects of topical application of a 10% (w/w) FBR bioadhesive gel on oral IEN variables that included: histopathologic diagnosis, gene expression profiles, lesional epithelial COX-2 and iNOS levels, and microvascular density (MVD) of the superficial connective tissue. Our data show that berry gel application uniformly suppressed genes associated with RNA processing, growth factor recycling, and inhibition of apoptosis, and significantly reduced epithelial COX-2 levels. Furthermore, in a subset of patients, gel application also induced genes associated with apoptosis and keratinocyte terminal differentiation and reduced MVD.

Materials and Methods

Berry gel manufacturing. The bioadhesive gels used in this clinical trial were prepared using current good manufacturing practices at the cGMP facility within the Center for Pharmaceutical Science and Technology

at the University of Kentucky, Lexington, KY. A description of the quality control measures and details of the gel composition and method of manufacture have been described previously (30). Briefly, the gel composition used for the clinical trial consisted of (in %, w/w): Noveon AA1 (NF; Noveon, Inc.) 1.35%, Carbopol 971P (NF; BF Goodrich Specialty Chemicals) 1.575%, glycerin (USP) 1.0%, edentate disodium (USP) 0.1%, 2-phenoxyethanol (BP) 1.0%, benzyl alcohol (USP) 1.0%, FBR 10%, and purified water as needed to obtain 100% (30). Based on our previous stability and mucosal penetration data (30), slight modifications of the prototype gel were made for the clinical trial gel. The FBR concentration was increased to 10% (w/w) and the pH of the gel was fixed at pH 3.5 to stabilize the more biologically active flavylum cation of the anthocyanin molecules.

Human clinical trials. Thirty-two adults (age range, 18–76 years) consented to participate in our clinical trial, which received approval from The Ohio State University Institutional Review Board (protocol 2003C0050). Criteria for inclusion as IEN participants were microscopically confirmed premalignant oral epithelial changes (noninvasive disease) and no use of tobacco products for 6 weeks prior to, or for the duration of, the clinical trial. Exclusion criteria included use of tobacco products within 6 weeks prior to or during the clinical trial, or a microscopic diagnosis of invasive oral SCC. Twenty participants had oral lesions that were clinically consistent with, and microscopically confirmed, as premalignant oral lesions (histopathologic diagnoses ranged from epithelial atypia to severe dysplasia, see Table 1A). The site, size, and consistency of premalignant lesions were recorded and clinical photographs obtained. Patient no. 4 (normal histology) and no. 16 (biopsy-confirmed invasive oral SCC) did not meet the study criteria and were therefore excluded from participation.

The remaining 10 individuals (five men and five women, aged between 24 and 34 years) exhibited clinically normal oral mucosa, and were included as trial participants (*a*) to allow additional observations for treatment-associated side effects, and (*b*) to evaluate the clinical and histopathologic effects of berry gel application on normal oral mucosa. The normal participants' treatment protocol was identical to the IEN patients except

Table 2. Genes down-regulated as determined by microarray analyses

Gene and gene ID	Gene function	Patient no.				
		1	2	3	5	6
SFRS 7 6432	Shuttles serine/arginine-rich splicing factors, and an adaptor for mRNA nuclear export	-1.4	-2.1	-1.5	-2.1	-3.3 (-2.2)
SFRS 11 9295	Functions in pre-mRNA processing	-1.9	-2.3	-2.5	1.2	-2.0 (-1.8)
SFRS 5 6430	An adaptor for mRNA nuclear export, interacts with export receptor TAP	-1.1	-1.3	-1.2	-1.4	-1.5
hnRNPA1 3178	Functions in pre-mRNA processing and other aspects of mRNA metabolism and transport	-1.2	-1.9	-1.6	-1.5	-1.7
IL-18 3606	Proinflammatory cytokine, can induce IFN- γ production	-2.0	-1.7	-1.9	-2.1	-3.5
ZNF83 55769	Serves in zinc binding, nucleic acid binding, and transcription factor activity	-2.1	-1.3	-2.1	-1.3	-1.7
LGALS8 3964	This protein is widely expressed in tumor tissues, involved in integrin-associated cell interactions	-3.0	1.1	-1.2	-1.9	-3.3 (-2.3)
DUSP5 1847	Negative regulator of mitogen-associated protein kinase superfamily, dephosphorylates phosphorylated serine, threonine and tyrosine residues	-1.6	-1.6	-1.1	1.2	-2.3
CLK1 1195	Functions in splicing site selection in the nucleus	-1.3	-2.1	-2.0	1.1	-2.1
MRS2L 57380	Mg ²⁺ transporter which maintains mitochondrial Mg ²⁺ concentrations	-1.9	-1.9	-1.3	-1.2	-2.5
RNASET2 8635	A secreted RNase, associated with human cancers and chromosomal rearrangement	-2.1	-1.6	-2.3	-1.2	-1.7
TBCE 6905	Protein used β -tubulin folding and microtubule formation, trafficking of golgi and endosomal proteins	-1.7	-2.5	-1.7	-1.2	-1.9
SFPQ 6421	Polypyrimidine tract binding protein-splicing factor proline/glutamine-rich	-1.2	-1.6	-2.0	-1.6	-3.3
CCNL2 81669	Functions in transcription and RNA processing	-1.2	-1.2	1.1	-2.0	-2.5
SLC25A28 81894	Mitochondrial protein involved in solute transport	-1.1	1.1	-1.2	-1.2	-2.6
CTSL2 1515	Lysosomal cysteine protease, putatively functions in growth factor recycling, increased expression in cancers	-1.9	-1.6	-1.4	-2.8	-2.8
GAPDS 26330	Gyceraldehyde-3 phosphate dehydrogenase, generates 1,3 diphosphoglycerate	-1.9	-2.0	1.3	-1.9	-1.7
WIPI49 55062	Regulates the assembly of multiprotein complexes and interacts with phospholipids	-1.7	-3.3	-1.4	-1.2	-1.6
PIGL 9487	Functions in phosphatidylinositol glycan synthesis	-1.4	-2.0	0.0	1.2	-1.9
MRPL48 51642	Mitochondrial ribosomal protein, assists in mitochondrial protein synthesis	-1.7	-1.9	0.0	-1.3	-2.0
RBM34 23029	RNA binding motif protein 34	-1.9	-1.9	-1.4	-1.3	-1.9
MRPS31 10240	Mitochondrial ribosomal protein S31, functions in translation initiation	-1.2	-1.9	-1.1	1.1	-1.9
CFLAR 8897	Serves as an inhibitor of apoptosis, speculated to function as a tumor progression factor	-1.2	-1.6	-1.5	-1.1	-1.3
MED6 10001	Mediator of RNA polymerase I transcription	-1.4	-1.2	-1.2	-1.4	-2.0
NACA 4666	Serves as a transcriptional coactivator and augments AP-1 activity	-1.2	-2.1	-2.0	-1.7	-2.3
KIAA0117 23029	Nucleolus associated RNA binding motif protein	-1.9	-1.9	-1.4	1.3	-1.9
PTS 5805	Functions in tetrahydrobioterin synthesis, serves as a cofactor for nitric oxide synthase isoforms	-1.1	-1.7	-1.5	-1.6	-2.1

NOTE: Data expressed as fold change in the posttreatment tissues relative to participant-matched pretreatment tissues. Values in parentheses are confirmatory data obtained by quantitative RT-PCR (patient nos. 6, 8, 9, and 13).

Table 2. Genes down-regulated as determined by microarray analyses (Cont'd)

Patient no.								No. of patients ≥ 1.5
7	8	9	10	11	12	13	14	
-4.0	-1.5 (-1.1)	-1.6 (-1.3)	-1.4	-3.7	1.1	-2.5 (-1.2)	-2.1	10
-2.1	-1.6 (-1.4)	-3.7 (-1.3)	-1.7	-4.6	-1.1	-2.5 (-1.2)	1.3	10
-2.0	-1.4	-2.0	0.0	-1.3	0.0	-1.7	-1.7	5
-1.6	1.2	-2.8	-1.9	-3.7	-2.5	-3.3	-1.2	10
-1.5	1.1	-4.9	-1.9	-1.7	-1.9	-1.3	1.5	10
-1.7	-1.2	-2.5	-3.5	-2.5	-1.3	-2.0	1.7	7
-2.5	-1.3 (-1.1)	-2.6 (-1.5)	-1.6	-1.9	-1.9	-1.6 (-1.4)	1.6	9
-2.8	-2.9	-2.3	-1.2	-2.5	1.1	-1.3	-4.0	8
-1.3	-1.5	-1.7	-1.2	-3.3	-1.4	-2.6	-1.4	7
-1.4	-2.3	-2.1	-1.5	-2.5	-1.9	-1.3	1.2	8
1.5	-1.1	-2.3	-2.1	-2.3	-1.9	-2.0	-1.2	9
-1.6	-1.3	-2.0	0.0	-1.9	-2.6	-2.1	1.4	9
-1.4	0.0	-2.5	-1.1	-3.5	-1.3	-1.5	1.1	7
-2.5	-1.6	-3.3	1.1	-3.0	-1.1	-1.4	-1.3	6
-2.6	-1.7	-2.3	-1.7	-2.8	-1.2	-1.5	-1.2	7
-1.4	-1.9	-1.5	-1.4	-1.5	-1.2	1.7	-1.3	7
-2.8	0.0	-1.4	-1.5	-1.7	-1.3	-2.0	1.1	8
-1.3	-1.9	-1.3	-1.2	-2.3	1.2	-1.7	-1.2	6
-2.5	-1.9	-1.9	-1.2	-2.3	-1.2	-1.7	0.0	7
-1.3	-1.4	-1.5	-1.1	-2.6	-1.3	-1.4	-1.2	5
-1.1	-1.3	-1.9	-1.4	-2.8	1.2	-1.6	1.2	6
-1.2	-1.2	-2.1	-1.5	-1.6	-2.3	-1.6	0.0	7
-2.0	-1.7	-1.9	1.2	-1.4	-1.4	-1.3	-2.1	5
-1.5	-1.5	-2.3	-1.2	-1.7	1.2	-1.2	-1.3	5
-2.0	-1.3	-1.2	-1.5	-2.3	1.1	-2.3	1.4	8
-1.1	-1.3	-1.9	-1.4	-2.8	1.2	-1.6	1.2	6
-1.5	-1.2	-1.9	-1.1	-2.0	0.0	-1.5	1.2	8

that only a posttreatment biopsy was taken to reduce morbidity. Seven of these 10 normal participants had never used tobacco products or alcohol. The remaining three normal participants reported negligible (one participant) and modest alcohol (two participants) consumption with no tobacco use.

At the initial treatment appointment, half of the IEN tissue was excised, a portion placed in 10% neutral buffered formalin for histopathology and immunohistochemical studies, and a portion immediately frozen for microarray and reverse transcription-PCR (RT-PCR) analyses. This protocol

Table 3. Effects of topical berry gel application on epithelial-specific genes as assessed by quantitative RT-PCR

Gene and gene ID	Gene function	Patient no.								
		1	2	3	5	6	7	8	9	
KRT2B 51350	Major cytoskeletal protein of suprabasilar epithelium	-1.8	75.5 (27.9)	-12.6	13768 (78.8)	-1.7 (-1.9)	3	9	8.3	
DSC1 1823	Epithelial cell adhesion & desmosome formation	-2.1	47.2 (21.1)	-17.9	-2.8 (-1.2)	2.2 (1.74)	6.8	2.8	-1.3	
UGT2B 54490	Phase II detoxifying enzyme, increases agent solubility	1.00	2.6 (3.7)	-1.1	1.2 (5.3)	12 (8)	1.3	1.80	4.60	
KSR1 8844	Kinase suppressor of ras1	-1.8	2.6	1.000	1.1	-1.4	1.5	-1.7	-1.2	
PPP2CA 5515	Protein phosphatase, functions in negative control cell growth	1.7	-1.1	-1.1	-1.4	-1.3	-1.2	1.1	1.4	
DESC1 28983	Deleted in HNSCC, putative tumor suppressor gene	-1.2	-7	4	7.7	-4.3	1.400	-26	-1.8	
SPPR3 6707	Cornified envelope precursor, necessary for epithelial terminal differentiation	-1.4	ND (-1.1)	5.2	42.5 (52)	-3.3 (ND)	-3	ND	-2.5	
UBD 10537	Functions in ubiquitination of proteins and associated with apoptosis	1.6	370 (55.7)	-1.4	3.6 (2.5)	41 (9.2)	-5	-1.5	2.4	
iNOS 4843	High output NOS isoform	-2.9	-20	-1.6	-5.2	1	-3.5	-8.2	5.5	
VEGF 7422	Angiogenic cytokine that initiates all steps necessary for angiogenesis	3.7	-10	1.2	1	1.7	-5.4	-1.2	-1.9	
COX-2 4513	High output COX isoform	1.3	-1.8	-4.4	0.7	164	-3364	-1.6	1.4	
TGM1 7051	Keratinocyte-specific transglutaminase, functions in cornified envelope formation	1.5	-6.6	1.7	-3.8	-1.5	-1.1	-2.1	2.5	
INV3713	Protein necessary for keratinocyte cornified envelope formation	-1	-1.2	-1.2	-1.3	-3.3	-2.1	-1.4	1.2	
LOR 4014	Protein associated with keratinocyte terminal differentiation	1.1	30	-59	39045	-5.2	-10.6	2.2	-1.3	
KER13 3860	One of two paired keratins in suprabasilar masticatory epithelium	-7.4	5.8	-5.8	-2.9	-26	-1.9	1.4	1.1	
SPRR2C 6702	Cornified envelope precursor	-1.3	2.2	4	1.8	-1.2	-1.6	-2.2	5.4	

NOTE: Data expressed as fold change in the posttreatment tissues relative to participant-matched pretreatment tissues. Values in parentheses are fold change data obtained by microarray analyses (patient nos. 2, 5, 6, and 13).

ensured that pretreatment indices for each variable to be evaluated were obtained, thereby allowing each IEN participant to serve as their own internal control. Treatment entailed multiple dosing throughout the day, 0.5 g applied four times daily for 6 weeks for a total 84 g applied over the study duration. As human oral epithelium regenerates approximately every 28 days, a 6-week duration ensured the presence of FBR for at least one complete cycle of epithelial regeneration. Gel effects on LOH indices at loci associated with tumor suppressor genes in this cohort are reported separately (31).

Because the ventral-lateral tongue is a high incidence site for oral IEN and SCCs (4, 6), this location was selected as the gel application site for the normal participants. All participants were monitored during the trial to observe for any adverse side effects, and in persons with premalignant lesions, any clinical progression in lesional tissue. All participants returned their used gel tubes at each weekly follow-up visit. Toxicity was assessed using National Cancer Institute common toxicity criteria version 3.0. Any toxicity equivalent to grade 2 or higher was considered dose-limiting.

Clinical photographs were taken, and biopsies obtained from the treated ventral-lateral tongue of the normal participants upon study conclusion. In the persons with premalignant lesions, excisional biopsies, which included the residual treated lesional tissue and initial biopsy site, were conducted. Tissue samples were handled as previously described.

Light microscopic diagnoses of all tissues were based on a seven-grade scale (normal, hyperkeratosis, atypia, mild dysplasia, moderate dysplasia, severe dysplasia, carcinoma *in situ*, invasive SCC). In this study, the diagnosis "hyperkeratosis" alone conveyed a benign, reactive change without

evidence of premalignant potential. In contrast, "atypia" signified architectural and cytologic alterations that in the clinical setting of an adherent demarcated white plaque represents early premalignant change. Two board-certified oral and maxillofacial pathologists reached agreement before a final histopathologic diagnosis was rendered.

RNA isolation and microarray analyses. Total RNA was isolated from snap-frozen patient biopsies using Absolutely RNA Miniprep Kit (Stratagene). The RNA concentrations were measured using Nanodrop ND-1000 (Nanodrop). The integrity of the total RNA was evaluated using capillary electrophoresis (Bioanalyzer 2100, Agilent Technologies) and quantified using a Nanodrop 1000 (Nanodrop). Following confirmation of RNA quality, an Ovation Biotin RNA Amplification and Labeling System (NuGen Technologies, Inc.) was used to prepare amplified, biotin-labeled cDNA from total RNA following the instructions of the manufacturer. Briefly, first-strand cDNA was synthesized from 25 ng of total RNA using a unique first-strand DNA/RNA chimeric primer and reverse transcriptase. Following double-strand cDNA generation, amplification of cDNA was achieved by using an isothermal DNA amplification process that involves repeated SPIA DNA/RNA primer binding, DNA duplication, strand displacement, and RNA cleavage. The amplified SPIA cDNA was purified and subjected to a two-step fragmentation and labeling process. The fragmented/biotinylated cDNA content was measured in a ND-1000 spectrophotometer and the quality was analyzed on an RNA 6000 Nano LabChip (Agilent) using an Agilent Bioanalyzer 2100.

For each array, 2.2 µg of cDNA was hybridized onto Human Genome 133A GeneChips (Affymetrix, Inc.), containing probe sets that measure

Table 3. Effects of topical berry gel application on epithelial-specific genes as assessed by quantitative RT-PCR (Cont'd)

Patient no.											
10	11	12	13	14	15	17	18	19	20	21	22
46.2	-2.5	6.4	1.8 (1.4)	6.8	78	32.8	3	-1.0	4.10	2.9	5.6
1.1	-1.8	2.7	2.70 (1.9)	150	6.3	-2.9	-1.2	-5.0	-1.1	5.3	1.500
1.4	3.10	8.9	1.6 (1.2)	2.3	-4.6	1	-1.6	-1.3	-1.1	-9.9	-50.2
-1.6	1.8	1.5	1.5	2.6	-2.4	-4.5	1.3	2.5	2.0	-3.5	-1.3
1	-1.3	0.8	-1.5	1.3	1.3	-1.1	1.10	-1.1	-1.4	1.0	-1.6
-1.3	2.9	1.6	3	-79	-101	1.2	-3	5.8	-2.7	-1.2	-1.7
ND	3	3.3	ND (3.3)	-17.6	-12	1.1	-3.2	ND	-2.1	-3.9	-3.3
-2.5	-1.6	7.3	1.3 (1.1)	1.5	1.2	-5	-2	-2.5	1.1	-7.4	-1.6
3.7	-1.4	1.90	2.4	1.1	3	-1.4	1	-2.9	-1.2	-3.8	-1.0
-2.1	1.8	-1.7	-3	2.4	-1.1	-2.5	-2.5	-1.2	-1.8	-1.8	-1.0
-1.4	-2.3	1.4	14.2	2.7	0.7	-1.6	-4.9	2.2	-4.6	-1.8	-2.4
-1.1	3.9	5.9	-9.4	-6.2	-2.5	-93	-1.3	-1.1	-1.8	1.1	1.6
-1.2	-1.1	2.3	-2	-1.1	1.1	-5.1	-1.8	3.700	-2.5	-1.2	10.7
91533	-1.1	-4	3.1	630	143	1519	-4.3	-92	-10	-59	66.9
2.2	1.6	-2	-1.1	26032	2429	-299	1.5	-159	-1.2	26.6	13.6
1.3	-1.5	2	3.4	-3.5	-9.5	-40	-1.4	-1.3	3.8	-2.3	-2.0

22,000 transcripts from Human RNA. Sequences used in the design of the array were selected from GenBank, dbEST, and RefSeq. The sequence clusters were created from the UniGene database (Build 133, April 20, 2001) and were then refined by analysis and comparison with a number of other publicly available databases including the Washington University EST trace repository and the University of California, Santa Cruz Golden-Path human genome database (April 2001 release). Hybridization was conducted for 16 h at 45°C followed by washing and staining of microarrays in a Fluidics Station 450 (Affymetrix). GeneChips were scanned in a GeneChip Scanner 3000 (Affymetrix) and CEL files generated from DAT files using GeneChip Operating Software (Affymetrix). The probe set signals, which were generated using the RMA algorithm in ArrayAssist 3.4 (Stratagene), were used to determine differential gene expression by pair-wise comparisons. The genes that were altered by 1.5-fold either way were sorted and used for further interpretation of the microarray data. Microarray data were validated by conduction of quantitative RT-PCR analyses on three consistently down-regulated genes (*SFRS7*, *SFRS11*, and *LGALS8*) and five up-regulated genes (*KRT2B*, *DSCI1*, *UGT2B*, *SPPR3*, and *UBD*), using matched pretreatment and posttreatment RNA from four donors for each gene evaluated. In order to establish which pathways were affected by gel treatment, microarray analyses were conducted midway through the trial on 13 matched pretreated and posttreated IEN samples.

Quantitative RT-PCR analyses. Total RNA (100 ng) was reverse-transcribed using High-Capacity cDNA Reverse Transcription Kit (Applied Biosystems). All gene-specific TaqMan MGB primer and probes (FAM dye-labeled) and human β -glucuronidase (β -GUS) endogenous control (VIC dye-labeled) were purchased from Applied Biosystems. Real-time PCR was performed using Applied Biosystems 7500 real-time PCR system. One microliter of cDNA was used in a total volume of 20 μ L real-time PCR

reaction containing 10 μ L of TaqMan Universal PCR Master Mix, 1 μ L of gene-specific TaqMan MGB primer and probe, and 1 μ L of human β -GUS. The PCR was run with an initial AmpErase enzyme activation step at 50°C for 2 min, followed by a run at 95°C for 10 min and 40 cycles at 95°C for 15 s, and at 60°C for 1 min. The comparative C_T method was used to calculate RNA expression level. The amount of target, normalized to a β -GUS endogenous control and relative to the normal patients, is given by $2^{-\Delta\Delta C_T}$, where $\Delta\Delta C_T = \Delta C_T(\text{target}) - \Delta C_T(\text{mean value of normal patients})$, ΔC_T is the C_T target gene subtracted from the C_T of β -GUS, and C_T is the threshold cycle.

Immunohistochemistry and image analysis for epithelial COX-2 and iNOS. COX-2 and iNOS protein staining was conducted on serially sectioned paraffin-embedded pretreatment and posttreatment specimens from all of the IEN patients. Endogenous peroxidase activity was blocked by pretreatment with 3% H₂O₂, followed by microwave processing to facilitate antigen retrieval. Sections were then treated with 5% normal serum, 1% bovine serum albumin, 0.05% Tween 20 for 1 h, and then incubated with either the primary antibody [goat anti-COX-2 polyclonal antibody, 2 μ g/mL dilution (Cayman Chemical), or anti-iNOS rabbit polyclonal antibody, 1:500 dilution (Biomol International)] or PBS (negative control) at 4°C overnight. Vectastain ABC reagent (Vector Laboratories) was then applied and sections incubated for 30 min. Immunoreactions of methyl green counterstained sections were visualized using the VIP substrate (Vector). Images were captured using a DS-Fi1 5-megapixel color digital camera (Nikon). The percentages of positive staining areas were analyzed using Image-Pro Plus 6.2 software (Media Cybernetics). The area of interest was defined as the entire epithelium excluding the acellular keratin layer.

Immunohistochemical staining for CD34 and determination of MVD. From the 20 IEN biopsy samples, 11 matched sets retained sufficient

tissue for further studies. These samples were stained and analyzed to determine MVD. Five-micron sections were mounted on SuperFrost Plus slides (Fisher Scientific) and then successively deparaffinized, rehydrated, treated with 3% hydrogen peroxide in methanol for 10 min to block endogenous peroxidase, and microwaved in citrated buffer (pH 6.0) for antigen retrieval. Sections were then blocked in 5% normal horse serum, 1% bovine serum albumin, 0.05% Tween 20 in PBS, incubated with anti-CD34 mouse monoclonal antibody (1:20, BioGenex), washed, and then incubated with biotinylated horse anti-mouse IgG (1:200) followed by horseradish peroxidase-conjugated avidin complex (Vectastain ABC kit, Vector Laboratories). The sections were then developed with 3,3'-diaminobenzidine (Vector Laboratories) and counterstained with hematoxylin.

The CD34-stained tissue sections were captured at 200-fold image scale [microscopic field, 1,280 × 960 pixels (width × height), 300 dpi resolution] using a Nikon DS-Fi-1 5-megapixel digital camera and Image-Pro Plus software. The images were imported into Adobe PhotoDeluxe software, and displayed on a high-resolution 17-inch color monitor. The area of interest was defined as the connective tissue located 90 μm underlying the most inferior epithelial rete ridge. Microvessels were then manually counted on the computer screen. Any single brown-stained cell (CD34 positive) or cluster of endothelial cells was counted as a single vessel. MVD was calculated as the mean number of microvessels per area of interest in the microscopic computerized field (×200 magnification).

Statistical analyses. The effects of berry gel application on surface epithelial COX-2 and iNOS proteins were analyzed using a Wilcoxon sign rank test. Findings with $P < 0.05$ values were considered to be significant.

Results

Berry gel use elicited no deleterious effects. Toxic responses such as hematologic disturbances would not be anticipated with the use of a natural product. There were concerns, however, regarding potential complications such as a contact mucositis, or due to the sugar content in berries, Candidal infections. None of the 30 trial participants developed any adverse effects. Furthermore, the treated tissue sites in the normal tissue donors retained normal clinical and microscopic appearances (data not shown). As determined by the minimal residual gel in the returned berry gel tubes (>95% dose used), patient compliance was high.

Oral IEN lesion participant demographics and histopathologic diagnoses. Table 1A depicts the IEN patient demographics and histopathologic diagnoses. Follow-up information on a subset of these patients (Table 1B) following the clinical trial is discussed later. IEN patients were older than the normal tissue donors, and the majority had a previous history of tobacco and alcohol use. Seventy percent of the patients had either multifocal lesions and/or a history of recurrent disease at the selected treatment site, factors associated with a higher-risk cohort which is more recalcitrant to treatment. Histopathologic improvement was seen in seven patients' lesions, disease progression (increase) in grade in four patients, and nine patients' lesions exhibited no change (stable disease) in microscopic appearance. Lesional grade decreases were not restricted to lower grade lesions as the pretreatment diagnoses were severe or moderate dysplasia in 20% (4 out of 20) of the seven lesions that showed histologic improvement (Table 1A). The youngest IEN patient (no. 9), who had three previous diagnoses of epithelial dysplasia at the treatment site (these biopsies preceded her entrance into the clinical trial), had complete clinical and microscopic lesional regression following treatment. This site has retained a normal histology 15 months following trial cessation (Table 1B). The posttreatment biopsy of patient no. 8 showed an increase of three grades, from mild dysplasia (pretreatment) to focal carcinoma *in situ* (posttreatment). Patient no. 8's lesional tissue was remarkable for its extremely subtle clinical appearance,

which introduced the prospect of sampling error at the pretreatment biopsy.

Clinical measurements were not used as therapeutic indicators due to our study design (lesional tissues hemisected to provide baseline variables) and the fact that the clinical appearances of oral IEN lesions are dynamic and can vary from week to week, regardless of treatment (17). Although pretreatment IEN lesions ranged from 0.3×0.3 to 2.5×1.5 cm (Table 1A), pretreatment sizes had no apparent effects on therapeutic responsiveness.

Modulation of oral IEN gene expression profiles by berry gel application. Functional annotation groupings and their corresponding Benjamini scores were used to identify genes consistently down-regulated following gel treatment. Twenty-seven genes, which encompassed RNA processing, signal transduction, and inflammatory pathways showed uniform down-regulation (mean decrease ≥ 1.5 -fold) following berry gel application (Table 2). The majority (13) of the down-regulated genes involved RNA processing and included transcriptional activation, RNA splicing, and nuclear export. Other down-regulated genes included DUSP5, CTSL2, PIGL (signaling pathways) and LGALS8, RNASET2, and CFLAR, which function in integrin-associated interactions, chromosomal rearrangements, and inhibition of apoptosis, respectively. These latter three genes are frequently up-regulated in cancers (32, 33).⁸ The remaining down-regulated genes serve in protein trafficking, and proinflammatory responses. The RT-PCR validation studies showed comparable fold changes to those detected by microarray analyses (Table 2).

Up-regulation of apoptotic and terminal differentiation genes occurred in a subset of patients. Although consistent down-regulatory effects were identified, posttreatment increases in gene expression showed greater variability. Microarray analyses revealed that a subset of patients' IEN lesions responded to berry gel application with up-regulation of proapoptotic and terminal differentiation pathways (Table 3). The gene panel selected for RT-PCR analyses therefore included these microarray-identified genes in addition to genes that had either protumorigenic functions, e.g., *COX-2*, *iNOS*, *VEGF*, or were associated with epithelial terminal differentiation. As is apparent from the data shown in Table 3, there was considerable interpatient heterogeneity with regard to which genes showed a modulation in expression and the magnitude of the effect(s). Consistent with the findings of other investigators (34, 35), data from Table 3 reveals that genes which showed an appreciable increase by microarray analyses showed an even greater expression increase when evaluated by RT-PCR.

Topical black raspberry gel reduces the levels of COX-2 and iNOS proteins in treated lesional epithelium. COX-2 and iNOS proteins showed distinct and different intraepithelial distributions. Furthermore, the relative intensities for both COX-2 and iNOS varied from patient to patient and treatment status. COX-2 distribution showed an epithelial layer specificity, i.e., COX-2 was located in the spinous and granular layers, with negligible COX-2 immunoreactivity observed in the basal cells (Fig. 1). In contrast, iNOS was more diffusely distributed throughout the surface epithelium and some tissues showed iNOS positivity within the basal layer cells (Fig. 1).

Seventeen of the 20 matched pretreatment and posttreatment samples showed a significant posttreatment decrease in COX-2

⁸ <http://www.ncbi.nlm.nih.gov/sites/entrezgene>

Figure 1. Although the majority of patients with oral IEN showed a reduction in epithelial levels of COX-2 and iNOS at the conclusion of the trial, the extent of protein decreases varied among patients. The pretreatment COX-2 photomicrograph of patient no. 20 shows moderate to intense positivity in the spinous and granular layers, which was markedly reduced following treatment (88.9% decrease for patient no. 20). In contrast, iNOS showed a more uniform distribution throughout the epithelium, inclusive of basal cell staining, as is apparent in the pretreatment iNOS photomicrograph for patient no. 9. This patient showed an overall high therapeutic response rate (47.4%), inclusive of a 24.1% decrease in epithelial iNOS following berry gel application (all photomicrographs taken at $\times 100$ image scale, using an Olympus BX51 microscope equipped with a Nikon DS-F11 digital camera).



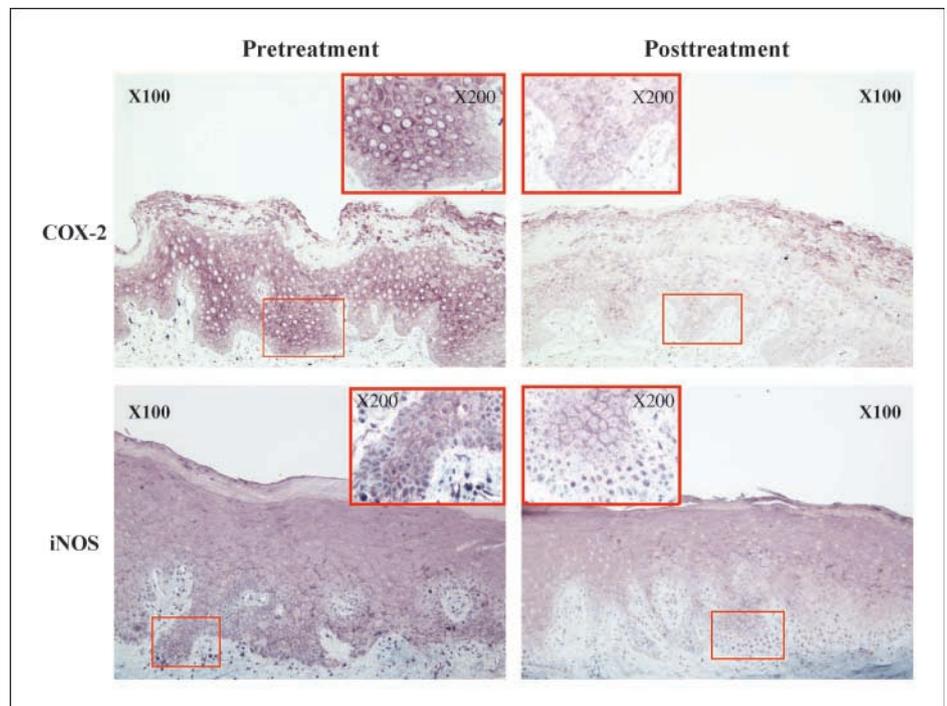

($P < 0.005$; Table 4). Although a majority (12 of 20) of participants showed posttreatment decreases in epithelial iNOS, these differences were not statistically significant ($P = 0.53$; Table 4). Finally, the extent of gel application effects on epithelial COX-2 and iNOS levels varied appreciably among patients (Table 4).

Superficial connective tissue MVD is diminished in some treated oral IEN lesions. Based on sample availability, MVD analyses were conducted on 11 pretreatment and posttreatment matched tissues. Seven participants showed a decrease in MVD following gel treatment (extent of decreases ranging from -2.9% to -67.3% ; Table 4). Four of these positive responders, which exhibited higher percentage MVD decreases [patient nos. 2 (-67.3%), 7 (-38.9%), 15 (-28.9%), and 20 (-19.8%)], also showed decreases in *VEGF* expression (-10 , -5.4 , -1.1 , and -1.8 , for patient nos. 2, 7, 15 and 20, respectively; Tables 3 and 4; Fig. 2A and B). Notably, the *VEGF* RT-PCR data from the three low positive responders (nos. 3, 10, and 14) and the four patients (nos. 13, 18, 19, and 21) which showed MVD increases (increases ranging from $+7.7\%$ to $+44.1\%$), also showed decreased *VEGF* expression in five patients, three of which showed decreases of 2-fold or greater. These *VEGF* data likely reflect the contribution of numerous factors in addition to transcriptional regulation that affects vascular density.

Summarized data of black raspberry clinical trial reveals a cohort of "high" responders. The data presented in Table 4 depicts the overall effects of berry gel application on the 20 patients with oral IEN. The corresponding LOH indices data, which are discussed in a separate report, are included for completeness (31). Three of the 20 patients (nos. 2, 9, and 12) showed a high overall therapeutic responsiveness as determined by a $>45\%$ positive response rate. Common features of the "high" responders were decreased iNOS protein (-27.7% , -24.1% , and -16.0%), high responsiveness with respect to gene modulation (9, 6, and 8, respectively), and no increases in histopathology (two decreased grade and one stable disease). The one high-

response participant (no. 2) who had sufficient tissues for MVD analyses also showed the greatest posttreatment reduction (67.3%) in vascularity. The uniform features of the "low" responders ($\leq 30\%$ positive response rate, nos. 5, 6, 8, 11, 15, 17, 18, and 21) were a posttreatment increase in iNOS proteins in five of eight patients, either no change (nos. 6, 15, 18, 21) or an increase (nos. 8, 11, 17) in posttreatment histologic grade in seven of eight patients, and modest to low gene-modulatory effects in eight of eight patients. Collectively, 60% of our participants showed $>30\%$ positive therapeutic responses following treatment.

Follow-up information on clinical trial participants. Follow-up information regarding study participants (Table 1B) is limited by the complexion of the patient pool in this regional referral center. Eleven patients remained as patients of record at Ohio State and follow-up on these individuals ranged from 3 to 23 months. Three participants (nos. 5, 9, and 15) have had no recurrences at the treated site with disease noted at other sites. Three patients (nos. 3, 7, and 19) exhibited no change in disease status at the treatment site with two of these three patients (nos. 3 and 19) developing lesions at other locations. Four participants (nos. 1, 2, 10, and 14) showed disease progression at the treatment site, one patient (no. 1) developed invasive SCC, and two patients (nos. 2 and 14) developed involvement of other sites. The follow-up 7-month posttreatment biopsy of participant no. 21 showed a histologic grade decrease at the treatment site.

Discussion

Our results show that application of a bioadhesive 10% FBR gel to oral IEN lesions showed therapeutic efficacy without the induction of any adverse effects. These data further validate the established safety record for the two cross-linked polyacrylic acid-based polymers used as either the bioadhesive or the gel base (30) and are consistent with previous human studies conducted by our laboratories, which used dietary berry administration (27–29).

Histopathology data show variability in oral IEN responsiveness, with 35% of our participants demonstrating a lesional grade decrease, 20% of participants showing a lesional grade increase, and 45% of the patients' lesions exhibiting stable disease. Although modest, these histologic response rates are comparable with previous oral IEN chemoprevention trials (36, 37). A previous study by Papadimitrakopoulou and colleagues, which evaluated the effects of 13-cis retinoic acid, α -tocopherol, and IFN- α on oral and laryngeal IEN lesions, revealed that only 14% (one of seven) of the oral dysplastic lesions showed partial histologic regression at the completion of the 12-month study, with 45% (5 of 11) demonstrating either partial or complete regression at the intermediate 6th month assessment (36). As the rates of histologic regression were higher in the laryngeal lesions, the investigators speculated that the more recalcitrant oral cavity lesions had sustained different, potentially greater, molecular perturbations (36). Similarly, another clinical trial which evaluated an ONXY-15-containing mouthwash that targeted p53-defective epithelial cells reported a 37% histologic regression rate (37).

Microarray analyses revealed a consistent down-regulation in genes associated with RNA processing, intracellular signaling, and antiapoptotic and proliferative pathways. As indicated by the number of genes affected, the greatest reduction occurred in RNA

processing genes, which could ultimately affect both transcription and translation (38). Notably, several putative tumor-promoting genes showed posttreatment down-regulation including heterogeneous ribonucleotide protein A1 (hnRNP A1). *hnRNP A1* functions in diverse biochemical interactions that include an overall regulation of transcription, augmentation of telomerase activity, and increased I κ B α degradation resulting in nuclear factor κ B (NF κ B) activation (38). The other tumor-associated genes showed reduced expression function in integrin-associated cell interactions (*LGALS8*), facilitation of chromosomal rearrangement (*RNASET2*), and inhibition of apoptosis (*CFLAR*). These microarray data suggest that FBR treatment diminishes overall transcriptional activity, resulting in less biochemically active cells. Indeed, modulation towards more differentiated, less proliferative gene expression profiles were observed in a subset of patients following gel application. As previous oral cavity microarray studies have focused on obtaining "signature" gene expression profiles of normal, premalignant and malignant oral tissues in the absence of treatment, direct comparisons with our study are not feasible (34, 35, 39). In a recent esophageal chemoprevention trial, Joshi and colleagues evaluated pretreatment and posttreatment gene expression profiles in histologically normal esophageal tissues in 29 patients with premalignant esophageal lesions and identified

Table 4. Summarized data from black raspberry gel clinical trials

Patient no.	RT-PCR changes ≥ 2 -fold in a therapeutic direction (16 genes analyzed)	IEN epithelial COX-2 protein	IEN epithelial NOS protein	Effect of treatment on histopathology	Reversal(s) of LOH*	Change in MVD (%)	Overall therapeutic responses (%)
1	1	Decrease (-40.0%)	Decrease (-13.1%)	Decrease (1 grade)	4 of 4	Not conducted [†]	8 of 23 (34.8)
2	9	Decrease (-4.0%)	Decrease (-27.7%)	Decrease (1 grade)	0 of 1	-67.3	12 of 20 (60.0) ^a
3	4	Decrease (-19%)	Decrease (-11.0)	Decrease (1 grade)	0 of 1	-4.9	7 of 20 (35.0) ^b
5	5	Increase (+3.0%)	Increase (+42.3%)	Decrease (1 grade)	0 of 2	Not conducted [†]	6 of 21 (28.6)
6	3	Decrease (-3.0%)	Decrease (-29.0%)	No change	0 of 0	Not conducted [†]	5 of 19 (26.3)
7	5	Decrease (-24.0%)	Increase (+22.7%)	No change	3 of 6	-38.4	9 of 25 (36.0) ^c
8	5	Decrease (-43.0%)	Decrease (-32.8%)	Increase (3 grades)	2 of 11	Not conducted [†]	9 of 30 (30.0)
9	6	Decrease (-30.0%)	Decrease (-24.1%)	Decrease (1 grade)	0 of 0	Not conducted [†]	9 of 19 (47.4)
10	3	Decrease (-1.2%)	Decrease (-3.0%)	Decrease (2 grades)	5 of 6	-2.9	11 of 25 (44.0) ^d
11	5	Decrease (-26.0%)	Increase (+17.6%)	Increase (1 grade)	2 of 8	Not conducted [†]	8 of 27 (29.6)
12	8	Increase (+0.4%)	Decrease (-16.0%)	No change	1 of 2	Not conducted [†]	10 of 21 (47.6)
13	6	Decrease (-19.0%)	Increase (+13.0%)	No change	1 of 2	+44.1	8 of 21 (38.1) ^h
14	5	Decrease (-18.0%)	Decrease (-8.2%)	Decrease (2 grades)	0 of 0	-4.4	8 of 19 (42.1) ^e
15	4	Increase (+83.0%)	Increase (+11.8%)	No change	0 of 0	-28.9	4 of 19 (21.1) ^f
17	2	Decrease (-38.3%)	Increase (+9.7%)	Increase	2 of 4	Not conducted [†]	5 of 23 (21.7)
18	4	Decrease (-76.1%)	Decrease (-29.0%)	No change	0 of 4	+10.1	6 of 23 (26.1) ⁱ
19	4	Decrease (-51.7%)	Decrease (-90.0%)	Increase (1 grade)	0 of 0	+7.7	6 of 19 (31.6) ^j
20	4	Decrease (-88.9%)	Decrease (-38.0%)	No change	Not conducted [†]	-19.8	6 of 19 (31.6) ^g
21	4	Decrease (-85.0%)	Increase (+83.0%)	No change	Not conducted [†]	+12.0	5 of 19 (26.3) ^k
22	5	Decrease (-25.2%)	Increase (+177.0%)	No change	Not conducted [†]	Not conducted [†]	6 of 19 (31.6)
		Mean = -25.3% \pm 8.3 SE ($P < 0.005$)	Mean = 2.8% \pm 12.1 SE ($P = 0.53$)	Decrease = 35%			High (>45%) = 3
		Decrease = 85%	Decrease = 60%	Increase = 20%			Mid (>30-44%) = 9
		Increase = 15%	Increase = 40%	Stable = 45%			Low ($\leq 30\%$) = 8

*Shumway et al. (31).

[†] Not conducted due to insufficient tissue.

Figure 2. Eleven clinical trial participants retained sufficient pretreatment and posttreatment tissues for the evaluation of the effects of berry gel on MVD. **A**, seven of the 11 participants showed posttreatment decreases, with four participants showing MVD reductions that ranged from 19.8% to 67.3%. **B**, pretreatment and posttreatment photomicrographs of patient no. 2. This individual showed the highest overall therapeutic response rate of 60%, including a decrease in lesional histologic grade apparent in the H&E-stained sections (pretreatment diagnosis—mild dysplasia; posttreatment diagnosis—atyphia) and a 67.3% reduction in MVD, as noted in the pretreatment and posttreatment CD34 sections (all photomicrographs taken at $\times 100$ image scale using an Olympus BX51 microscope equipped with a Nikon DS-Fi1 digital camera).



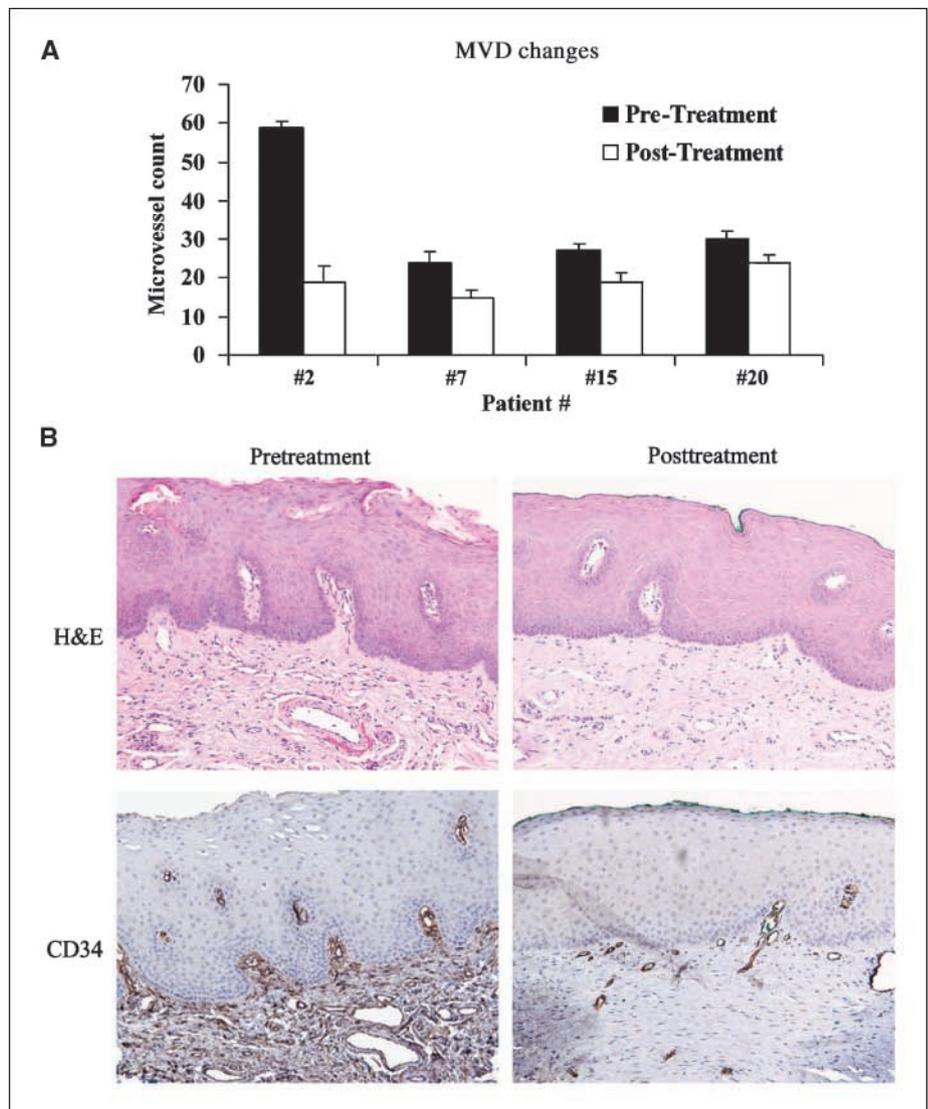

modified expression of 15 genes (40). Ten of these genes, which were associated with inflammation and immune suppression, showed up-regulation during lesional progression, whereas the expression of five genes associated with immune stimulation increased with regression (40).

Our RT-PCR analyses revealed a large interpatient response range. Provided the outbred human population, heterogeneity among premalignant lesions, and complexity of gene regulation, these data were not surprising. Previous studies from our laboratories provide mechanistic insights as to how FBR could modulate oral IEN gene expression and induce the observed downstream effects (19–26). Huang and colleagues showed that a FBR methanol extract reduced activator protein 1 (AP-1) activation by targeting mitogen-associated protein kinase pathways including ERKs, JNKs, and p38K, and also suppressed NF κ B activation by inhibiting I κ B α phosphorylation (21). Notably, three potentially protumorigenic genes, i.e., *COX-2*, *iNOS*, and *VEGF*, all have NF κ B-binding sites (40). Furthermore, AP-1 activation is associated with up-regulation of *COX-2* and *VEGF* (41). Our observed posttreatment decreases in *COX-2* and *iNOS* proteins, and the

reduction of vascular densities, are therefore consistent with FBR's suppression of AP-1 and NF κ B activation. The methanol FBR extract also inhibited the activation of a key cell survival and proangiogenic signaling pathway, i.e., phosphoinositide-3-kinase/Akt (19). Additional studies, which showed that an ethanol FBR extract reduced VEGF production and increased the functional activities of caspase 3 and keratinocyte-specific transglutaminase in human oral SCC cells, showed FBR's downstream effects on apoptotic, differentiation, and angiogenic proteins (22).

The majority of IEN patients showed decreases in epithelial *COX-2* and *iNOS* proteins following treatment. These data are consistent with our previous results which showed that dietary FBR administration reduced *COX-2* and *iNOS* proteins in a rat esophageal cancer model (26). Questions arise, however, regarding what extent of decreases are pathophysiologically significant. Perhaps equally or potentially more important, are the *COX-2* and *iNOS* enzyme levels relative to the reactive species degrading enzymes within critical cell populations. High *COX-2* and *iNOS* activities in rapidly dividing cells, such as the transient amplifying cell population, or in the stem cell pool, have the potential to

induce consequential, tumor-promoting nuclear and mitochondrial mutations (7, 12). Furthermore, high production of prostanoids and reactive nitrogen species by cells in communication with the underlying connective tissue facilitates angiogenesis (7, 12). Our MVD results did not reveal any clear associations between the treatment effects on VEGF expression and the corresponding MVD. These data likely reflect the varied factors associated with angiogenesis, including multiple VEGF splice variants which may have varying biological efficacies, translational and posttranslational modifications of proangiogenic proteins, local levels of proangiogenic factors, and the requirement for activated endothelial cells (42).

The extent of therapeutic efficacy necessary to be deemed a positive outcome in human clinical trials remains to be defined. A recent oral IEN clinical trial stipulated a priori that their tested agent would be considered active if 14.3% of their patients showed a positive response (43). Our clinical trial results identify a subset of high therapeutic responders, and also indicated that 60% of our patients showed a >30% positive response rate. Several factors such as sustainability and penetration of compounds at the treatment site and compound stabilization or metabolic bioactivation at the target tissues all likely affect clinical outcomes. It is also feasible that an optimized dose or dosing schedule may improve our therapeutic responses. Our follow-up data, which implies that longer duration treatment will likely be necessary for patients with oral IEN, emphasizes the need to identify both effective and well-tolerated agents.

Previous oral IEN clinical trials have relied primarily on systemic agent administration, resulting in some toxicities and concerns regarding sufficient agent availability at the treatment site (36,

43–45). Although local delivery via a mouthwash was recently used in an oral IEN trial, this study was discontinued after a patient developed circulating antibodies to the adenovirus vector (37). Aspects of this current study, i.e., the local delivery of naturally derived chemopreventives, have modified the oral IEN chemoprevention paradigm. Finally, although this trial should be considered exploratory due to its modest size and relatively short duration, therapeutically promising data have been obtained.

Disclosure of Potential Conflicts of Interest

Dr. Russell Mumper is a co-Founder and Director of NanoMed Pharmaceuticals, and Dr. Susan Mallery is a member of NanoMed's Scientific Advisory Board. At the present time, NanoMed is negotiating with Ohio State University and The University of Kentucky to obtain an exclusive license agreement to the gel technology described in this report. NanoMed also has an awarded STTR grant in which Dr. Mallery is the PI. The subject of the awarded STTR is related to the topic of the gel technology; however, no data of any kind funded via the STTR is contained in the current article. Importantly, all of the data and studies described in the current report were planned, completed, and funded independently of NanoMed. The other authors disclosed no potential conflicts of interest.

Acknowledgments

Received 2/14/2008; revised 3/26/2008; accepted 3/31/2008.

Grant support: NIH/National Cancer Institute grant R21 CA111210 (S.R. Mallery), Ohio Division of the American Cancer Society Research Fellowship (J.C. Zwick and B.S. Shumway), USDA 38903-03560 (G.D. Stoner).

The costs of publication of this article were defrayed in part by the payment of page charges. This article must therefore be hereby marked *advertisement* in accordance with 18 U.S.C. Section 1734 solely to indicate this fact.

We wish to express our appreciation to Mary Lloyd for preparing the histologic sections used for the immunohistochemistry and MVD analyses and to David Newsome, Director of the Functional Genomics Core Facility at the Nationwide Children's Hospital and Research Institute, Columbus, OH, for conduction of the microarray analyses.

References

- Jamal A, Siegle R, Ward E, Murray T, Xu J, Thun MJ. Cancer statistics, 2007. *CA Cancer J Clin* 2007;57:43–66.
- Menzin J, Lines LM, Manning LN. The economics of squamous cell carcinoma of the head and neck. *Curr Opin Otolaryngol Head Neck Surg* 2007;15:68–73.
- Lang K, Menzin J, Earle CC, et al. The economic cost of squamous cell cancer of the head and neck: findings from linked SEER-Medicare data. *Arch Otolaryngol Head Neck Surg* 2004;130:1269–75.
- Scully D, Bagan JV. Recent advances in oral oncology. *Oral Oncol* 2007;43:10–115.
- Hobbs CG, Sterne JA, Bailey M, Heyderman RS, Birchall MA, Thomas SJ. Human papillomavirus and head and neck cancer: a systematic review and meta-analysis. *Clin Otolaryngol* 2006;31:259–66.
- Kawanishi S, Hiraku Y, Pinaor S, Ma N. Oxidative and nitrate DNA damage in animals and patients with inflammatory diseases in relation to inflammation-related carcinogenesis. *Biol Chem* 2006;387:365–72.
- Mann JR, Blacklund MG, DuBois RN. Mechanisms of disease: inflammatory mediators and cancer prevention. *Nat Clin Pract Oncol* 2005;2:202–10.
- Chan G, Boyle JO, Yang EK, et al. Cyclooxygenase-2 expression is up-regulated in squamous cell carcinoma of the head and neck. *Cancer Res* 1999;59:991–4.
- Gallo O, Masini E, Bianchi B, Bruschi L, Paglierani M, Franchi A. Prognostic significance of cyclooxygenase-2 pathway and angiogenesis in head and neck squamous cell carcinoma. *Hum Pathol* 2002;33:708–14.
- Connelly ST, Macabeo-Ong M, Dekker N, Jordan RC, Schmidt BL. Increased nitric oxide levels and iNOS over-expression in oral squamous cell carcinoma. *Oral Oncol* 2005;41:261–7.
- Federico A, Morgillo F, Tuccillo C, Ciardiello F, Loguercio C. Chronic inflammation and oxidative stress in human carcinogenesis. *Int J Cancer* 2007;121:2381–6.
- Prescott SM, Fitzpatrick FA. Cyclooxygenase-2 and carcinogenesis. *Biochim Biophys Acta* 2000;1470:M69–78.
- Kroll J, Waltenberger J. A novel function of VEGF receptor-2 (KDR): rapid release of nitric oxide in response to VEGF-A stimulation in endothelial cells. *Biochem Biophys Res Commun* 1999;265:636–9.
- Ziche M, Parenti A, Ledda F, et al. Nitric oxide promotes proliferation and plasminogen activator production by coronary venular endothelium through endogenous bFGF. *Circ Res* 1997;80:845–52.
- Salvemini D. Regulation of cyclooxygenase enzymes by nitric oxide. *Cell Mol Life Sci* 1997;53:576–82.
- Neville BW, Day TA. Oral cancer and precancerous lesions. *CA Cancer J Clin* 2002;52:195–215.
- Scuibba JJ. Oral leukoplakia. *Crit Rev Oral Biol Med* 1995;6:147–60.
- Lumerman H, Freedman P, Kerpel S. Oral epithelial dysplasia and the development of invasive squamous cell carcinoma. *Oral Surg Oral Med Oral Pathol Oral Radiol Endod* 1995;79:321–9.
- Huang C, Li J, Song L, et al. Black raspberry extracts inhibit Benzo(a)pyrene diol-epoxide induced activator protein 1 activation and VEGF transcription by targeting the phosphatidylinositol 3-kinase/Akt pathway. *Cancer Res* 2006;66:581–7.
- Xue H, Aziz RM, Sun N, et al. Inhibition of cellular transformation by berry extracts. *Carcinogenesis* 2001;22:351–6. Erratum in: *Carcinogenesis* 2001;22:831–3.
- Huang C, Huang Y, Li J, et al. Inhibition of benzo(a)pyrene diol-epoxide-induced transactivation of activated protein 1 and nuclear factor κ B by black raspberry extracts. *Cancer Res* 2002;62:6857–63.
- Rodrigo KA, Rawal Y, Renner RJ, et al. Suppression of the tumorigenic phenotype in human oral squamous cell carcinoma cells by an ethanol extract derived from freeze-dried black raspberries. *Nutr Cancer* 2006;54:58–68.
- Casto BC, Kresty LA, Kraly CL, et al. Chemoprevention of oral cancer by black raspberries. *Anticancer Res* 2002;22:4005–15.
- Kresty LA, Morse MA, Morgan C, et al. Chemoprevention of esophageal tumorigenesis by dietary administration of lyophilized black raspberries. *Cancer Res* 2001;61:112–9.
- Chen T, Rose ME, Hwang H, Nines RG, Stoner GD. Black raspberries inhibit N-nitrosomethylbenzylamine (NMBA)-induced angiogenesis in rat esophagus parallel to the suppression of COX-2 and iNOS. *Carcinogenesis* 2006;27:2301–7.
- Chen T, Hwang H, Rose ME, Nines RG, Stoner GD. Chemopreventive properties of black raspberries in N-nitrosomethylbenzylamine-induced rat esophageal tumorigenesis: down-regulation of cyclooxygenase-2, inducible nitric oxide synthase, and c-Jun. *Cancer Res* 2006;66:2853–9.
- Stoner GD, Sardo C, Apseloff G, et al. Pharmacokinetics of anthocyanins and ellagic acid in healthy volunteers fed freeze-dried black raspberries daily for 7 days. *J Clin Pharmacol* 2005;45:1153–64.
- Kresty LA, Frankel WL, Hammond CD, et al. Transitioning from preclinical to clinical chemopreventive assessments of lyophilized black raspberries: interim results show berries modulate markers of oxidative stress in Barrett's esophagus patients. *Nutr Cancer* 2006;54:148–56.
- Tian Q, Giusti MM, Stoner GD, et al. Urinary

- excretion of black raspberry (*Rubus occidentalis*) anthocyanins and their metabolites. *J Agric Food Chem* 2006;22:1467-72.
30. Mallery SR, Stoner GD, Larsen PE, et al. Formulation and *in-vitro* and *in-vivo* evaluation of a mucoadhesive gel containing freeze dried black raspberries: implications for oral cancer chemoprevention. *Pharm Res* 2007; 24:728-37.
31. Shumway BS, Kresty LA, Larsen PE, et al. Effects of a topically applied bioadhesive berry gel on loss of heterozygosity indices in premalignant oral lesions. *Clin Cancer Res* 2008;14:2421-30.
32. Dutton A, Young LS, Murray PG. The role of cellular FLICE inhibitory protein (c-FLIP) in the pathogenesis and treatment of cancer. *Expert Opin Ther Targets* 2006; 10:27-35.
33. Bidon-Wagner N, Le Pennec JP. Human galectin-8 isoforms and cancer. *Glycoconj J* 2004;19:557-63.
34. El Nagggar AK, Kin HW, Clayman L, et al. Differential expression profiling of head and neck squamous carcinoma: significance in their phenotypic and biological classification. *Oncogene* 2002;21:8206-19.
35. Menezes E, Cheng C, Farwell DG, et al. Transcription expression profiles of oral squamous cell carcinomas. *Cancer* 2002;95:482-94.
36. Papadimitrakopoulou VA, Clayman GL, Shin DM, et al. Biochemoprevention for dysplastic lesions of the upper aerodigestive tract. *Arch Otolaryngol Head Neck Surg* 1999;125:1083-9.
37. Rudin CM, Cohen EE, Papadimitrakopoulou VA, et al. An attenuated adenovirus, ONYX-015, as mouthwash therapy for premalignant oral dysplasia. *J Clin Oncol* 2003;21:4546-52.
38. Carpenter B, Mac Kay C, Alnabulsi A, et al. The roles of heterogeneous nuclear ribonucleoproteins in tumour development and progression. *Biochem Biophys Acta* 2006;1765:85-100.
39. Ha PK, Benoit NE, Yochem R, et al. A Transcription progression model for head and neck cancer. *Clin Cancer Res* 2003;9:3058-64.
40. Joshi N, Hohnson LL, Wei WQ, et al. Gene expression differences in normal esophageal mucosa associated with regression and progression of mild and moderate squamous dysplasia in a high-risk Chinese population. *Cancer Res* 2006;66:6851-60.
41. Aggarwal BB, Shishodia S. Molecular targets of dietary agents for prevention and therapy of cancer. *Biochem Pharmacol* 2006;71:1397-421.
42. Otrrock ZK, Mahfouz RA, Makaren JA, Shamseddine AI. Understanding the biology of angiogenesis: review of the most important molecular mechanisms. *Blood Cells Mol Dis* 2007;39:212-20.
43. Lippman SM, Lee JJ, Martin JW, et al. Fenretinide activity in retinoid-resistant oral leukoplakia. *Clin Cancer Res* 2006;12:3109-14.
44. Toma S, Benso S, Albanese E, et al. Treatment of oral leukoplakia with β -carotene. *Oncology* 1992;49:77-81.
45. Lippman SM, Batsakis JG, Toth BB, et al. Comparison of low-dose isotretinoin with β carotene to prevent oral carcinogenesis. *N Engl J Med* 1993;328:15-20.

Cancer Research

The Journal of Cancer Research (1916–1930) | The American Journal of Cancer (1931–1940)

Topical Application of a Bioadhesive Black Raspberry Gel Modulates Gene Expression and Reduces Cyclooxygenase 2 Protein in Human Premalignant Oral Lesions

Susan R. Mallery, Jared C. Zwick, Ping Pei, et al.

Cancer Res 2008;68:4945-4957.

Updated version Access the most recent version of this article at:
<http://cancerres.aacrjournals.org/content/68/12/4945>

Cited articles This article cites 44 articles, 12 of which you can access for free at:
<http://cancerres.aacrjournals.org/content/68/12/4945.full.html#ref-list-1>

Citing articles This article has been cited by 11 HighWire-hosted articles. Access the articles at:
</content/68/12/4945.full.html#related-urls>

E-mail alerts [Sign up to receive free email-alerts](#) related to this article or journal.

Reprints and Subscriptions To order reprints of this article or to subscribe to the journal, contact the AACR Publications Department at pubs@aacr.org.

Permissions To request permission to re-use all or part of this article, contact the AACR Publications Department at permissions@aacr.org.