

Neosporosis in a white rhinoceros (*Ceratotherium simum*) calf

J H Williams^a, I Espie^b, E van Wilpe^c and A Matthee^b

ABSTRACT

A 16-day-old white rhinoceros calf died suddenly while in excellent condition and showing no obvious previous clinical signs. It was the 9th calf of a mature female kept free-ranging with 11 other rhinoceros as well as various other game species on a 2000 hectare game breeding centre adjacent to the town of Lichtenburg and outlying cattle farmlands in the Northern Province. At *post mortem* examination, death was ascribed to heart failure. There was marked multifocal to coalescing subacute parasitic myocarditis with numerous protozoan bradyzoite cysts and free tachyzoites present amongst the predominantly round cell inflammatory infiltrate. The coccidian was positively identified as *Neospora* sp. using both polyclonal and murine monoclonal *Neospora caninum* antibody immunohistochemistry in the avidin-biotin technique. The parasites stained poorly with *Toxoplasma gondii*-specific immunoperoxidase staining. Ultrastructurally, a section of a bradyzoite-containing cyst, as well as tachyzoites, were largely but not totally consistent with those described for *Neospora caninum*. The dam showed no sign of illness. Neosporosis affecting white rhinoceros (*Ceratotherium simum*) has not previously been reported. A summarised overview of neosporosis from selected publications and a recent review is given.

Key words: *Ceratotherium*, congenital, immunohistochemistry, myocarditis, *Neospora*, neosporosis, *Perrisodactyla*, protozoa, rhino, ultrastructure, white rhinoceros.

Williams J H, Espie I, Van Wilpe E, Matthee A **Neosporosis in a white rhinoceros (*Ceratotherium simum*) calf.** *Journal of the South African Veterinary Association* (2002) 73(1): 38–43. Department of Pathology, Faculty of Veterinary Science, University of Pretoria, Onderstepoort, 0110 South Africa.

INTRODUCTION

Neosporosis has recently been reviewed with special reference to advances in the life cycle and biology⁵, and since the first report of the disease in 1984¹, over 250 publications have appeared. An earlier review in 1996⁶ covered its history and biology in detail. Neosporosis has become an important multisystemic disease affecting especially cattle and dogs, and dogs have been found to shed oocysts in faeces, thus confirming the coccidian nature of the life cycle, as well as proving that dogs can serve as both intermediate and definitive hosts. *Neospora caninum* is the type species of the genus. Other animal species in which natural infection has been reported are horses^{3,7–9,15,16,18}, sheep, goats and California black-tailed deer⁵. Antibodies to *N. caninum* have been demonstrated in sera of naturally exposed water buffalo, coyotes, red foxes and camels⁵, as well as in a small percentage of non-domestic captive and free-ranging felids from southern Africa, screened by the

indirect fluorescent antibody test for both *Toxoplasma gondii* and *Neospora caninum*⁷. In the series of 68 felids tested, comprising 41 lions, 4 leopards and 23 cheetahs from a range of game reserves, national parks, 2 zoos and the De Wildt Cheetah Reserve, in South Africa as well as neighbouring Botswana and Namibia, 3 lions from the Kruger National Park and 1 cheetah from De Wildt (5.9 % of the 68 animals sampled) tested positive for both *T. gondii* and *N. caninum* antibodies. *N. caninum* titres ranged from 1:50 to 1:200. None of the animals tested in the series showed any clinical signs of disease. Fifty (74 %) of the 68 felids were serologically positive for *Toxoplasma gondii*. Neosporosis has been reported in dogs and aborted twin calves in South Africa^{10–12}, and in cattle in Zimbabwe^{13,21}.

CASE HISTORY

A female white rhinoceros calf was born in June 2000 to a healthy mature adult (30–35 years of age) dam that had been transported from a KwaZulu-Natal Park to Lichtenburg in Northern Province in September 1976. She had previously given birth to approximately 8 normal calves while resident at the Lichtenburg Game Breeding Centre, which belongs to

the National Zoological Gardens of South Africa (Pretoria). This female is one of 12 free-ranging rhinoceros that share a 2000 hectare camp with other species such as warthog, jackal, yellow mongoose, rodents, eland, springbok, impala, zebra, gemsbok, blue wildebeest, ground squirrel, porcupine, genet, springhare and scrub hare. There are no serval, caracal or hyaena (spotted or brown) in the camp. The camp comprises mainly grassland, but has a small thicket of *Acacia karoo* thorn-trees. It is fenced with a 1-m high diamond-mesh fence with steel wire up to 2.4 m, topped by approximately 3 strands of barbed wire. Stones are placed along the outer base of the fence in an attempt to prevent animals from digging, but this does not stop jackal, warthog and possibly other species from crossing the boundary. The camp is surrounded on 3 sides by farmland with cattle, but there is a 5–7 strand barbed wire fence 3 m away from the game fence to prevent contact. One side is bordered by a wetland and a suburb of Lichtenburg. In an adjacent 2000 ha camp there are up to 25 domestic horses plus game species such as black wildebeest, tsessebe and others, with the prime aim of preventing interbreeding between closely-related species. On occasion, the manager of the breeding centre has found and removed dogs that have managed to enter the rhinoceros camp from the adjacent suburb. There have also been occasional incidents of farmers cutting the fence outside the game fence to allow cattle access to grazing in the separating zone. There are communal water points within the camp, constructed of cement and stone, supplied by borehole water. There are also water pipelines to the town that cross the camp and occasionally develop leaks.

During an approximately 2-year period preceding the birth of the calf described in this case report, 2 other rhinoceros calves from different dams and both approximately 11 months of age died on separate occasions. One was too decomposed for *post mortem* examination by the time it was found, and the other was autopsied but no diagnosis was made.

The calf described in this report was born in the camp and was regularly monitored after birth. It was in excellent condi-

^aDepartment of Pathology, Faculty of Veterinary Science, University of Pretoria, Onderstepoort, 0110 South Africa.

^bNational Zoological Gardens of South Africa, PO Box 754, Pretoria, 0001 South Africa.

^cEM Unit, Faculty of Veterinary Science, University of Pretoria, Onderstepoort, 0110 South Africa.

Received: May 2001. Accepted: November 2001.

tion and showed no signs of illness until it was unexpectedly found dead. As soon as the mother had moved away from the dead calf, after several hours, a *post mortem* examination was conducted by a veterinary practitioner from Lichtenburg. He found a massively enlarged heart due to hypertrophy, with lesions indicating heart failure, namely generalised cyanosis with pulmonary and hepatic congestion and oedema. Samples of myocardium, liver, lung and kidney were placed in 10 % formalin for histopathological examination.

Microscopic findings

Light microscopic examination of tissues stained with haematoxylin and eosin (HE), revealed marked multifocal to diffuse myocarditis with disruption and disintegration of some myofibres and separation of most myofibres by inflammatory cells consisting predominantly of macrophages interspersed with plasma cells and lymphocytes and variable numbers of neutrophils. An inciting cause was not evident with HE staining. Immunohistochemistry was undertaken using antibodies to encephalomyocarditis virus, with negative result. Acid-fast staining (Ziehl-Nielsen) and Gram staining were equally unenlightening. With Giemsa staining, protozoan-like cysts and free organisms were more easily visualised multifocally within myocardial fibres as well as between them amongst the inflammatory cells.

Immunohistochemical staining (IHC) using the avidin-biotin technique¹⁴ for *Toxoplasma gondii* stained the organisms only faintly compared with the known positive *Toxoplasma* control section. Both polyclonal and monoclonal antibodies to *Neospora caninum* stained the scattered cysts, clumps and individual organisms crisply and clearly (Figs 1, 2) like the organisms of the known positive *Neospora* control section that was stained simultaneously. The individual organisms appeared round (these probably sectioned across their short axis) to oval, with the oval parasites of the same approximate length as the diameter of the formalin-fixed erythrocytes in the same sections. Cysts contained varying numbers of bradyzoites and were thin-walled (cyst wall only just visible as a thin membrane surrounding the organisms) on light microscopy.

Other HE-stained organs examined microscopically revealed mild renal congestion, marked diffuse pulmonary congestion and oedema, a few scattered intra-alveolar macrophages, as well as mild vascular neutrophilic leucostasis, and partial atelectasis of some lung

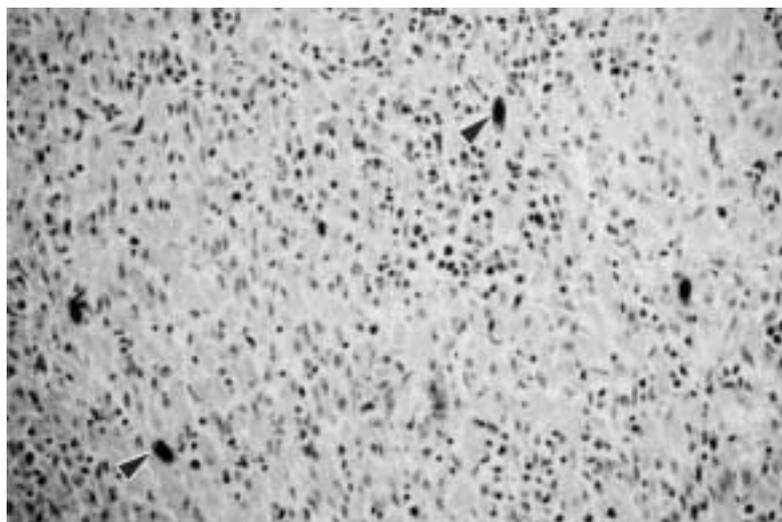

Fig. 1: Low magnification of immunohistochemically-stained section of rhino calf myocardium showing positive intra-cellular clumps/cysts of *Neospora caninum* (arrowheads).

lobules with aeration of adjacent lobules. The liver showed marked pericentral sinusoid and central vein congestion and distension, mild centrilobular fibrosis, and either compression or acute single cell necrosis of pericentral hepatocytes, disrupting the normal hepatic lobular architecture. There was also mild to moderate vascular neutrophil and monocyte leucostasis.

Ultrastructural findings

Formalin-fixed myocardial tissue was post-fixed in 1 % osmium tetroxide, rinsed in buffer, dehydrated in ethanol, and embedded in epoxy resin. Ultrathin sections were stained with uranyl acetate and lead citrate and examined in a Philips CM10 transmission electron microscope at 80 kV. Ultrastructural examination revealed intracellular tachyzoites as well as encysted bradyzoites. The tachyzoites were lying free within the host cell cytoplasm and the longitudinally sectioned

ones measured $4.8 \times 0.2 \mu\text{m}$. They contained a subterminal nucleus, moderately electron-dense rhoptries, micronemes, dense granules, lipid bodies, mitochondria and vesiculo-membranous organelles in their cytoplasm and they multiplied by endodyogeny (Figs 3, 4, 5).

Only cross-sections of bradyzoites were found in the ultrathin sections and these revealed dense granules, rhoptries, amylopectin granules, micronemes which in some sections were arranged perpendicular to the zoite pellicle and a nucleus within the cytoplasm. The bradyzoites were surrounded by a $0.34 \mu\text{m}$ fairly evenly-thick cyst wall that consisted of a parasitophorous vacuolar membrane and a thick underlying granular layer (Fig. 6).

DISCUSSION

The ultrastructural features of the protozoal organisms reported here were largely but not completely consistent

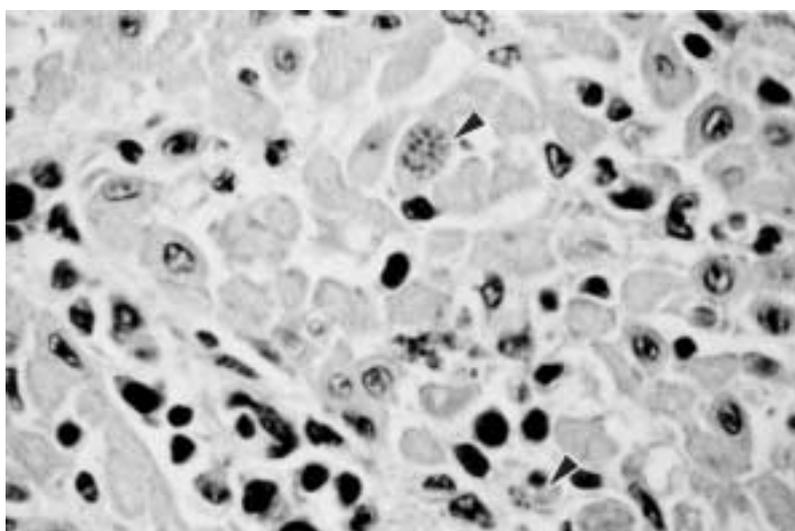

Fig. 2: High dry magnification of immunohistochemically-stained *Neospora* tachyzoites in the myocardium (arrowheads) with a predominantly round-cell myocarditis.

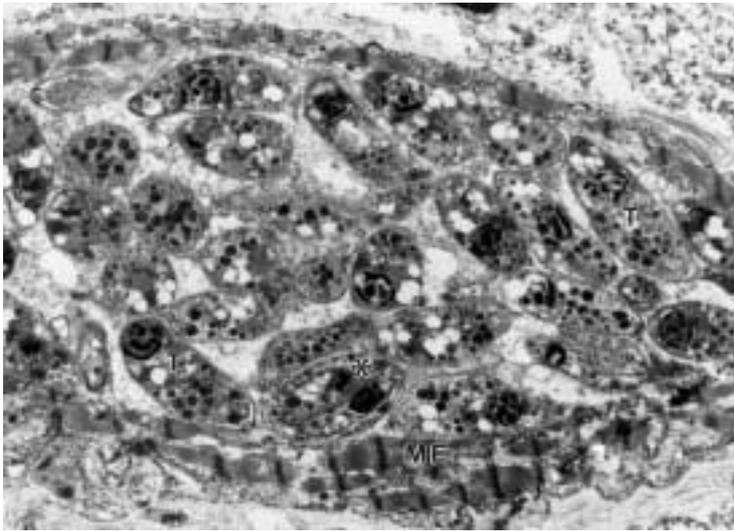

Fig. 3: Low-magnification electron micrograph of intramyocardial tachyzoites (T). Note a dividing zoite (*). MF = myofibril. x8775.

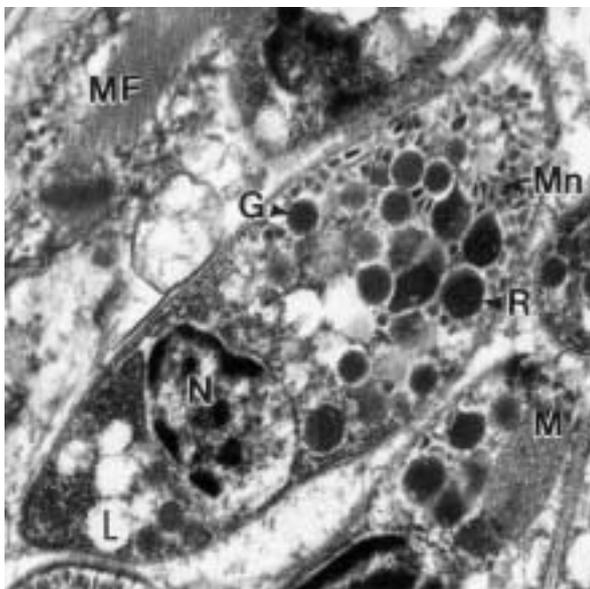

Fig. 4: Tachyzoite containing a subterminal nucleus (N), lipid bodies (L), dense granules (G), rhoptries (R), micronemes (Mn). Mitochondria (M) in adjacent tachyzoite. MF = myofibril. x21 845.

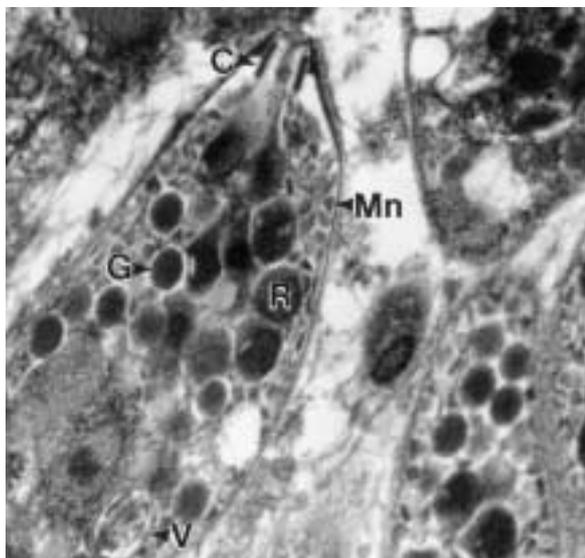

Fig. 5: Tachyzoite showing a conoid (C) and a vesiculo-membranous organelle (V). R = rhoptries, G = dense granules, Mn = micronemes. x23 571.

with those described for *Neospora caninum*¹⁹, showing possible overlap with *Toxoplasma gondii* in the smooth nature and thinness of the cyst wall and also the fact that the rhoptries were not completely electron-dense although the internal structure was very dark and indistinct (Fig. 7), unlike the rhoptries typical of *Toxoplasma gondii* which are clearly labyrinthine¹⁹. The distinct staining with polyclonal as well as monoclonal antibody to *Neospora caninum* as opposed to pale staining with *Toxoplasma gondii* immunohistochemistry, suggests that the parasite is a species of *Neospora*.

Rhinoceroses are related to wild and domestic Equidae, all being of the order Perissodactyla (odd-toed ungulates). The parasite in horses has recently been proposed to be another species, namely *Neospora hughesi*, based primarily on molecular differences, as well as smaller sizes of tissue cysts and bradyzoites¹⁷. Whether both *N. caninum* and *N. hughesi* occur in horses is unknown. A recent study in horses slaughtered in the United States showed that 21 % of 296 horses had antibodies to *N. caninum*⁵. Possible differences in the *Neospora* spp. infecting rhinoceros could be the object of future investigation. The horses reported with neosporosis manifested clinically mostly with neurological signs and/or lesions and include an aborted foal⁷, a congenitally-infected female 1-month-old foal with neurological signs and blindness in both eyes¹⁵, an 11-year-old Quarter horse gelding with clinical signs of equine protozoal myeloencephalitis¹⁶ and a 20-year old horse with ataxia and antibodies to *Sarcocystis neurona* in cerebrospinal fluid by Western blot, but *N. caninum* and not *S. neurona* organisms in the CNS with IHC, light and electron microscopy⁹. A 10-year-old Appaloosa mare with chronic weight loss and anaemia that had been treated for 4 days before death with dexamethasone and penicillin was diagnosed to have visceral neosporosis when enteritis and transmural small intestinal tachyzoites as well as tachyzoites in the mesenteric lymph node were found⁸. One case that presented with acute neurological signs progressing to paraplegia, a 19-year-old Pinto mare with Cushing's disease due to a pituitary adenoma, had tissue cysts and free or clustered tachyzoites in brain, spinal cord and nerve roots (cranial and sacral), but also mild multifocal non-suppurative myocarditis with clusters of tachyzoites in myocardiocytes³. The brain of a single aborted horse foetus out of 12 equine abortions examined by PCR for *N. caninum* was positive¹⁸.

Little is known about the development

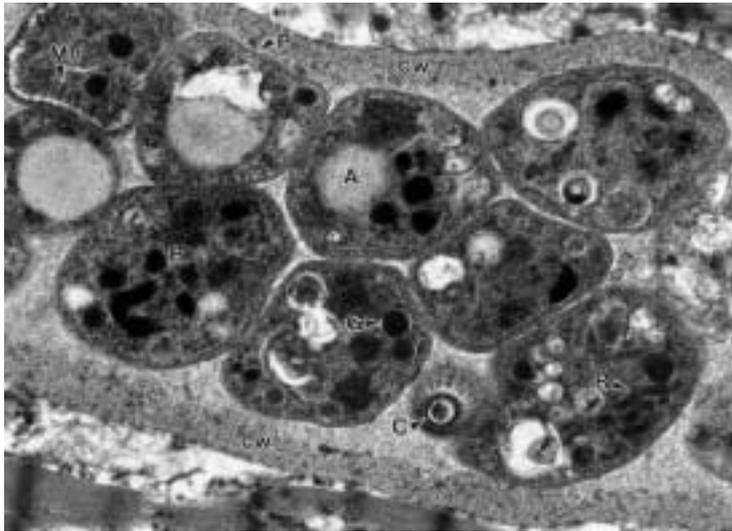

Fig 6: High-magnification electron micrograph of a portion of an intracellular cyst containing several cross-sections of bradyzoites (B). A = amylopectin granule, Cw = cyst wall, C = conoid, P = pellicle, R = rhoptries, Mn = perpendicular micronemes, G = dense granules. x29 242.

and distribution in different tissues of *N. caninum* in animals that are infected by natural routes (oral or transplacental). Tissue cysts were found in the brains of parenterally inoculated mice as early as 17 days post-inoculation⁵ and in bovine foetal brain 31 days post-inoculation of dams with tachyzoites⁵. Likewise, little is known of the oral infectivity of tissue cysts and tachyzoites for carnivores following ingestion or oral inoculation. It was discovered that only a few *N. caninum* oocysts were shed in dog faeces, and 1 in 3 dogs shedding oocysts did not seroconvert to *N. caninum*⁵. Nothing is known

to date regarding the frequency of shedding of oocysts, their survival in the environment, and whether canids other than domestic dogs are also definitive hosts for *N. caninum*⁵. Susceptible hosts may become infected by ingesting food, soil or water contaminated with *N. caninum* oocysts from dog faeces, although this has only been shown experimentally in laboratory mice to date⁵. The oocysts sporulate within the intermediate host, resulting in tissue cysts containing bradyzoites. Tachyzoites are released and transmitted through the placenta to infect the foetus. Experimentally it has been shown

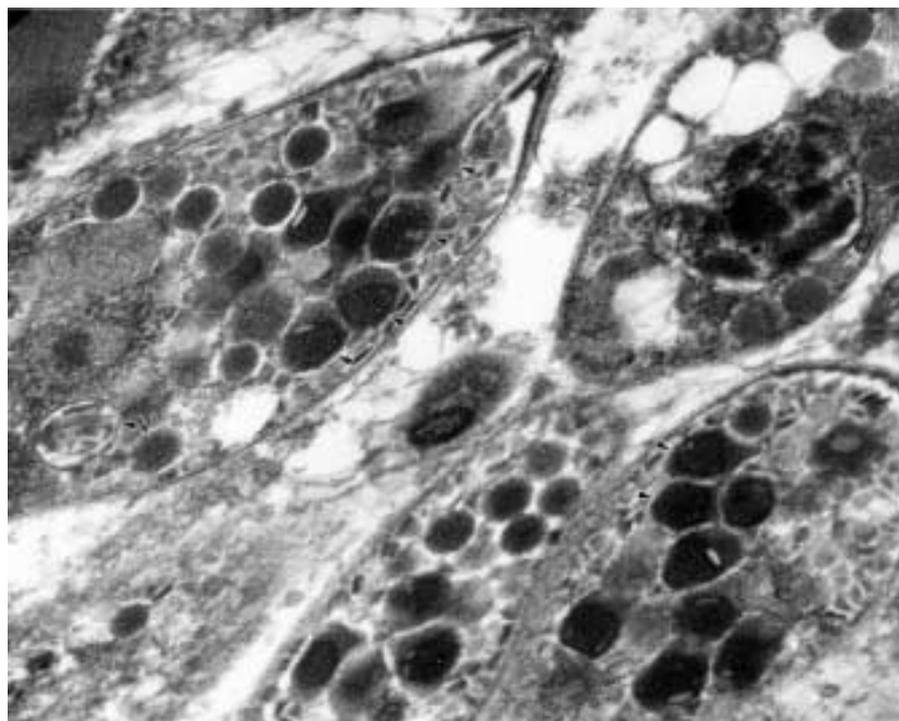

Fig. 7: Higher magnification of tachyzoite in Fig. 4 to show the internal structure of the rhoptries (arrowheads), as well as the vesiculo-membranous organelle (V).

that animals may become infected lactogenically⁵ and calves have been infected by ingestion of milk to which tachyzoites were added⁵. Congenital transmission from mother to foetus has been demonstrated in cattle, sheep, goats, mice, dogs, cats, monkeys and pigs⁵. The mechanisms of primary and repeat congenital transmission of infection are as yet unknown and it is unclear whether repeated congenital infections that occur in dogs and cattle are due to relapse of the primary infection or to reinfection⁵.

When sera of dogs were screened at a 1:50 dilution in the IFAT in 4 surveys in various countries worldwide⁵, the only country where no dogs tested positive (out of 140 dogs tested), was Kenya⁵. Seroprevalences in dogs in other countries varied from 0.2 % of 500 dogs in the Falkland Islands, to 29 % of 194 dogs tested in Italy⁵.

Vertical transmission of *Neospora caninum* is efficient in cattle and may proceed for several generations, but horizontal transmission appears to be necessary to introduce new infections into cattle herds⁵. No horizontal cow-to-cow transmission has been demonstrated in cattle. To prevent natural transmission of neosporosis from dogs to susceptible intermediate hosts, feed and water should be protected from contamination with dog faeces, and dogs should not be allowed access to aborted foetuses, foetal membranes or dead calves⁵. These preventative measures would not be possible in the wild, especially if wild canids were found to be definitive hosts of the parasite.

Diagnosis of exposure to *N. caninum* in live animals and recently-aborted foetuses can be made by identifying the presence of specific antibodies in serum by means of several serological tests, including the ELISA, IFAT and the direct agglutination test⁵. Reagents for some of these tests are available commercially. An IgG avidity ELISA with the potential to discriminate between recent and chronic infections with *N. caninum* in cattle has recently been described⁵. Examination of the foetus is necessary for a definitive diagnosis of neosporosis and ideally the whole foetus should be submitted for examination. At least samples of brain, heart and liver should be examined for histopathological changes, and body fluids or blood serum for serological evaluation. Foetal brain tissue is the most consistently affected tissue, although lesions may occur in several organs. There are no pathognomonic lesions, but the most characteristic finding is focal encephalitis with necrosis and non-suppurative inflammation. Hepatitis is more

common in epidemic rather than sporadic abortions⁵. Most aborted fetuses autolyse rapidly, but even semi-liquid brain tissue should be fixed in 10 % neutral buffered formalin for histological (HE) and immunohistochemical examination. Often only a few *N. caninum* organisms are present in autolysed tissues, and these are often not visible with HE staining. Polyclonal antibodies, monoclonal antibodies and molecular biological techniques have progressively proven useful in the diagnosis of neosporosis⁵. Three recombinant proteins of *N. caninum* have been used for the diagnosis of bovine neosporosis⁵. There is an urgent need for a commercially available *N. caninum*-specific monoclonal antibody for IHC, because polyclonal antibodies sometimes cross-react with *T. gondii*⁶. Several polymerase chain reaction (PCR) methods have been reported to detect *N. caninum* DNA⁵ and are still in the process of being critically evaluated in the diagnosis of *N. caninum*-induced abortion in cattle.

Clinical evidence of neosporosis in cows of any age is abortion from 3 months of gestation to term, with most occurring at 5–6 months gestation. Foetuses may die *in utero*, be resorbed, mummified, autolysed, stillborn, born alive but diseased, or born clinically normal but chronically infected. Abortions within a herd may be clustered, sporadic or epidemic⁵ and occur year-round. Serologically positive cows are more likely to abort than serologically negative cows⁵. Calves infected with *Neospora caninum* may be born underweight, unable to rise, and with neurological signs that may include flexion or hyper-extension of hind- and/or forelimbs, ataxia, decreased patellar reflexes, loss of conscious proprioception, and exophthalmia or an asymmetrical appearance of the eyes.

Clinical neosporosis in dogs occurs most frequently in congenitally-infected young animals⁵, with a recently reported unusual presentation in a small number of adult dogs of nodular pyogranulomatous dermatitis⁵. The outstanding feature of these adult cases was severe parasitism, with large numbers of tachyzoites present. Clinical signs in young dogs are usually a progressive ascending paralysis and polyradiculoneuritis⁴ ascribed to multifocal encephalomyelitis but polymyositis^{1,11,20} has also been reported.

Cats, mice, pigs, rats, gerbils, foxes and monkeys may be induced to be experimental intermediate hosts, in which tachyzoites and tissue cysts are the intermediate stages found, both being intracellular⁵.

It is possible in the case reported that

domestic dog faeces may have contaminated the pasture, watering points or areas around leaking pipes so that ingestion of oocysts by the dam may have occurred. Suggested modes for transmission of infection to the calf include transplacental transfer, lactogenic transfer (only proven experimentally in bovine calves so far), or possibly ingestion by the calf of oocyst-contaminated water or soil. Neosporosis has not yet been reported in wild canids, but since jackal belong to the family Canidae and domestic dogs are the only currently-known definitive hosts, it is possible that other canids may also play this role. Wild canids in the Afrotropical Region are jackals (comprising 4 *Canis* species), the wild dog (*Lycaon pictus*), the bat-eared fox (*Otocyon megalotis*), and foxes (represented by 4 *Vulpes* species). Serological surveys of wild canid species for antibodies to *Neospora caninum*, and checking wild canids that die, especially with neurological signs, for these organisms and lesions, is important in all situations where intermediate wildlife hosts experience abortions or neonatal deaths due to neosporosis. This is relevant when considering increasingly endangered or scarce potential definitive and intermediate wildlife host species in Africa. The conservation areas that currently exist are relatively scarce and restricted in size. There is frequent overlapping of game with domestic species at the boundaries of conservation areas. Especially where disruption of fences may occur due to floods, drought, theft, war, political turmoil, ignorance, and/or poor maintenance due to economics and/or lack of manpower, these factors contribute to the increasing numbers of reports of diseases affecting both wildlife and domestic animal species. If wild canids prove to be definitive hosts of *Neospora caninum*, it is possible that they would have acquired the infection from domestic dogs or cattle (if ingestion of infected meat is found to be a route of infection in carnivores). This, together with the fact that they are difficult to contain within fenced boundaries, may pose a threat to various potential wildlife intermediate host species, especially where cattle exist in close proximity to game, and if neosporosis is endemic in those cattle.

It is not yet known whether the dam of the calf in this report is serologically positive and was the source of infection for the apparently healthy calf, and if so, whether she will continue to produce infected or serologically positive calves by vertical transmission, as occurs in cattle. A serological survey of the cattle, domestic dogs, horses, wild canids and other potential intermediate hosts in and

surrounding the Lichtenburg Game Breeding Centre might bring additional information to light with regard to this emerging and as yet enigmatic disease, of which there have been few reports in Africa.

ACKNOWLEDGEMENTS

Dr L Schaap, general practitioner in Lichtenburg, who conducted the *post mortem* examination on the rhinoceros calf and took the specimens, is gratefully acknowledged for his contribution and submission of tissue specimens. We thank Mrs Marie Smit, Mrs Anna Weldhagen, Ms Joey Breedt and Mr Peter Mokonoto of the Pathology Laboratory of the Faculty of Veterinary Science at Onderstepoort for the preparation and staining of the sections, and the late Miss C Botha of the Photography Section for the preparation of the photographs.

REFERENCES

1. Bjerkås I, Mohn S F, Presthus J 1984 Unidentified cyst-forming sporozoan causing encephalomyelitis and myositis in dogs. *Zeitschrift für Parasitenkunde* 70: 271–274
2. Cheadle M A, Spencer J A, Blagburn B L 1999 Seroprevalences of *Neospora caninum* and *Toxoplasma gondii* in nondomestic felids from Southern Africa. *Journal of Zoo and Wildlife Medicine* 30: 248–253
3. Daft B M, Barr B C, Collins N, Sverlow K 1996 *Neospora* encephalomyelitis and polyradiculoneuritis in an aged mare with Cushing's disease. *Equine Veterinary Journal* 29: 240–243
4. Dubey J P 1990 *Neospora caninum*: a look at a new *Toxoplasma*-like parasite of dogs and other animals. *Compendium for the Continuing Education of Practising Veterinarians* 12: 653–663
5. Dubey J P 1999 Recent advances in *Neospora* and neosporosis. *Veterinary Parasitology* 84: 349–367
6. Dubey J P, Lindsay D S 1996 A review of *Neospora caninum* and neosporosis. *Veterinary Parasitology* 67: 1–59
7. Dubey J P, Portefield M L 1990 *Neospora caninum* (Apicomplexa) in an aborted equine fetus. *Journal of Parasitology* 76: 732–734
8. Gray M L, Harmon B G, Sales L, Dubey J P 1996 Visceral neosporosis in a 10-year-old horse. *Journal of Veterinary Diagnostic Investigation* 8: 130–133
9. Hamir A N, Tornquist S J, Gerros T C, Topper M J, Dubey J P 1998 *Neospora caninum*-associated equine protozoal myeloencephalitis. *Veterinary Parasitology* 79: 269–274
10. Jacobsen L S, Jardine J E 1993 *Neospora caninum* infection in three Labrador littermates. *Journal of the South African Veterinary Association* 64: 47–51
11. Jardine J E, Dubey J P 1992 Canine neosporosis in South Africa. *Veterinary Parasitology* 44: 291–294
12. Jardine J E, Last R D 1993 *Neospora caninum* in aborted twin calves. *Journal of the South African Veterinary Association* 64: 101–102
13. Jardine J E, Wells B H 1995 Bovine neosporosis in Zimbabwe. *Veterinary*

- Record 137: 223
14. Lindsay D S, Dubey J P 1989 Immunohistochemical diagnosis of *Neospora caninum* in tissue sections. *American Journal of Veterinary Research* 50: 1981–1983
 15. Lindsay D S, Steinberg H, Dubielzig R R, Semrad S D, Konkle D M, Miller P E, Blagburn B L 1996 Central nervous system neosporosis in a foal. *Journal of Veterinary Diagnostic Investigation* 8: 507–510
 16. Marsh A E, Barr B L, Madigan J, Lakritz J, Nordhausen R, Conrad P A 1996 Neosporosis as a cause of equine protozoal myeloencephalitis. *Journal of the American Veterinary Medical Association* 209: 1907–1913
 17. Marsh A E, Barr B C, Packham A E, Conrad P A 1998 Description of a new *Neospora* species (Protozoa: Apicomplexa: Sarcocystidae). *Journal of Parasitology* 84: 983–991
 18. Pronost S, Pitel P H, Romands S, Thulliez P, Collobert C, Fortner G 1999 *Neospora caninum*: first case in France in an aborted equine fetus. *Pratique Veterinaire Equine* 31: 111–114
 19. Speer C A, Dubey J P, McAllister M M, Blixt J A 1999 Comparative ultrastructure of tachyzoites, bradyzoites, and tissue cysts of *Neospora caninum* and *Toxoplasma gondii*. *International Journal for Parasitology* 29: 1509–1519
 20. Weissenböck H, Dubey J P, Suchy A, Sturm E 1997 Neosporosis causing encephalomalacia and myocarditis in young dogs. *Wiener Tierärztliche Monatsschrift* 84: 233–237
 21. Wells B H 1996 *Neospora*-induced abortion in a dairy herd in Zimbabwe. *Zimbabwe Veterinary Journal* 27: 9–11, 13–15

Book review — Boekresensie

Alternative and complementary veterinary medicine

Are Simeon Thoresen

2001. *Are Thoresen, Leikvollgata 31, N 3213 Sandefjord, Norway, hard cover, 544 pp., price on request from arethore@online.no, <http://home.online.no/~arethor> — ISBN 82 994172 2 8.*

This book is the 2nd edition of the original written in Norwegian. It has been translated into English by Phil Rogers MRCVS, one of Thoresen's students from Ireland. Are Simeon Thoresen graduated from the Oslo Veterinary School in 1979. Thereafter, he studied various aspects of alternative and complementary medicine, including homeopathy, acupuncture and anthroposophical medicine in various European countries as well as the USA. He uses holistic methods in his own practice. He also treats human patients holistically and gives lectures and courses on the use of complementary treatment methods.

The aim of the book is to give both professional and lay readers an understanding of the philosophy, principles and practice of holistic medicine. It is not intended as a textbook, but should rather be considered an introductory text on holistic concepts of diagnosis and therapy. Rather than advocating the use of alternative therapeutic modalities above conventional ones, the author sees conventional and alternative remedies as complementing each other in a holistic approach to health and disease. He encourages his readers to think about health and disease in a holistic way and emphasises the importance of discovering the root cause of a disease. The fundamental concept that is put forward throughout the book is that root causes of disease can be traced to imbalances of Vital Energetic Processes in the body that are precipitated by External or Internal Stressors and then manifest as Lesion-Symptom Complexes in Weak Structures of an animal/human.

The book is logically structured, with the first 3 chapters introducing the basic concepts and philosophy of holistic and complementary medicine and methods of diagnosis and therapy. The next 3 chapters are dedicated to the individual therapeutic modalities of acupuncture, homeopathy and herbal therapies respectively. Neural therapy, osteopathy, chiropractic and anthroposophical therapy are discussed together in the following chapter. Theoretical and practical thought processes are discussed followed by 'recipes' and practical treatment suggestions for specific conditions. Practical examples are interspersed in the text as illustrations of the application and efficacy of each treatment modality. A chapter that discusses the practical implementation of holistic methods in veterinary medicine is

also included. Questions of how both veterinarians and non-veterinarians should go about starting to use alternative therapeutic methods and which conditions are best suited to this approach are addressed. The final chapter discusses the importance of nutrition, environment and biorhythms in disease prevention. Once again, emphasis is placed on energies and the stimulation or balancing of body Processes.

The ideas expressed are very different from conventional medical thinking. Methods of therapy are seen as regulating and stimulating Vital Energetic Processes. Even the effect of herbal therapies is seen to be due to holistic stimulation of autoregulation mechanisms of the body rather than due to specific active compounds in the plant, as is the opinion of conventional thinkers. The author sees the combination of conventional medicine with complementary treatment as being appropriate in a holistic approach to the treatment of disease since the complementary treatment stimulates the animal's vital energies and the conventional treatment can help to alleviate the patient's symptoms without interfering with the efficacy of the complementary treatment.

The book presents a comprehensive overview of the different alternative and complementary therapies used in veterinary medicine as well as the philosophy of holistic diagnosis and therapeutics. The format and writing style makes the book easy and enjoyable to read. Arguments are, however, not supported scientifically. Critical, conventionally trained readers may be disappointed and will not accept many of the statements made. The book can be useful for veterinarians interested in applying alternative methods in their veterinary practice, but could also be interesting reading for sceptics who would like to find out more about the holistic approach to treatment and prevention of disease.

D van der Merwe
ARC-Onderstepoort Veterinary Institute
Onderstepoort

R Gehring
Faculty of Veterinary Science
University of Pretoria
Onderstepoort