

Peptide Receptor Radionuclide Therapy with ¹⁷⁷Lu-DOTATATE in a Case of Concurrent Neuroendocrine Tumors and Meningioma: Achieving Two Things in a Single Action

Eşzamanlı Nöroendokrin Tümör ve Menenjiyom Olgusunda ¹⁷⁷Lu-DOTATATE ile Peptid Reseptör Radyonüklid Tedavisi: Tek Bir Uygulama ile İki Hastalığın Tedavisi

- Majid Assadi¹, Seyed Javad Rekabpour², Abdullatif Amini³, Habibollah Dadgar⁴, Reza Nemati⁵,
- ♠ Ali Gholamrezanezhad⁶, ♠ Iraj Nabipour⁷, ♠ Esmail Jafari¹, ♠ Hojjat Ahmadzadehfar⁸

Abstract

We present a partial response of peptide receptor radionuclide therapy (PRRT) with ¹⁷⁷Lu-DOTATATE in a case of concurrent neuroendocrine tumors (NETs) and meningioma. In addition to the valuable role of PRRT in inoperable NETs, it has been demonstrated that this treatment can be a promising therapy for progressive meningioma, especially in patients with low grade and refractory to standard regime.

Keywords: 68Ga-DOTATATE PET/MRI, PRRT, neuroendocrine tumor, 18F-FDG-PET/CT

Öz

Bu olgu sunumunda eşzamanlı nöroendokrin tümör (NET) ve menenjiyom tanılı bir olgunun ¹⁷⁷Lu-DOTATATE ile peptid reseptör radyonüklid tedavisine (PRRT) kısmi yanıtı sunulmaktadır. İnoperabl NET'lerde PRRT'nin önemli rolüne ek olarak, bu tedavinin özellikle düşük dereceli ve standart rejime dirençli hastalarda ilerleyici menenjiyom için umut verici bir tedavi olabileceği gösterilmiştir.

Anahtar kelimeler: 68Ga-DOTATATE PET/MRG, PRRT, nöroendokrin tümör, 18F-FDG-PET/BT

Address for Correspondence: Majid Assadi MD, Bushehr University of Medical Sciences, Bushehr Medical University Hospital, The Persian Gulf Nuclear Medicine Research Center, Department of Molecular Imaging and Radionuclide Therapy, Bushehr, Iran

Phone: +0098-771-2580169 E-mail: assadipoya@yahoo.com ORCID ID: orcid.org/0000-0002-2166-3765

Received: 10.08.2019 Accepted: 14.04.2020

©Copyright 2021 by Turkish Society of Nuclear Medicine Molecular Imaging and Radionuclide Therapy published by Galenos Yayınevi.

¹Bushehr University of Medical Sciences, Bushehr Medical University Hospital, The Persian Gulf Nuclear Medicine Research Center, Department of Molecular Imaging and Radionuclide Therapy, Bushehr, Iran

²Bushehr University of Medical Sciences, Bushehr Medical University Hospital, Department of Oncology, Bushehr, Iran

³Bushehr University of Medical Sciences, Bushehr Medical Heart Center, Department of Cardiology, Bushehr, Iran

⁴Cancer Research Center, RAZAVI Hospital, Imam Reza International University, Mashhad, Iran

⁵Bushehr University of Medical Sciences, Bushehr Medical University Hospital, Department of Neurology, Bushehr, Iran

⁶University of Southern California, Keck School of Medicine, Department of Radiology, Los Angeles, USA

⁷Bushehr University of Medical Sciences, Bushehr Medical University Hospital, Department of Internal Medicine, Division of Endocrinology, Bushehr, Iran

⁸Klinikum Westfalen, Department of Nuclear Medicine, Dortmund, Germany

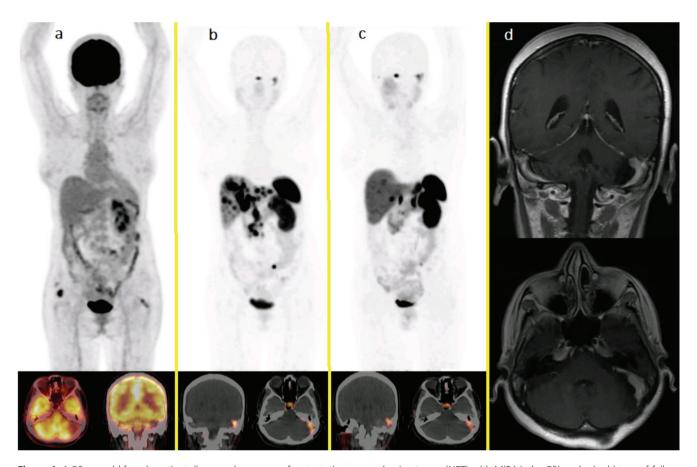

Figure 1. A 50-year-old female patient diagnosed as a case of metastatic neuroendocrine tumor (NET) with MiB1 index 5% and prior history of failure to several cycles of chemotherapy presented for probable peptide receptor radionuclide therapy (PRRT). (a) Pretreatment ¹⁸flor-fluorodeoxyglucose (¹⁸F-FDG) positron emission tomography/computed tomography (PET/CT) showed no ¹⁸F-FDG uptake, while all lesions in the liver [maximum standardized uptake value (SUV_{max}): 26.26, size: 34 mm], around the inferior vena cava (IVC) in the right side (SUV_{max}: 20.03; size: 23 mm), the sacrum (SUV_{max}: 34.74), as well as a focus in the left side of vermis on pretreatment galium-68 (⁶⁸Ga)-DOTATATE PET/CT had significant expression of somatostatin receptor (SSTR), thus suggesting a good differentiation (b). The two hot foci in the pelvis observed on ¹⁸F-FDG PET/CT were due to contamination. She showed a significant decrease in abdominal pain and frequency of diarrhea after two cycles of PRRT with ¹⁷Tu-DOTATATE. (c) On follow-up ⁶⁸Ga-DOTATATE PET/CT, four months after the fourth cycle of PRRT, there was excellent partial response with residual viable disease in the liver (SUV_{max}: 12.23; size: 20 mm), large-sized IVC metastases (SUV_{max}: 4.51; size: 16 mm), and sacrum (SUV_{max}: 7.94). The patient also had meningioma grade I/III of WHO classification, which measures about 2.3x1.1x2.0 cm in the left side of vermis, thus suggesting a residual/remnant left posterior fossa meningioma. She had a prior history of surgery of this lesion (d). The SUV_{max} of such meningioma on ⁶⁸Ga-DOTATATE PET/CT before (b) and after PPRT (c) was 11.76 and 9.02, respectively, and no significant change in size on magnetic resonance imaging also represents a stable disease. This may be related to the point that functional imaging usually precedes anatomical imaging and may take longer time to occur on anatomical imaging. In addition to the approved role of PRRT in inoperable NETs, it has been demonstrated that this technique can be a pr

Ethics

Informed Consent: Written informed consent of the patient was obtained from the patient.

Peer-review: Externally peer-reviewed.

Authorship Contributions

Surgical and Medical Practices: M.A., S.J.R., A.A., H.D., R.N., I.N., E.J., H.A., Concept: M.A., A.G., H.A., Design: M.A., E.J., Data Collection or Processing: M.A., E.J., H.D., Analysis or Interpretation: M.A., E.J., H.D., R.N., Literature Search: M.A., E.J., Writing: M.A., E.J., H.A.

Conflict of Interest: No conflict of interest was declared by the authors.

Financial Disclosure: The authors declared that this study received no financial support.

References

- Makis W, McCann K, McEwan AJ. Rhabdoid papillary meningioma treated with 177Lu DOTATATE PRRT. Clin Nucl Med 2015;40:237-240.
- Bartolomei M, Bodei L, De Cicco C, Grana CM, Cremonesi M, Botteri E, Baio SM, Aricò D, Sansovini M, Paganelli G. Peptide receptor radionuclide therapy with (90)Y-DOTATOC in recurrent meningioma. Eur J Nucl Med Mol Imaging 2009;36:1407-1416.
- Carlsen EA, Fazio N, Granberg D, Grozinsky-Glasberg S, Ahmadzadehfar H, Grana CM, Zandee WT, Cwikla J, Walter MA, Oturai PS, Rinke A, Weaver A, Frilling A, Gritti S, Arveschoug AK, Meirovitz A, Knigge U, Sorbye H. Peptide receptor radionuclide therapy in gastroenteropancreatic NEN G3: a multicenter cohort study. Endocr Relat Cancer 2019;26:227-239.
- Sommerauer M, Burkhardt JK, Frontzek K, Rushing E, Buck A, Krayenbuehl N, Weller M, Schaefer N, Kuhn FP. 68Gallium-DOTATATE PET in meningioma: A reliable predictor of tumor growth rate? Neuro Oncol 2016;18:1021-1027.
- Seystahl K, Stoecklein V, Schüller U, Rushing E, Nicolas G, Schäfer N, Ilhan H, Pangalu A, Weller M, Tonn JC, Sommerauer M, Albert NL. Somatostatin receptor-targeted radionuclide therapy for progressive meningioma: benefit linked to 68Ga-DOTATATE/-TOC uptake. Neuro Oncol 2016;18:1538-1547.