

Changes in Water Mobility Measured by Diffusion MRI Predict Response of Metastatic Breast Cancer to Chemotherapy

Rebecca J. Theilmann*, Rebecca Borders[†], Theodore P. Trouard^{*‡}, Guowei Xia[¶], Eric Outwater*, James Ranger-Moore[¶], Robert J. Gillies^{*‡‡¶¶} and Alison Stopeck^{§¶}

Departments of *Radiology, [†]Biochemistry and Molecular Biophysics, [‡]Biomedical Engineering, [§]Hematology/Oncology and [¶]Arizona Cancer Center, 1515 North Campbell Avenue, Tucson, AZ 85724-5024, USA

Abstract

A goal of oncology is the individualization of patient care to optimize therapeutic responses and minimize toxicities. Achieving this will require noninvasive, quantifiable, and early markers of tumor response. Preclinical data from xenografted tumors using a variety of antitumor therapies have shown that magnetic resonance imaging (MRI)—measured mobility of tissue water (apparent diffusion coefficient of water, or ADC_w) is a biomarker presaging cell death in the tumor. This communication tests the hypothesis that changes in water mobility will quantitatively presage tumor responses in patients with metastatic liver lesions from breast cancer. A total of 13 patients with metastatic breast cancer and 60 measurable liver lesions were monitored by diffusion MRI after initiation of new courses of chemotherapy. MR images were obtained prior to, and at 4, 11, and 39 days following the initiation of therapy for determination of volumes and ADC_w values. The data indicate that diffusion MRI can predict response by 4 or 11 days after commencement of therapy, depending on the analytic method. The highest concordance was observed in tumor lesions that were less than 8 cm³ in volume at presentation. These results suggest that diffusion MRI can be useful to predict the response of liver metastases to effective chemotherapy.

Neoplasia (2004) 6

Keywords: MRI, diffusion, chemotherapy, breast cancer, liver metastases.

Introduction

Breast cancer is the most common life-threatening malignancy in women. Metastatic disease is rarely curative despite new therapies and improvements in diagnostics. The selection of systemic treatment is based on the aggressiveness of the cancer, the patient's comorbidities, and the response rates and toxicities associated with each therapy. Most patients with metastatic breast cancer will receive numerous antitumor therapies in an effort to palliate symptoms and prolong life. Thus, preservation of quality of life—and not solely response rates—has become an important determinant in choosing therapies. Response rates to var-

ious antitumor regimens range from 10% to 70%, depending of the number of prior therapies, interval from initial diagnosis, adjuvant therapy received, and unknown individual characteristics of the tumor. Thus, predicting a patient's response to a particular therapy is difficult. Typically, oncologists empirically initiate therapies based on known response rates from the literature and then follow the patients closely for evidence of response or disease progression based on signs, symptoms, and/or objective radiographic measures of tumor size. Because of the inherent insensitivity of standard radiographic tools to accurately measure changes in tumor volume, radiographic studies are usually repeated on 3- to 6-month intervals for monitoring responses. For patients with aggressive disease involving vital visceral organs, months of ineffective therapy can lead to permanent and irreversible losses in quality of life, performance status, and early mortality. Thus, an early, non-invasive, and reproducible method to determine a tumor's responsiveness to a particular antitumor therapy would greatly benefit these patients. Responders would be continued on successful therapy, and nonresponders would be discontinued from ineffective and toxic therapy prior to disease progression and loss of performance status.

Several MRI modalities have been explored in various cancer models for the early detection of therapy response. T₂-weighted imaging has been explored to monitor response in pancreatic cancer [1]; T₁ (ρ) imaging has been used to assess treatment in brain tumors [2]; dynamic contrast-enhanced (DCE) imaging has been used to assess response to cytotoxic and cytostatic therapies (reviewed in Ref. [3]); and ¹H magnetic resonance spectroscopy has been used to detect changes in tumor lactate levels as early indicators of response [4].

Conventional MRI is a sensitive and specific indicator of metastatic disease to the liver [18]. The validity of MRI for lesion volume (LV) measurements and quantitation of response to chemotherapy has been established [19–21].

Address all correspondence to: Robert Gillies, PhD, Department of Biochemistry and Molecular Biophysics, Arizona Cancer Center, The University of Arizona, 1515 North Campbell Avenue, Tucson, AZ 85724. E-mail: gillies@u.arizona.edu
Received 19 September 2003; Revised 30 March 2004; Accepted 30 June 2004.

Copyright © 2004 Neoplasia Press, Inc. All rights reserved 1522-8002/04/\$25.00
DOI 10.1593/neo.03343

Pathologic correlation studies have established the histologic basis of variable appearances of hepatic metastases on conventional MR images [22]. The use of both T_1 - and T_2 -weighted sequences can identify metastases, in spite of variable T_1 and T_2 of the metastases relative to normal liver tissue. The use of both moderately and heavily T_2 -weighted images provides high specificity for the identification of common benign lesions, such as cysts and hemangiomas [23,24,26]. These benign lesions can thus be identified and excluded from quantitative diffusion measurements because of their markedly higher pretreatment apparent diffusion coefficient of water (ADC_w) [25].

In recent years, the ADC_w , as measured by diffusion-weighted magnetic resonance imaging (DWMRI), has emerged as a novel indicator of tumor response to therapy. DWMRI is a noninvasive imaging technique that measures the mobility of water in tissues. Generally, cells restrict water mobility and, hence, as cell volumes decrease in response to therapy, there is an increase in the ADC_w . In preclinical models, there is abundant evidence that the ADC_w in tumors increases early in response to successful therapies. This has been shown in sarcoma, glioma, and breast carcinoma xenografts treated with cytotoxic chemotherapies, cytostatic chemotherapies, radiation therapy, and gene therapies [5–11]. Previous work by our group has demonstrated this effect in breast [12] and prostate [13] cancer xenografts treated with taxanes. Treatments that caused cells to shrink led to early increases in ADC_w that were predictive of the ultimate tumor response. It is tempting to extrapolate that the therapy-induced increases in ADC_w are due to cell shrinkage, although the exact mechanisms have not been determined [14]. Notably, cell shrinkage occurs early during the apoptotic program [16]. Thus, it has been hypothesized that apoptosis-induced cell shrinkage leads to increased extracellular volume. Because water is not as diffusionally restricted in the extracellular space, a decrease in cell volume fraction (i.e., intracellular water) will result in an overall increase in the ADC_w [12]. Because of the strength of these preclinical data, clinical trials have begun to examine the effectiveness of the ADC_w as an early surrogate marker for therapy response, particularly in brain tumors [15,16].

This pilot trial examined the change in ADC_w of liver metastases in patients after initiation of new chemotherapy regimens. Despite the motion problems inherent in visceral imaging, we have chosen to image liver metastases because: 1) the liver is more amenable to MRI compared to the lungs; 2) many other tumor types metastasize commonly to the liver (e.g., gastrointestinal carcinomas, lung cancers, and melanomas); and 3) patients with liver metastases typically have a poor prognosis compared to patients with nonvisceral metastases and thus would benefit most from early predictors of response.

This communication tests the hypotheses that: A) patients with objective clinical responses will have early increases in the ADC_w of their lesions, and (B) that the magnitude of change in ADC_w will predict the magnitude of objective response. Our results are consistent with both hypotheses being true. Hence, changes in the ADC_w may

improve the treatment of patients by predicting antitumor responses early during the course of a new therapy.

Materials and Methods

Participant Selection

Patients were recruited from the clinics of the Arizona Cancer Center and provided voluntary informed consent. Patients eligible for this study met the following criteria: histologically confirmed metastatic breast cancer with a minimum of one liver metastases measuring greater than 1 cm in diameter, measurable in at least two dimensions; Karnofsky performance status (KPS) $\geq 70\%$; nonpregnant state; at least 18 years of age; and scheduled to initiate a new chemotherapy regimen for their metastatic disease.

MRI

Patients underwent their first MRI exam prior to receiving their first course of therapy (baseline) and then at 4, 11, and 39 days after the commencement of therapy. Conventional T_1 -weighted and T_2 fast spin echo (FSE) MRI were used to identify and measure intrahepatic metastases and to objectively quantify lesion responses to chemotherapy. Diffusion-weighted imaging was used to monitor changes in the ADC_w of lesions. Imaging protocols were carried out on participants in accordance with protocols approved by the IRB at the University of Arizona. All MRIs were performed on a GE Signa echospeed scanner at 1.5 T equipped with a 22-mT/m, actively shielded, 120-mT/m per msec gradient system.

A single-shot fast spin echo (SSFSE) sequence was utilized to obtain contiguous T_2 -weighted images within a breath-hold encompassing the entire liver. Image parameters for the T_2 -weighted images were: TE = 93.9 and 187 milliseconds, 256×160 image matrix, 0.5 signal averages (i.e., half-Fourier), FOV = 36×27 cm, 31.3 kHz receiver bandwidth, and 6 mm slice thickness. The use of the moderate and heavily T_2 -weighted SSFSE scans enabled the differential identification of cysts and hemangiomas by the radiologist (E.O.) as described previously [25], and these lesions were excluded from diffusion and LV measurements. T_1 - and T_2 -weighted images were acquired within a breath-hold utilizing a 3D fast gradient echo sequence. The 3D fast gradient echo sequence obtained a 3D image of the abdomen, which encompassed the whole liver. Image parameters for the 3D T_1 -weighted images were: TE = 1.5 milliseconds, TR = 7.2 milliseconds, $256 \times 128 \times 32$ image matrix, 6 mm slice thickness with no interslice gap, FOV = 36×27 cm, and 62.5 kHz receiver bandwidth. Images were transferred offline to a workstation and viewed by a radiologist (E.O.), who manually circumscribed lesions in a blinded fashion.

Diffusion-Weighted Single-Shot Echo Planar Imaging (SSEPI)

Diffusion-weighted SSEPI images were obtained through the entire liver. Image parameters for the DW-SSEPI images were as follows: TE = 103 milliseconds, 128×90 image

matrix, FOV = 36 × 27 cm, TR = 6 seconds, 100 kHz receiver bandwidth, and 6 mm slice thickness. Diffusion-weighted images were acquired during a breath-hold on inhalation in 6-mm slices through the entire liver. Diffusion weighting was applied in the superior/inferior direction with $b = 0, 150, 300, 450 \text{ sec/mm}^2$. All measurements were repeated twice (i.e., two repetitions).

LV Measurements

Total tumor burden in the liver was determined by analyzing up to five of the largest tumor nodules in each patient. Tumor nodule volumes were measured on the 3D fast gradient echo images on contiguous slices. Manually circumscribed regions of interest (ROIs) were used to quantitate the lesion area on each slice and these were multiplied by the slice thickness and added on contiguous slices to arrive at LVs (mm^3). Determination of lesion response was made on a lesion-by-lesion basis by evaluating the ratio between LVs on day 39 and pretherapy (i.e., day -3) LV ($\% \Delta \text{LV} = \text{LV}_{\text{day 39}} / \text{LV}_{\text{baseline}}$).

ADC_w Calculations

The influence of motion during acquisitions raised concern regarding the accuracy of image registration from one b value to the next. To overcome this, histograms of pixel intensity were obtained for each lesion at each b value from manually circumscribed ROIs combined across slices. Multi-slice data and histograms were visualized using Amira image analysis software (TGS, San Diego, CA). Average values of signal intensity I_i were obtained from these histograms and compared to the intensities in the absence of diffusion weighting (I_o), where $b = 0$. ADC_w values were calculated for each measurement using a least squares method to fit a set of data points to $\ln(I_i / I_o) = -b_i \text{ADC}_w$ (Eq. (1)), with the y -intercept set equal to zero. Hence, an average ADC_w value was obtained for each lesion. In addition to intensity values, pixel count values and intensity standard deviations were obtained for each ROI at each repetition.

The changes in the ADC_w values following therapy were determined by calculating the percent change in the ADC_w from baseline (day -3), with each patient serving as his/her own control. $\% \text{ADC}_w^4$, $\% \text{ADC}_w^{11}$, and $\% \text{ADC}_w^{39}$ correspond to the percent change in the ADC_w from baseline to days 4, 11, and 39, respectively:

$$\begin{aligned} \% \text{ADC}_w^4 &= \frac{\text{ADC}_w^4 - \text{ADC}_w^b}{\text{ADC}_w^b}; \\ \% \text{ADC}_w^{11} &= \frac{\text{ADC}_w^{11} - \text{ADC}_w^b}{\text{ADC}_w^b}; \\ \% \text{ADC}_w^{39} &= \frac{\text{ADC}_w^{39} - \text{ADC}_w^b}{\text{ADC}_w^b} \end{aligned} \quad (1)$$

Results

Sixteen patients with metastatic breast cancer were initially enrolled in this pilot trial. Three patients were unable to complete the imaging protocol due to morbidity or early mortality.

Of the 13 evaluable patients, one patient was evaluated by diffusion MRI during the initiation of two different courses of chemotherapy (weekly paclitaxel and weekly vinorelbine). Thus, the ability of diffusion MRI to accurately predict chemotherapy responses was analyzed after the initiation of 14 separate chemotherapy regimens in 13 patients. Patient characteristics as well as chemotherapy regimens received during the study are detailed in Table 1. For the 13 evaluable patients, up to five hepatic metastases were identified by MRI for each patient, for a total of 60 lesions analyzed. All patients were scanned at baseline, and then at 4, 11, and 39 days after commencement of a new chemotherapy regimen. Diffusion imaging was not obtained on day 11 for three patients. In addition, three lesions were not identifiable on the day 39 diffusion-weighted images. Thus, 60 lesions were analyzed for day 4, 50 lesions were analyzed for day 11, and 57 lesions were analyzed for day 39 (Table 2).

Examples of typical image quality are presented in Figure 1, which shows echoplanar diffusion-weighted images obtained at b values from 0 to 450 sec/mm^2 . At higher b values, lesions have higher conspicuity relative to normal liver, indicating motionally restricted water in the lesion. Note also the presence of substructures within each lesion, which may indicate microenvironmental heterogeneity. Because of visceral motion during the breath-hold period, images at different b values were not parsed on a pixel-by-pixel basis. This was determined early on in the study where ADC_w maps were calculated on a pixel-wise basis using a single b value, according to $\text{ADC}_w(x,y) = \ln[I(x,y) / I_o(x,y)] / b$, where I is the intensity in the DW image at $b = 450 \text{ sec/mm}^2$ and I_o is the intensity in an image obtained without diffusion gradients. Histograms of ADC_w pixel values were generated from tumor ROIs combined across slices. From the ADC_w histograms, a median value was reported for each lesion and measurement. ADC_w values for the first and second measurements were labeled by ADC_{w1} and ADC_{w2}. The reproducibility of the ADC_w value was determined as the numeric difference between ADC_{w1} and ADC_{w2} for each lesion. These analyses showed a large variability in the ADC_w for lesions located in the dome of the liver when analysis is done on a pixel-by-pixel basis, which was likely due to cardiac motion (data not shown, provided with review). The problem with pixel-by-pixel calculations was also demonstrated with multiple b values, as shown in

Table 1. Patient Characteristics and Therapies.

Number of patients	13
Mean age (range) [years]	55 (38–73)
Female:male	12:1
Chemotherapy regimens	
Taxane	9
Vinorelbine	3
Capecitabine	1
Paclitaxel and trastuzumab	1
Number of prior chemotherapy regimens	
None	5
One	3
Two	3
≥ 3	2

Table 2. Summary of Lesion Responses.

Classification of Group (%ΔLV = LV ₃₉ / LV ₀)	Lesion Counts				Volumes at Presentation (cm ³ ± SD)
	Baseline	Day 4	Day 11	Day 39	
1) Progressive disease (>125%)	17	17	12	17	17.0 ± 43.4
2) Progressive disease (113–125%)	4	4	2	4	94.5 ± 177.0
3) Stable (88–112%)	9	9	9	9	8.5 ± 10.3
4) Minor response (75–87%)	6	6	6	6	7.4 ± 5.3
5) Major response (< 74%)	24	24	21	21	10.8 ± 15.1

Figure 2. In these analyses, lesions were identified in whole torso images (Figure 2A) and images were obtained at four *b* values (Figure 2, B₁–B₄). Pixel-by-pixel fits to determine the ADC_w were obtained using Eq. (1), and the results are displayed in Figure 2C, which shows a crescent of low ADC_w values near the ventral edge of the lesion. This region also had low correlation coefficients (*r*² < 0.85), further indicating that this artifact was due to visceral motion (Figure 2D). Thus, to include all visible lesions with reliability, subsequent analyses were performed with manually circumscribed ROIs for each lesion at each *b* value.

As expected, there was a strong correlation, *r* = 0.977 (*P* < .001), between the manually circumscribed ROI pixel counts (in DWMR images) and the LVs obtained from the radiology reports, indicating that the circumscribed ROI was an accurate representation of the LV (data not shown). The average signal intensities within the ROIs were fit to

determine the ADC_w using equation [1]. A summary of lesion responses among the 13 patients is shown in Table 2. Although there appears to be a trend to smaller lesions among the responding groups, this was not significant. This was further documented by examining the relationship between the LVs at presentation (LV_{baseline}) and therapy-induced change in LV (%ΔLV), shown in Figure 3. These data clearly show no relationship between these two measures.

Mean intensity values were extracted from diffusion-weighted images across all slices for each lesion at each *b* value and each exam to calculate the ADC_w. For the mean ROI analysis, the numeric difference between ADC_{w1} and ADC_{w2} was examined to determine reliability. Ideally, if a measurement is reproducible, the difference should be zero. The mean and the standard deviation of the difference in the ADC_w values obtained from the two replicated images for each lesion and exam are 19.6 and 376.4 mm²/sec, respectively. Patients were grouped from one to five according to tumor response (Table 2). Because analysis was completed on a lesion-by-lesion basis, there is a range of tumor responses for each patient.

As stable or responding disease is similarly treated clinically, the response groups were pooled into two larger subsets. Lesions in groups 1 and 2 were considered nonresponders, and lesions in groups 3, 4, and 5 were pooled into a responder subset. Figure 4 shows typical changes in ADC_w in a responding (right-hand panel) and a nonresponding (left-hand panel) patient. Data from all patients are shown in Figure 5. These data indicate that, as a group, responders can be distinguished from nonresponders by day 11 following commencement of therapy. Table 3 indicates

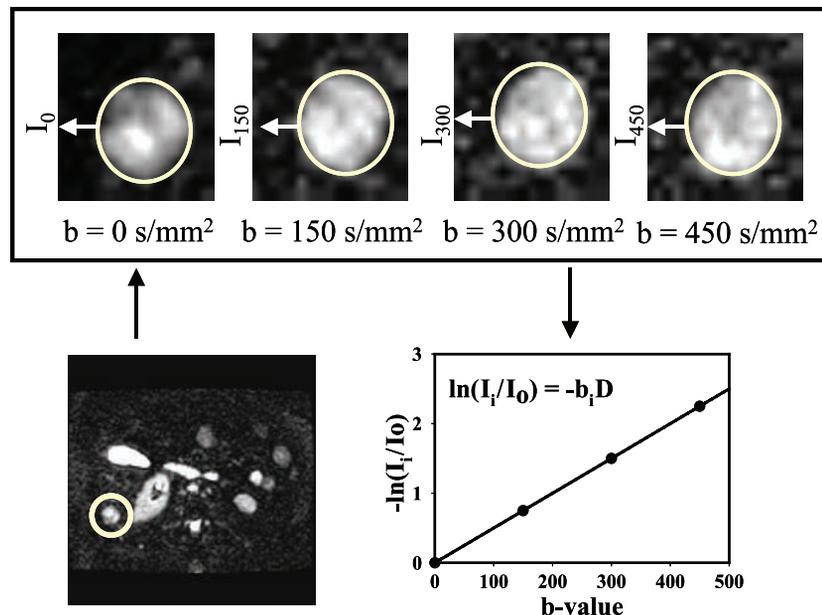

Figure 1. Representative images. Echoplanar diffusion-weighted images from patient with breast cancer metastases. A full torso image is shown in the lower left, wherein a metastatic lesion in the liver is delineated with circle. The upper figures show the lesion images from the same slice obtained at *b* values from 0 to 450 sec/mm². In these images, the display gains have been increased so as to scale to the brightest spot in each image. The actual intensities decrease as shown in the plot. The natural log of the average signal intensity within the ROI relative to *b* = 0 was expressed as a function of *b* value to calculate the apparent diffusion coefficient ADC_w (denoted as *D* in the figure).

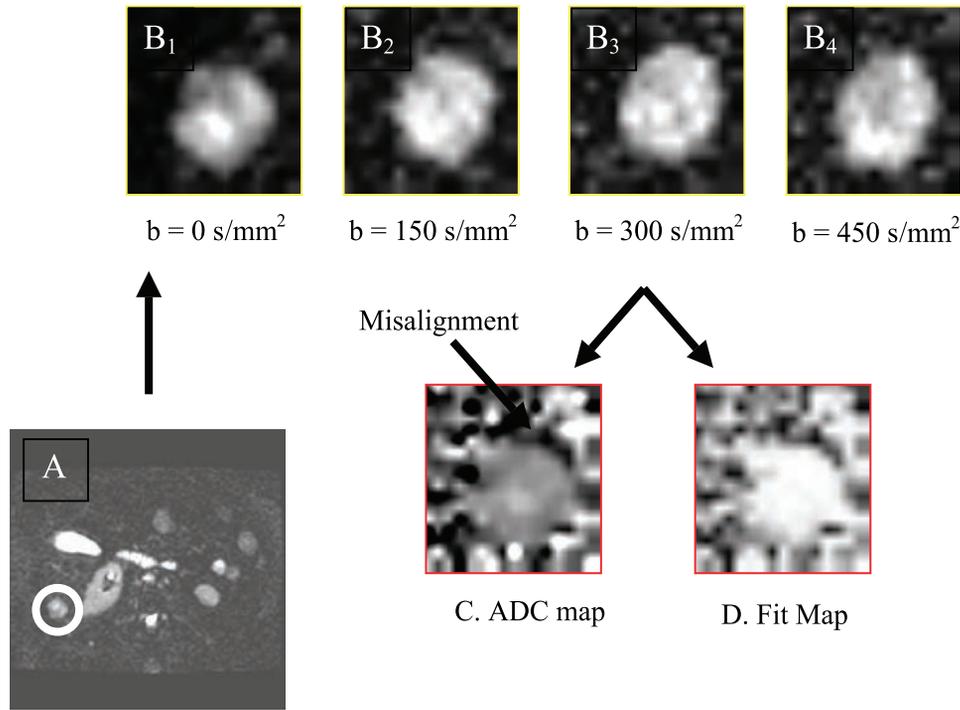

Figure 2. Pixel-by-pixel ADC calculations. Slice from torso image (A) was used to identify lesions, demarcated by circle. Lesion images were obtained at b values from 0 to 450 sec/mm^2 (B_1 – B_4). Individual pixels were fit to obtain ADC values using Eq. (1), assuming perfect interimage registration. As above, the display gains have been adjusted to the brightest spot in each image. This resulted in a dark crescent at the edge of the ADC map (C), suggesting misalignment of pixels between scans at different b values. This was confirmed using a map of the correlation coefficients (D) wherein the bright values had higher r^2 values (white > 0.90). This map also showed that the dark crescent in (C) coregistered with the low r^2 values in (D).

that nonresponder ADC_w values are never significantly different from baseline, whereas responders are significantly different on days 11 and 39. Hence, an increase in the ADC_w value relative to baseline was a strong predictor of response. The predictive value of the ADC_w changes was also examined by constructing a receiver–operator–characteristic (ROC) curve (Figure 6). As shown, there is significant potential to diagnose response even by day 4, with an area

under the curve of 0.84, and this improves to 0.91 by day 11. Sensitivity and specificity are both approximately 80% on diagonal. Sensitivity can be over 70% at a specificity of 100% and, conversely, a sensitivity of over 90% is reached at a specificity of 70%. Sensitivity is $\text{TP} / (\text{TP} + \text{FN})$ and specificity is $\text{TN} / (\text{TN} + \text{FP})$.

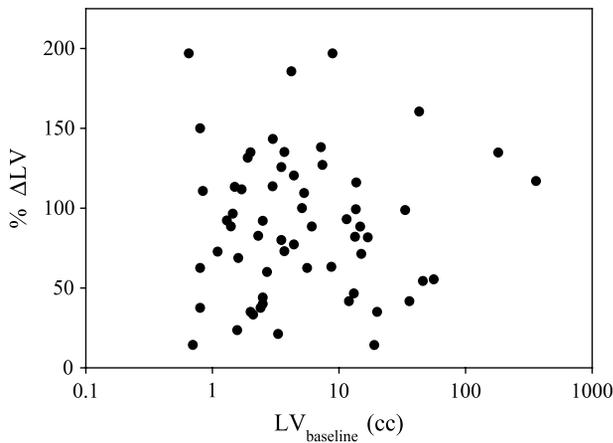

Figure 3. Relationship between pretherapy LV and clinical response. The LV at presentation ($\text{LV}_{\text{baseline}}$) was determined manually by circumscribing lesions on SSFSE images. The objective clinical response was determined by calculating the change in LVs between presentation and day 39 following commencement of therapy ($\% \Delta \text{LV}$). As shown, there is no correlation between LV and response ($r = 0.13$).

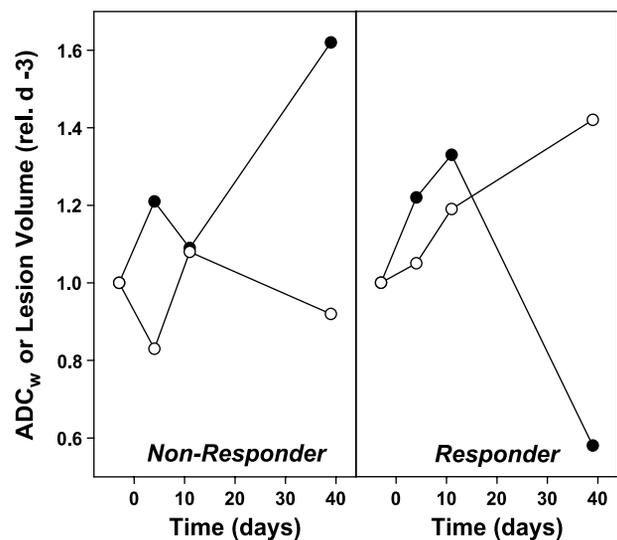

Figure 4. Representative responses. Changes in the ADC_w (○) and volumes (●) for single lesions in a nonresponding patient and a responding patient. ADC_w values were calculated from ROI analyses, as described in the Materials and Methods section. LVs were calculated from SSFSE images obtained in the same session. Data are expressed relative to the values at baseline.

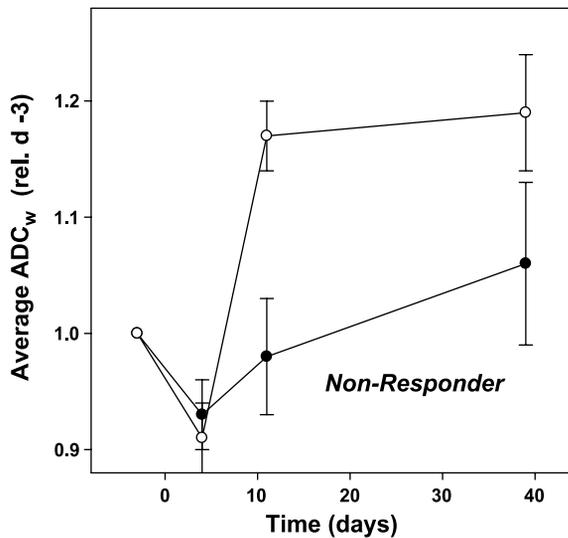

Figure 5. Distribution of ADC_w values for nonresponders and responders and volumes. Patients with positive responses or stable disease (classes 3–5) were grouped as responders (○), and those in classes 1 and 2 were grouped as nonresponders (●). Data show ADC_w values (\pm SD) normalized to the individual pretherapy baseline ADC_w for each patient. Data points are shown for baseline, day 4 ($P = .312$), day 11 ($P = .066$), and day 39 ($P = .074$).

At a deeper level of evaluation, the strength of the association between the ADC_w and the objective clinical response was evaluated using Pearson correlation coefficients. These compared the scalar clinical response (i.e., percent change in the LV between days –3 and +39) with the scalar percent change in ADC_w . A significant correlation was observed between tumor response and percent change in ADC_w at days 4 and 39, with the correlation on day 11 just failing significance at a P value of .077 (Table 4). Negative values of the Pearson coefficient indicated that the increases in the ADC_w were correlated to decreases in LVs. Notably, the significance between tumor response and change in ADC_w held only for the smaller lesions (i.e., $< 8 \text{ cm}^3$), even though there was no difference in the overall response rates between large and small lesions (Figure 3, Table 4). It is also notable that the correlation was strongest on day 4, which was the earliest time point examined. This is in contrast with the group analyses shown in Figure 5, wherein the binary response/nonresponse was best predicted by day 11.

Table 3. F and P Values from Paired ANOVA Test Comparing Patient ADC Values on Days 4, 11, and 39 Following Commencement of Therapy Versus Their Baseline Values.

	Nonresponders (Categories 1 and 2)		Responders/Stable (Categories 3–5)	
	F	P	F	P
Day 4 vs day 0	1.682	0.20	0.292	0.590
Day 11 vs day 0	1.013	0.32	5.610	0.021
Day 39 vs day 0	0.279	0.60	7.379	0.008

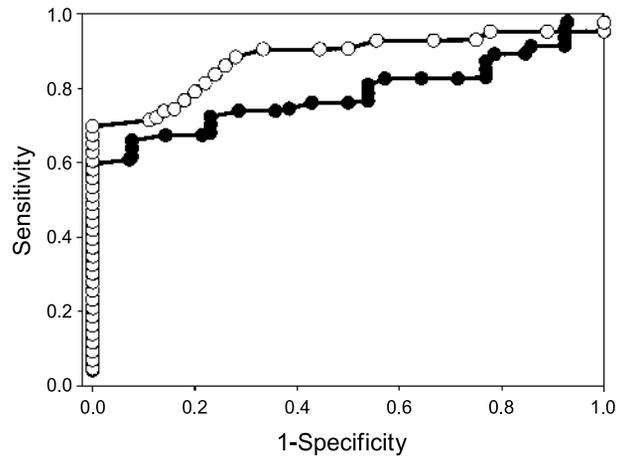

Figure 6. ROC curves. ROC for day 4 (●) and day 11 (○) posttherapy. Lesions were identified as responders or nonresponders, and the changes in ADC_w were rank-ordered. At each value of percent change in ADC_w , the numbers of responders at higher values were classified as true positives (TP) and the number of nonresponders were false positives (FP). At all lower values, the numbers of nonresponders at lower values were true negatives (TN) and the numbers of responders were false negatives (FN). The areas under the curve for each analysis were 0.84 on day 4 and 0.91 on day 11.

Discussion

A challenge to oncologists in the 21st century will be individualization of patient care. This will require minimally invasive measures of patient response, preferably early in the therapy regimen. The current pilot trial indicates that the MR-measured ADC_w may be appropriate as an early marker of response in breast cancer patients with hepatic metastases. This is in agreement with work from other groups who have used ADC_w to monitor response in brain tumors [8,9,11,15,17]. The current work is different in that it is more generally applicable to a larger number of patients, compared to gliomas. Liver metastases are common for breast carcinoma, gastrointestinal carcinoma, and melanoma. The current results are apparently discrepant with a recent study in rectal tumors, which showed a decrease in ADC_w in patients responding to chemoradiotherapy [27]. In that work, the drop in ADC_w was associated with a sloughing of dying parts of the lesions into the lumen of the rectum. Hence, the domains of the lesion that remained were not responding and apparently healthy.

Table 4. Pearson Correlation Values for All Lesions on Days 4, 11, and 39 Postcommencement of Chemotherapy.

Day	Test	Lesions		
		All	$< 8 \text{ cm}^3$	$> 8 \text{ cm}^3$
4	Pearson correlation	–0.305	–0.413	–0.140
	P (two-tailed)	0.018	0.008	0.557
	N	60	40	20
11	Pearson correlation	–0.253	–0.306	–0.215
	P (two-tailed)	0.077	0.069	0.416
	N	50	36	14
39	Pearson correlation	–0.285	–0.345	–0.212
	P (two-tailed)	0.032	0.032	0.397
	N	57	39	18

These results indicate that changes in the ADC_w can predict clinical outcome, within limits. First, the pooled data suggest that statistical significance is highest by day 11, compared to day 4. This is in contrast to the correlation analyses, which showed a higher significance at day 4. This apparent discrepancy could be explained by the presence of two outliers in the responding group on day 4, thus reducing the average change by day 4. These outliers were both larger ($> 8 \text{ cm}^3$) lesions, and the correlation coefficients for this group of lesions were reduced. Pearson correlation coefficients are sensitive to outliers. All of these analyses suggest that smaller tumors respond more quickly and, consequently, the optimum time for evaluation may be dependent on the size of the lesions. Despite this, significant data were obtained from smaller lesions, even though they are more difficult to circumscribe and more prone to processing errors.

A shortcoming of the current work is in the inability to assess microdomain structure by parsing the data on a pixel-by-pixel basis due to visceral motion between scans. Hence, data analyses required cumbersome, manual circumscribing of ROI. We are currently working on solutions for automated segmentation and registration of these lesions. Pixel-by-pixel analyses will also allow interrogation of the geographic microdomains of lesion ADC_w values (e.g., Figure 1), which may yield higher dynamic range and higher density of relevant information. We hypothesize that such data will have greater sensitivity than the current ROI analysis.

Changes in the ADC_w are presumably distal to the site of drug action. Hence, it is more appropriate as a biomarker for clinical response than, for example, detection of pharmacodynamics. This distinguishes it from more directed molecular imaging approaches to measure drug–target interactions. It is also distinguished from positron emission tomography imaging of fluorodeoxyglucose (Fdg-PET) trapping. Changes in Fdg uptake and retention can be observed with tumor response. Because Fdg-PET requires delivery of substrate to cells, specific uptake rates are affected by the rate and flow of delivery (i.e., vascular changes), metabolism (i.e., changes in monosaccharide transport or phosphorylation), or cell number. Despite these ambiguities, changes in Fdg trapping can be very sensitive and more proximal to the site of drug action. In contrast, diffusion MRI is more distal from the drug, but possibly more connected with ultimate response. Hence, in a clinical setting, it may be used to quantitatively detect and predict outcome in individual patients.

References

- [1] He Z, Evelhoch JL, Mohammad RM, Adsay NV, Pettit GR, Vaitkevicius VK, and Sarkar FH (2000). Magnetic resonance imaging to measure therapeutic response using an orthotopic model of human pancreatic cancer. *Pancreas* **21**, 69–76.
- [2] Poptani H, Duvvuri U, Miller CG, Mancuso A, Charagundla S, Frase NW, Glickson JD, Leigh JS, and Reddy R (2001). $T_1\rho$ imaging of murine brain tumors at 4 T. *Acad Radiol* **8**, 42–47.
- [3] Evelhoch JL, Gillies RJ, Karczmar GS, Koutcher JA, Maxwell RJ, Nalcioglu O, Raghunand N, Ronen SM, Ross BD, and Swartz HM (2000). Applications of magnetic resonance in model systems: cancer therapeutics. *Neoplasia (New York)* **2**, 152–165.
- [4] Aboagye EO, Bhujwalla ZM, He Q, and Glickson JD (1998). Evaluation of lactate as a ^1H nuclear magnetic resonance spectroscopy index for noninvasive prediction and early detection of tumor response to radiation therapy in EMT6 tumors. *Radiat Res* **150**, 38–42.
- [5] Zhao M, Pipe JG, Bonnett J, and Evelhoch JL (1996). Early detection of treatment response by diffusion-weighted ^1H -NMR spectroscopy in a murine tumor *in vivo*. *Br J Cancer* **73**, 61–64.
- [6] Chenevert TL, McKeever PE, and Ross BD (1997). Monitoring early response of experimental brain tumors to therapy using diffusion magnetic resonance imaging. *Clin Cancer Res* **3**, 1457–1466.
- [7] Lamaire L, Howe FA, Rodrigues LM, and Griggiths JR (1999). Assessment of induced rat mammary tumour response to chemotherapy using the apparent diffusion coefficient of tissue water as determined by diffusion-weighted ^1H -NMR spectroscopy *in vivo*. *Magma* **8** (1), 20–26.
- [8] Poptani H, Puumalainen AM, Grohn OH, Loimas S, Kainulainen R, Yla-Herttuala S, and Kauppinen RA (1998). Monitoring thymidine kinase and ganciclovir-induced changes in rat malignant glioma *in vivo* by nuclear magnetic resonance imaging. *Cancer Gene Ther* **5**, 101–109.
- [9] Hakumaki JM, Poptani H, Puumalainen AM, Loimas S, Paljarvi LA, Yla-Herttuala S, and Kauppinen RA (1998). Quantitative ^1H nuclear magnetic resonance diffusion spectroscopy of BT4C rat glioma during thymidine kinase-mediated gene therapy *in vivo*: identification of apoptotic response. *Cancer Res* **58** (17), 3791–3799.
- [10] Geschwind JF, Artemov D, Abraham S, Omdal D, Huncharek MS, McGee C, Arepally A, Lambert D, Venbrux AC, and Lund GB (2000). Chemoembolization of liver tumor in a rabbit model: assessment of tumor cell death with diffusion-weighted MR imaging and histologic analysis. *J Vasc Interv Radiol* **11**, 1245–1255.
- [11] Stegman LD, Rehemtulla A, Hamstra DA, Rice DJ, Jonas SJ, Stout KL, Chenevert TL, and Ross BD (2000). Diffusion MRI detects events in the response of a glioma model to the yeast cytosine deaminase gene therapy strategy. *Gene Ther* **7**, 1005–1010.
- [12] Galons JP, Altbach MI, Paine-Murrieta GD, Taylor CW, and Gillies RJ (1999). Early increases in breast tumor xenograft water mobility in response to paclitaxel therapy detected by non-invasive diffusion magnetic resonance imaging. *Neoplasia* **1**, 133–137.
- [13] Jennings D, Hatton N, Trouard T, Galons JP, Guo J, Baggett B, and Gillies RJ (2002). Changes in water mobility measured by diffusion MRI predicts the magnitude of response of prostate cancer xenografts to Taxotere chemotherapy. *Neoplasia* **4** (3), 255–260.
- [14] Galons JP, Jennings D, Morse D, and Gillies RJ (2003). Mechanisms underlying the increase of ADC_w in response to anti-cancer therapy. *Isr J Biochem* **43**, 91–101.
- [15] Mardor Y, Roth Y, Lidar Z, Jonas T, Pfeiffer R, Maier SE, Faibel M, Nass D, Hadani M, Orenstein A, Cohen JS, and Flam Z (2001). Monitoring response to convection-enhanced Taxol delivery in brain tumor patients using diffusion-weighted magnetic resonance imaging. *Cancer Res* **61**, 4971–4973.
- [16] Bortner CD and Cidlowski JA (2002). Apoptotic volume decrease and the incredible shrinking cell. *Cell Death Differ* **9**, 1307–1310.
- [17] Chenevert TL, Stegman LD, Taylor JM, Robertson PL, Greenberg HS, Rehemtulla A, and Ross BD (2000). Diffusion magnetic resonance imaging: an early surrogate marker of therapeutic efficacy in brain tumors. *J Natl Cancer Inst* **92**, 2029–2036.
- [18] Semelka RC, Worawattanakul S, Kelekis NL, John G, Woosley JT, Graham M, and Cance WG (1997). Liver lesion detection, characterization, and effect on patient management: comparison of single-phase spiral CT and current MR techniques. *J Magn Reson Imaging* **7**, 1040–1047.
- [19] Mahmood U, Devitt ML, Kocheril PG, Sutanto-Ward E, Ballon D, Sigurdson ER, and Koutcher JA (1992). Quantitation of total metastatic tumor volume in the rat liver: correlation of MR and histologic measurements. *J Magn Reson Imaging* **2**, 335–340.
- [20] Pauser S, Wagner S, Lippmann M, Pohlen U, Reszka R, Wolf KJ, and Berger G (1996). Evaluation of efficient chemoembolization mixtures by magnetic resonance imaging therapy monitoring: an experimental study on the VX2 tumor in the rabbit liver. *Cancer Res* **56**, 1863–1867.
- [21] Qin Y, Van Cauteren M, Osteaux M, Schally AV, and Willems G (1992). Inhibitory effect of somatostatin analogue RC-160 on the growth of hepatic metastases of colon cancer in rats: a study with magnetic resonance imaging. *Cancer Res* **52**, 6025–6030.
- [22] Outwater E, Tomaszewski JE, Daly JM, and Kressel HY (1991). Hepatic colorectal metastases: correlation of MR imaging and pathologic appearance. *Radiology* **180**, 327–332.
- [23] Noone TC, Semelka RC, Balci NC, and Graham ML (1999). Common

- occurrence of benign liver lesions in patients with newly diagnosed breast cancer investigated by MRI for suspected liver metastases. *J Magn Reson Imaging* **10**, 165–169.
- [24] Lee MG, Baker ME, Sostman HD, Spritzer CE, Paine S, Paulson EK, and Keogan MT (1996). The diagnostic accuracy/efficacy of MRI in differentiating hepatic hemangiomas from metastatic colorectal/breast carcinoma: a multiple reader ROC analysis using a jackknife technique. *J Comput Assist Tomogr* **20**, 905–913.
- [25] Namimoto T, Yamashita Y, Sumi S, Tang Y, and Takahashi M (1997). Focal liver masses: characterization with diffusion-weighted echo-planar MR imaging. *Radiology* **204**, 739–744.
- [26] Ito K, Mitchell DG, Outwater EK, Szklaruk J, and Sadek AG (1997). Hepatic lesions: discrimination of nonsolid, benign lesions from solid, malignant lesions with heavily T₂-weighted fast spin-echo MR imaging. *Radiology* **204**, 729–737.
- [27] Dzik-Jurasz A, Domenig C, George M, Wolber J, Padhani A, Brown G, and Doran S (2002). Diffusion MRI for prediction of response of rectal cancer to chemoradiation. *Lancet* **360**, 307–308.