

RESEARCH LETTERS ▼

Frontal fibrosing alopecia: follow-up of a brazilian group*

Letícia Dalla Costa Kusano¹

Fabiane Andrade Mulinari Brenner^{1,2}

DOI: <http://dx.doi.org/10.1590/abd1806-4841.20197941>

Dear Editor,

Frontal fibrosing alopecia (FFA) was first described by Kosard in 1994.¹ Since then, case series have been described, the largest one in Spain.²

Most cases have slow progression and subsequent spontaneous stabilization. The progression may be evaluated by measuring frontotemporal recession.^{2,3}

Here we describe a retrospective observational study, with data collected through medical records and a questionnaire applied to patients who were diagnosed with frontal fibrosing alopecia and monitored at the Dermatology Service of the Hospital de Clínicas of the Federal University of Paraná and at a private dermatological clinic. The study was approved by the Research Ethics Committee, protocol number 644.431. The patients authorized the use of their data and images.

The study assessed a total of 38 female patients. The mean age of participants was 61.1 years (38–84 years), and most of them had skin type 2 (76.31%), corroborating data found in the literature.²

The diagnosis was considered an examination finding in four (10.5%) patients. Among the 34 remaining patients, the mean time between disease onset and the correct diagnosis was 3 years (0–10 years).

At onset of the disease, 10 (26.31%) patients were premenopausal, 28 (73.68%) patients were postmenopausal, and 16 (42.1%) patients had undergone hormone replacement therapy prior to FFA diagnosis. The mean onset of the disease was 44 years in the premenopausal group and 59 years and 7 months in the postmenopausal group.

Thirty-three (86.84%) patients reported frequent application of chemical treatments (hair dye or straightening) to their hair. Fifteen (39.47%) patients reported routine use of sunscreen, 8 (21.05%) of whom used it at least once a month.

Ten (26.31%) patients reported maternal history of alopecia, and 16 (42.1%) patients reported paternal history. One patient referred to a daughter with FFA, and another patient reported a daughter with cutaneous lichen planus.

All patients had frontotemporal hairline recession (Figure 1), three of whom also had nonscarring diffuse hair loss, and one also presented occipital hairline recession. Only four patients presented patches of cicatricial alopecia in a lichen planopilaris (LPP) pattern.

Table 1 shows the clinical presentations in our patients. Only one patient had frontal facial papules histopathologically confirmed, despite six of them presenting it clinically.

Table 2 shows the comorbidities presented by the patients. Six (15.78%) patients referred to facial plastic surgery concomitant with the onset of FFA.

Thirty-five patients had a mean follow-up time of 2 years and six months (0–11 years). Regarding therapy, 34 (89.47%) patients were administered topical (topical steroids and minoxidil), and 33 (86.84%) patients received systemic treatment (27 with antimalarials, 17 with 5 α -reductase inhibitors (finasteride), and only four with methotrexate, cyclosporine and mycophenolate mofetil). In this group, 20 patients reported stabilization, six experienced worsening of the disease, and nine presented regrowth.

The involvement of the eyebrows occurred in 34 (89.47%) patients, also concordant with the literature data.^{2,3,4} Fourteen referred to eyelash loss, and 28 reported body hair involvement, a higher proportion than that found in the literature.⁴ One case series included patients presenting non-cicatricial involvement of peripheral body hair, all histopathologically confirmed.⁵ This suggests that AFF can be considered as a generalized hair loss process not restricted to the scalp.



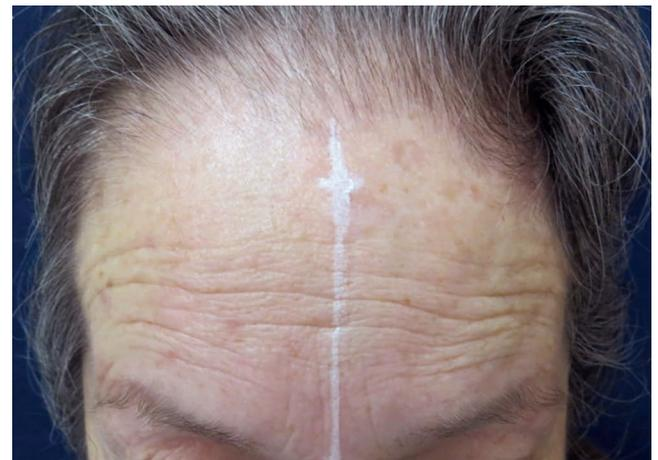

FIGURE 1: Measurement of the distance between the glabella and the frontal hairline (7.0 cm in this patient; mean distance of 5.5 cm in women)

Received 06 December 2017.

Accepted 26 June 2018.

* Work conducted at the Dermatology Service, Hospital de Clínicas, Universidade Federal do Paraná, Curitiba (PR), Brazil.

Financial support: None.

Conflict of interest: None.

¹ Dermatology Service, Hospital de Clínicas, Universidade Federal do Paraná, Curitiba (PR), Brazil.

² Discipline of Dermatology, Universidade Federal do Paraná, Curitiba (PR), Brazil.

MAILING ADDRESS:

Letícia Dalla Costa Kusano

E-mail: leticiaadck@yahoo.com.br

©2019 by Anais Brasileiros de Dermatologia



TABLE 1: Sites of alopecia and other clinical presentations in our patients

Area of alopecia	Number of affected patients	% of affected patients
Scalp		
• Frontotemporal recession	38	100%
• Plaques from cicatricial alopecia	4	10%
Eyebrows	34	89%
Eyelashes	14	36%
Body	28	73%
• Underarms	21	55%
Cutaneous LP		
• Ungual LP	1	2.6%
• LP pigmentosus	1	2.6%
• Papules on forehead	1	2.6%

TABLE 2: Systemic and skin comorbidities in our patients

Comorbidities	Number of affected patients	% of affected patients
Arterial hypertension	18	47.36%
Dyslipidemia	14	36.84%
Depression	14	36.84%
Thyroid disease	14	36.84%
Hypothyroidism	11	28.94%
Hepatopathy	4	10.52%
Anxiety	3	7.89%
Diabetes mellitus	2	5.26%
Cardiopathy	2	5.26%
Osteoporosis	1	2.63%
Osteopenia	1	2.63%
Dermatological Comorbidities		
Non-melanoma skin cancer	3	7.89%
Vitiligo	2	5.26%
Systemic lupus erythematosus	1	2.63%
Psoriasis	1	2.63%

Despite the limitations of the study, it is possible to confirm the predominance of postmenopausal women among those affected, and we observed some benefit of the treatments in the interruption of the disease's evolution. The frequency of involvement of eyebrows and other body hair should be noted. An association with cutaneous lichen planus in other areas of the body was rare.

The study suggested that the use of hair dye (33 patients; 86.84%) could be included as a risk factor for FFA, and laboratory tests of thyroid function should be requested in patients with FFA. □

REFERENCES

1. Kossard S. Postmenopausal frontal fibrosing alopecia. Scarring alopecia in a pattern distribution. *Arch Dermatol.* 1994;130:770-4.
2. Vañó-Galván S, Molina-Ruiz AM, Serrano-Falcón C, Arias-Santiago S, Rodrigues-Barata AR, Garnacho-Saucedo G, et al. Frontal fibrosing alopecia: a multicenter

review of 355 patients. *J Am Acad Dermatol.* 2014;70:670-8.

3. Tan KT, Messenger AG. Frontal fibrosing alopecia: clinical presentations and prognosis. *Br J Dermatol.* 2009;160:75-9.
4. Moreno-Ramírez D, Camacho Martínez F. Frontal fibrosing alopecia: a survey in 16 patients. *J Eur Acad Dermatol Venereol.* 2005;19:700-5.
5. Faulkner CF, Wilson NJ, Jones SK. Frontal fibrosing alopecia associated with cutaneous lichen planus in a premenopausal woman. *Australas J Dermatol.* 2002;43:65-7.

AUTHORS' CONTRIBUTIONS

Leticia Dalla Costa Kusano   ORCID 0000-0003-3651-7303

Approval of the final version of the manuscript, Conception and planning of the study, Elaboration and writing of the manuscript, Obtaining, analyzing and interpreting the data, Effective participation in research orientation, Intellectual participation in propaedeutic and/or therapeutic conduct of the cases studied, Critical review of the literature, Critical review of the manuscript

Fabiane Andrade Mulinari Brenner   ORCID 0000-0001-7970-522X

Approval of the final version of the manuscript, Conception and planning of the study, Elaboration and writing of the manuscript, Obtaining, analyzing and interpreting the data, Effective participation in research orientation, Intellectual participation in propaedeutic and/or therapeutic conduct of the cases studied, Critical review of the literature, Critical review of the manuscript

How to cite this article: Kusano LDC, Mulinari-Brenner FA. Frontal fibrosing alopecia: follow-up of a Brazilian group. *An Bras Dermatol.* 2019;94(3):365-7.

The diagnosis of cosmetic contact dermatitis: a study using standard, cosmetic, and hair cosmetic batteries*

Mariele Bevilaqua¹
Michelle Bortolotto Cichelero²
Rebeca Kollar Vieira da Silva²
Renan Rangel Bonamigo^{1,3}

DOI: <http://dx.doi.org/10.1590/abd1806-4841.20198003>

Dear Editor,

Contact dermatitis (CD) is one of the most common diseases seen in dermatological practice. It represents the majority of occu-

Received 18 December 2017.

Accepted 05 August 2018.

* Work conducted at the Universidade Federal de Ciências da Saúde de Porto Alegre, Porto Alegre (RS), Brazil.
Financial support: None.
Conflict of interest: None.

¹ Postgraduate program in Pathology, Universidade Federal de Ciências da Saúde de Porto Alegre, Porto Alegre (RS), Brazil.

² Medicine Department, Universidade Federal de Ciências da Saúde de Porto Alegre, Porto Alegre (RS), Brazil.

³ Service of Dermatology, Hospital de Clínicas de Porto Alegre, Universidade Federal do Rio Grande do Sul, Porto Alegre (RS), Brazil.

MAILING ADDRESS:
Mariele Bevilaqua
E-mail: dramarielebevilaqua@gmail.com

©2019 by Anais Brasileiros de Dermatologia

