

Extraskeletal myxoid chondrosarcoma of the masticator space in a pediatric patient

Mário-José Romañach¹, Román Carlos², Michel Nuyens³, Bruno-Augusto-Benevenuto de Andrade¹, Oslei-Paes de Almeida⁴

¹ DDS, PhD, Oral Pathology, Department of Oral Diagnosis and Pathology, Federal University of Rio de Janeiro School of Dentistry, Brazil

² DDS, Division of Pathology, Centro Clínico de Cabeza y Cuello/ Hospital Herrera Llerandi, Guatemala

³ MD, Division of Otorhinolaryngology - Head and Neck Surgery, Centro Clínico de Cabeza y Cuello/ Hospital Herrera Llerandi, Guatemala

⁴ DDS, PhD, Oral Pathology Section, Department of Oral Diagnosis, Piracicaba Dental School, University of Campinas, Brazil

Correspondence:

*Department Oral Diagnosis and Pathology
 Federal University of Rio de Janeiro School of Dentistry
 Av. Carlos Chagas Filho 373. Prédio do CCS, Bloco K
 2º andar, Sala 56. Ilha da Cidade Universitária
 Rio de Janeiro-RJ, Brasil
 brunoabandrade@gmail.com*

Received: 28/03/2017

Accepted: 14/04/2017

Romañach MJ, Carlos R, Nuyens M, de Andrade BAB, de Almeida OP. Extraskeletal myxoid chondrosarcoma of the masticator space in a pediatric patient. J Clin Exp Dent. 2017;9(6):e825-31.
<http://www.medicinaoral.com/odo/volumenes/v9i6/jcedv9i6p825.pdf>

Article Number: 53888 <http://www.medicinaoral.com/odo/indice.htm>
 © Medicina Oral S. L. C.I.F. B 96689336 - eISSN: 1989-5488

eMail: jced@jced.es

Indexed in:

Pubmed
 Pubmed Central® (PMC)
 Scopus
 DOI® System

Abstract

Extraskeletal myxoid chondrosarcoma (EMC) is a malignant soft-tissue neoplasm rarely described in the head and neck region of children and adolescents. We describe a case of EMC affecting the masticator space and a literature review. A 13-year-old boy who presented a large painless, diffuse mass causing progressive midfacial asymmetry of 6 months duration. Histopathological evaluation revealed a multinodular lesion, containing scattered round vacuolated tumor cells dispersed in an abundant myxoid stroma, separated by fibrous septae. Immunohistochemical analysis revealed positivity for vimentin, neuron-specific enolase, and chromogranin. The Ki-67 labelling index was 42%. The patient was treated surgically with tumor resection followed by adjuvant local radiotherapy. The patient died 1 year after initial diagnosis due to locoregional tumor dissemination. EMC should be considered in the differential diagnosis of myxoid neoplasms in the head and neck region.

Key words: Extraskeletal myxoid chondrosarcoma, masticator space, parapharyngeal space, immunohistochemistry, children.

Introduction

Extraskeletal myxoid chondrosarcoma (EMC) is a rare myxoid tumor accounting for less than 3% of all soft tissue sarcomas (1). Despite the terminology, EMC does

not present convincing evidence of cartilaginous differentiation, and recently, a neuroectodermic origin has been proposed (2). Most cases exhibit the specific reciprocal translocation t(9;22) (3).

EMC mainly affects the lower limbs of male patients in their fifth and sixth decades of life, presenting as a painful and tender soft-tissue swelling (1-3). Rarely, EMC occurs in pediatric patients (4) or in other anatomical sites including the head and neck region (3). EMC shows a high signal in T2 weighted magnetic resonance images (MRI), being directly proportional to its myxoid component (5).

Microscopically, the tumor cells of EMC typically present eosinophilic granular, frequently vacuolated cytoplasm with round to oval nuclei, morphologically resembling lipoblasts, immersed in a myxoid stroma in a multilobular arrangement, which is separated by fibrous septae (6-7). The immunophenotype of EMC include positivity for vimentin and variable staining for S-100 and neuroendocrine markers (3,6).

The most effective treatment for EMC is wide surgical excision since most of the cases show poor response to chemotherapy and radiotherapy (7). Local recurrence and distant metastases are common, with some cases presenting a prolonged survival (1,6-7).

To the best of our knowledge 33 EMC cases of the head and neck region have been reported in the literature, most of them affecting the neck, nasal cavity and intracranial cavity (Table 1) (2,7-33). Only four cases affected pediatric patients, (9,20,25,29) with two previous cases affecting the infratemporal fossa and parapharyngeal space (19,21).

Case Report

A 13-year-old male presented with a rapid enlarging painless diffuse mass located at the right midface and parotid region over the last 6 months. Slight asymmetry of the right commissure, trismus and mandibular asymmetry were evident on initial examination. There were no evidences of regional or distant metastasis. Past medical history included a previous surgical treatment attempt in his native country Honduras, three months prior to his referral (Fig. 1A). T1 weighted MRI showed a large hyperintense mass measuring 7 x 5 cm, located centrally at the right masticator space with extention into the mandibular ramus, masseter and pterygoïd muscles, parotid gland and parapharyngeal space. Contrast T2 weighted MRI exhibited a high signal with a multinodular and infiltrative pattern (Fig. 1B).

An incisional intraoral biopsy was performed under local anesthesia. The histopathological examination revealed multiple nodules containing tumor cells, immersed in an abundant myxoid stroma separated by fibrous septae. The tumor cells varied in shape from round to elongate, most displaying abundant eosinophilic cytoplasm and round to ovoid eccentrically located nuclei, which showed homogeneously distributed chromatin and inconspicuous nucleoli. Other cell types were recognized, mainly spindle, epithelioid and lipoblast-like cells (Fig.

2). The mitotic rate was low, averaging two mitotic figures per 10 high-power fields. Periodic acid-Schiff (PAS), with and without prior diastase digestion, demonstrated that the granular cytoplasmic material was glycogen. Immunohistochemical analysis (Table 2), showed positivity for vimentin, neuron-specific enolase (NSE), and chromogranin; whereas AE1/AE3, epithelial membrane antigen (EMA), S-100, desmin, muscle-specific actin (HHF35), CD57, Glucose transporter type 1 (Glut-1), synaptophysin, p53, p63, glial fibrillary acidic protein (GFAP), and podoplanin (D2-40) were negative. The Ki-67 labelling index was 42% after evaluation of 1000 cells per five high-power fields (Fig. 3). Fluorescent *in situ* hybridization was not performed; however, the histomorphological and immunohistochemical findings supported a final diagnosis of EMC.

There were no evidences of regional or distant metastases, and the patient was treated with en-bloc surgical resection, including ipsilateral hemi-mandibulectomy, total parotidectomy with facial nerve dissection, neck dissection level I to IV and reconstruction with a mandibular plate and major pectoralis flap. Macroscopically, the specimen measured 8 x 6 x 5 cm consisting of an irregularly shaped mass attached to the mandibular ramus, with a multilobular and gelatinous rubbery tissue. Focally, the tumor was present in one surgical margin, immediately anterior to the mandibular condyle. Microscopic evaluation revealed the same histopathological features found in the incisional biopsy. The patient received adjuvant radiotherapy but died after 1 year of follow-up due to complications of locoregional tumor dissemination to the skull base.

Discussion

Extraskeletal myxoid chondrosarcoma (EMC) is a rare myxoid soft tissue sarcoma first described as a distinct entity by Enzinger & Shiraki (1972) (2-3). Since the initial description, skeletal myxoid chondrosarcoma and EMC are considered different entities; (34) in fact, the latter does not show convincing evidences of cartilaginous origin (1-3). Moreover, most EMC present the reciprocal translocation t(9;22)(q22;q12) that recombines the genes *nuclear receptor subfamily 4, group A, member 3* (*NR4A3*, also termed *TEC*, *NOR1* or *CHN* [9q22]) and *Ewing sarcoma region 1* (*EWS* [22q12]).^{2,8} Other cytogenetic subgroups has been less commonly described, including t(9;17)(q22;q11) and t(9;15)(q22;q21) (2,3,8).

EMC of the head and neck region is rare, with only 33 cases reported in the English language literature to this date, including the present case (Table 1). In the head and neck region, the most common sites of EMC are the nasal cavity and neck, followed by intracranial cavity, clavicular region, maxilla, sphenoid sinus and temporal bone. To the best of our knowledge, there is only one previous report of EMC involving the masticator space

Table 1: Clinical features of 34 cases of extraskeletal myxoid chondrosarcomas of the head and neck region reported in the English language literature and the present case.

N	Authors	Age (y)/Gender	Location	Treatment	Recurrence, follow-up
1	Englert <i>et al.</i> (1978) ⁸	43/M	Mandibular metastasis	Palliative	NR
2-3	Tsuneyoshi <i>et al.</i> (1981) ⁹	16/M	Nasal cavity	S	Yes, 5 months - Died
		66/M	Neck	S	No, 2 months
4	Charabi <i>et al.</i> (1989) ¹⁰	34/F	Temporal bone	S*	No, 18 months
5	Liu-Shindo <i>et al.</i> (1989) ¹¹	51/F	Skin, over the mentum	S, Rx	No, 15 months
6	Jawad <i>et al.</i> (1991) ¹²	45/M	Maxillary sinus	S	No, 18 months
7	Salcman <i>et al.</i> (1992) ¹³	28/F	Intracranial	S, Rx	Yes, 22 months
8	Sato <i>et al.</i> (1993) ¹⁴	43/F	Intracranial	S, Rx, Ch	Yes, NR - Died
9-10	Antonescu <i>et al.</i> (1998) ¹⁵	53/M	Neck	S	No, 4 months
		82/M	Neck	S	Yes, 60 months - Died
11	Worley <i>et al.</i> (1999) ¹⁶	42/M	External auditory meatus	S	No, 9 months
12	Oshiro <i>et al.</i> (2000) ¹⁷	66/M	Neck, scapula	NR	No, 12 months
13	De Las Casas <i>et al.</i> (2000) ¹⁸	44/M	Spheinodal sinus	S, Rx	No, 16 months
14-15	Goh <i>et al.</i> (2001) ²	65/M	Epidural	NR	NR
		70/M	Supraclavicular	NR	NR
16	Bahri <i>et al.</i> (2002) ¹⁹	67/F	Parapharyngeal space	S, Rx	No, 7 months
17	González-Lois <i>et al.</i> (2002) ²⁰	17/F	Intracranial	S, Rx	Yes, 20 months
18	Acero <i>et al.</i> (2003) ²¹	22/F	Infratemporal fossa	S, Rx	No, 36 months
19-20	Jérôme-Marson <i>et al.</i> (2003) ²²	67/M	Nasal cavity	S, Rx	NR, 7 months
		71/F	Sphenoidal sinus	S, Rx	NR, 4 months
21	Cummings <i>et al.</i> (2004) ²³	63/M	Jugular foramen	NR	NR
22	Ceylan <i>et al.</i> (2006) ²⁴	35/F	Nasal cavity	S	No, 9 months
23	Jörg <i>et al.</i> (2006) ²⁵	8/M	Maxilla	S	No, 18 months
24	Saint-Blancard <i>et al.</i> (2006) ²⁶	67/F	Neck	S	NR
25	Nakazora <i>et al.</i> (2006) ²⁷	48/M	Clavicle	S	No, 36 months
26	Betz <i>et al.</i> (2007) ²⁸	88/NR	Nasal septum	S	No, 13 months
27	Kim <i>et al.</i> (2007) ²⁹	10/M	Sinonasal cavity	S, Rx*	NR
28	Drilon <i>et al.</i> (2008) ⁷	NR	NR	NR	NR
29	O'Brien <i>et al.</i> (2008) ³⁰	26/F	Cerebellopontine angle	S, Rx	No, 12 months
30	Willem <i>et al.</i> (2008) ³¹	32/M	Neck	NR	NR
31	Deik <i>et al.</i> (2009) ³²	94/M	Supraclavicular	NR	NR
32	Kaplan <i>et al.</i> (2010) ³³	37/F	Maxillary sinus	S, Rx	No, 18 months
33	Oh <i>et al.</i> (2013) ³⁵	62/F	Neck	S	NR
34	Current case (2017)	13/M	Masticator space	S, Rx	Yes, 12 months - Died

(21). Most of the patients presenting EMC are in their fifth to seventh decade of life. At present, there are only 3 reported cases affecting the oral and maxillofacial region in pediatric patients, (25,29) including our case. Tumors involving the facial region are usually diagnosed after reaching large size, destroying underlying bone with invasion into the subcutaneous soft tissues (20-21,29). The most commonly accepted treatment is surgical resection, but due to technical complexities related to this anatomical region, complete tumor resection often is not achieved, resulting in poorer prognosis(20-21). In

the present case, the superior margin was microscopically compromised, and the adjuvant radiation therapy did not prevent local tumor dissemination, causing the death of the patient. Nevertheless, Acero *et al.* (21) reported a case of EMC affecting the infratemporal fossa and masticator space of a 22-year-old female patient, which was treated by surgical excision followed by adjuvant radiotherapy and no signs of recurrence was seen 3 years of post-treatment follow-up. Imaging features of EMC include a multi-nodular soft tissue proliferation with high intensity signal on T2-

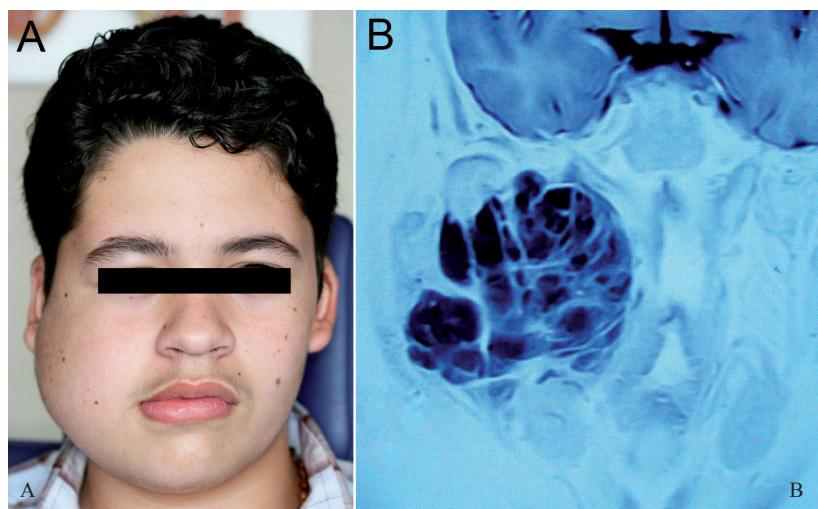

Fig. 1: Clinical and imaging features of extraskeletal myxoid chondrosarcoma: (A) Patient with EMC of the masticator space showing a large painless swelling involving the right mid-face and parotid region. Note the deviation of the right commissure. (B) Inverted image of contrasted T2-weighted MRI showing a large multinodular tumor with trabecular configuration infiltrating adjacent structures (coronal section).

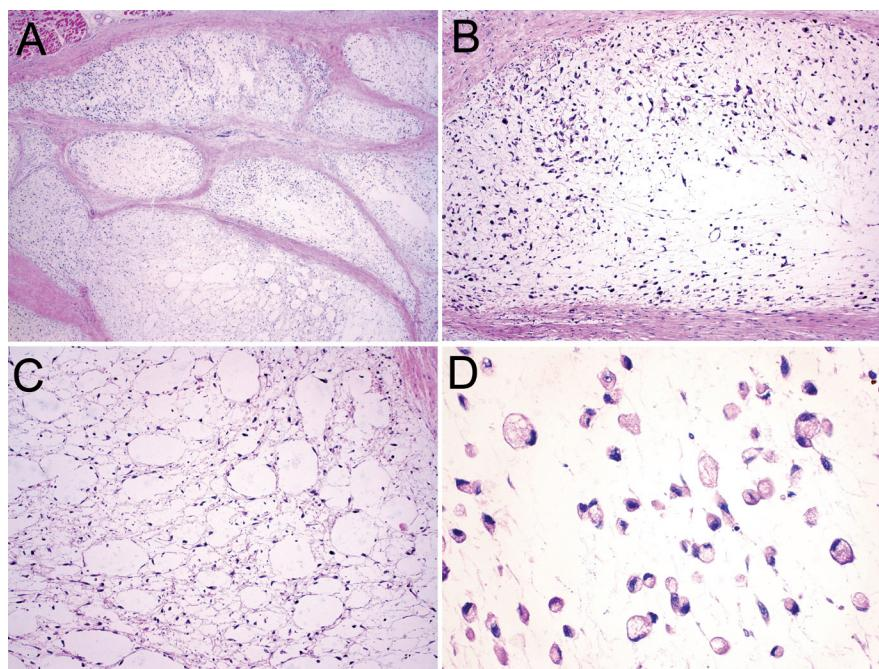

Fig. 2: Microscopic features of extraskeletal myxoid chondrosarcoma: (A) Myxoid tumor nodules separated by fibrous septae, containing neoplastic cells (HE, x25). (B) Oval to round tumor cells of different sizes showing lightly eosinophilic to clear cytoplasm within a myxoid stroma. Hypercellular areas are distributed along the periphery of the myxoid nodules (HE, x100). (C) Areas of the tumors contain round to ovoid empty spaces resembling adipose tissue on lower power. (HE, x100). (D) Detail of lipoblast-like cells presenting eosinophilic, vacuolated cytoplasm and round displaced nuclei (HE, x400).

weighted MRI and heterogeneous enhancement on contrasted images, (5) as observed in the present case. Grossly, the majority of EMC presents as a large well demarcated tumor with nodular areas of gelatinous appearance, (5,9) as also found in the present case.

Microscopically the nodular gelatinous areas correspond to the myxoid stroma, demarcated by fibrous septa.¹⁻³ Tumor cells are immersed on this matrix, isolated or more typically forming interconnecting cords or clusters. The cells show granular or vacuolated eosinophilic

Table 2: Antibodies used for immunohistochemistry and results positive/negative in extraskeletal myxoid chondrosarcoma of the masticator space.

Antibody	Source/Clone	Dilution	Results
Vimentin	Dako ^{®a} , Vim 3B4	1:400	++
NSE	Dako ^{®a} , BBS/NC/VI-H14	1:800	+
Chromogranin	Dako ^{®a} , polyclonal	1:800	+
Pan-CK	Dako ^{®a} , AE1/AE3	1:500	Neg
EMA	Dako ^{®a} , E29	1:400	Neg
Desmin	Dako ^{®a} , D33	1:1000	Neg
Synaptophysin	Dako ^{®a} , SY38-1/100	1:100	Neg
CD57	Dako ^{®a} , NK 1	1:800	Neg
Glut-1	Biosystems ^{®b} , polyclonal	1:100	Neg
S100	Dako ^{®a} , polyclonal	1:10000	Neg
SMA	Dako ^{®a} , 1A4	1:400	Neg
MSA	Dako ^{®a} , HHF-35	1:800	Neg
p53	Dako ^{®a} , DO-7	1:200	Neg
p63	Dako ^{®a} , 4A4	1:600	Neg
GFAP	Dako ^{®a} , 6F2	1:400	Neg
D2-40	Dako ^{®a} , D2-40	1:100	Neg
Ki-67	Dako ^{®a} , MIB-1	1:100	+ (42%)

CK, Cytokeratin; EMA, Epithelial membrane antigen; NSE, Neuron-specific enolase; SMA, Alfa-smooth muscle actin; MSA, Muscle-specific actin; GFAP, Glial fibrillary acidic protein; +, positive, ++, strong positive; ^aDako A/S, Glostrup, Denmark. ^bDiagnostic ByoSystems, Pleasanton, CA.

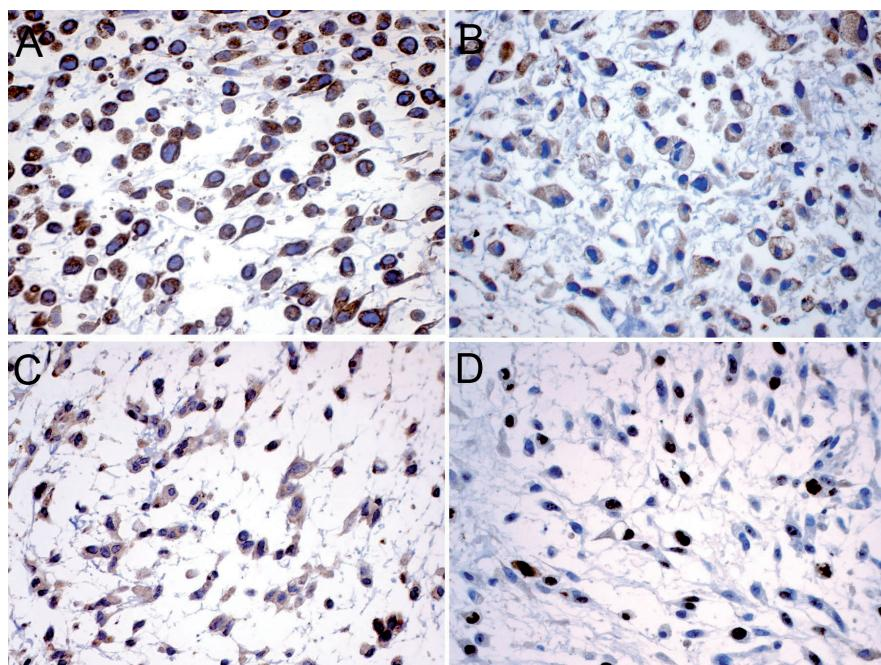

Fig. 3: Immunohistochemical profile of extraskeletal myxoid chondrosarcoma: (A) vimentin (IHC, x400), (B) neuron-specific enolase (IHC, x400), (C) chromogranin (IHC, x400). (D) Nuclear staining for Ki-67 with index labeling of 42% (IHC, x400).

cytoplasm, containing round nuclei with inconspicuous nucleoli (1-3,6). Characteristically, diastase-sensitive PAS positive staining demonstrates glycogen in the tumor cells. The classic EMC morphology might not be seen in some cases, where more cellular areas with minimal myxoid matrix and tumor cells with epithelioid, rhabdoid and spindle cell features are observed (3). Mitotic figures are uncommon while intratumoral haemorrhage can be observed (1,3,6). The present case showed the classic morphology of EMC, which facilitated the diagnosis.

The EMC immunophenotype includes diffuse positivity for vimentin (77%), focal positivity for synaptophysin (59%), NSE (54%) and S-100 protein (31%), while chromogranin is expressed in a minority of cases. Epithelial markers such as cytokeratins and EMA are usually negative (2,6). Expression of these markers and/or demonstration of neuro-secretory granules by electron microscopy support the hypothesis of a possible neuroendocrine differentiation (3), indicating that the term chondrosarcoma is inappropriate. The present case showed the typical histological morphology, and positivity for vimentin, NSE and chromogranin, confirming the diagnosis. The Ki-67 index found on this case can be considered high (42%), explaining in part the aggressive clinical behavior, however, the affected anatomical region and initial incomplete surgical treatment also contributed to the fatal disease progression. The extraskeletal site was supported by imaging evaluation, and was confirmed during the surgical procedure.

EMC may show typical, alternating hypercellular and hypocellular areas, and these aspects should be considered in the differential diagnosis (6). As for cases of typical EMC, our histological differential diagnosis included myxoid tumors such as chordoma, parachordoma, myxoid liposarcoma, and myxofibrosarcoma. Because of the patient's age and the epithelioid morphology of some tumor cells, embryonal rhabdomyosarcoma, epithelioid sarcoma and extrarenal rhabdoid tumor were also considered, but as less likely possibilities. Histological characteristics as absence of physalliferous cells, elongated curvilinear blood vessels, salivary gland duct-like structures, rhabdomyoblasts, globoid cytoplasmic inclusions of rhabdoid cells and cytokeratin, S-100 and myogenic markers negativity helped to exclude these possibilities (48). In EMC cases with non-classic morphology or hypercellular-predominant areas, molecular studies such as FISH or RT-PCR may be required to confirm the diagnosis (2,3).

As mentioned above, the treatment of choice for patients with EMC is surgical tumor resection with clear margins (7,21). Although EMC was previously considered a low-grade sarcoma, currently its prognosis has been reported as unfavorable with a high mortality rate, particularly for pediatric patients and tumors larger than 10 cm (1,3-4).

Almost half of EMC cases present local recurrence and distant metastasis, despite the estimated 5 years survival rate of 90% (6). In cases with microscopically positive margins, high doses of adjuvant radiation therapy have been useful for the control of local tumor dissemination in contrast with chemotherapy, which plays limited or no role (7). In the present case, the surgical resection of a large tumor involving the masticator space of a pediatric patient was technically difficult, and was followed by adjuvant radiotherapy. Unfortunately, the patient died after 1 year of follow-up due local recurrence of disease.

In summary, we report a rare case of EMC affecting the masticator space and adjacent structures of a pediatric patient with unfavorable outcome. Clinicians and pathologists should be aware to consider EMC in the differential diagnosis of myxoid neoplasms in the head and neck region.

References

1. Lucas DR, Heim S. Extraskeletal myxoid chondrosarcoma. In: Fletcher CDM, Unni KK, Mertens F, editors. World Health Organization Classification of Tumours. Pathology and Genetics of Tumours of Soft Tissue and Bone. IARC Press: Lyon. 2002;213-5.
2. Goh YW, Spagnolo DV, Platten M, Caterina P, Fisher C, Oliveira AM, et al. Extraskeletal myxoid chondrosarcoma: a light microscopic, immunohistochemical, ultrastructural and immuno-ultrastructural study indicating neuroendocrine differentiation. *Histopathology*. 2001;39:514-24.
3. Hisaoka M, Hashimoto H. Extraskeletal myxoid chondrosarcoma: updated clinicopathological and molecular genetic characteristics. *Pathol Int*. 2005;55:453-63.
4. Hachitanda Y, Tsuneyoshi M, Daimaru Y, et al. Extraskeletal myxoid chondrosarcoma in young children. *Cancer*. 1988;61:2521-6.
5. Tateishi U, Hasegawa T, Nojima T, Takegami T, Arai Y. MRI features of extraskeletal myxoid chondrosarcoma. *Skeletal Radiol*. 2006;35:27-33.
6. Meis-Kindblom JM, Bergh P, Gunterberg B, Kindblom LG. Extraskeletal myxoid chondrosarcoma: a reappraisal of its morphologic spectrum and prognostic factors based on 117 cases. *Am J Surg Pathol*. 1999;23:636-50.
7. Drilon AD, Popat S, Bhuchar G, et al. Extraskeletal myxoid chondrosarcoma: a retrospective review from 2 referral centers emphasizing long-term outcomes with surgery and chemotherapy. *Cancer*. 2008;113:3364-71.
8. Englert TP, Kahn MR, Bushkoff SH, Mendelow H. Mandibular metastasis of an extraskeletal myxoid chondrosarcoma arising on the plantar surface of the foot: report of case. *J Oral Surg*. 1978;36:401-5.
9. Tsuneyoshi M, Enjoji M, Iwasaki H, Shinohara N. Extraskeletal myxoid chondrosarcoma: a clinicopathologic and electron microscopic study. *Acta Pathol Jpn*. 1981;31:439-7.
10. Charabi S, Engel P, Bonding P. Myxoid tumours in the temporal bone. *J Laryngol Otol*. 1989;103:1206-9.
11. Liu-Shindo M, Rice DH, Sherrod AE. Extraskeletal myxoid chondrosarcoma of the head and neck: a case report. *Otolaryngol Head Neck Surg*. 1989;101:485-8.
12. Jawad J, Lang J, Leader M, Keane T. Extraskeletal myxoid chondrosarcoma of the maxillary sinus. *J Laryngol Otol*. 1991;105:676-7.
13. Salcman M, Scholtz H, Kristoff D, Numaguchi Y. Extraskeletal myxoid chondrosarcoma of the falx. *Neurosurgery*. 1992;31:344-8.
14. Sato K, Kubota T, Yoshida K, Murata H. Intracranial extraskeletal myxoid chondrosarcoma with special reference to lamellar inclusions in the rough endoplasmic reticulum. *Acta Neuropathol*. 1993;86:525-8.
15. Antonescu CR, Argani P, Erlandson RA, Healey JH, Ladanyi M, Huvos AG. Skeletal and extraskeletal myxoid chondrosarcoma: a

- comparative clinicopathologic, ultrastructural, and molecular study. *Cancer*. 1998;83:1504-21.
16. Worley GA, Wareing MJ, Sergeant RJ. Myxoid chondrosarcoma of the external auditory meatus. *J Laryngol Otol*. 1999;113:742-3.
 17. Oshiro Y, Shiratsuchi H, Tamiya S, Oda Y, Toyoshima S, Tsuneyoshi M. Extraskeletal Myxoid Chondrosarcoma with Rhabdoid Features, with Special Reference to Its Aggressive Behavior. *Int J Surg Pathol*. 2000;8:145-52.
 18. De Las Casas LE, Singh HK, Halliday BE, Xu F, Strausbauch PH, Silverman JF. Myxoid chondrosarcoma of the sphenoid sinus and chondromyxoid fibroma of the iliac bone: cytomorphic findings of two distinct and uncommon myxoid lesions. *Diagn Cytopathol*. 2000;22:383-89.
 19. Bahri I, Boudawara T, Sellami A, Khabir A, Ghorgel M, Drira M, et al. A rare tumor of the parapharyngeal space: myxoid chondrosarcoma. *Ver Laryngol Otol Rhinol (Bord)*. 2002;123:255-8.
 20. González-Lois C, Cuevas C, Abdullah O, Rico JR. Intracranial extraskeletal myxoid chondrosarcoma: case report and review of the literature. *Acta Neurochir (Wien)*. 2002;144:735-40.
 21. Acero J, Escrig M, Gimeno M, Montenegro T, Navarro-Vila C. Extraskeletal myxoid chondrosarcoma of the infratemporal fossa: a case report. *Int J Oral Maxillofac Surg*. 2003;32:342-5.
 22. Jérôme-Marson V, Uro-Coste E, Lacoste-Collin L, Gomez-Brouchet A, Serrano E, Delisle MB. Extraskeletal myxoid chondrosarcoma of the nasopharynx. *Ann Pathol*. 2003;23:253-7.
 23. Cummings TJ, Bridge JA, Fukushima T. Extraskeletal myxoid chondrosarcoma of the jugular foramen. *Clin Neuropathol*. 2004;23:232-7.
 24. Ceylan K, Kizilkaya Z, Yavanoglu A. Extraskeletal myxoid chondrosarcoma of the nasal cavity. *Eur Arch Otorhinolaryngol*. 2006;263:1044-7.
 25. Jörg S, August C, Stoll W, Alberty J. Myxoid chondrosarcoma of the maxilla in a pediatric patient. *Eur Arch Otorhinolaryngol*. 2006;263:195-8.
 26. Saint-Blancard P, Jancovici R, Ceccaldi B, Lagace R, Sastre-Garau X. Extraskeletal myxoid chondrosarcoma of the neck: report of a case with lymph nodes metastasis. *Rev Med Interne*. 2006;27:160-2.
 27. Nakazora S, Kusuzaki K, Matsubara T, Shintani K, Matsumine A, Fukutome K, et al. Extraskeletal myxoid chondrosarcoma arising from the clavicle. *Oncol Rep*. 2006;16:115-8.
 28. Betz CS, Janda P, Arbogast S, Leunig A. Myxoma and myxoid chondrosarcoma of the nasal septum: two case reports. *HNO*. 2007;55:51-5.
 29. Kim YJ, Im SA, Lim GY, et al. Myxoid chondrosarcoma of the sино-nasal cavity in a child: a case report. *Korean J Radiol*. 2007;8:452-5.
 30. O'Brien J, Thornton J, Cawley D, et al. Extraskeletal myxoid chondrosarcoma of the cerebellopontine angle presenting during pregnancy. *Br J Neurosurg*. 2008;22:429-32.
 31. Willems SM, Schrage YM, Baelde JJ, et al. Myxoid tumours of soft tissue: the so-called myxoid extracellular matrix is heterogeneous in composition. *Histopathology*. 2008;52:465-74.
 32. Deik A, Azizi E, Shapira I, Boniece IR. Supraclavicular extraskeletal myxoid chondrosarcoma presenting with a sensorimotor poly-neuropathy associated with anti-Hu antibodies. *Oncology (Williston Park)*. 2009;23:718-21.
 33. Kaplan I, Shah SS, Nicolaou-Ioannou Z, Fliss DM. Clinical-pathological conference: case 1. *Head Neck Pathol*. 2010;4:214-20.
 34. Antonescu CR, Argani P, Erlandson RA, Healey JH, Ladanyi M, Huvos AG. Skeletal and extraskeletal myxoid chondrosarcoma: a comparative clinicopathologic, ultrastructural, and molecular study. *Cancer*. 1998;83:1504-21.
 35. Oh YJ, Yang I, Yoon DY, et al. Extraskeletal myxoid chondrosarcoma of the neck. *Dentomaxillofac Radiol*. 2013;42:31808012.

Conflict of Interest

The authors declare that they have no conflict of interest.