

Case Report Open Access

Benign Metastasizing Leiomyomas of the Lungs: A Case Report

Agnieszka Maździarz^{1*}, Jolanta Kupryjańczyk² and Beata Śpiewankiewicz²

¹Department of Gynecologic Oncology, Maria Sklodowska-Curie Memorial Cancer Centre and Institute of Oncology in Warsaw, Warsaw, Poland ²Department of Pathology and Laboratory Diagnostics, Maria Sklodowska-Curie Memorial Cancer Centre and Institute of Oncology in Warsaw, Warsaw, Poland

Abstract

Background: Benign metastasizing leiomyoma (BML) is a very rare condition, which is paradoxically called benign metastases and occurs among patients with previous history of leiomyomas.

Case presentation: We report a case of a 46-year-old woman diagnosed with benign metastasizing leiomyomas of the lungs, 16 years after uterine leiomyoma removal. The patient presented with the exertion dyspnea and dry cough lasting for several weeks. CT scan was indicative of metastatic lesions in the lung and no pathological findings within the lesser pelvis and abdominal cavity.

The patient underwent right video thoracoscopy followed by thoracotomy with wedge and marginal resections of the right lung tissue containing tumors. The histopathological diagnosis was: benign metastasizing leiomyomas.

The patient received a single dose of Triptorelinum (Diphereline SR 3.75)-GnRH analog.

Control CT performed 4, 12, 36 months later showed stabilization. The patient has been symptom-free for 5 years.

- 1. BML is very rare disease-no more than 100 cases have been described. Our treatment methods include: surgical resection, hormonal manipulation and observation.
- 2. An individual treatment strategy or observation should be consider for each patient with BML

Keywords: Benign metastasizing leiomyoma; BML; Leyomyoma

Abbreviations: BML: Benign Metastasizing Leiomyoma; CT: Computed Tomography; GnRH: Gonadotropin-Releasing Hormone; HPF: High-Power Field; Ki-67: Monoclonal Antibody; ER: Estrogen Receptor; PR: Progesterone Receptor; FSH: Follicular Stimulating Hormone; NLV: Normal Limit Values; LHRH: Luteinizing Hormone Releasing Hormone; TTF-1: Thyroid-Specific Transcription Factor-1.

Background

The term "metastasizing fibroleiomyoma" was first used by Steiner in 1939. The author employed this term to describe well delineated, uni- or, more frequently, multifocal nodules consisting of proliferating smooth muscle cells, located in the lungs of female patients, who had undergone hysterectomy due to uterine leiomyomas [1]. BML occur extremely rarely. No more than 100 cases have been described in literature [2,3]. Currently, the term "benign metastasizing leiomyoma" indicates leiomyomas, which are paradoxically called benign metastases and occur among patients with previous history of leiomyomas. We report a case of 46-year-old patient diagnosed with benign metastasizing leiomyomas of the lungs, 16 years after uterine leiomyoma removal.

Case Presentation

The 46-year-old patient (gravid 3, para 3) presented with the exertion dyspnea and dry cough lasting for several weeks. She had undergone a uterine subserosal leiomyoma removal (enucleation) 16 years earlier. That tumor had measured 9 cm in diameter. Microscopic examination showed a cellular leiomyoma with the mitotic index of 3/10 HPF, proliferative index-Ki-67 ca. 1%, ER +, PR +++. During the following 13 years, the patient recived oral contraceptives (0.250 mg Norgestimatum + 0,035 mg Ethinyloestradiolum-Cilest Jansen-Cilag International NV). The patient discontinued contraceptive agents 3 years before admission to the hospital and has not been menstruating ever since.

Computed Tomography imaging revealed homogenous, hyperdense, round, well-delineated lesions of 5-20 mm in diameter, distributed in the middle lobe of the right lung, on the border of 5th and 7th segment. A dominant lesion was present with mediastinal pleura. It measured 40 x 26mm, was continuous and presented with mixed density of 9-80 HU. There was an enhancement in the solid part of the lesion following the IV contrast agent administration. Pleural laminae were segmentally thickened, at the locations of the subpleural metastatic changes, mostly in the peripheral paravertebral regions of the lungs. Mediastinal lymph nodes were not enlarged. Tracheal and bronchial lumina, pleural cavities and organs of mediastinum were unremarkable. Computed Tomography Imaging was indicative of metastatic lesions.

Gynecologic examination did not reveal any abnormalities. The transvaginal ultrasound examination revealed: the uterine corpus was of variable echogenicity and measured: $45 \times 40 \times 41$ mm. The uterine cavity was empty. The endometrium was linear and thin (2 mm). Both ovaries were not palpable; they were both normal. CT scan showed no pathological findings within the lesser pelvis and abdominal cavity. Hormonal tests indicated that the patient was in the postmenopausal period:

*Corresponding author: Maździarz A, Department of Gynecologic Oncology, The Maria Sklodowska-Curie Memorial Cancer Centre and Institute of Oncology in Warsaw, 02-781 Warsaw, Roentgena Street 5, Poland, Tel: +48 22 546 22 95; E-mail: agaem855@interia.pl

Received February 17, 2016; Accepted April 19, 2016; Published April 21, 2016

Citation: Maździarz A, Kupryjańczyk J, Śpiewankiewicz B (2016) Benign Metastasizing Leiomyomas of the Lungs: A Case Report. J Cancer Sci Ther 8: 080-083. doi:10.4172/1948-5956.1000396

Copyright: © 2016 Maździarz A, et al. This is an open-access article distributed under the terms of the Creative Commons Attribution License, which permits unrestricted use, distribution, and reproduction in any medium, provided the original author and source are credited.

Estradiol: 14.6 pg/ml, for postmenopausal women NLV: <54.7

Progesterone: 0.159 ng/mL, NLV: <0.8

FSH 64.81 mIU/mL, NLV: 25.8-134.8

The patient underwent right video thoracoscopy followed by thoracotomy with wedge and marginal resections of the right lung tissue containing tumors. The histopathological diagnosis was: benign metastasizing leiomyomas containing entrapped structures of the bronchial epithelium (Figure 1). The leiomyoma showed strong expression of estrogen (Figure 2) and progesterone receptors, present in 100% of cells. The Ki-67 proliferation index was below 1%. The entrapped epithelial structures were positive for TTF-1, a marker of bronchial epithelium (Figure 3).

Due to the significant obesity of the patient and high probability of the peripheral conversion to estrone, the patient received a single dose of Triptorelinum (Diphereline SR 3.75)-GnRH analog (Figure 4).

Control CT performed 4, 6, 12, 36 months later showed stabilization in numerous and size of other changes. Patient with no complaints has been under follow-up for 5 years (Figure 5).

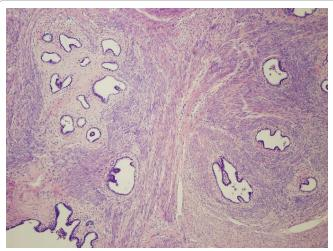

Figure 1: BML of the lungs-smooth muscle cells surrounding bronchiole (40x).

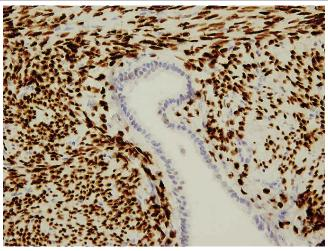

Figure 2: Metastasizing leiomyoma (ER 200x). Strong ER expression in the smooth muscle cells and negativity of the broncholi.

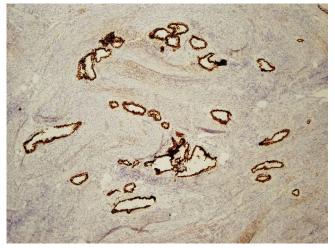

Figure 3: Metastasizing leiomyoma TTF 140x. TTF1 expression in the bronchioli. Epithelium, and negativity of the surrounding smooth muscle cells.

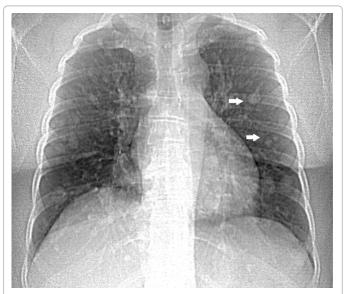

Figure 4: Multiple round nodular opacities in chest roentgenogram. Biopsy disclosed BML.

Discussion

BML is most frequently diagnosed in women aged 30-74 years [2,4]. There are only 3 cases described concerning patients older than 70 yrs. The majority of women with BML report a hysterectomy in the past. The surgery had been performed due to leiomyomas, on average ca. 10 years earlier (1-20 years) [2,5,6]. However, the changes in lungs may also occur before hysterectomy [7]. BML is most frequently diagnosed by accident, during radiologic imaging performed due to other indications. The disease is characterized by a mild course. Cough, dyspnea and chest pain are rarely present. However, there has been a report of this disease associated with poor prognosis [2]. The average size of the tumors in lungs ranges 0.5-10 cm. Most frequently, in 70% of the patients the lesions in the lungs occur bilaterally and multiple unilateral lesions are seen in 17% of cases. Solitary changes have been described in few cases only [8].

On imaging, these tumors do not appear calcified and show no

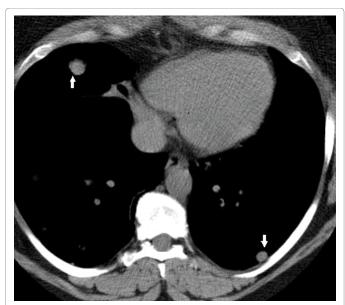

Figure 5: Multiple pulmonary nodules in CT (arrows). Biopsy disclosed BML.

contrast enhancement. Mediastinal or hilar lymphadenopathy, as well as pleural effusions, are rarely found [7,9]. The coexistence of pericardial effusion was described in one case report [7].

Even though the metastasizing leiomyomas are most commonly diagnosed in the lungs, they can also occur in the lymph nodes, peritoneal cavity, mediastinum, omentum, right atrium, right ventricle, muscular tissue, bones, spine and extraperitoneally [6,9-13].

There is also a case report on the benign leiomyomas metastasizing to the lungs, which coexisted with disseminated peritoneal leiomyomatosis [7].

The microscopic appearance of the BML is benign. They are composed of densely concentrated smooth muscle cells without encapsulation. Cell nuclei are quite homogenous in size and volume. Mitotic figures are rare. Necrosis is not observed; inflammation is minimal and is seen only sporadically. The tumors sometimes are paucicellular and collagenized [7].

Immunohistochemically, there is a strong reaction for desmin and muscle-specific actin, as well as a weak reaction for vimentin. Estrogen and progesterone receptors are also detected in the pulmonary lesions, but sometimes their expression is not so strong as in the anteceding uterine leiomyoma [7,11]. Therefore, some pathologists suggest that the pulmonary leiomyomas are rather metaplastic, not metastatic [11,14]. The hypotheses explaining histogenesis and metaplastic mechanisms are subject of discussion and controversy. In the past, they were described as multiple fibroleiomyomatous hamartomas, assuming they developed de novo in the lungs [6,7,13]. Currently, the majority of authors regard them as hematogenous metastases originating from benign leiomyomas with likely increased mitotic activity [7,9]. According to some, primary uterine tumors in these cases should be classified as low-grade leiomyosarcoma, due to their ability to metastasize. On the other hand, their benign microscopic appearance and clinical course contradicts such hypothesis [7,15]. It has also been suggested that smooth muscle proliferation occurring in various organs might result from the improper hormonal status [13]. BML should not be mistaken for lymphangioleiomyomatosis which is a disease caused by proliferation of smooth muscle cells in the lymphatic vessels of the lungs and lymph nodes. Among young patients, spontaneous pneumothorax, progressive dyspnea and pleural effusion may occur. The characteristic microscopic features are: hyperinflation and thinwalled cystic spaces [7].

The fact of their shrinkage, postmenopausal or following contraceptive therapy withdrawal, stands as the clinical proof of hormonal dependency of BML [2]. Since BML is extraordinarily rarely diagnosed, there is no standard treatment established for this disease. In the cases described in the literature the following options were applied: LHRH-agonists, anti-estrogens, aromatase inhibitors, progesterone, oophorectomy, hysterectomy, lung tumor removal or solely patient observation [16-18]. The appropriate treatment should be introduced following precise histopathologic diagnosis and determination of the hormonal status of the patient.

If women in the postmenopausal period show no clinical symptoms, they may be followed-up since these tumors might undergo spontaneous regression or stabilization during this period. Younger patients, before the menopause, undergo surgical or hormonal treatment. There is one report in the literature about malignant transformation from BML [15].

Conclusions

- BML is very rare disease-no more than 100 cases have been described. Our treatment methods include: surgical resection, hormonal manipulation and observation.
- An individual treatment strategy or observation should be considered for each patient with BML depending on the size and location of the tumor and the hormone receptors status.

References

- Steiner PE (1939) Metastasizing fibroleiomyoma of the uterus: Report of a case and review of the literature. Am J Pathol 15: 89-110.
- Funakoshi Y, Sawabata N, Takeda S, Hayakawa M, Okumura Y, et al. (2004) Pulmonary benign metastasizing leiomyoma from the uterus in a postmenopausal woman: report of a case. Surg Today 34: 55-57.
- Allen MS (2003) Multiple benign lung tumors. Semin Thorac Cardiovasc Surg 15: 310-314.
- Sapmaz F, Ergin M, Katrancioglu O, Gonlugur T, Gonlugur U, et al. (2008) Benign metastasizing leiomyoma. Lung 186: 271-273.
- Jautzke G, Müller-Ruchholtz E, Thalmann U (1996) Immunohistological Detection of Estrogen and Progesterone Receptors in Multiple and Well Differentiated Leiomyomatous Lung Tumors in Women with Uterine Leiomyomas (so-called Benign Metastasizing Leiomyomas): A Report on 5 Cases. Path res Pract 192: 215-223
- Esteban JM, Allen WM, Schaerf RH (1999) Benign metastasizing leiomyoma of the uterus: histologic and immunohistochemical characterization of primary and metastatic lesions. Arch Pathol Lab Med 123: 960-962.
- Abramson S, Gilkeson RC, Goldstein JD, Woodard PK, Eisenberg R, et al. (2001) Benign metastasizing leiomyoma: clinical, imaging, and pathologic correlation. AJR Am J Roentgenol 176: 1409-1413.
- Horstmann JP, Pietra GG, Harman JA, Cole NG, Grinspan S (1977) Spontaneous regression of pulmonary leiomyomas during pregnancy. Cancer 39: 314-321.
- Joseph V, Chacko G, Raghuram L, Rajshekhar V (2003) Benign metastasizing leiomyoma causing spinal cord compression. Surg Neurol 60: 575-577.
- Rivera JA, Christopoulos S, Small D, Trifiro M (2004) Hormonal manipulation of benign metastasizing leiomyomas: report of two cases and review of the literature. J Clin Endocrinol Metab 89: 3183-3188.
- 11. Fu Y, Li H, Tian B, Hu B (2012) Pulmonary benign metastasizing leiomyoma: a case report and review of the literature. World J Surg Oncol 10: 268.
- 12. Galvin SD, Wademan B, Chu J, Bunton RW (2010) Benign metastasizing

Citation: Maździarz A, Kupryjańczyk J, Śpiewankiewicz B (2016) Benign Metastasizing Leiomyomas of the Lungs: A Case Report. J Cancer Sci Ther 8: 080-083. doi:10.4172/1948-5956.1000396

- leiomyoma: a rare metastatic lesion in the right ventricle. Ann Thorac Surg 89: 279-281.
- Kayser K, Zink S, Schneider T, Dienemann H, André S, et al. (2000) Benign metastasizing leiomyoma of the uterus: documentation of clinical, immunohistochemical and lecitin-histochemical data of ten cases. Virchows Arch 437:284-292.
- Uchida T, Tokumaru T, Kojima H, Nakagawaji K, Imaizumi M, et al. (1992) A case of multiple leiomyomatous lesions of the lung: an analysis of flow cytometry and hormone receptors. Surg Today 22: 265-268.
- Ogawa M, Hara M, Ozawa Y, Moriyama S, Yano M, et al. (2011) Benign metastasizing leiomyoma of the lung with malignant transformation mimicking mediastinal tumor. Clinical Imaging 35; 5: 401-404
- Sehgal R, Magrabi A (2013) Benign metastasizing leiomyoma: 'a sheep in wolf's clothing'. Commun Oncol 10: 122-125.
- 17. Chen S, Zhang Y, Zhang J, Hu H, Cheng Y, et al. (2013) Pulmonary benign metastasizing leiomyoma from uterine leiomyoma. World J Surg Oncol 11: 163.
- Shi C, Rui-Ming L, Tian L (2014) Pulmonary benign metastasizing leiomyoma: a case report and literature review. J Thorac Dis 6: 92-98.