

**Gastrointestinal hemangioma in childhood:
A rare cause of gastrointestinal bleeding**

**Eon Chul Han, MD^{1,2}, Soo-Hong Kim, MD³, Hyun-Young Kim, MD¹, Sung-Eun
Jung, MD¹, Kwi-Won Park, MD¹**

Department of Pediatric surgery, Seoul National University College of Medicine,
Seoul, Korea¹

Department of Surgery, Seoul National University College of Medicine, Seoul, Korea²

Department of Pediatric surgery, Pusan National University Hospital, Busan, Korea³

Correspondence to: Hyun-Young Kim, M.D. Professor, Department of Pediatric Surgery,
Seoul National University College of Medicine, 101 Daehangno (28 Yongon-dong),
Jongno-Gu, Seoul, 110-744, South Korea. spkhy2@snu.ac.kr

Telephone : +82-2-2072-2478

Fax : + 82-2-747-5130

Running title: Gastrointestinal hemangioma in childhood

Abstract

Gastrointestinal (GI) hemangiomas are relatively rare benign vascular tumors. The appropriate choice of diagnostic method depends on patient age, anatomic location, and presenting symptoms. However, GI hemangiomas are not usually highly ranked on the list of suspected causes of GI bleeding in children because of their rarity. On the basis of past medical history, laboratory results, and imaging study findings, the patient could be treated with medication or by surgery. Herein, we report on 3 cases of GI hemangioma found in the small bowel, rectum, and GI tract (multiple hemangiomas). A better knowledge and understanding of GI hemangioma should help reduce the delay in diagnosis and avoid inappropriate management. Although it is rare, GI hemangiomas should be considered in the differential diagnosis of GI bleeding.

Key words: Cavernous hemangioma, Vascular neoplasms, Blue rubber nevus syndrome, Gastrointestinal hemorrhage, Surgery

Introduction

Gastrointestinal (GI) hemangiomas are relatively rare benign vascular tumors. Although GI hemangiomas can occur anywhere along the GI tract, they most frequently occur in the small bowel, followed by the colon and rectum¹⁾. Most patients with GI hemangiomas experience GI bleeding, which may require blood transfusion, with melena and/or hematochezia. GI hemangioma is not usually a highly suspected cause of GI bleeding in children because of its rarity. Herein, we report on 3 cases of jejunal, rectal, and multiple GI hemangiomas, presenting with GI bleeding in children.

Korean JJP Accepted diatrics

CASE REPORT

Case 1

A 13-month-old boy presented with melena and non-bilious vomiting for 15 days. On arrival at our center, his heart rate was increased to 142 beats/min, but other vital signs including blood pressure and body temperature were stable. On physical examination, his abdomen was soft and flat with no pain or tenderness. The conjunctiva was mildly anemic. Laboratory findings revealed that the serum hemoglobin level, hematocrit, mean corpuscular volume (MCV), mean corpuscular hemoglobin level, and mean corpuscular hemoglobin concentration were 8.4 g/dL, 27.1%, 71.7 fL, 22.2 pg, and 31.0 g/dL, respectively. No evidence of ectopic gastric mucosa was found on ^{99m}Tc-pertechnetate scanning. The origin of the bleeding could not be traced even on the esophagogastroduodenoscopy. Abdominal ultrasonography and computed tomography (CT) showed severe segmental bowel wall thickening at the distal small bowel, suggestive of lymphoma or non-specific ileitis (Figure 1).

On explorative laparotomy, a 5 × 3 cm spongy mass was detected at the jejunum (Figure 2). Segmental resection of the jejunum, including the mass was performed. Histologic examination revealed dilatated venous malformation with calcification and thrombosis, compatible with cavernous hemangioma, involving the submucosa up to the subserosa of the jejunum (Figure 3). The patient was discharged on the 7th postoperative day without any problems. He did not experience recurrence and had no problems in his daily life thereafter.

Case 2

An 8-year-old boy presented with a 3-month history of hematochezia. Physical examination

did not reveal any abnormalities. Laboratory findings revealed that the serum hemoglobin level, hematocrit, and MCV were 12.2 g/dL, 37.0%, and 74.9 fL, respectively. CT and colonoscopy showed a cystic loculated mass in the anterior wall of the rectum with an intraluminal and exophytic component on the left side (Figure 4). We attempted angiography with embolization; however, angiography was not successful because there were no definite feeding arteries for the hemangioma. The patient underwent the Swenson procedure with resection of the rectal hemangioma. Pathologic examination indicated cavernous hemangioma. The patient was discharged on the 12th postoperative day without any problems. He kept fully recovered and has a good health status.

Case 3

The patient was a 15-year-old girl with blue rubber bleb nevus syndrome. At the age of 7 years, she had undergone sclerotherapy to treat multiple raised, bluish-purple lesions over the trunk, limbs, and anterior chest under a suspected diagnosis of cutaneous hemangioma. At the age of 9 years, she presented with dizziness. Esophagogastroduodenoscopy revealed a gastric hemangioma, and the patient was conservatively managed. At the age of 11, she presented with melena. Capsule endoscopy showed purple vasculoectasias in the jejunum and distal ileum, raising suspicions of intestinal hemangiomas (Figure 5). The patient underwent small bowel segmental resection and excisional biopsy with primary repair of the stomach. Surgical findings included scattered blueberry-like hemangiomas of various sizes in the stomach and small bowel (Figure 6). Postoperative histologic examination indicated cavernous hemangioma. Four years later, the patient was re-admitted for treatment of dyspnea and syncope. Capsule endoscopy was performed again, showing recurrence of multiple hemangiomas in the stomach and small bowel. The patient underwent wedge resection of the

stomach and segmental resection of the small bowel. Histologic examination indicated cavernous hemangioma. No anemia or signs of intestinal bleeding were observed during the follow-up period.

Korean JJP Accepted diatrics

Discussion

Most patients with GI hemangioma present with melena and hematochezia as major complaints, both of which can be the cause of life-threatening anemia. In addition, patients may complain by various symptoms such as abdominal discomfort, abdominal pain, dizziness, nausea, vomiting, fatigue, malaise, and general weakness. GI hemangioma is most frequently found in the small bowel, and followed by the colon and rectum²⁾. GI hemangioma may manifest as part of Maffucci syndrome, Klippel-Trénaunay syndrome, disseminated neonatal hemangiomatosis, and blue rubber bleb nevus syndrome¹⁾. GI hemangioma can be histologically classified as capillary, cavernous, and mixed types. Of these types, cavernous hemangioma is the most common. In terms of clinical manifestations, capillary hemangioma is usually solitary and tends to induce anemia by minor chronic bleeding, whereas cavernous hemangioma can result in hematemesis and melena due to acute excessive bleeding. In one of the 3 cases reported here, blue rubber bleb nevus syndrome was diagnosed, accompanied by cutaneous hemangioma and multiple GI hemangiomas. Histologically, all cases were of the cavernous type of hemangioma.

The diagnostic tools that can be used irrespective of patient age and anatomical features include imaging tests such as CT, magnetic resonance imaging, abdominal ultrasonography, scintigraphy, and angiography. Esophagogastroduodenoscopy can be used depending on anatomical features of the bleeding focus, for example, when upper GI bleeding in the stomach or duodenum is suspected. Naturally, lower GI bleeding in the colon or rectum is suspected, colonoscopy can be used. Generally, experienced pediatricians may perform esophagogastroduodenoscopy or colonoscopy without severe side effects. In addition, these procedures can be used on neonates and infants who do not have specific contraindications³⁾. When the bleeding focus is suspected to be located in the small bowel, scintigraphy or

capsule endoscopy can be performed. Scintigraphy may be useful when the bleeding focus is not detected by endoscopy or angiography. However, this method does have limitations if there is no active bleeding site or an intermittent bleeding site⁴⁾. Capsule endoscopy has been reported to be useful in the diagnosis of small bowel hemangioma in young infants⁵⁾. However, capsule endoscopy is not considered feasible for young infants who can barely swallow capsules and have a high risk of developing obstruction. Accordingly, the optimal diagnostic method has not yet been established for neonates and infants.

For the treatment of GI hemangioma, it is preferable that patients are observed and followed up if there are no overt symptoms or the patient has small, single lesions with mild symptoms. However, conservative treatment such as red blood cell transfusion or administration of iron supplements can be used if necessary. For medical care, corticosteroids, antiangiogenic agents, and interferon alpha can be administered. Corticosteroids have been the drug of choice for GI hemangioma for several decades. Corticosteroids are known to suppress the expression of vascular endothelial growth factor (VEGF)-A. Interferon alpha has been reported to be an effective treatment for diffuse hemangiomatosis. Recently, enteroscopic excision was considered for cases of small hemangioma⁶⁾.

Surgical intervention should be considered for the patients who do not respond to medical care. This includes patients with large lesions and comorbidities, with multiple lesions with symptoms, or with severe GI bleeding⁷⁾. The surgical method is dependent on the location of the lesions. For the lesions in the stomach, wedge resection, antrectomy, subtotal gastrectomy, or total gastrectomy can be performed. For the small bowel lesions, segmental resection can be performed⁸⁾. Lesions in the colon can be treated with ileocecectomy, right hemicolectomy, left hemicolectomy, or segmental resection. Finally, lesions in the rectum can be treated with low anterior resection.

In the case of blue rubber bleb nevus syndrome, a careful approach is required for selecting the appropriate surgical treatment modality because surgical outcomes may be limited and recurrence is possible⁹⁾. Recent technological advances such as thermocoagulation have facilitated the management of patients with blue rubber bleb nevus syndrome. Recently, the success of pharmacologic treatment has been reported¹⁰⁾. Corticosteroids, antiangiogenic agents, and interferon alpha can be administered for blue rubber bleb nevus syndrome. Patients with blue rubber bleb nevus syndrome have recurrent massive GI bleeding despite corticosteroids, antiangiogenic agents and interferon alpha therapy, low-dose sirolimus may be useful. Sirolimus is thought to act by blocking the VEGF-mediated pathways.

In conclusion, we have reported on 1 case of small bowel hemangioma, 1 case of rectal hemangioma, and 1 case of blue rubber bleb nevus syndrome. A better knowledge and understanding of GI hemangioma should help reduce the delay in diagnosis and avoid inappropriate management. Although rare, hemangioma should be considered as a differential diagnosis for cases of GI bleeding.

CONFLICTS OF INTEREST

No potential conflict of interest relevant to this article was reported.

References

1. Magnano A, Privitera A, Calogero G, Nanfita L, Basile G, Sanfilippo G. Solitary hemangioma of the small intestine: an unusual cause of bleeding diagnosed at capsule endoscopy. *J Pediatr Surg* 2005;40:e25-7.
2. Gentry RW, Dockerty MB, Glagett OT. Vascular malformations and vascular tumors of the gastrointestinal tract. *Surg Gynecol Obstet* 1949;88:281-323.
3. Park JH. Role of colonoscopy in the diagnosis and treatment of pediatric lower gastrointestinal disorders. *Korean J Pediatr* 2010;53:824-9.
4. Howarth DM. The role of nuclear medicine in the detection of acute gastrointestinal bleeding. *Semin Nucl Med* 2006;36:133-46.
5. Kavin H, Berman J, Martin TL, Feldman A, Forsey-Koukol K. Successful wireless capsule endoscopy for a 2.5-year-old child: obscure gastrointestinal bleeding from mixed, juvenile, capillary hemangioma-angiomas of the jejunum. *Pediatrics* 2006;117:539-43.
6. Pohl J, Blancas JM, Cave D, Choi KY, Delvaux M, Ell C, et al. Consensus report of the 2nd International Conference on double balloon endoscopy. *Endoscopy* 2008;40:156-60.
7. Wang HT, Gao XH, Fu CG, Wang L, Meng RG, Liu LJ. Diagnosis and treatment of diffuse cavernous hemangioma of the rectum: report of 17 cases. *World J Surg* 2010;34:2477-86.
8. Desa LA, Bridger J, Grace PA, Krausz T, Spencer J. Primary jejunoileal tumors: a review of 45 cases. *World J Surg* 1991;15:81-6; discussion 6-7.
9. Hasosah MY, Abdul-Wahab AA, Bin-Yahab SA, Al-Rabeaah AA, Rimawi MM, Eyonl YA, et al. Blue rubber bleb nevus syndrome: extensive small bowel vascular lesions

responsible for gastrointestinal bleeding. J Paediatr Child Health 2010;46:63-5.

10. Yuksekkaya H, Ozbek O, Keser M, Toy H. Blue rubber bleb nevus syndrome: successful treatment with sirolimus. Pediatrics 2012;129:e1080-4.

Korean JJP Accepted diatrics

Figure legends

Figure 1. Abdominal computed tomography showing severe segmental bowel wall thickening at the distal small bowel loop (arrowhead).

Figure 2. Operative finding showing a 5 X 3 cm sized, spongy like mass.

Figure 3. Histological appearance of the hemangioma A, Low-power view showing giant form arising from large veins and forming large blood-filled sinuses B, C, D High-power view showing dilatated venous malformation with calcification and thrombus (H&E) E, Surgical specimen showing a rough surface and a giant form arising from larger submucosal vessels.

Figure 4. Colonoscopy showing mass-like lesions in the rectum suspicious hemangiomas.

Figure 5. Capsule endoscopic image of the proximal jejunum, showing the tortuous blood vessels of the hemangioma.

Figure 6. Serosal view of multiple scattered-hemangiomas found in mid-small bowel on operative findings.

Figure 1



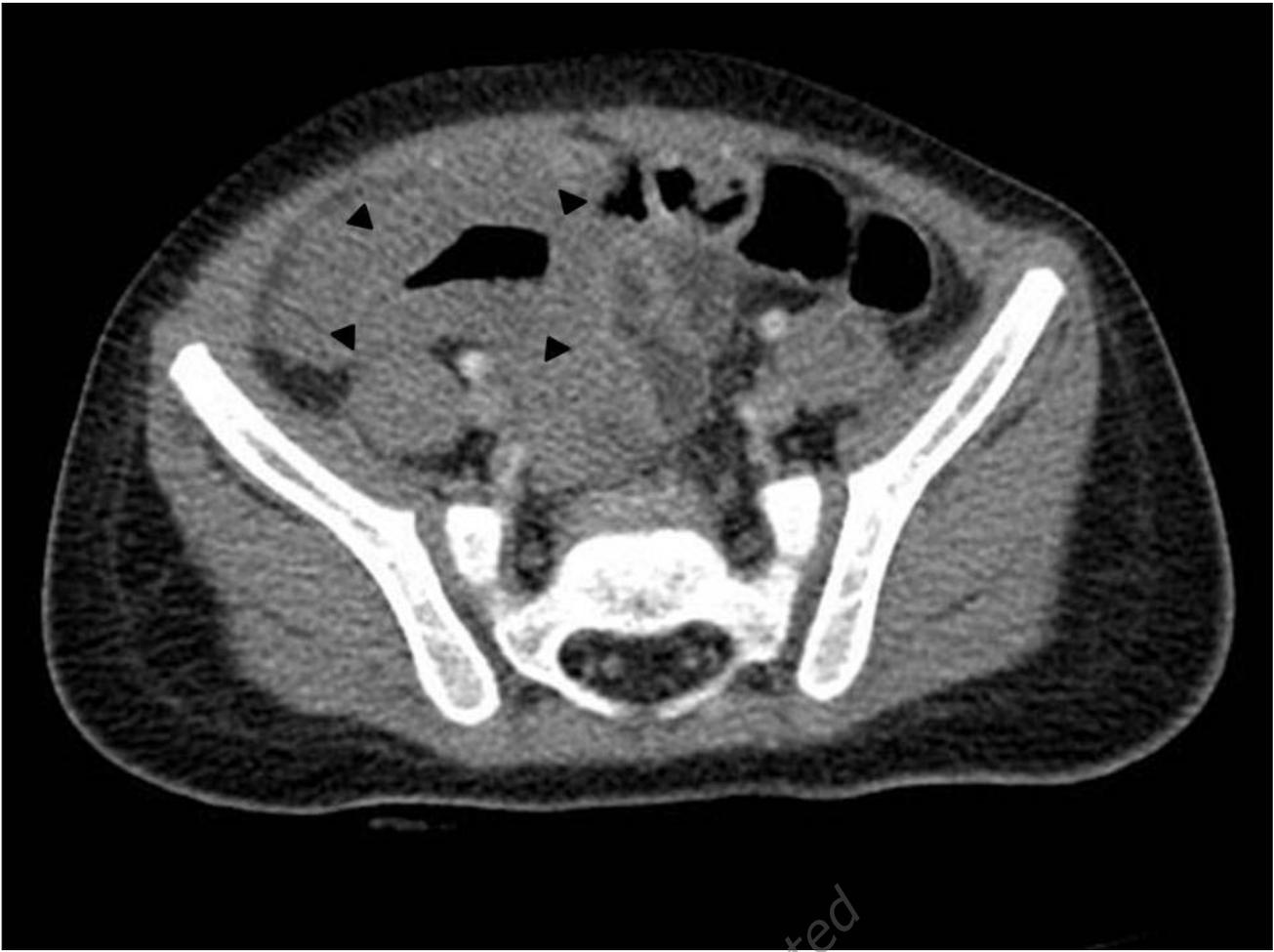

KJP Accepted

Figure 2



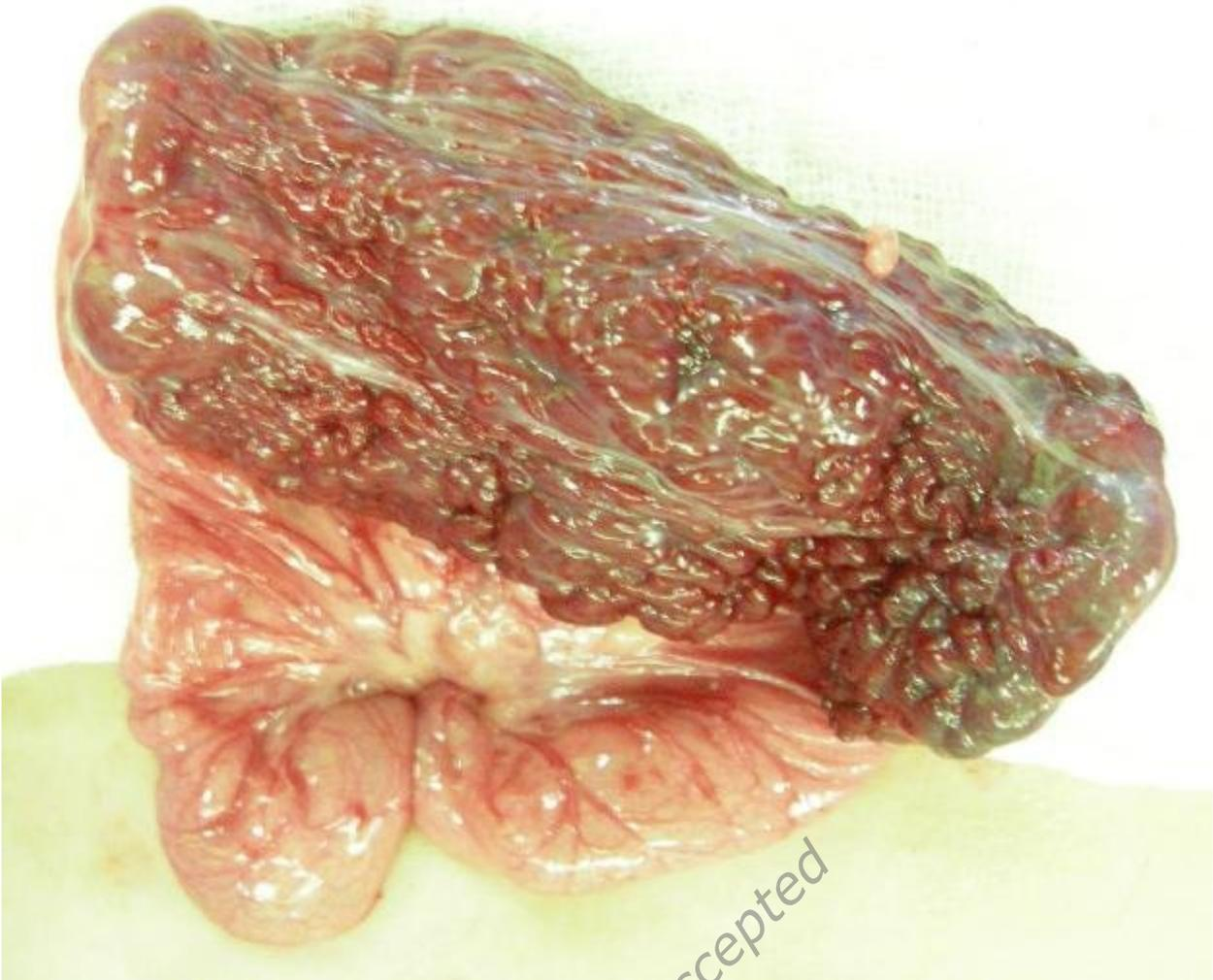

KJP Accepted

Figure 3

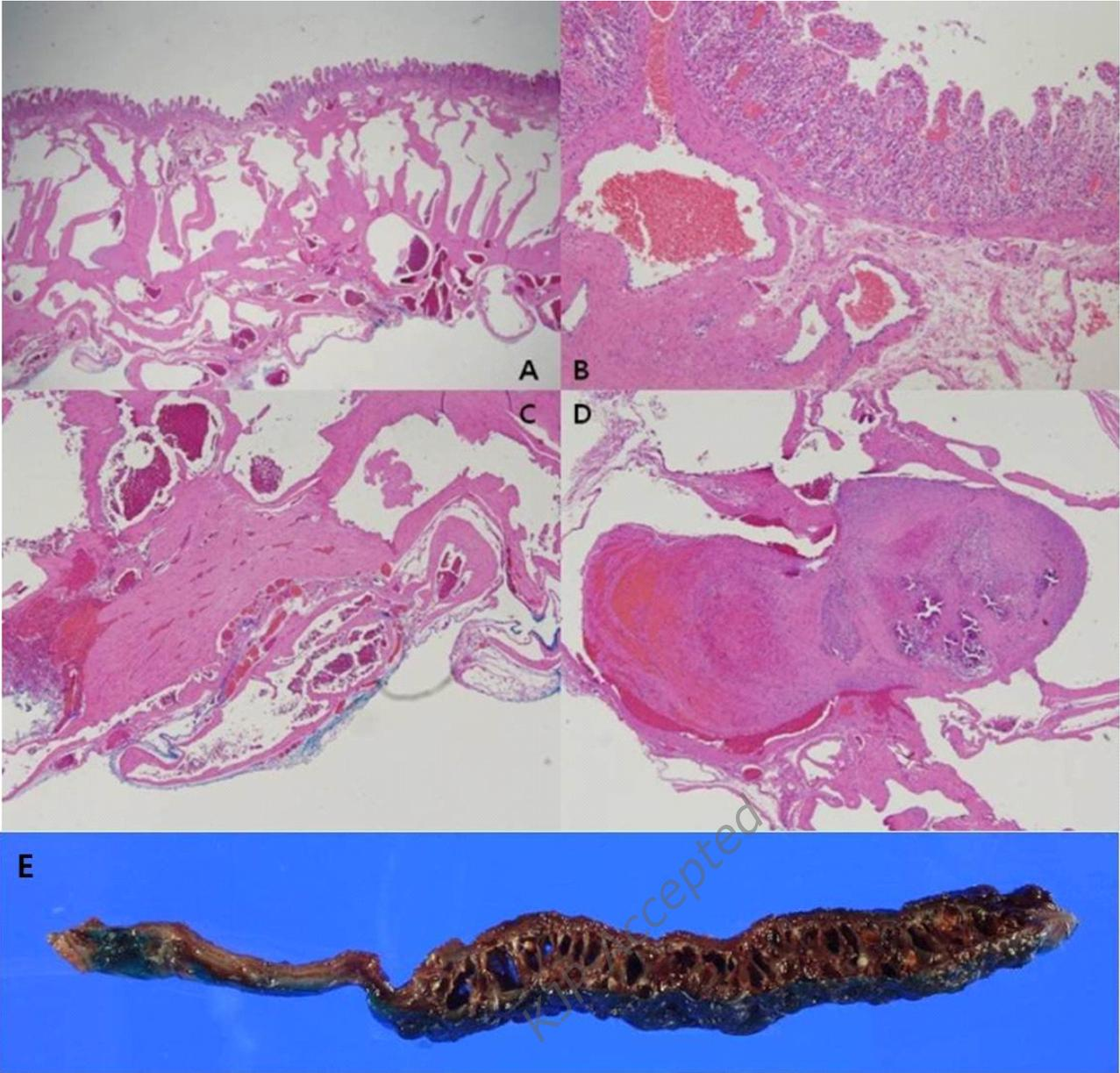

Figure 4



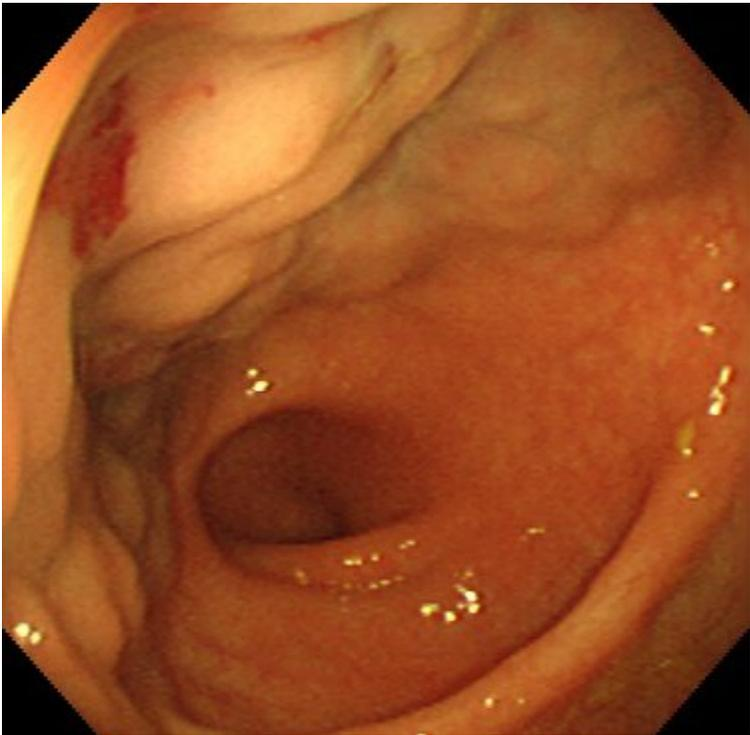

KJP Accepted

Figure 5



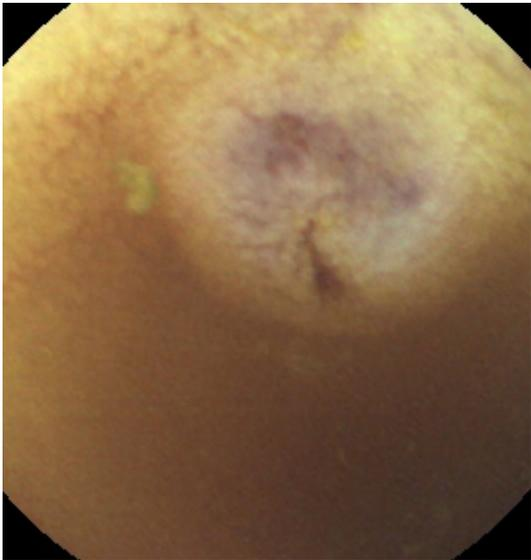

KJP Accepted

Figure 6



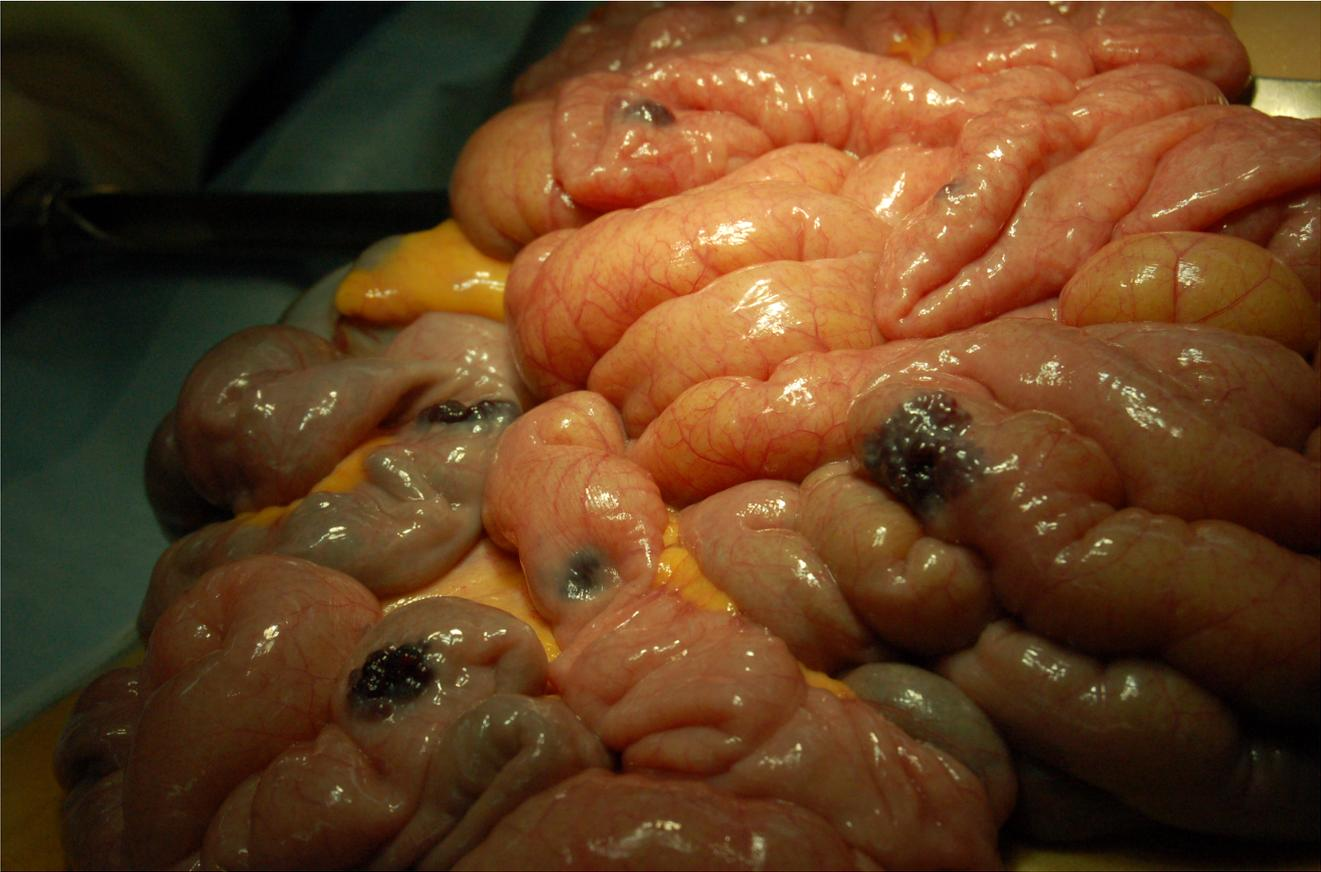

KJP Accepted