

LETTER-TO-THE-EDITOR

Prayer-marks Herald Acute Coronary Syndrome

Sir,

We read, with interest, the case report on extension of prayer-marks by Cangiano *et al.* and its association with worsening of the underlying chronic disease (1). We report a case where the occurrence of a similar skin lesion preceded an episode of acute coronary syndrome.

A 45-year old man presented with sudden onset of severe retrosternal chest pain radiating to the

found to be associated with lichenification, acanthosis, basal cell hyperpigmentation, hyperkeratosis, hypergranulosis, and dermal papillary fibrosis (2).

Our report emphasizes the association of the prayer sign (*Namaaj* sign) with acute conditions in addition to chronic conditions as suggested by Cangiano *et al.* However, further studies are needed to

Fig. 1. Hyperpigmented area over the middle of forehead



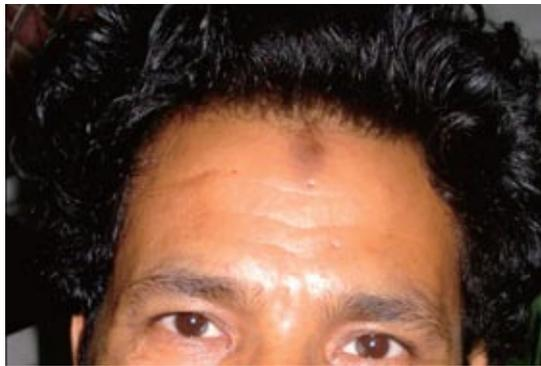

left arm, which was associated with sweating. His ECG revealed changes consistent with anterior wall myocardial infarction. Hyperpigmented areas over the middle of his forehead (Fig. 1) and knees (Fig. 2) had developed over the last two months. He was a Muslim by religion and regularly attended to his religious prayers (*Namaaj*), which involves kneeling and touching the ground with the forehead. Such skin changes, called *Namaaj* sign by us, have been described in earlier reports as a 'prayer sign' or 'prayer nodules' but no name has been assigned to the skin lesions (2,3). These lesions have been

Correspondence and reprint requests should be addressed to:

Dr. Sourabh Aggarwal
Department of Medicine
University College of Medical Sciences
New Delhi 11095
India
Email: drsourabh79@gmail.com

Fig. 2. Hyperpigmented areas of knees



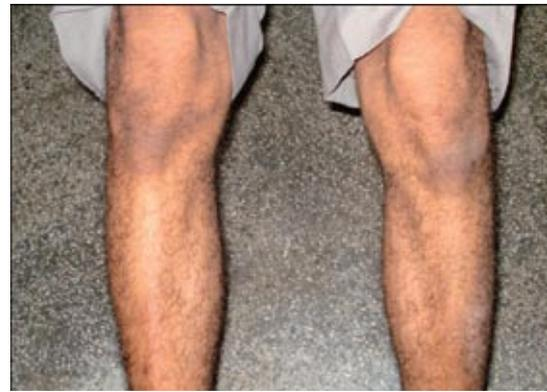

prove a statistically significant link between the two entities.

ACKNOWLEDGEMENTS

The authors thank Dr. Shridhar Dwivedi for introducing the term *Namaaj* sign to them.

REFERENCES

1. Cangiano M, Chisti MJ, Pietroni MAC, Smith JH. Extending prayer marks as a sign of worsening chronic disease (case study). *J Health Popul Nutr* 2011;29:290-1.
2. Abanmi AA, Al Zouman AY, Al Hussaini H, Al-Asmari A. Prayer marks. *Int J Dermatol* 2002;41:411-4.
3. English JS, Fenton DA, Wilkinson JD. Prayer nodules. *Clin Exp Dermatol* 1984;9:97-8.

Vishal Sharma, Alka Sharma, and Sourabh Aggarwal
Department of Medicine, University College of Medical Sciences, New Delhi 11095, India