

Corneal Infection Therapy with Topical Bacteriophage Administration

Ali Fadlallah^{*,1,3}, Elias Chelala⁴ and Jean-Marc Legeais^{2,3}

¹Pierre et Marie Curie University, Sorbonne Universities, Paris, France

²Paris Descartes University, Paris, France

³Hôtel Dieu de Paris Hospital, Paris, France

⁴Saint-Joseph university, Faculty of Medicine, Beirut, Lebanon

Abstract: *Staphylococcus aureus* is a major pathogen in bacterial keratitis, a vision-threatening disease. Although the incidence of *S. aureus* keratitis varies worldwide, the increasing trend of resistance to certain antibiotics makes this condition an important, global, healthcare concern. We report the case of a 65-year-old woman with nosocomial left-eye corneal abscess and interstitial keratitis. The patient then undergo topical Phage therapy with successful results.

Keywords: VRSA, Interstitial Keratitis, phage therapy.

Staphylococcus aureus is a major pathogen in bacterial keratitis, a vision-threatening disease [1]. The most common manifestations of ocular *S. aureus* infections are conjunctivitis, keratitis, and/or eyelid disorders.

Although the incidence of *S. aureus* keratitis varies worldwide, the increasing trend of resistance to certain antibiotics makes this condition an important, global, healthcare concern [2]. Methicillin-resistant *S. aureus* (MRSA) infection first emerged in the United States in the 1970s, and by the 1990s, MRSA was considered endemic in most large medical centers [3]. Glycopeptides are the antibiotics of choice in treating MRSA infections. The first strain of *S. aureus* with reduced susceptibility to vancomycin and teicoplanin was reported in Japan, whereas the first isolate of vancomycin-resistant *S. aureus* (VRSA) was reported in healthy carriers in Brazil [4, 5]. Therefore, the development of new adjunctive or alternative therapies for the treatment of bacterial keratitis is warranted.

Since the 1980s, phage therapy has been reevaluated in Western countries. As the dilemma of antibiotic resistance grows, new antimicrobial strategies must be found or our healthcare system will revert to a preantibiotic era for many pathogens. This has become a major priority of WHO, as well as politicians and public health systems around the world [6]. Antibacterial agents against which resistance has not yet evolved, ones that are inexpensive and also display low toxicities are needed. Bacteriophages, in particular, exhibit these characteristics. The therapeutic efficacy of phage therapy *in vivo* has been demonstrated in several murine models of antibiotic-resistant bacterial infection, including MRSA [6].

We report the case of a 65-year-old woman who underwent craniotomy for acoustic neurinoma, complicated by a postoperative left-eye corneal abscess and interstitial keratitis (no facial paralysis, or lagophthalmos developed then after). Nosocomial MRSA infection was identified at the time, and her condition resolved with administration of 50 mg/mL fortified vancomycin. Subsequently, she underwent penetrating keratoplasty (PKP) in the left eye for the post infectious corneal scarring. Three months later, the patient was diagnosed with a corneal abscess and started on broad-spectrum topical antibiotics. Cultures were positive for vancomycin-intermediate sensitivity *S. aureus* (VISA). Several days later, when substantial corneal thinning was observed, we applied an amniotic membrane graft and prescribed oral doxycycline 50 mg twice daily. The vancomycin dosage was increased, thereby resulting in lessening of the infiltrate. At week 3 of treatment, topical cyclosporine 0.5% started four times daily for treatment of residual stromal inflammation. With this regimen, the ulcer gradually healed with a stromal scar. The patient was maintained on oral pristanamycine for chronic portage of *S. aureus* infection (manifested by chronic dermatitis, blepharitis and rhinosinusitis). The patient was given nasal mupirocin twice daily for 5 days and instructed to wash her hands and body with chlorhexidine gluconate 4% soap, to reduce the possible sources and spread of pathogenic staphylococci. A PKP was repeated 8 months later owing to the recurrence of corneal abscess and interstitial keratitis; microbial cultures were positive for VRSA. This condition lasted for another 11 years with persistent positive cultures revealing chronic nasal, dermatological, and ocular VISA carriage (Fig. 1).

The patient then decided to undergo Phage therapy at a specialized center in Georgia (Phage Therapy Center, Tbilisi, Georgia) using the *S. aureus* bacteriophage SATA-8505 (ATCC PTA-9476) during 4 weeks. *S. aureus* bacteriophage

*Address correspondence to this author at the Hôtel Dieu de Paris Hospital, 1 Parvis Notre-Dame, 75004, Paris, France;
E-mail: Fadlallahmd@gmail.com

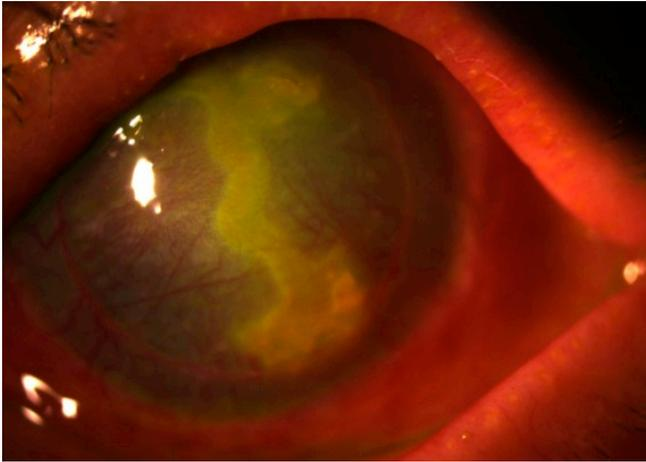

Fig. (1). Slit Lamp photo showing active bacterial keratitis.

SATA-8505 (ATCC PTA-9476) was examined for its ability to prevent and treat infections with clinically relevant MRSA strain USA300 *in vitro* in human cells and *in vivo* in mice (Patent no: US 7,745,194 B2). SATA-8505 is a model phage because of its commercial availability and patented claims of activity against USA300 *in vitro* with classifications 435/235.1 (USA), C12P1/06 (International), C12N7/00, C12N2795/00021 (Cooperative), and C12N7/00 (European) (Patent no: US 7,745,194 B2). Patient underwent a topical (eye drops and nasal spray) and general (intravenous) Phage therapy treatment against resistant *S. aureus*.

Three and six months after treatment, she was examined at our center with a stabilization of her ocular signs, and a negative ocular and nasal culture confirmed by 2 independent laboratories (Hotel-Dieu, Paris, France and Labazur, Paris, France) (Fig. 2).

This case indicates that bacteriophage eye-drops may be a novel adjunctive or alternative therapeutic agent for the treatment of infectious keratitis secondary to antibiotic-resistant bacteria. As the incidence of bacterial keratitis is increasing because of inappropriate use of soft contact lenses and infection with multidrug-resistant bacteria, clinical trials are warranted to assess the therapeutic potential of phages in ocular disease, particularly in antibiotic-resistant cases.

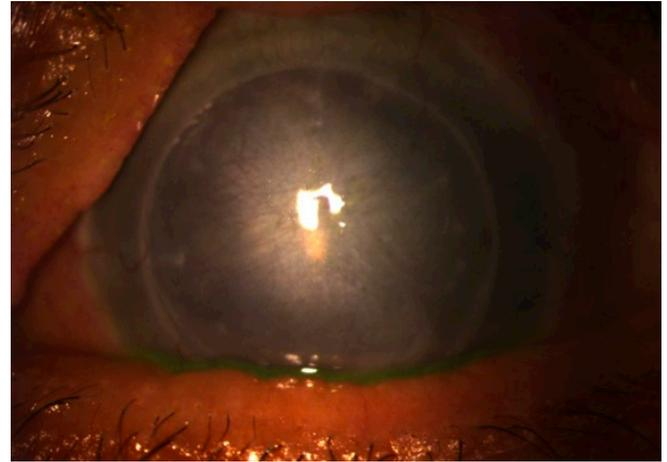

Fig. (2). Slit Lamp photo showing cornea 3 months after topical bacteriophage administration.

CONFLICT OF INTEREST

The authors confirm that this article content has no conflict of interest.

ACKNOWLEDGEMENTS

Declared none.

REFERENCES

- [1] Schaefer F, Bruttin O, Zografos L, Guex-Crosier Y. Bacterial keratitis: a prospective clinical and microbiological study. *Br J Ophthalmol* 2001; 85: 842-47.
- [2] Hsiao CH, Chuang CC, Tan HY, Ma DH, Lin KK. Methicillin-resistant *Staphylococcus aureus* ocular infection: a 10-year hospital-based study. *Ophthalmology* 2012; 119: 522-27.
- [3] Wenzel RP. The emergence of methicillin-resistant *Staphylococcus aureus*. *Ann Intern Med* 1982; 97: 440-2.
- [4] Hiramatsu K, Hanaki H, Ino T, Yabuta K, Oguri T, Tenover FC. Methicillin-resistant *Staphylococcus aureus* clinical strain with reduced vancomycin susceptibility. *J Antimicrob Chemother* 1997; 40: 135-6.
- [5] Palazzo ICV, Araujo MLC, Darini ALC. First report of vancomycin-resistant staphylococci isolated from healthy carriers in Brazil. *J Clin Microbiol* 2005; 43: 179-85.
- [6] Matsuzaki S, Yasuda M, Nishikawa H, Kuroda M, Ujihara T. Experimental protection of mice against lethal *Staphylococcus aureus* infection by novel bacteriophage phi MR11. *J Infect Dis* 2003; 187: 613-24.

Received: July 19, 2015

Revised: September 1, 2015

Accepted: September 2, 2015

© Fadlallah et al.; Licensee Bentham Open.

This is an open access article licensed under the terms of the (<https://creativecommons.org/licenses/by/4.0/legalcode>), which permits unrestricted, non-commercial use, distribution and reproduction in any medium, provided the work is properly cited.