

Guidelines on small bowel enteroscopy and capsule endoscopy in adults

R Sidhu,¹ D S Sanders,¹ A J Morris,² M E McAlindon¹

¹ Department of Gastroenterology, Royal Hallamshire Hospital, Sheffield, UK; ² Department of Gastroenterology, Glasgow Royal Infirmary, Glasgow, UK

Correspondence to: Dr M E McAlindon, Department of Gastroenterology, P39, P Floor, Royal Hallamshire Hospital, Glossop Road, Sheffield S10 2JF, UK; mark.mcalindon@sth.nhs.uk

Revised 23 July 2007
Accepted 31 July 2007

Contents

- 1.0 Introduction
 - 2.0 Formulation of guidelines
 - 2.1 Grading of recommendations
 - 2.2 Scheduled review
 - 3.0 Summary of recommendations
 - 4.0 Types of small bowel enteroscopy
 - 4.1 Enteroscopy using a colonoscope
 - 4.2 Sonde enteroscopy
 - 4.3 Push enteroscopy
 - 4.4 Intraoperative enteroscopy
 - 4.5 Double balloon (push and pull) enteroscopy
 - 5.0 Capsule endoscopy
 - 5.1. Technique
 - 5.2 Indications for capsule endoscopy
 - 5.3 Complications of capsule endoscopy
 - 5.4 Patency capsule
 - 6.0 Service provision and training
 - References

1.0 INTRODUCTION

The small bowel has historically been a difficult area to examine due to its anatomy, location and relative tortuosity. Examination beyond the duodenojejunal flexure is of importance in a number of small bowel disorders. Before the advent of enteroscopy or capsule endoscopy, radiographic studies had been the main investigative modality of the small bowel. Barium follow-through and enteroclysis permits indirect examination of the small bowel but has a low diagnostic yield particularly in the context of obscure gastrointestinal bleeding.¹⁻³

Capsule endoscopy and enteroscopy are now the preferred methods to examine the small bowel in most situations. These guidelines are intended to provide an evidence based document describing endoscopic investigation of small bowel disorders.

2.0 FORMULATION OF GUIDELINES

These guidelines were commissioned by the Clinical Services and Standards Committee of the British Society of Gastroenterology (BSG) and have been produced by the small bowel and endoscopy sections of the BSG. The guidelines have been produced to conform to the North of England evidence based guidelines development project.^{4,5} They have been drawn up from a Medline, Embase and Ovid literature search using terms “enteroscopy”, “push enteroscopy”, “intraoperative enteroscopy”, “double balloon enteroscopy” and “capsule endoscopy”. There have been 180 peer review studies, seven review articles, 58 case reports and letters, and one set of American guidelines on enteroscopy.⁶ The literature search

for capsule endoscopy includes 100 peer review studies, 51 review articles, 74 case studies and letters, 21 editorials, four pooled analyses and two sets of guidelines: American and European on capsule endoscopy.⁷⁻⁹

2.1 Grading of recommendations

Grade A—requires at least one randomised controlled trial as part of a body of literature of overall good quality and consistency addressing the specific recommendation (evidence categories Ia and Ib).

Grade B—requires the availability of clinical studies without randomisation on the topic of consideration (evidence categories IIa, IIb and III).

Grade C—requires evidence from expert committee reports or opinions or clinical experience of respected authorities, in the absence of directly applicable clinical studies of good quality (evidence category IV).

2.2 Scheduled review

The content and evidence base for these guidelines should be reviewed within 5 years of publication. We recommend that these guidelines are audited.

3.0 SUMMARY AND RECOMMENDATIONS

- ▶ If there is a high suspicion of bleeding from an upper GI source, a second look endoscopy should be undertaken prior to CE to ensure no pathology has been missed. (*grade B*)
- ▶ Patients presenting with obscure gastrointestinal bleeding with a negative gastroscopy and colonoscopy should undergo capsule endoscopy if no contraindications exist. (*grade B*)
- ▶ All patients undergoing CE for any indication should be appropriately counselled on the risks of capsule retention. (*grade C*)
- ▶ Non-passage of a capsule may occur in the presence of a normal radiological contrast study. (*grade B*)
- ▶ Those patients with pathology/bleeding sites identified on CE should subsequently undergo either a PE or DBE (oral/anal route) depending on location/site of bleeding. (*grade B*)
- ▶ Push enteroscopy should ideally be performed using a dedicated push enteroscope. (*grade B*)
- ▶ Endoscopic therapy should be attempted to minimise further bleeding episodes. (*grade B*)
- ▶ In patients with a negative CE and persistent OGB, a second look capsule endoscopy may be considered. If this is negative they should be referred for DBE. (*grade C*)
- ▶ Intraoperative endoscopy should be reserved for patients with persistent significant GI

bleeding in whom the bleeding source remains undiagnosed. (grade B)

- ▶ CE should be considered in patients with a high suspicion of small bowel Crohn's disease based on the clinical history and inflammatory markers undetected by conventional means. Patients with abdominal pain as a significant feature should have radiological imaging to exclude a stricture prior to CE. (grade C)
- ▶ CE should be considered in patients with refractory coeliac disease to look for coeliac associated complications. (grade C)

4.0 TYPES OF SMALL BOWEL ENTEROSCOPY

4.1 Enteroscopy using a colonoscope

The small bowel may be examined using a standard adult or a paediatric colonoscope without the purchase of a dedicated small bowel endoscope. The colonoscope is advanced as far as possible with the aid of abdominal pressure and change of position of the patient. Using this method, up to 60 cm of small bowel beyond the ligament of Treitz can be examined.⁶ In practice the stiffness of the adult colonoscope makes advancement difficult and the flexibility of the paediatric colonoscope causes frequent looping therefore this technique is of limited value.

4.2 Sonde enteroscopy

The sonde fibreoptic enteroscope, first described by Tada *et al* in 1977, has a working length of 250–400 cm, and is passed orally or nasally.¹⁰ It is advanced into the duodenum with the aid of another orally passed endoscope.⁶ It is then propelled through the small bowel by peristalsis. The main disadvantages are the lack of tip deflection, biopsy channel and length of time (from 4–6 h) taken for this examination which makes patient tolerance poor.⁶ The use of this method of examining the small bowel has largely been superseded by other modalities.

4.3 Push enteroscopy

Push enteroscopy is currently the most frequently used endoscopic method for small bowel examination.^{11 12} Dedicated push enteroscopes are 2–2.5 m in length with biopsy channels that can accommodate a range of accessories for therapeutic intervention.^{13 14}

4.3.1 Technique

The endoscope is introduced orally and passed into the duodenum beyond the ampulla of Vater. After traversing the curve of the second part of the duodenum, the enteroscope is straightened to reduce any loops formed in the stomach. The enteroscope is then pushed to the maximum length of insertion.¹⁵ It is performed as an outpatient procedure, under conscious sedation and takes between 15 and 45 min.¹³

4.3.2 Use of an overtube

Initial studies using an overtube (first described in 1987¹⁶) showed an increase in depth of insertion with its use.^{17–19} A number of reported complications, which include mucosal stripping,²⁰ duodenal perforation,¹⁷ pharyngeal tear,¹⁴ pancreatitis and Mallory–Weis tear²¹ have been reported with the use of the overtube and this may limit its application during enteroscopy. Later studies with graded stiffness enteroscopes have questioned the additional value of the overtube, hence many units no longer use it in routine practice.^{22–24} The depth of insertion during push enteroscopy and the length of small bowel examined (30–160 cm) is variable.^{13–15 17 21 22 24–31} Two

methods can be used to measure the maximum length of small bowel examined: metric measurement from pylorus on withdrawal after straightening, or fluoroscopy which helps to ascertain absence of a gastric loop.^{18 21 22 27 31}

4.3.3 Indications for push enteroscopy

Push enteroscopy is indicated in the following clinical situations:

- (a) Diagnostic
 - ▶ Obscure gastrointestinal bleeding
 - ▶ Malabsorption and unexplained diarrhoea
 - ▶ Exploration of radiographic abnormalities of the proximal small bowel
 - ▶ Investigation of small bowel tumours
- (b) Therapeutic
 - ▶ Thermocoagulation of bleeding lesions
 - ▶ Placement of jejunostomy tubes
- (c) Surveillance
 - ▶ Polyposis syndromes

(a) Diagnostic

Obscure gastrointestinal bleeding

In most patients who present with gastrointestinal haemorrhage, prompt investigation by way of clinical assessment and endoscopy of the upper or lower gastrointestinal tract provides a satisfactory diagnosis. The main indication for push enteroscopy is obscure gastrointestinal bleeding (OGB) when initial gastroscopy and colonoscopy have failed to detect the source of bleeding. This occurs in approximately 5% of patients who present with gastrointestinal haemorrhage.^{32 33} The investigation and management of OGB provides a resource intensive challenge for clinicians through repeated hospital admissions, investigations, transfusions and medical or surgical therapy.³⁴ OGB is sub-classified as overt with the presence of melaena or haematochezia, or occult with anaemia and/or positive faecal occult blood testing.³⁵ The diagnosis is often delayed due to slow or intermittent haemorrhage that is not detected during endoscopy or angiography. In the elderly, multiple potential bleeding sites may be seen without a clear indication of which lesion is the source of haemorrhage.³⁶ The diagnostic yield of OGB with push enteroscopy is between 12 and 80%.^{12 13 15 23 26 27 37–49} with the highest yield in patients with overt bleeding.

Push enteroscopy has proven value in the investigation of patients with suspected GI haemorrhage when initial conventional endoscopy is normal. (recommendation grade B)

Twelve to sixty-four per cent of lesions located with push enteroscopy are within the reach of a standard endoscope.^{12–14 21 23 24 27 37–40 42 43 45 46 48 50 51} Lesions commonly missed are Cameron's ulcers (linear ulceration in large hiatus hernia), varices, peptic ulcer disease⁴³ and gastric arterial vascular ectasia (GAVE) which can be diagnosed as gastritis by the inexperienced endoscopist.^{52 53}

Repeat gastroscopy is recommended if an upper GI source is suspected despite the initial negative gastroscopy.^{17 39–42} (recommendation grade B)

Malabsorption and unexplained diarrhoea

Duodenal biopsy during upper GI endoscopy is the accepted approach to obtain histology in patients with suspected malabsorption. There is a modest role for push enteroscopy in patients with malabsorption when the duodenal biopsies are abnormal but non-diagnostic or if these individuals are endomysial antibody positive but have had a previously normal

duodenal biopsy.^{29 54 55} In patients with refractory coeliac disease, in one small study, PE identified lymphoma in all four patients that were referred for investigation of refractory disease.⁴⁶ In a similar cohort of eight patients, PE diagnosed ulcerative jejunitis in 50%.⁵⁶ Push enteroscopy has also been shown to be useful in smaller studies in detecting rarer causes of diarrhoea such as lymphangiectasia and atypical infections (cyclospora, microsporidia)⁵⁷ and sprue related strongyloidosis,¹⁷ when duodenal biopsies have been normal.

Push enteroscopy to obtain jejunal biopsies should be considered in patients suspected of malabsorption with positive anti-endomysial antibody and non-diagnostic duodenal biopsies. (*recommendation grade C*)

Radiological abnormalities

The use of push enteroscopy in the evaluation of abnormal radiographic studies has been shown to be helpful in confirming small bowel pathology in 33–83% of cases.^{13 17 23 25 28 58} However the endoscopist has to be confident that the area in question has been reached, to ensure the validity of a negative endoscopic examination. The enteroscope should be advanced beyond the area as far as possible and fluoroscopic verification can be helpful.²⁸

Push enteroscopy is useful in investigation of proximal small bowel abnormalities detected by radiology. (*recommendation grade C*)

Small bowel tumours

Small bowel tumours account for 5–7% of patients presenting with OGB.^{59 60} It is the most common cause in patients under 50 years of age presenting with obscure GI bleeding.^{12 14 37 40 60} These patients may be asymptomatic at early stages or present with abdominal pain, episodes of obstruction or weight loss. The most common location for both epithelial and non-epithelial small bowel tumours is the jejunum while carcinoids are more common in the ileum.⁶¹ Diagnostic methods for small bowel tumours include enteroclysis, computed tomographic scanning, magnetic resonance imaging, arteriography and enteroscopy. In unselected case series the yield of small bowel tumours diagnosed during enteroscopy is between 3.5 and 11%.^{12 14 47 50 60} However, in some of these cases, there was already a suspicious lesion identified by small bowel imaging. *Push enteroscopy offers the important opportunity of taking biopsies when the neoplastic lesion has been identified.* (*recommendation grade C*) However, this approach can only be taken for lesions within the reach of an enteroscope. The adjuvant use of capsule endoscopy may enhance the selection of patients in whom proximal small bowel lesions could be reached and histology obtained.

(b) Therapeutic

Thermocoagulation of bleeding lesions

Angioectasia are the single most common cause of bleeding in patients above the age of 50 years.^{14 21 34 40–43 62} and may account for up to 80% of the diagnoses.⁶³ *Angioectasia should be treated with thermocoagulation to reduce the incidences of recurrent haemorrhage.*^{15 42 47 50 64} (*recommendation grade B*). Follow-up studies of patients with OGB and treatment initiated at enteroscopy, demonstrated a reduction in rebleeding episodes and transfusion requirement.^{30 38 43 63}

Feeding jejunostomy

Percutaneous endoscopic jejunostomy (PEJ) placement is a modification of the PEG method (percutaneous endoscopic gastrostomy) described by Ponsky and Gauderer⁶⁵ to provide alimention directly into the small bowel. Indications include prior gastric resection or failure to locate the stomach due to

abnormal anatomy and recurrent aspiration.⁶⁶ It can either be placed directly into the small bowel⁶⁶ or as a jejunal extension from a PEG.^{67 68} The endoscopist is responsible for assessing the need for topical anaesthesia and sedation.⁶⁹ The current BSG guidelines advise prophylactic antibiotics for insertion of PEGs.⁷⁰ Intravenous antibiotics such as cefotaxime or co-amoxiclav have been shown to be effective in reducing peristomal infection.^{70–73} Further studies are needed to assess their role in PEJ placements.

With direct PEJ insertion, push enteroscopy is used to get into the jejunum. The tip of the enteroscope is manoeuvred to obtain clear transillumination through the abdominal wall before the stylet is introduced into the jejunal lumen. Small bowel peristalsis may cause loss of the transilluminated site.⁶⁶ For this reason, care needs to be taken to prevent the jejunum sliding and inadvertent puncture of other abdominal organs occurring. Complications that have been reported with PEJ include bleeding, aspiration and colonic perforation.⁶⁶ Available data suggests that aspiration still occurs despite more distal placement of feeding tubes. This is thought to be due to aspiration of the patient's own oropharyngeal secretions due to underlying neurological deficit or reflux of the feed.^{66 68 74} With jejunal extensions, commonly faced problems include occlusion and kinking of the tube, as well as malposition or migration into the stomach.⁶⁸ Separation of the inner jejunal tube from the outer PEG tube and aspiration may also occur.^{67 68 74}

Push enteroscopy is the method of choice for endoscopically placed feeding jejunostomy. (*recommendation grade C*)

(c) Surveillance

Polyposis syndromes

Patients with Peutz–Jeghers syndrome (PJS), a hereditary disorder characterised by mucocutaneous pigmentation and hamartomatous polyposis of the GI tract, are at risk of developing complications as a result of small bowel obstruction, intussusception and bleeding. The aim of management in these patients is to identify and remove the larger polyps endoscopically or surgically before they cause complications.⁶¹ Push enteroscopy allows exploration and polypectomy in the jejunum whilst intraoperative enteroscopy provides a supplementary means of removing polyps in the ileum.^{75 76}

Patients with familial adenomatous polyposis (FAP) are at risk of developing extra-colonic polyps, particularly in the duodenum and periampullary region. Surveillance using a side-viewing endoscope is recommended after the age of 20 years by experienced endoscopists, unless the patient has symptoms that warrant investigations earlier.⁷⁷ The Spigelman classification is used for staging of duodenal polyposis and is based on architectural parameters, grade of dysplasia, number and size of polyps.⁷⁸ Push enteroscopy is used for endoscopic screening in FAP patients to identify high risk individuals.

The best screening method for small bowel polyps in both conditions is yet to be established. (*recommendation grade C*)

4.4 Intraoperative enteroscopy

Intraoperative enteroscopy (IOE) allows complete examination of the small bowel, and is the current “gold standard” for diagnosing obscure GI bleeding. It is performed when the source of bleeding remains undiagnosed by conventional investigations and the bleeding is massive, continuous or recurrent.⁷⁹ The reported techniques of IOE vary in several important aspects: approach to intra-abdominal access (laparotomy versus laparoscopy), enteroscope used and technique of insertion (perorally or via multiple enterotomies).^{79–88} The introductory route is

chosen according to the location of the presumed pathology. The procedure is done jointly by the endoscopist and a surgeon. The surgeon telescopes segments of the small bowel over the enteroscope to aid passage. The mucosa is inspected on insertion to avoid mucosal trauma being misdiagnosed as vascular lesions. The surgeon is also able to identify mucosal lesions externally by transillumination from the enteroscope.⁸⁹ The air-trapping technique, which isolates segments of small bowel by gentle occlusion of the distal aspect, avoids excessive air insufflation and allows meticulous mucosal examination of each segment.^{83–90} Sequential segmental isolation and inspection is done in an antegrade fashion. Bleeding sites can be oversewn or segmental resections can be performed.^{87–89} The diagnostic rate of intraoperative enteroscopy for mucosal disease has been reported to range from 70 to 100%.^{80–82 90–93} Reported complications include prolonged post-operative ileus, mucosal or serosal tears, wound infection and multi-organ failure.^{81 82 88 89 91} IOE is able to identify treatable lesions with resolution of bleeding.^{82 83 88 90} It should, however, be reserved for a select group, particularly with the availability of double balloon enteroscopy which may allow complete small bowel visualisation and endoscopic treatment.

Intraoperative endoscopy should be reserved for patients with massive, continuous or recurrent gastrointestinal haemorrhage when other less invasive methods have failed to detect the source of bleeding. (*recommendation grade B*)

4.5 Double balloon (push and pull) enteroscopy

The DBE system (Fujinon, Inc., Japan) consists of a high resolution video endoscope with an outer diameter of 8.5 mm and a working length of 200 cm, and a flexible overtube with a length of 145 cm and an outer diameter of 12 mm.^{94 95} Air from a pressure controlled pump system is used to inflate and deflate the latex balloons that are attached to the distal end of the enteroscope.

The inflated balloon on the overtube is used to maintain a stable position while the enteroscope is advanced. The overtube balloon is deflated whilst the enteroscope balloon is inflated, and the overtube is advanced along the distal end of the enteroscope. This is described as the “push procedure”. This is followed by the “pull procedure” where both the enteroscope and the overtube are pulled back under endoscopic guidance, with both balloons inflated. This procedure is repeated multiple times to visualise the entire small bowel.^{96 97} The double balloon method reduces looping of the endoscope to a minimum. The average time for each approach (per-oral or per-anal) is 75 min.⁹⁸ DBE can be performed under both conscious sedation and general anaesthetic, the former being the preferred choice in most studies.^{98–106} Few complications have been reported with DBE: post-procedure abdominal pain which may occur in up to 20% of patients,¹⁰⁵ pancreatitis,^{108 107–109} bleeding and small bowel perforation which is more common after polypectomy of large polyps (>3 cm in size).^{110 111}

4.5.1 Comparison of DBE with other small bowel imaging modalities

Abnormal lesions seen by capsule endoscopy (CE) that are beyond the reach of the push enteroscope have previously been managed either conservatively or by undertaking IOE or surgery.¹¹² DBE allows visualisation of the majority of the small bowel (by combination of the oral and anal approach or oral approach alone).¹⁰⁵ DBE also has features of a conventional endoscope such as rinsing, suction, biopsy and, importantly, allows therapeutic intervention.^{97 113} The insertion route is

chosen according to the location of the suspected lesion.¹⁰⁶ Total enteroscopy may not be necessary in the majority of patients where the small bowel pathology or bleeding source is found and treated.^{100–102} A successful endpoint would be resolution of bleeding.^{102 113} In addition, total enteroscopy may not be achieved in all cases.^{102 114} However, in cases where total enteroscopy is required, it is recommended that DBE via both anal and oral approach are not performed on the same day.¹¹⁵ This limits the increased risk of patient discomfort due to the longer procedure time and air insufflation. Insufflation of carbon dioxide during colonoscopy, flexible sigmoidoscopy and endoscopic retrograde cholangio-pancreatography has been shown to reduce patient discomfort in a small number of studies.^{116–119} There are no published studies to date comparing the use of carbon dioxide versus air insufflation for routine DBE. Carbon dioxide insufflation has the potential to be a useful alternative in DBE due to the longer procedure time. For total enteroscopy, the most distal point should be marked or tattooed. Studies comparing DBE and PE have shown that antegrade DBE is superior to PE in length of insertion.^{104 120} A higher success rate for deep intubation of the small bowel and improved diagnostic yield has been described.^{96 105 106 120} The diagnostic yield from DBE is between 43 and 83%^{95 98 101 103 105 106 110 112 114 121–125} with a subsequent change in management for 57–84% of patients.^{101 102 105 114 125} Whilst DBE may be more labour intensive, another advantage is that it allows “to and fro” observation and controlled movement.^{126 127} CE allows localisation of lesions prior to DBE.^{127 128} CE not only allows an initial imaging study for small bowel pathology but findings on CE may affect the endoscopist’s choice of route of insertion for DBE.^{99 128} The ability to confirm pathology and allow therapeutic application, makes DBE complementary to CE.^{100 129–131} DBE may be preferable to IOE in angioectasia, as repeat procedures may be needed to ablate new lesions that develop over time.¹²¹ In cases where surgery may still be required, biopsy sampling and India ink marking with DBE provides useful information to the surgeons.⁹⁵ There have also been other therapeutic applications of DBE in the reported literature: the insertion of stents¹³² and the removal of them in patients with previous Roux-en-Y surgery,¹³³ DBE assisted chromoendoscopy in patients with FAP¹³⁴ and endoscopic ultrasound (EUS) of the small bowel.¹³⁵ The use of EUS with DBE may be helpful to evaluate the depth of small bowel lesions and assessing the suitability of lesions for endoscopic mucosal resection. DBE has also been used to remove retained capsules, preventing the need for surgery.^{136–138}

DBE should be used complementary to CE particularly in the context of therapeutic intervention beyond the reach of PE. (*recommendation grade B*)

5.0 CAPSULE ENDOSCOPY

The capsule endoscope (CE) is a 26 by 11 mm capsule containing a battery-powered complementary metal oxide silicon imager (CMOS), a transmitter, antenna and four light emitting diodes.¹³⁹ The imager is activated by removal of the capsule from its magnetic holder and takes two images per second through the transparent plastic dome of the capsule. The capsule is swallowed and is propelled through the intestine by peristalsis. Currently, CE is manufactured by three companies: Pillcam SB, Given Imaging Ltd, Yoqneam, Israel; Olympus Endocapsule from Olympus, Japan; and OMOM capsule endoscope from Jinshan Science and Technology Group, Chongqing, China (not currently available in the UK). Whilst

the Pillcam uses CMOS imaging, the other two prototypes of CE use charge-coupled device (CCD) technology.⁹

5.1 Technique

Patients are fasted for between 8 and 12 h prior to the procedure. As the capsule usually leaves the stomach within 30 min, the patient is allowed to drink after 2 h and eat after 4 h. Images taken by the capsule are transmitted via eight sensors, which are secured to the abdominal wall, to a battery-powered data recorder worn on a belt. The equipment is removed after 8 h (the approximate battery life) by which time the capsule has reached the caecum in 85% of cases.¹⁴⁰ On completion of the procedure, the data from the recorder is downloaded onto a computer workstation which allows approximately 50 000 images to be viewed as a video. The average reading time of the video images takes between 40 and 60 min depending on the experience of the endoscopist.

The yield of CE can be affected by two problems: firstly, the presence of dark intestinal contents in the distal small bowel which may impair visualisation of the mucosa, and secondly the rate of gastric emptying and small bowel transit which could lead to the exhaustion of the capsule batteries before the capsule reaches the ileo-caecal valve. Incomplete examination occurs in 10–25% of cases.^{141–143} There have been a small number of studies and numerous abstracts addressing the use of bowel preparation (polyethylene glycol solution/oral sodium phosphate) to improve small bowel visualisation and the use of prokinetics (metoclopramide/domperidone/tegaserod/erythromycin) to accelerate transit times thereby improving the proportion of cases where the colon is reached.^{144–150} The current literature broadly suggests that by taking this approach, better quality of small bowel cleanliness is achieved; however, the optimal type of preparation, dosage and time of administration remains to be determined. In one prospective randomised study, the diagnostic yield was also found to be higher after bowel preparation.¹⁴⁶ It has been also reported that caecal visualisation rates are lower in patients having capsule endoscopy during hospitalisation.¹⁴³ Two small studies also suggested reduced intra-luminal bubbles and improved mucosal visibility after the administration of simethicone prior to CE.^{151 152} *The available data at present are insufficient to make a firm recommendation for preparation of the patient for CE. (recommendation grade C)*

5.2 Indications for capsule endoscopy

- ▶ Obscure gastrointestinal bleeding
- ▶ Small bowel Crohn's disease
- ▶ Assessment of coeliac disease
- ▶ Screening and surveillance for polyps in familial polyposis syndromes

5.2.1 Obscure overt and occult gastrointestinal bleeding

Capsule endoscopy (CE) now has an established role in patients with persistent obscure gastrointestinal bleeding (OGB) who have had a negative gastroscopy and colonoscopy. Most studies using CE in patients with OGB have been in comparison to other modalities of investigation of the small bowel. Prospective studies have consistently revealed a superior diagnostic yield for capsule endoscopy compared to push enteroscopy in patients with OGB.^{1 153–166} A recent meta-analysis (of 14 studies on patients with OGB) reported yields of 63% for CE and 28% for PE.¹⁶⁷ The yield of CE has also been shown to be superior to barium follow through and CT enteroclysis in the context of OGB.^{99 165 167 168} The second meta-analysis of 17 studies (526

patients) supports these findings: the rate difference (ie, the absolute pooled difference in the rate of positive findings) between capsule endoscopy and other investigative modalities for OGB was 37% (95% CI, 29.6 to 44.1).¹⁶⁵

The rate of rebleeding in patients with OGB and negative CE is significantly lower compared to those with a positive CE (48% versus 4.6% respectively).¹⁶⁹ In patients with a negative CE and cessation of bleeding, a conservative approach may be adopted.¹⁶⁹ *In the subgroup of patients with negative results on initial capsule endoscopy and persistent bleeding, a second look capsule endoscopy may be considered, as small studies have shown an additional yield of 35–75%.^{170 171} (recommendation grade C)*

When comparing more invasive forms of endoscopy (DBE) with capsule endoscopy, diagnostic rates are similar. Studies comparing DBE and capsule endoscopy have shown diagnostic yields of between 42.9–60% (for DBE) and 59.4–80% (for CE).^{99 100} Complete small bowel examination was achieved more frequently by capsule endoscopy⁹⁹ (90.6% compared to 62.5%, respectively; $p < 0.05$).

Historically, intra-operative endoscopy has been considered the gold standard in patients with OGB and negative standard endoscopic evaluation. When compared to intraoperative endoscopy, capsule endoscopy had sensitivity, specificity, positive and negative predictive values of 95%, 75%, 95% and 86%, respectively.¹⁷² *An algorithm for investigation of patients with OGB is suggested in fig. 1.¹⁷³ (recommendation grade B)*

5.2.2 Crohn's disease

The small bowel is commonly affected by Crohn's disease. Endoscopically, however, the small bowel is relatively inaccessible. In addition, ileal intubation is not always achieved at colonoscopy. Small bowel contrast studies have variable success rates in diagnosing active Crohn's disease.^{1 174–176} Whilst CT may be effective in diagnosing small bowel thickening and complications of Crohn's disease, its accuracy in determining the presence of mucosal disease is unknown. This difficulty partly explains a mean delay of between 1 and 7 years from onset of symptoms to diagnosis.^{177 178}

A number of studies have now addressed the question of how best to investigate patients in whom conventional tests have failed to confirm a diagnosis of active Crohn's disease. These include patients with symptoms of pain, diarrhoea, weight loss, or investigational findings including iron deficient anaemia and an acute phase response.¹⁷⁹ Which combination of these features accurately predicts a diagnosis of Crohn's disease is not known, but a consensus group has suggested that further investigation using CE might be considered in patients with two or more of these criteria.¹⁷⁹ *(recommendation grade C)*

A number of studies performed have compared capsule endoscopy with colonoscopy and ileoscopy, small bowel follow through, CT enteroclysis and MRI.^{180–184} In addition to confirming suspected Crohn's disease and assessing disease extent, CE has also been used in the context of recurrence of disease post-operatively.¹⁸⁵

Capsule endoscopy versus endoscopy

Evidence of Crohn's disease was found by capsule endoscopy in 43–71% of patients typically suspected of having Crohn's disease in which colonoscopy (and small bowel radiography) had previously been normal.^{181 182 186} An analysis of four prospective comparative studies (total of 115 patients) showed a diagnostic yield of 61% for CE compared to 46% for ileo-colonoscopy in the detection of small bowel Crohn's ($p = 0.02$;

Figure 1 Proposed role of capsule endoscopy and enteroscopy in obscure gastrointestinal bleeding.



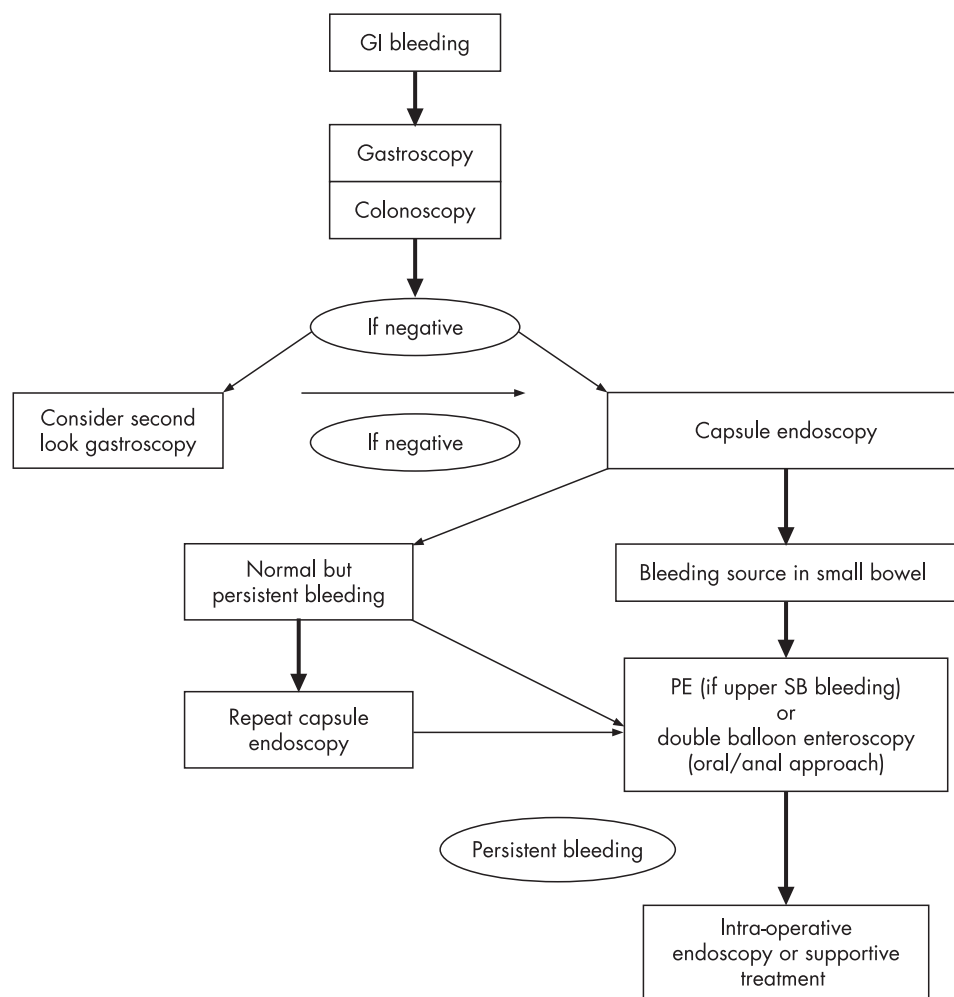

95% CI, 2 to 27).¹⁷⁹ CE was also able to identify the extent of disease proximal to the terminal ileum. CE has been found to have a greater diagnostic yield when compared to PE in patients known to have established Crohn's disease perhaps reflecting the greater extent of small bowel mucosa visualised during CE.^{184 187}

The use of CE for recognition of disease recurrence within 6 months of ileo-colonic resection, had a reported sensitivity of between 62 and 76% compared to 90% for ileo-colonoscopy.¹⁸⁵ However, CE did identify lesions outside the reach of a ileo-colonoscopy. This data does not necessarily represent that of routine clinical practice: capsules entered the colon in all cases (compared to a reported incomplete examination in 10–25% of other series) and all patients had successful ileo-colonoscopy (compared to an average UK rate of 57% for caecal intubation).¹⁸⁸ *Ileo-colonoscopy has a higher yield in the detection of recurrent disease compared to CE in patients post ileo-colonic resection. (recommendation grade C)*

Capsule endoscopy versus small bowel radiology

In patients with suspected new or recurrent Crohn's disease, CE was more likely to identify active disease than small bowel barium imaging.^{180 184 189 190} Studies comparing CT enteroclysis with CE also showed a higher yield of small bowel ulceration for CE.^{3 174 184 191} The two studies comparing CE and MR enteroclysis showed either comparable or better yield for CE.^{192 193} An important observation from most radiological versus CE studies

is that radiological examination was able to delineate the presence of strictures which precluded the use of CE in a significant number of patients.^{184 191 192 194}

A recent meta-analysis made a comparison of CE versus other modalities in established and suspected Crohn's disease.¹⁹⁰ In the evaluation of recurrence, CE is superior to both barium studies and ileo-colonoscopy in established non-stricturing Crohn's disease. (*recommendation grade B*) However, despite a higher yield of CE in comparison to other modalities in the suspected Crohn's group, the sub-analysis did not show a statistically significant difference in favour of CE in this group.¹⁹⁰ Larger studies are needed to better establish the role of CE in the diagnosis of suspected Crohn's disease. (*recommendation grade C*)

Capsule retention remains a risk in patients with Crohn's disease even in the presence of radiological investigations that do not show significant strictures. This is discussed in more detail in section 5.3. In the studies referred to, with predominantly Crohn's patients, retention occurred in 0–6.7% of cases^{174 175 182–184 186 191 192 194} and capsules passed either after medical treatment of Crohn's disease,^{191 192} endoscopic removal¹⁹¹ or surgery.^{183 194} The risk is greater in patients with established Crohn's disease compared to patients suspected to have Crohn's disease.¹⁹⁵

CE should be considered in patients with a high suspicion of small bowel Crohn's disease undetected by conventional means. These patients should have radiological imaging to exclude strictures prior to CE. (*recommendation grade C*)

Figure 2 The use of capsule endoscopy and double balloon enteroscopy in the investigation of Crohn's disease.



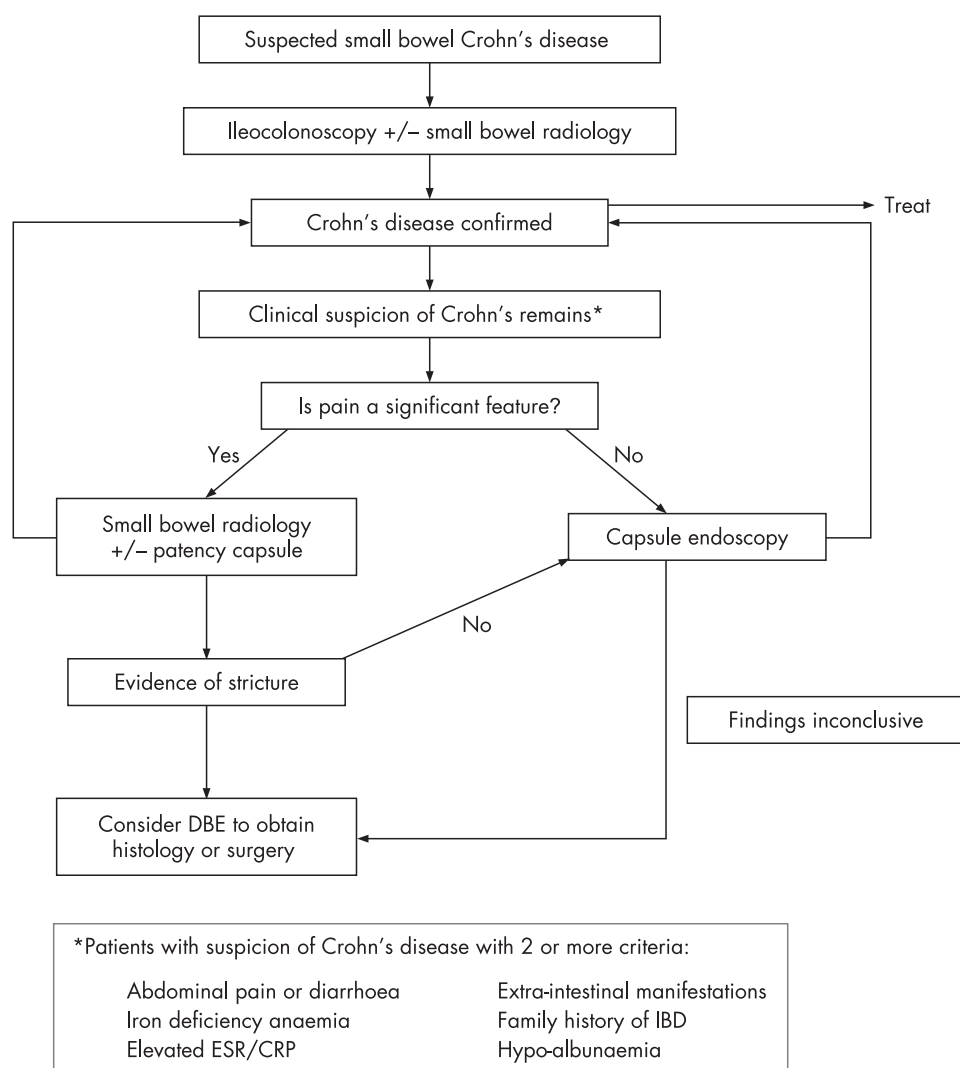

An algorithm for the investigation of patients suspected of having Crohn's disease using CE is suggested in fig. 2. (recommendation grade C)

5.2.3 Coeliac disease

There have been two reported roles for the use of CE in coeliac disease. Firstly, typical mucosal changes of coeliac disease has been recognised at CE including a mosaic pattern, scalloping, "octopus leg" appearance, loss of mucosal folds and atrophy.¹⁹⁶⁻¹⁹⁷ As a result there have been small studies using CE as virtual histology in conjunction with positive coeliac serology, as the mucosal changes seen on CE is comparable to the macroscopic appearance at endoscopy. The sensitivity, specificity, positive and negative predictive values of CE for coeliac disease has been reported as 70%, 100%, 100% and 77%, respectively.¹⁹⁶ At present, duodenal biopsy remains the gold standard and there is insufficient evidence for CE for the routine diagnosis of coeliac disease. (recommendation grade C)

The second group of patients who would benefit from CE are those with known coeliac disease established on a gluten free diet but with ongoing symptoms or those who develop alarm symptoms. These patients often undergo extensive radiological and sometimes surgical evaluation to look for possible complications of ulcerative jejunitis and small bowel lymphoma.¹⁹⁸⁻²⁰⁰ A reported study showed a yield of 60% in

detection of coeliac related complications including ulcerated mucosa, stricture and malignancy.¹⁹⁸

CE may be indicated in the diagnosis of complications of coeliac disease. (recommendation grade C)

5.2.4 Familial polyposis syndromes

There is a small number of studies looking at the use of CE in surveillance of polyposis syndromes (familial adenomatous polyposis and Peutz-Jegher's syndrome).²⁰¹⁻²⁰⁷ CE is more accurate in detection of polyps than small bowel follow through and it can also detect smaller polyps in comparison to MRI.²⁰⁵ Given the limited number of studies, the routine use of CE in patients with polyposis syndromes is currently not advocated. The effect of CE on the change of management in this group of patients also needs further clarification. (recommendation grade C)

5.3 Complications of capsule endoscopy

The main risk of CE is capsule retention. CE is contraindicated in patients with known strictures or swallowing disorders. Patients with extensive small bowel Crohn's (discussed in section 5.2.2) chronic usage of non-steroidal anti-inflammatory drugs and abdominal radiation injury are at higher risk. Patients should be fully informed about the risk of retention before consent for CE is undertaken. It should be highlighted that further intervention including surgery may be required if

passage of the capsule is impeded by a stricture. Capsule retention has been defined by the International Conference on Capsule Endoscopy (ICCE) working group, as the capsule remaining in the digestive tract for 2 weeks or more requiring directed medical, endoscopic or surgical intervention.¹⁹⁵ A large study (937 patients) reported an incidence of 0.75% of patients worldwide who required surgical intervention to remove a retained capsule.²⁰⁸ *An alternative imaging modality should be considered prior to CE in patients with obstructive symptoms. (recommendation grade B)* The absence of strictures on a barium study however does not entirely preclude the capsule being safely passed, as retention is known to occur despite a normal barium or enteroclysis study.^{141 183 194} In certain situations, however, CE may be used to diagnose an obstructing lesion not identified by other techniques and the capsule removed at surgery. (recommendation grade C)

A plain abdominal radiograph should be obtained to confirm excretion of capsule if the video fails to show that it enters the colon. Patients should not undergo magnetic resonance imaging after CE until they have safely passed the capsule. *Occasionally the capsule may be retained in the stomach due to gastroparesis. In these cases, specifically designed "capsule delivery systems" are recommended for delivery of the capsule directly into the small bowel.*²⁰⁹⁻²¹² (recommendation grade C)

There is theoretical potential for interference between the radiofrequency of the capsule, data recorder and permanent pacemakers (PPM) and implantable cardiac defibrillators (ICD). The manufacturers of CE have listed them as a relative contraindication for use of CE. Small studies have tested the use of CE in patients with these devices and have shown it to be safe without adverse events or interference of capsule images.^{9 213-215} Larger studies are required to verify its safe use. *Advice should also be obtained either from the manufacturers of the cardiac device or the cardiologists to ensure that the capsule does not affect function of the cardiac device.*^{215 216} (recommendation grade C)

5.4 Patency capsule

The M2A patency capsule was designed to overcome the potential hazard of capsule retention in high risk patients. This capsule is identical to the video capsule in size and shape. It is filled with lactose and protected by a plug with a specifically sized hole that allows the influx of intestinal fluid if impacted in stenosed bowel, which in turn dissolves the lactose in a predetermined time of approximately 40 h.²¹⁷ The patency capsule also has a transmitter which allows it to be detected by a hand-held scanner placed close to the anterior abdominal wall. Small studies have recommended its safe use in patients with known small bowel strictures^{217 218} whilst one study showed that it can precipitate symptomatic intestinal occlusion.²¹⁹ The occlusion may have occurred because the lactose plug requires fluid to dissolve and the distal side of an obstructed stricture may be relatively dry. More recently, the Agile patency capsule (Given Imaging, Yoqneam, Israel) which has dissolvable plugs at both ends has been devised to improve its use as a non-invasive tool in the assessment of functional patency of intestinal strictures.^{220 221} *Larger studies are needed before the patency capsule can be recommended for routine use in the high risk group. (recommendation grade C)*

6.0 SERVICE PROVISION AND TRAINING

The demand for CE has risen since its introduction in the United Kingdom. This is reflected by the increase in the number of centres which offer this service. In addition to developing a

role in the investigation pathway of OGB and IBD, the use of CE is cost effective by preventing unnecessary cycles of investigations in patients.^{166 222 223}

The reading of capsule endoscopy videos remains a time consuming exercise for gastroenterologists. Few studies have compared the inter-observer variability between an experienced gastroenterology or endoscopy nurse against a physician.²²⁴⁻²²⁷ Other investigators have also made comparisons between physicians of different levels of experience (endoscopy fellows or juniors endoscopists versus experienced physicians).²²⁸ These studies have shown that trainees were able to interpret CE images and reach the correct diagnosis in all clinically relevant cases. Specialist registrars and nurse specialists who have an interest in the small bowel may wish to take up this role. Incorporation of a section on capsule endoscopy into the generic curriculum would help to formalise the training in this field.

Despite the expansion of the service of capsule endoscopy, double balloon enteroscopy is likely to remain as a regional service. A DBE users group has recently been established to help promote standards, uniformity of practice and training across the UK. Like capsule endoscopy, formal training and perhaps, in addition, a basic skills course should be mandatory for all wishing to practise DBE. Regular audit of the service should be carried out at appropriate intervals. (recommendation grade C)

Competing interests: Declared (the declaration can be viewed on the Gut website at <http://www.gutjnl.com/content/vol57/issue1>).

REFERENCES

1. Costamagna G, Shah SK, Riccioni ME, et al. A prospective trial comparing small bowel radiographs and video capsule endoscopy for suspected small bowel disease. *Gastroenterology* 2002;**123**:999–1005.
2. Nolan DJ, Traill ZC. The current role of the barium examination of the small intestine. *Clin Radiol* 1997;**52**:809–20.
3. Voderholzer WA, Ortner M, Rogalla P, et al. Diagnostic yield of wireless capsule endoscopy in comparison with computed tomography enteroclysis. *Endoscopy* 2003;**35**:1009–14.
4. Grimshaw J, Eccles M, Russell I. Developing clinically valid practice guidelines. *J Eval Clin Pract* 1995;**1**:37–48.
5. Eccles M, Clapp Z, Grimshaw J, et al. North of England evidence based guidelines development project: methods of guideline development. *BMJ* 1996;**312**:760–2.
6. Eisen GM, Dominitz JA, Faigel DO, et al. Enteroscopy. *Gastrointest Endosc* 2001;**53**:871–3.
7. Mishkin DS, Chuttani R, Croffie J, et al. ASGE Technology Status Evaluation Report: wireless capsule endoscopy. *Gastrointest Endosc* 2006;**63**:539–45.
8. Rey JF, Gay G, Kruse A, et al. European Society of Gastrointestinal Endoscopy guideline for video capsule endoscopy. *Endoscopy* 2004;**36**:656–8.
9. Rey JF, Ladas S, Alhassani A, et al. European Society of Gastrointestinal Endoscopy (ESGE) Video capsule endoscopy: Update to guidelines (May 2006). *Endoscopy* 2006;**38**:1047–53.
10. Tada M, Akasaka Y, Misaki F, et al. Clinical evaluation of a sonde-type small intestinal fibroscope. *Endoscopy* 1977;**9**:33–8.
11. MacKenzie JF. Push enteroscopy. *Gastrointest Endosc Clin N Am* 1999;**9**:29–36.
12. Chak A, Koehler MK, Sundaram SN, et al. Diagnostic and therapeutic impact of push enteroscopy: analysis of factors associated with positive findings. *Gastrointest Endosc* 1998;**47**:18–22.
13. Davies GR, Benson MJ, Gertner DJ, et al. Diagnostic and therapeutic push type enteroscopy in clinical use. *Gut* 1995;**37**:346–52.
14. Chong J, Tagle M, Barkin JS, et al. Small bowel push-type fiberoptic enteroscopy for patients with occult gastrointestinal bleeding or suspected small bowel pathology. *Am J Gastroenterol* 1994;**89**:2143–6.
15. Hayat M, Axon AT, O'Mahony S. Diagnostic yield and effect on clinical outcomes of push enteroscopy in suspected small-bowel bleeding. *Endoscopy* 2000;**32**:369–72.
16. Shimizu S, Tada M, Kawai K. Development of a new insertion technique in push-type enteroscopy. *Am J Gastroenterol* 1987;**82**:844–7.
17. Landi B, Tkoub M, Gaudric M, et al. Diagnostic yield of push-type enteroscopy in relation to indication. *Gut* 1998;**42**:421–5.
18. Taylor AC, Chen RY, Desmond PV. Use of an overtube for enteroscopy—does it increase depth of insertion? A prospective study of enteroscopy with and without an overtube. *Endoscopy* 2001;**33**:227–30.
19. Iida M, Yamamoto T, Yao T, et al. Jejunal endoscopy using a long duodenofiberscope. *Gastrointest Endosc* 1986;**32**:233–6.
20. Yang R, Laine L. Mucosal stripping: a complication of push enteroscopy. *Gastrointest Endosc* 1995;**41**:156–8.

21. **Barkin JS**, Lewis BS, Reiner DK, *et al*. Diagnostic and therapeutic jejunoscopies with a new, longer enteroscope. *Gastrointest Endosc* 1992;**38**:55–8.
22. **Keizman D**, Brill S, Umansky M, *et al*. Diagnostic yield of routine push enteroscopy with a graded-stiffness enteroscope without overtube. *Gastrointest Endosc* 2003;**57**:877–81.
23. **Lin S**, Branch MS, Shetzline M. The importance of indication in the diagnostic value of push enteroscopy. *Endoscopy* 2003;**35**:315–21.
24. **Sharma BC**, Bhasin DK, Makharia G, *et al*. Diagnostic value of push-type enteroscopy: a report from India. *Am J Gastroenterol* 2000;**95**:137–40.
25. **Bouhnik Y**, Bitoun A, Coffin B, *et al*. Two way push videoenteroscopy in investigation of small bowel disease. *Gut* 1998;**43**:280–4.
26. **Chak A**, Cooper GS, Canto MI, *et al*. Enteroscopy for the initial evaluation of iron deficiency. *Gastrointest Endosc* 1998;**47**:144–8.
27. **Barkin JS**, Chong J, Reiner DK. First-generation video enteroscopy: fourth-generation push-type small bowel enteroscopy utilizing an overtube. *Gastrointest Endosc* 1994;**40**:743–7.
28. **Pennazio M**, Arrigoni A, Risio M, *et al*. Clinical evaluation of push-type enteroscopy. *Endoscopy* 1995;**27**:164–70.
29. **Cuillerier E**, Landi B, Cellier C. Is push enteroscopy useful in patients with malabsorption of unclear origin? *Am J Gastroenterol* 2001;**96**:2103–6.
30. **Morris AJ**, Mokhashi M, Straiton M, *et al*. Push enteroscopy and heater probe therapy for small bowel bleeding. *Gastrointest Endosc* 1996;**44**:394–7.
31. **Benz C**, Jakobs R, Riemann JF. Does the insertion depth in push enteroscopy depend on the working length of the enteroscope? *Endoscopy* 2002;**34**:543–5.
32. **Szold A**, Katz LB, Lewis BS. Surgical approach to occult gastrointestinal bleeding. *Am J Surg* 1992;**163**:90–2; discussion 92–3.
33. **Gralnek IM**. Obscure-overt gastrointestinal bleeding. *Gastroenterology* 2005;**128**:1424–30.
34. **Prakash C**, Zuckerman GR. Acute small bowel bleeding: a distinct entity with significantly different economic implications compared with GI bleeding from other locations. *Gastrointest Endosc* 2003;**58**:330–5.
35. **Zuckerman GR**, Prakash C, Askin MP, *et al*. AGA technical review on the evaluation and management of occult and obscure gastrointestinal bleeding. *Gastroenterology* 2000;**118**:201–21.
36. **Marshall JK**, Lesi OA, Hunt RH. Obscure gastrointestinal bleeding: an approach to management. *Can J Gastroenterol* 2000;**14**:111–8.
37. **Zaman A**, Katon RM. Push enteroscopy for obscure gastrointestinal bleeding yields a high incidence of proximal lesions within reach of a standard endoscope. *Gastrointest Endosc* 1998;**47**:372–6.
38. **Vakil N**, Huilgol V, Khan I. Effect of push enteroscopy on transfusion requirements and quality of life in patients with unexplained gastrointestinal bleeding. *Am J Gastroenterol* 1997;**92**:425–8.
39. **Lepere C**, Cuillerier E, Van Gossum A, *et al*. Predictive factors of positive findings in patients explored by push enteroscopy for unexplained GI bleeding. *Gastrointest Endosc* 2005;**61**:709–14.
40. **Descamps C**, Schmit A, Van Gossum A. "Missed" upper gastrointestinal tract lesions may explain "occult" bleeding. *Endoscopy* 1999;**31**:452–5.
41. **Romelaer C**, Le Rhun M, Beaugerie L, *et al*. Push enteroscopy for gastrointestinal bleeding: diagnostic yield and long-term follow-up. *Gastroenterol Clin Biol* 2004;**28**:1061–6.
42. **Lara LF**, Bloomfield RS, Pineau BC. The rate of lesions found within reach of esophagogastroduodenoscopy during push enteroscopy depends on the type of obscure gastrointestinal bleeding. *Endoscopy* 2005;**37**:745–50.
43. **Nguyen NQ**, Rayner CK, Schoeman MN. Push enteroscopy alters management in a majority of patients with obscure gastrointestinal bleeding. *J Gastroenterol Hepatol* 2005;**20**:716–21.
44. **Taylor AC**, Buttigieg RJ, McDonald IG, *et al*. Prospective assessment of the diagnostic and therapeutic impact of small-bowel push enteroscopy. *Endoscopy* 2003;**35**:951–6.
45. **Linder J**, Cheruvattath R, Truss C, *et al*. Diagnostic yield and clinical implications of push enteroscopy: results from a nonspecialized center. *J Clin Gastroenterol* 2002;**35**:383–6.
46. **Chen RY**, Taylor AC, Desmond PV. Push enteroscopy: a single centre experience and review of published series. *ANZ J Surg* 2002;**72**:215–8.
47. **Foutch PG**, Sawyer R, Sanowski RA. Push-enteroscopy for diagnosis of patients with gastrointestinal bleeding of obscure origin. *Gastrointest Endosc* 1990;**36**:337–41.
48. **Parry SD**, Welfare MR, Cobden I, *et al*. Push enteroscopy in a UK district general hospital: experience of 51 cases over 2 years. *Eur J Gastroenterol Hepatol* 2002;**14**:305–9.
49. **Sidhu R**, McAlindon ME, Kapur K, *et al*. Push enteroscopy in the era of capsule endoscopy. *J Clin Gastroenterol* 2006. (in press).
50. **Schmit A**, Gay F, Adler M, *et al*. Diagnostic efficacy of push-enteroscopy and long-term follow-up of patients with small bowel angiodysplasias. *Dig Dis Sci* 1996;**41**:2348–52.
51. **Gomez Rodriguez BJ**, Ortiz Moyano C, Romero Castro R, *et al*. Diagnostic yield of 335 push video-enteroscopies. *Rev Esp Enferm Dig* 2006;**98**:82–92.
52. **Jabbari M**, Cherry R, Lough JO, *et al*. Gastric antral vascular ectasia: the watermelon stomach. *Gastroenterology* 1984;**87**:1165–70.
53. **Sidhu R**, Sanders DS, McAlindon ME. Does capsule endoscopy recognise gastric antral vascular ectasia (GAVE) more frequently than conventional endoscopy? *J Gastrointest Liver Dis* 2006;**15**:375–7.
54. **Horoldt BS**, McAlindon ME, Stephenson TJ, *et al*. Making the diagnosis of coeliac disease: is there a role for push enteroscopy? *Eur J Gastroenterol Hepatol* 2004;**16**:1143–6.
55. **Hopper AD**, Horoldt BS, Stephenson TJ, *et al*. Variability of histologic lesions in relation to biopsy site in gluten-sensitive enteropathy – what are the implications for diagnosing adult celiac disease? *Am J Gastroenterol* 2005;**100**:2128; author reply 2128–30.
56. **Cellier C**, Cuillerier E, Patey-Mariaud de Serre N, *et al*. Push enteroscopy in celiac sprue and refractory sprue. *Gastrointest Endosc* 1999;**50**:613–7.
57. **Rossini FP**, Arrigoni A, Pennazio M. Clinical enteroscopy. *J Clin Gastroenterol* 1996;**22**:231–5; discussion 235–6.
58. **O'Mahony S**, Morris AJ, Straiton M, *et al*. Push enteroscopy in the investigation of small-intestinal disease. *QJM* 1996;**89**:685–90.
59. **Thompson JN**, Salem RR, Hemingway AP, *et al*. Specialist investigation of obscure gastrointestinal bleeding. *Gut* 1987;**28**:47–51.
60. **Lewis BS**, Kornbluth A, Wayne JD. Small bowel tumours: yield of enteroscopy. *Gut* 1991;**32**:763–5.
61. **Rossini FP**, Risio M, Pennazio M. Small bowel tumors and polyposis syndromes. *Gastrointest Endosc Clin N Am* 1999;**9**:93–114.
62. **Foutch PG**. Angiodysplasia of the gastrointestinal tract. *Am J Gastroenterol* 1993;**88**:807–18.
63. **Askin MP**, Lewis BS. Push enteroscopic cauterization: long-term follow-up of 83 patients with bleeding small intestinal angiodysplasia. *Gastrointest Endosc* 1996;**43**:580–3.
64. **Swain CP**. The role of enteroscopy in clinical practice. *Gastrointest Endosc Clin N Am* 1999;**9**:135–44.
65. **Ponsky JL**, Gauderer MW. Percutaneous endoscopic gastrostomy: a nonoperative technique for feeding gastrostomy. *Gastrointest Endosc* 1981;**27**:9–11.
66. **Shike M**, Laskany L, Gerdes H, *et al*. Direct percutaneous endoscopic jejunostomies for enteral feeding. *Gastrointest Endosc* 1996;**44**:536–40.
67. **Kaplan DS**, Murthy UK, Linscheer WG. Percutaneous endoscopic jejunostomy: long-term follow-up of 23 patients. *Gastrointest Endosc* 1989;**35**:403–6.
68. **DiSario JA**, Foutch PG, Sanowski RA. Poor results with percutaneous endoscopic jejunostomy. *Gastrointest Endosc* 1990;**36**:257–60.
69. **BSG**. Guidelines on Safety and Sedation for Endoscopic Procedures. British Society of Gastroenterology, 2003. www.bsg.org.uk. (accessed 5 June 2006).
70. **BSG**. Antibiotic prophylaxis in gastrointestinal endoscopy. British Society of Gastroenterology, Jan 2001. www.bsg.org.uk. (accessed 5 June 2006).
71. **Gossner L**, Keymling J, Hahn EG, *et al*. Antibiotic prophylaxis in percutaneous endoscopic gastrostomy (PEG): a prospective randomized clinical trial. *Endoscopy* 1999;**31**:119–24.
72. **Dormann AJ**, Wigglinghaus B, Risius H, *et al*. Antibiotic prophylaxis in percutaneous endoscopic gastrostomy (PEG)—results from a prospective randomized multicenter trial. *Z Gastroenterol* 2000;**38**:229–34.
73. **Preclik G**, Grune S, Leser HG, *et al*. Prospective, randomised, double blind trial of prophylaxis with single dose of co-amoxiclav before percutaneous endoscopic gastrostomy. *BMJ* 1999;**319**:881–4.
74. **Kadokia SC**, Sullivan HO, Starnes E. Percutaneous endoscopic gastrostomy or jejunostomy and the incidence of aspiration in 79 patients. *Am J Surg* 1992;**164**:114–8.
75. **Keshitgar AS**, Losty PD, Lloyd DA, *et al*. Recent developments in the management of Peutz–Jeghers syndrome in childhood. *Eur J Pediatr Surg* 1997;**7**:367–8.
76. **Seenath MM**, Scott MJ, Morris AI, *et al*. Combined surgical and endoscopic clearance of small-bowel polyps in Peutz–Jeghers syndrome. *J R Soc Med* 2003;**96**:505–6.
77. **Sokol RJ**, Winter H. Working group on endoscopic and diagnostic techniques. World Congress of Paediatric Gastroenterology, Hepatology and Nutrition. Lippincott Williams & Wilkins, Inc. 2000:205–18.
78. **Spigelman AD**, Williams CB, Talbot IC, *et al*. Upper gastrointestinal cancer in patients with familial adenomatous polyposis. *Lancet* 1989;**2**:783–5.
79. **Lau WY**, Fan ST, Wong SH, *et al*. Preoperative and intraoperative localisation of gastrointestinal bleeding of obscure origin. *Gut* 1987;**28**:869–77.
80. **Lewis MP**, Khoo DE, Spencer J. Value of laparotomy in the diagnosis of obscure gastrointestinal haemorrhage. *Gut* 1995;**37**:187–90.
81. **Desa LA**, Ohri SK, Hutton KA, *et al*. Role of intraoperative enteroscopy in obscure gastrointestinal bleeding of small bowel origin. *Br J Surg* 1991;**78**:192–5.
82. **Ress AM**, Benacci JC, Sarr MG. Efficacy of intraoperative enteroscopy in diagnosis and prevention of recurrent, occult gastrointestinal bleeding. *Am J Surg* 1992;**163**:94–8; discussion 98–9.
83. **Kendrick ML**, Buttar NS, Anderson MA, *et al*. Contribution of intraoperative enteroscopy in the management of obscure gastrointestinal bleeding. *J Gastrointest Surg* 2001;**5**:162–7.
84. **Ingrasso M**, Prete F, Pisani A, *et al*. Laparoscopically assisted total enteroscopy: a new approach to small intestinal diseases. *Gastrointest Endosc* 1999;**49**:651–3.
85. **Lau WY**, Wong SY, Ngan H, *et al*. Intra-operative localization of bleeding small intestinal lesions. *Br J Surg* 1988;**75**:249–51.
86. **Greenberg GR**, Phillips MJ, Tovee EB, *et al*. Fiberoptic endoscopy during laparotomy in the diagnosis of small intestinal bleeding. *Gastroenterology* 1976;**71**:133–5.
87. **Ozmen MM**, Yilmaz U, Kale IT, *et al*. Intra-operative enteroscopy for obscure gastrointestinal bleeding. *HepatoGastroenterology* 1999;**46**:1007–9.
88. **Douard R**, Wind P, Panis Y, *et al*. Intraoperative enteroscopy for diagnosis and management of unexplained gastrointestinal bleeding. *Am J Surg* 2000;**180**:181–4.

89. **Zaman A**, Sheppard B, Katon RM. Total peroral intraoperative enteroscopy for obscure GI bleeding using a dedicated push enteroscope: diagnostic yield and patient outcome. *Gastrointest Endosc* 1999;**50**:506–10.
90. **Flickinger EG**, Stanforth AC, Sinar DR, et al. Intraoperative video panendoscopy for diagnosing sites of chronic intestinal bleeding. *Am J Surg* 1989;**157**:137–44.
91. **Lewis BS**, Wenger JS, Wayne JD. Small bowel enteroscopy and intraoperative enteroscopy for obscure gastrointestinal bleeding. *Am J Gastroenterol* 1991;**86**:171–4.
92. **Bowden TA Jr**, Hooks VH 3rd, Teeslink CR, et al. Occult gastrointestinal bleeding: locating the cause. *Am Surg* 1980;**46**:80–7.
93. **Jakobs R**, Hartmann D, Benz C, et al. Diagnosis of obscure gastrointestinal bleeding by intra-operative enteroscopy in 81 consecutive patients. *World J Gastroenterol* 2006;**12**:313–6.
94. **Yamamoto H**, Sugano K. A new method of enteroscopy—the double-balloon method. *Can J Gastroenterol* 2003;**17**:273–4.
95. **Yamamoto H**, Kita H. Enteroscopy. *J Gastroenterol* 2005;**40**:555–62.
96. **Yamamoto H**, Sekine Y, Sato Y, et al. Total enteroscopy with a nonsurgical steerable double-balloon method. *Gastrointest Endosc* 2001;**53**:216–20.
97. **May A**, Nachbar L, Schneider M, et al. Push-and-pull enteroscopy using the double-balloon technique: method of assessing depth of insertion and training of the enteroscopy technique using the Erlangen Endo-Trainer. *Endoscopy* 2005;**37**:66–70.
98. **Di Caro S**, May A, Heine DG, et al. The European experience with double-balloon enteroscopy: indications, methodology, safety, and clinical impact. *Gastrointest Endosc* 2005;**62**:545–50.
99. **Nakamura M**, Niwa Y, Ohmiya N, et al. Preliminary comparison of capsule endoscopy and double-balloon enteroscopy in patients with suspected small-bowel bleeding. *Endoscopy* 2006;**38**:59–66.
100. **Hadithi M**, Heine GD, Jacobs MA, et al. A prospective study comparing video capsule endoscopy with double-balloon enteroscopy in patients with obscure gastrointestinal bleeding. *Am J Gastroenterol* 2006;**101**:52–7.
101. **May A**, Nachbar L, Eli C. Double-balloon enteroscopy (push-and-pull enteroscopy) of the small bowel: feasibility and diagnostic and therapeutic yield in patients with suspected small bowel disease. *Gastrointest Endosc* 2005;**62**:62–70.
102. **May A**, Nachbar L, Wardak A, et al. Double-balloon enteroscopy: preliminary experience in patients with obscure gastrointestinal bleeding or chronic abdominal pain. *Endoscopy* 2003;**35**:985–91.
103. **Heine GD**, Hadithi M, Groenen MJ, et al. Double-balloon enteroscopy: indications, diagnostic yield, and complications in a series of 275 patients with suspected small-bowel disease. *Endoscopy* 2006;**38**:42–8.
104. **Matsumoto T**, Moriyama T, Esaki M, et al. Performance of antegrade double-balloon enteroscopy: comparison with push enteroscopy. *Gastrointest Endosc* 2005;**62**:392–8.
105. **Eli C**, May A, Nachbar L, et al. Push-and-pull enteroscopy in the small bowel using the double-balloon technique: results of a prospective European multicenter study. *Endoscopy* 2005;**37**:613–6.
106. **Yamamoto H**, Kita H, Sunada K, et al. Clinical outcomes of double-balloon endoscopy for the diagnosis and treatment of small-intestinal diseases. *Clin Gastroenterol Hepatol* 2004;**2**:1010–6.
107. **Honda K**, Mizutani T, Nakamura K, et al. Acute pancreatitis associated with peroral double-balloon enteroscopy: a case report. *World J Gastroenterol* 2006;**12**:1802–4.
108. **Groenen MJ**, Moreels TG, Orient H, et al. Acute pancreatitis after double-balloon enteroscopy: an old pathogenetic theory revisited as a result of using a new endoscopic tool. *Endoscopy* 2006;**38**:82–5.
109. **Honda K**, Itaba S, Mizutani T, et al. An increase in the serum amylase level in patients after peroral double-balloon enteroscopy: an association with the development of pancreatitis. *Endoscopy* 2006;**38**:1040–3.
110. **May A**, Nachbar L, Pohl J, et al. Endoscopic interventions in the small bowel using double balloon enteroscopy: feasibility and limitations. *Am J Gastroenterol* 2007;**102**:527–35.
111. **Mensink PB**, Haringsma J, Kucharzik T, et al. Complications of double balloon enteroscopy: a multicenter survey. *Endoscopy* 2007;**39**:613–5.
112. **Kaffes AJ**, Koo JH, Meredith C. Double-balloon enteroscopy in the diagnosis and the management of small-bowel diseases: an initial experience in 40 patients. *Gastrointest Endosc* 2006;**63**:81–6.
113. **Manabe N**, Tanaka S, Fukumoto A, et al. Double-balloon enteroscopy in patients with GI bleeding of obscure origin. *Gastrointest Endosc* 2006;**64**:135–140.
114. **Monkemuller K**, Weigt J, Treiber G, et al. Diagnostic and therapeutic impact of double-balloon enteroscopy. *Endoscopy* 2006;**38**:67–72.
115. **Gerson LB**. Double-balloon enteroscopy: the new gold standard for small-bowel imaging? *Gastrointest Endosc* 2005;**62**:71–5.
116. **Bretthauer M**, Hoff G, This-Evensen E, et al. Carbon dioxide insufflation reduces discomfort due to flexible sigmoidoscopy in colorectal cancer screening. *Scand J Gastroenterol* 2002;**37**:1103–7.
117. **Bretthauer M**, This-Evensen E, Huppertz-Hauss G, et al. NORCCAP (Norwegian colorectal cancer prevention): a randomised trial to assess the safety and efficacy of carbon dioxide versus air insufflation in colonoscopy. *Gut* 2002;**50**:604–7.
118. **Bretthauer M**, Seip B, Aasen S, et al. Carbon dioxide insufflation for more comfortable endoscopic retrograde cholangiopancreatography: a randomized, controlled, double-blind trial. *Endoscopy* 2007;**39**:58–64.
119. **Sumanac K**, Zealley I, Fox BM, et al. Minimizing postcolonoscopy abdominal pain by using CO(2) insufflation: a prospective, randomized, double blind, controlled trial evaluating a new commercially available CO(2) delivery system. *Gastrointest Endosc* 2002;**56**:190–4.
120. **May A**, Nachbar L, Schneider M, et al. Prospective comparison of push enteroscopy and push-and-pull enteroscopy in patients with suspected small-bowel bleeding. *Am J Gastroenterol* 2006;**101**:2016–24.
121. **Su MY**, Liu NJ, Hsu CM, et al. Double balloon enteroscopy—the last blind-point of the gastrointestinal tract. *Dig Dis Sci* 2005;**50**:1041–5.
122. **Mehdizadeh S**, Ross A, Gerson L, et al. What is the learning curve associated with double-balloon enteroscopy? Technical details and early experience in 6 U.S. tertiary care centers. *Gastrointest Endosc* 2006;**64**:740–750.
123. **Sun B**, Rajan E, Cheng S, et al. Diagnostic yield and therapeutic impact of double-balloon enteroscopy in a large cohort of patients with obscure gastrointestinal bleeding. *Am J Gastroenterol* 2006;**101**:2011–5.
124. **Akahoshi K**, Kubokawa M, Matsumoto M, et al. Double-balloon endoscopy in the diagnosis and management of GI tract diseases: Methodology, indications, safety, and clinical impact. *World J Gastroenterol* 2006;**12**:7654–9.
125. **Zhong J**, Ma T, Zhang C, et al. A retrospective study of the application on double-balloon enteroscopy in 378 patients with suspected small-bowel diseases. *Endoscopy* 2007;**39**:208–15.
126. **Matsumoto T**, Esaki M, Moriyama T, et al. Comparison of capsule endoscopy and enteroscopy with the double-balloon method in patients with obscure bleeding and polyposis. *Endoscopy* 2005;**37**:827–32.
127. **Perez-Cuadrado E**, Mas P, Hallal H, et al. Double-balloon enteroscopy: a descriptive study of 50 explorations. *Rev Esp Enferm Dig* 2006;**98**:73–81.
128. **Gay G**, Delvaux M, Fassler I. Outcome of capsule endoscopy in determining indication and route for push-and-pull enteroscopy. *Endoscopy* 2006;**38**:49–58.
129. **Kita H**, Yamamoto H, Nakamura T, et al. Bleeding polyp in the mid small intestine identified by capsule endoscopy and treated by double-balloon enteroscopy. *Gastrointest Endosc* 2005;**61**:628–9.
130. **Yamamoto H**, Kita H. Double-balloon endoscopy: from concept to reality. *Gastrointest Endosc Clin N Am* 2006;**16**:347–61.
131. **Oshitani N**, Yukawa T, Yamagami H, et al. Evaluation of deep small bowel involvement by double-balloon enteroscopy in Crohn's disease. *Am J Gastroenterol* 2006;**101**:1484–9.
132. **Ross AS**, Semrad C, Waxman I, et al. Enteral stent placement by double balloon enteroscopy for palliation of malignant small bowel obstruction. *Gastrointest Endosc* 2006;**64**:835–7.
133. **Chu YC**, Yeh YH, Yang CC, et al. A new indication for double-balloon enteroscopy: removal of migrated metal stents through a Roux-en-Y anastomosis. *Endoscopy*. Published Online First: 4 Jul 2007.doi:17611895/endoscopy.2007
134. **Monkemuller K**, Fry LC, Ebert M, et al. Feasibility of double-balloon enteroscopy-assisted chromoendoscopy of the small bowel in patients with familial adenomatous polyposis. *Endoscopy* 2007;**39**:52–7.
135. **Fukumoto A**, Manabe N, Tanaka S, et al. Usefulness of EUS with double-balloon enteroscopy for diagnosis of small-bowel diseases. *Gastrointest Endosc* 2007;**65**:412–20.
136. **May A**, Nachbar L, Eli C. Extraction of entrapped capsules from the small bowel by means of push-and-pull enteroscopy with the double-balloon technique. *Endoscopy* 2005;**37**:591–3.
137. **Lee BI**, Choi H, Choi KY, et al. Retrieval of a retained capsule endoscope by double-balloon enteroscopy. *Gastrointest Endosc* 2005;**62**:463–5.
138. **Miehlike S**, Tausche AK, Bruckner S, et al. Retrieval of two retained endoscopy capsules with retrograde double-balloon enteroscopy in a patient with a history of complicated small-bowel disease. *Endoscopy*. Published Online First: 18 Jul 2006. doi:17570097/endoscopy.2006.
139. **Iddan G**, Meron G, Glukhovskiy A, et al. Wireless capsule endoscopy. *Nature* 2000;**405**:417.
140. **Swain P**, Fritscher-Ravens A. Role of video endoscopy in managing small bowel disease. *Gut* 2004;**53**:1866–75.
141. **Pennazio M**, Santucci R, Rondonotti E, et al. Outcome of patients with obscure gastrointestinal bleeding after capsule endoscopy: report of 100 consecutive cases. *Gastroenterology* 2004;**126**:643–53.
142. **Rondonotti E**, Herrerias JM, Pennazio M, et al. Complications, limitations, and failures of capsule endoscopy: a review of 733 cases. *Gastrointest Endosc* 2005;**62**:712–6.
143. **Ben-Soussan E**, Savoye G, Antonietti M, et al. Factors that affect gastric passage of video capsule. *Gastrointest Endosc* 2005;**62**:785–90.
144. **de Franchis R**, Avgerinos A, Barkin J, et al. ICCCE consensus for bowel preparation and prokinetics. *Endoscopy* 2005;**37**:1040–5.
145. **Caddy GR**, Moran L, Chong AK, et al. The effect of erythromycin on video capsule endoscopy intestinal-transit time. *Gastrointest Endosc* 2006;**63**:262–6.
146. **Viazis N**, Sgouras S, Papaxoinis K, et al. Bowel preparation increases the diagnostic yield of capsule endoscopy: a prospective, randomized, controlled study. *Gastrointest Endosc* 2004;**60**:534–8.
147. **Dai N**, Gubler C, Hengstler P, et al. Improved capsule endoscopy after bowel preparation. *Gastrointest Endosc* 2005;**61**:28–31.
148. **Selby W**. Complete small-bowel transit in patients undergoing capsule endoscopy: determining factors and improvement with metoclopramide. *Gastrointest Endosc* 2005;**61**:80–5.
149. **Niv Y**, Niv G. Capsule endoscopy: role of bowel preparation in successful visualization. *Scand J Gastroenterol* 2004;**39**:1005–9.
150. **Fireman Z**, Kopelman Y, Fish L, et al. Effect of oral purgatives on gastric and small bowel transit time in capsule endoscopy. *Isr Med Assoc J* 2004;**6**:521–3.

151. **Albert J**, Gobel CM, Lesske J, *et al*. Simethicone for small bowel preparation for capsule endoscopy: a systematic, single-blinded, controlled study. *Gastrointest Endosc* 2004;**59**:487–91.
152. **Ge ZZ**, Chen HY, Gao YJ, *et al*. The role of simethicone in small-bowel preparation for capsule endoscopy. *Endoscopy* 2006;**38**:836–40.
153. **Adler DG**, Knipschild M, Gostout C. A prospective comparison of capsule endoscopy and push enteroscopy in patients with GI bleeding of obscure origin. *Gastrointest Endosc* 2004;**59**:492–8.
154. **Mylonaki M**, Fritscher-Ravens A, Swain P. Wireless capsule endoscopy: a comparison with push enteroscopy in patients with gastroscopy and colonoscopy negative gastrointestinal bleeding. *Gut* 2003;**52**:1122–6.
155. **Scapa E**, Jacob H, Lewkowicz S, *et al*. Initial experience of wireless-capsule endoscopy for evaluating occult gastrointestinal bleeding and suspected small bowel pathology. *Am J Gastroenterol* 2002;**97**:2776–9.
156. **Lewis BS**, Swain P. Capsule endoscopy in the evaluation of patients with suspected small intestinal bleeding: Results of a pilot study. *Gastrointest Endosc* 2002;**56**:349–53.
157. **Saurin JC**, Delvaux M, Gaudin JL, *et al*. Diagnostic value of endoscopic capsule in patients with obscure digestive bleeding: blinded comparison with video push-enteroscopy. *Endoscopy* 2003;**35**:576–84.
158. **Hartmann D**, Schilling D, Bolz G, *et al*. Capsule endoscopy versus push enteroscopy in patients with occult gastrointestinal bleeding. *Z Gastroenterol* 2003;**41**:377–82.
159. **Mata A**, Bordas JM, Feu F, *et al*. Wireless capsule endoscopy in patients with obscure gastrointestinal bleeding: a comparative study with push enteroscopy. *Aliment Pharmacol Ther* 2004;**20**:189–94.
160. **Delvaux M**, Fassler I, Gay G. Clinical usefulness of the endoscopic video capsule as the initial intestinal investigation in patients with obscure digestive bleeding: validation of a diagnostic strategy based on the patient outcome after 12 months. *Endoscopy* 2004;**36**:1067–73.
161. **Eil C**, Remke S, May A, *et al*. The first prospective controlled trial comparing wireless capsule endoscopy with push enteroscopy in chronic gastrointestinal bleeding. *Endoscopy* 2002;**34**:685–9.
162. **Tang SJ**, Haber GB. Capsule endoscopy in obscure gastrointestinal bleeding. *Gastrointest Endosc Clin N Am* 2004;**14**:87–100.
163. **Neu B**, Eil C, May A, *et al*. Capsule endoscopy versus standard tests in influencing management of obscure digestive bleeding: results from a German multicenter trial. *Am J Gastroenterol* 2005;**100**:1736–42.
164. **Hara AK**, Leighton JA, Sharma VK, *et al*. Small bowel: preliminary comparison of capsule endoscopy with barium study and CT. *Radiology* 2004;**230**:260–5.
165. **Marmo R**, Rotondano G, Piscopo R, *et al*. Meta-analysis: capsule enteroscopy vs. conventional modalities in diagnosis of small bowel diseases. *Aliment Pharmacol Ther* 2005;**22**:595–604.
166. **Lewis BS**, Eisen GM, Friedman S. A pooled analysis to evaluate results of capsule endoscopy trials. *Endoscopy* 2005;**37**:960–5.
167. **Triester SL**, Leighton JA, Leontiadis GI, *et al*. A meta-analysis of the yield of capsule endoscopy compared to other diagnostic modalities in patients with obscure gastrointestinal bleeding. *Am J Gastroenterol* 2005;**100**:2407–18.
168. **Liangpunsakul S**, Maglinte DD, Rex DK. Comparison of wireless capsule endoscopy and conventional radiologic methods in the diagnosis of small bowel disease. *Gastrointest Endosc Clin N Am* 2004;**14**:43–50.
169. **Lai LH**, Wong GL, Chow DK, *et al*. Long-term follow-up of patients with obscure gastrointestinal bleeding after negative capsule endoscopy. *Am J Gastroenterol* 2006;**101**:1224–8.
170. **Bar-Meir S**, Eliakim R, Nadler M, *et al*. Second capsule endoscopy for patients with severe iron deficiency anemia. *Gastrointest Endosc* 2004;**60**:711–3.
171. **Jones BH**, Fleischer DE, Sharma VK, *et al*. Yield of repeat wireless video capsule endoscopy in patients with obscure gastrointestinal bleeding. *Am J Gastroenterol* 2005;**100**:1058–64.
172. **Hartmann D**, Schmidt H, Bolz G, *et al*. A prospective two-center study comparing wireless capsule endoscopy with intraoperative enteroscopy in patients with obscure GI bleeding. *Gastrointest Endosc* 2005;**61**:826–32.
173. **Sidhu R**, Sanders DS, McAlindon ME. Gastrointestinal capsule endoscopy: from tertiary centres to primary care. *BMJ* 2006;**332**:528–31.
174. **Eliakim R**, Suissa A, Yassin K, *et al*. Wireless capsule video endoscopy compared to barium follow-through and computerised tomography in patients with suspected Crohn's disease—final report. *Dig Liver Dis* 2004;**36**:519–22.
175. **Eliakim R**, Fischer D, Suissa A, *et al*. Wireless capsule video endoscopy is a superior diagnostic tool in comparison to barium follow-through and computerized tomography in patients with suspected Crohn's disease. *Eur J Gastroenterol Hepatol* 2003;**15**:363–7.
176. **Hara AK**, Leighton JA, Heigh RI, *et al*. Crohn disease of the small bowel: preliminary comparison among CT enterography, capsule endoscopy, small-bowel follow-through, and ileoscopy. *Radiology* 2006;**238**:128–34.
177. **Pimentel M**, Chang M, Chow EJ, *et al*. Identification of a prodromal period in Crohn's disease but not ulcerative colitis. *Am J Gastroenterol* 2000;**95**:3458–62.
178. **Timmer A**, Breuer-Katschinski B, Goebell H. Time trends in the incidence and disease location of Crohn's disease 1980–1995: a prospective analysis in an urban population in Germany. *Inflamm Bowel Dis* 1999;**5**:79–84.
179. **Kornbluth A**, Colombel JF, Leighton JA, *et al*. ICCE Consensus for Inflammatory Bowel Disease. *Endoscopy* 2005;**37**:1051–4.
180. **Dubcenco E**, Jeejeebhoy KN, Petroniene R, *et al*. Capsule endoscopy findings in patients with established and suspected small-bowel Crohn's disease: correlation with radiologic, endoscopic, and histologic findings. *Gastrointest Endosc* 2005;**62**:538–44.
181. **Ge ZZ**, Hu YB, Xiao SD. Capsule endoscopy in diagnosis of small bowel Crohn's disease. *World J Gastroenterol* 2004;**10**:1349–52.
182. **Fireman Z**, Mahajna E, Broide E, *et al*. Diagnosing small bowel Crohn's disease with wireless capsule endoscopy. *Gut* 2003;**52**:390–2.
183. **Mow WS**, Lo SK, Targan SR, *et al*. Initial experience with wireless capsule endoscopy in the diagnosis and management of inflammatory bowel disease. *Clin Gastroenterol Hepatol* 2004;**2**:31–40.
184. **Chong AK**, Taylor A, Miller A, *et al*. Capsule endoscopy vs. push enteroscopy and enteroclysis in suspected small-bowel Crohn's disease. *Gastrointest Endosc* 2005;**61**:255–61.
185. **Bourraille A**, Jarry M, D'Halluin PN, *et al*. Wireless capsule endoscopy versus ileocolonoscopy for the diagnosis of post-operative recurrence of Crohn's disease: a prospective study. *Gut* 2006;**55**:978–83.
186. **Herrerias JM**, Caunedo A, Rodriguez-Tellez M, *et al*. Capsule endoscopy in patients with suspected Crohn's disease and negative endoscopy. *Endoscopy* 2003;**35**:564–8.
187. **Toth E**, Fork F, Almquist P, *et al*. Should capsule endoscopy be the first line imaging examination in patients with suspected small bowel Crohn's disease? (abstract) International Conference on Capsule Endoscopy Miami 2004.
188. **Bowles CJ**, Leicester R, Romaya C, *et al*. A prospective study of colonoscopy practice in the UK today: are we adequately prepared for national colorectal cancer screening tomorrow? *Gut* 2004;**53**:277–83.
189. **Marmo R**, Rotondano G, Piscopo R, *et al*. Capsule endoscopy versus enteroclysis in the detection of small-bowel involvement in Crohn's disease: a prospective trial. *Clin Gastroenterol Hepatol* 2005;**3**:772–6.
190. **Triester SL**, Leighton JA, Leontiadis GI, *et al*. A meta-analysis of the yield of capsule endoscopy compared to other diagnostic modalities in patients with non-stricturing small bowel Crohn's disease. *Am J Gastroenterol* 2006;**101**:954–64.
191. **Voderholzer WA**, Beinhold J, Rogalla P, *et al*. Small bowel involvement in Crohn's disease: a prospective comparison of wireless capsule endoscopy and computed tomography enteroclysis. *Gut* 2005;**54**:369–73.
192. **Albert JG**, Martiny F, Krummenerl A, *et al*. Diagnosis of small bowel Crohn's disease: a prospective comparison of capsule endoscopy with magnetic resonance imaging and fluoroscopic enteroclysis. *Gut* 2005;**54**:1721–7.
193. **Goldner SK**, Schreyer AG, Endlicher E, *et al*. Comparison of capsule endoscopy and magnetic resonance (MR) enteroclysis in suspected small bowel disease. *Int J Colorectal Dis* 2006;**21**:97–104.
194. **Buchman AL**, Miller FH, Wallin A, *et al*. Videocapsule endoscopy versus barium contrast studies for the diagnosis of Crohn's disease recurrence involving the small intestine. *Am J Gastroenterol* 2004;**99**:2171–7.
195. **Cave D**, Legnani P, de Franchis R, *et al*. ICCE consensus for capsule retention. *Endoscopy* 2005;**37**:1065–7.
196. **Petroniene R**, Dubcenco E, Baker JP, *et al*. Given capsule endoscopy in celiac disease: evaluation of diagnostic accuracy and interobserver agreement. *Am J Gastroenterol* 2005;**100**:685–94.
197. **Hopper AD**, Sidhu R, Sanders DS, *et al*. Capsule endoscopy: an alternative to duodenal biopsy for the recognition of villous atrophy in coeliac disease? *Dig Liver Dis* 2007;**139**:140–5.
198. **Culliford A**, Daly J, Diamond B, *et al*. The value of wireless capsule endoscopy in patients with complicated celiac disease. *Gastrointest Endosc* 2005;**62**:55–61.
199. **Apostolopoulos P**, Alexandrakis G, Giannakoulou E. M2A wireless capsule endoscopy for diagnosing ulcerative jejunoileitis complicating celiac disease. *Endoscopy* 2004;**36**:247.
200. **Joyce AM**, Burns DL, Marcello PW, *et al*. Capsule endoscopy findings in celiac disease associated enteropathy-type intestinal T-cell lymphoma. *Endoscopy* 2005;**37**:594–6.
201. **Schulmann K**, Hollerbach S, Kraus K, *et al*. Feasibility and diagnostic utility of video capsule endoscopy for the detection of small bowel polyps in patients with hereditary polyposis syndromes. *Am J Gastroenterol* 2005;**100**:27–37.
202. **Soares J**, Lopes L, Vilas Boas G, *et al*. Wireless capsule endoscopy for evaluation of phenotypic expression of small-bowel polyps in patients with Peutz–Jeghers syndrome and in symptomatic first-degree relatives. *Endoscopy* 2004;**36**:1060–6.
203. **Mata A**, Llach J, Castells A, *et al*. A prospective trial comparing wireless capsule endoscopy and barium contrast series for small-bowel surveillance in hereditary GI polyposis syndromes. *Gastrointest Endosc* 2005;**61**:721–5.
204. **Barkay O**, Moshkowitz M, Fireman Z, *et al*. Initial experience of videocapsule endoscopy for diagnosing small-bowel tumors in patients with GI polyposis syndromes. *Gastrointest Endosc* 2005;**62**:448–52.
205. **Caspari R**, von Falkenhausen M, Krautmacher C, *et al*. Comparison of capsule endoscopy and magnetic resonance imaging for the detection of polyps of the small intestine in patients with familial adenomatous polyposis or with Peutz–Jeghers' syndrome. *Endoscopy* 2004;**36**:1054–9.
206. **Burke CA**, Santisi J, Church J, *et al*. The utility of capsule endoscopy small bowel surveillance in patients with polyposis. *Am J Gastroenterol* 2005;**100**:1498–502.
207. **Brown G**, Fraser C, Schofield G, *et al*. Video capsule endoscopy in Peutz–Jeghers syndrome: a blinded comparison with barium follow-through for detection of small-bowel polyps. *Endoscopy* 2006;**38**:385–90.
208. **Barkin J**, Friedman S. Wireless capsule endoscopy requiring surgical intervention: the world's experience. *Am J Gastroenterol* 2002;**97**:A907.

209. **Hollerbach S**, Kraus K, Willert J, *et al.* Endoscopically assisted video capsule endoscopy of the small bowel in patients with functional gastric outlet obstruction. *Endoscopy* 2003;**35**:226–9.
210. **Leung WK**, Sung JJ. Endoscopically assisted video capsule endoscopy. *Endoscopy* 2004;**36**:562–3; author reply 563–4.
211. **Toth E**, Fork FT, Almqvist P, *et al.* Endoscopy-assisted capsule endoscopy in patients with swallowing disorders. *Endoscopy* 2004;**36**:746–7; author reply 747–8.
212. **Carey EJ**, Heigh RI, Fleischer DE. Endoscopic capsule endoscope delivery for patients with dysphagia, anatomical abnormalities, or gastroparesis. *Gastrointest Endosc* 2004;**59**:423–6.
213. **Payeras G**, Piqueras J, Moreno VJ, *et al.* Effects of capsule endoscopy on cardiac pacemakers. *Endoscopy* 2005;**37**:1181–5.
214. **Leighton JA**, Sharma VK, Srivathsan K, *et al.* Safety of capsule endoscopy in patients with pacemakers. *Gastrointest Endosc* 2004;**59**:567–9.
215. **Leighton JA**, Srivathsan K, Carey EJ, *et al.* Safety of wireless capsule endoscopy in patients with implantable cardiac defibrillators. *Am J Gastroenterol* 2005;**100**:1728–31.
216. **Swain P**, Adler D, Enns R. Capsule endoscopy in obscure intestinal bleeding. *Endoscopy* 2005;**37**:655–9.
217. **Boivin ML**, Lochs H, Voderholzer WA. Does passage of a patency capsule indicate small-bowel patency? A prospective clinical trial? *Endoscopy* 2005;**37**:808–15.
218. **Spada C**, Spera G, Riccioni M, *et al.* A novel diagnostic tool for detecting functional patency of the small bowel: the Given patency capsule. *Endoscopy* 2005;**37**:793–800.
219. **Delvaux M**, Ben Soussan E, Laurent V, *et al.* Clinical evaluation of the use of the M2A patency capsule system before a capsule endoscopy procedure, in patients with known or suspected intestinal stenosis. *Endoscopy* 2005;**37**:801–7.
220. **Koslowsky B**, Haskel L, Scapa E, *et al.* Efficacy of the new Given AGILE Patency Capsule (double plug) to predict functional patency of the small bowel: The Israeli experience (abstract). International conference on capsule endoscopy Miami 2006:173.
221. **Cauned-Alvarez A**, Romero-Vazquez J, Gomez-Rodriguez B, *et al.* Evaluation of a new double headed biodegradable device (AGILE Patency Capsule) for detecting functional patency of the small intestine. A prospective clinical trial. (abstract). International conference on capsule endoscopy Paris 2006:161.
222. **Sidhu R**, Sanders DS, Kapur K, *et al.* Capsule endoscopy changes patient management in routine clinical practice. *Dig Dis Sci* 2006;**52**:1382–6.
223. **Goldfarb NI**, Pizzi LT, Fuhr JP Jr, *et al.* Diagnosing Crohn's disease: an economic analysis comparing wireless capsule endoscopy with traditional diagnostic procedures. *Dis Manag* 2004;**7**:292–304.
224. **Levinthal GN**, Burke CA, Santisi JM. The accuracy of an endoscopy nurse in interpreting capsule endoscopy. *Am J Gastroenterol* 2003;**98**:2669–71.
225. **Niv Y**, Niv G. Capsule endoscopy examination—preliminary review by a nurse. *Dig Dis Sci* 2005;**50**:2121–4.
226. **Sidhu R**, Sanders DS, Kapur K, *et al.* Capsule endoscopy: is there a role for nurses as physician extenders? *Gastroenterol Nurs* 2007;**30**:45–50.
227. **Bossa F**, Cocomazzi G, Valvano MR, *et al.* Detection of abnormal lesions recorded by capsule endoscopy. A prospective study comparing endoscopist's and nurse's accuracy. *Dig Liver Dis* 2006;**38**:599–602.
228. **De Leusse A**, Landi B, Edery J, *et al.* Video capsule endoscopy for investigation of obscure gastrointestinal bleeding: feasibility, results, and interobserver agreement. *Endoscopy* 2005;**37**:617–21.

BNF for Children 2006, second annual edition

In a single resource:

- ▶ guidance on drug management of common childhood conditions
- ▶ hands-on information on prescribing, monitoring and administering medicines to children
- ▶ comprehensive guidance covering neonates to adolescents

For more information please go to bnfc.org.