



Possibilities of nontoxic autonomous thyroid nodules treatment by percutaneous ethanol injection

Mogućnosti lečenja netoksičnih autonomnih čvorića tiroideje perkutanom ubrizgavanjem etanola

Zoran Andjelković*, Snežana Kuzmić-Janković*, Dragan Pucar†, Ivan Tavčar*, Tamara Dragović*

Military Medical Academy, *Clinics of Endocrinology, †Institute of Nuclear Medicine, Belgrade, Serbia

Abstract

Background/Aim. According to the current principles, autonomous functional thyroid nodules are treated by surgery or by radioiodin therapy. Ultrasound guided percutaneous ethanol injection into solid tumors of the soft tissues was a starting point in attempts to treat the thyroid nodules by the same method. The aim of the study was to assess the efficiency of percutaneous injection in treating solitary, nontoxic, autonomous thyroid nodules of up to 15 mL volume. **Methods.** In 25 patients with solitary nontoxic autonomous thyroid nodules diagnosed by technetium-99m scanning as an intensive area having a complete supremacy in the paranodal tissue, an ultrasound guided percutaneous ethanol injection was applied. The procedure was carried out repeatedly once a week until the reduction in nodule size to 50% of the initial size was achieved. **Results.** An average size of the nodule before curing was 9.68 ± 5.01 mL. An average quantity of the injected ethanol was 9.52 ± 5.08 mL, ie 1.06 ± 0.48 mL/mg of the tissue. The regression of the nodule size in the successfully ($\Delta\text{vol}\%$ u = $-57.09 \pm 13.75\%$, $p < 0.001$) and partly successfully cured

($\Delta\text{vol du} = -48.45 \pm 14.35\%$, $p < 0.05$) was statistically significant compared to the size before the treatment. After ceasing ethanol injection, 18 months later, a further size regression ($\Delta\text{vol}\% = -79.20 \pm 9.89\%$) compared to the initial one ($p < 0.001$) was noticed. Soon, after the procedure was finished, a statistically significant concentration increase of Thyroid Stimulating Hormone (TSH) was noticed compared to the initial values (0.18 ± 0.16 vs 0.34 ± 0.31 mU/L, $p < 0.01$). According to the given criteria, in two female patients satisfactory results were not achieved, but, a year later, in one of them the nodule was not seen by repeated scintigram. The number and frequency of side effects were insignificant. **Conclusion.** Repeated percutaneous ethanol injections into nontoxic solitary autonomous thyroid nodules result in disappearing of autonomy. The regression of the nodule size of more than 50% compared to its initial volume, as well as the increase in concentration of TSH for more than 50% are the signs of a successful treatment.

Key words: thyroid diseases; thyroid hormones; goiter, nodular; ethanol; ultrasonics.

Apstrakt

Uvod/Cilj. Prema sadašnjim principima, autonomni funkcionalni tiroidni nodusi leče se operativno ili terapijskom primenom radioaktivnog joda. Perkutana, ultrazvučno vođena aplikacija etanola u solidne tumore mekih tkiva bila je polazna osnova za pokušaje lečenja tiroidnih nodusa istom metodom. Cilj ovog rada bio je da se ocene terapijski efekti perkutane aplikacije etanola kod solitarnih, netoksičnih autonomnih tiroidnih nodusa zapremine do 15 mL. **Metode.** Kod 25 bolesnika sa solitarnim netoksičnim nodusima koji se scintigrafski (tehnecijum 99m) intenzivnije prikazuju i potpuno suprimiraju paranodalno tkivo, uz pomoć ultrazvuka perkutano je aplikovan etanol.

Procedura je ponavljana u sedmičnim intervalima dok nije ostvarena redukcija veličine nodusa od 50% u odnosu na početnu vrednost. **Rezultati.** Prosečna veličina nodusa pre lečenja iznosila je $9,68 \pm 5,01$ mL. Prosečna količina aplikovanog etanola iznosila je $9,52 \pm 5,08$ mL, odnosno $1,06 \pm 0,48$ mL/mg tkiva. Regresija veličine nodusa kod uspešno ($\Delta\text{vol}\%$ u = $-57,09 \pm 13,75\%$, $p < 0,001$) i delimično uspešno lečenih ($\Delta\text{vol du} = -48,45 \pm 14,35\%$, $p < 0,05$) bila je statistički značajna u odnosu na veličinu pre lečenja. Po prestanku aplikacija etanola, nakon 18 meseci uočena je dalja regresija veličine nodusa ($\Delta\text{vol}\% = -79,20 \pm 9,89\%$) u odnosu na početnu ($p < 0,001$). Neposredno nakon završene procedure registrovan je statistički značajan porast koncentracije tireostimulirajućeg hormo-

na (TSH) u odnosu na početne vrednosti ($0,18 \pm 0,16$ vs $0,34 \pm 0,31$ mU/L, $p < 0,01$). Prema zadatim kriterijumima kod dve bolesnice nisu ostvareni zadovoljavajući efekti lečenja, s tim što se kod jedne, nakon godinu dana, na ponovljenom scintigramu nodus više nije prikazivao. Broj i učestalost neželjenih efekata bio je zanemarljivo mali.

Zaključak. Ponavljane perkutane aplikacije etanola u netoksične solitarne autonomne noduse štitaste žlezde do-

vode do isčezavanja autonomije. Regresija veličine nodusa za više od 50% u odnosu na početni volumen, kao i porast koncentracije TSH za više od 50%, pokazatelji su uspešnog ishoda lečenja.

Ključne reči:
tireoidna žlezda, bolesti; tireoidna žlezda, hormoni; gušavost; etanol; ultrazvuk.

Introduction

Solitary autonomous functional thyroid nodules (AFTN) are parts of thyroid parenchymas which in functional and in the sense of controlling growth act separately from the regulatory action of hypophysis, *ie* thyroid stimulating hormone (TSH). Laboratory criterion for diagnosing is an inability to suppress the function of nodules by suppressive doses of thyroid hormones. At the same time, the suppressed paranodal tissue has retained the ability to answer the stimulation by exogenous giving TSH. Unlike toxic ones, nontoxic nodules have normal serum levels of thyroid hormones.

According to the current principles, toxic nodules are treated surgically or with therapeutic application of radioactive (RA) iodine. The need for curing the nontoxic AFTNs is based on the observation that most of the ill have subnormal TSH levels and, hence, subclinical hyperthyreosis. On the other hand, taking larger quantities of iodine, which occurs when giving iodine contrast media, the drugs containing iodine, or when eating food rich in iodine, multiplies the possibility of evolution of nontoxic nodules into the toxic ones.

The results achieved by the use of ethanol in treatment of hepatocellular carcinomas² and benign cysts in the thyroid gland³ were a starting point for the attempts to cure the autonomous nodules by the same method. The procedure of percutaneous ethanol injection (PAE) into the nodules of thyroid gland was promoted at the beginning of the 1990s. Then, there were the first results published of treating eight patients in this way in whom the regression in nodules size and the disappearance of autonomy⁴ were achieved, regardless a small number of ethanol injections. Later observations of a few tenths to over a hundred patients who were followed during long intervals (4–8.5 years) proved good effects of curing. In the largest number of the cured, PAE led to a complete or a partial curing, with a very small number of recidives. In a certain number of patients (about 12%), mainly with toxic nodules, there were no results of curing^{5–7}.

In an attempt to contribute to the achievements which would make this method generally accepted we started with the fact that there was not a single study with a selection of patients regarding the autonomy level, as well as that most studies included heterogeneous groups of patients with nodal, polynodal, most often toxic nodules of various sizes.

The aim of this study was to estimate therapeutical effects of 15 mL percutaneous ethanol injection in patients with nontoxic, solitary AFTNs, which most often occur in clinical practice.

Methods

The study included 25 patients with solitary nodules which appeared more intense on scintigraphy (Te-99m) and had a complete supremacy in paranodal tissue. According to serum concentration of thyroid hormones and TSH, the patients with toxic nodules were excluded. By cytological analysis of aspirates from nodules any doubts of malignancy were eliminated.

A Hewlett Pacard apparatus with a linear probe of 7.5 MHz was used for echotomographic estimation and controlling the injection. The volume of nodules was calculated according to the formula for ovoid: $V = \pi/6 \times A \times B \times C$ (A – craniocaudal, B – anteroposterior, C – mediolateral nodule diameter) and it was expressed in millilitres, *ie* milligrams of tissue. The amount of the injected ethanol per seance was not determined in advance, but ethanol was injected up to the point of perfusion and not more than 2/3 of the visible surface of the nodule. Color Doppler was used to direct the injection into the areas with the largest number of exposed capillaries. The quantity of ethanol determined in this way was expressed in mL of ethanol/mL (mg) of the nodule tissue. The injections were done in the outpatient department, repeatedly, at intervals of once a week.

With the aim to estimate the effects, control scintigraphy was carried out on condition that the following three criteria were fulfilled: regression of nodule volume to at least 50% compared to the initial one; significantly changed echotomographic structure of the nodule with the earlier hypoechographic fields disappearing; when not a single exposed capillary within the nodule could be seen on colour Doppler.

The effects of treatment were defined as: successful (s), partly successful (ps), and unsuccessful (u), the scintigraphic finding being a determiner. Criteria for estimating success of treatment were: disappearance of all clinical manifestations of the illness; increase in concentration of TSH for at least 50% compared to its level before treatment; decrease in nodule volume for 50% compared to the initial one; scintigraphic finding on which the earlier suppressed paranodal tissue is completely shown (Figure 1 a, b). Partly successful: the patients with three of the four formerly mentioned criteria fulfilled. Unsuccessful: only two of the four mentioned criteria fulfilled.

All immediate side effects were noticed, as well as their persistence. The examination was carried out according to the principle of prospective clinical study. All the patients were introduced to the procedure and the aim of treatment, and only those who agreed to be treated on this way were in-

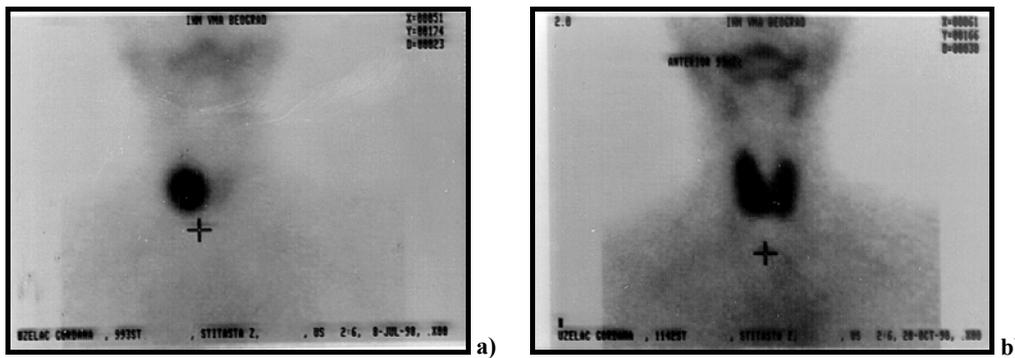

Fig. 1 – Scintigraphic findings: a) appearance before and b) after the successful treatment with percutaneous ethanol injection

cluded in the study. The criterion for excluding the patients was their own decision.

All the results in tables were shown as an average value \pm standard deviation ($\bar{x} \pm SD$). Depending on the distribution of features, statistical importance among the groups was estimated by the Student's *t*-test or by the Mann-Whitney *U*-test. Comparison of the frequencies, depending on their location, was made by using χ^2 -test or by Kolmogorov-Smirnov test. Connection with various features was tested by using the Pearson's correlation quotient. A statistically significant difference in the groups was defined on the three levels of possibilities: $p < 0.05$; $p < 0.01$ and $p < 0.001$.

Results

The procedure was applied on 25 patients (23 women and 2 men), 19–76 (47.18 \pm 16.3) years of age. An average nodule volume before treatment was 9.68 \pm 5.01 mL. As for echo structure, 64% (16/25) of those being cured had a clearly parenchymatous structure, while 36% (9/25) had nodules with the signs of cystic degeneration. Regardless echo structure, all the nodules showed diffusional accentuation of vascularisation.

An average quantity of the injected ethanol was 9.52 \pm 5.08 mL *ie* 1.06 \pm 0.48 mL/mg of tissue. Injection rate was 4 to 12 applications.

The regression of nodules was expressed in percents of nodules diminishing at the end of treatment compared to

their initial volume (Δvol %). In all the patients, a statistically significant diminishing of nodules volume was achieved, being slightly larger nodules with the signs of cystic degeneration (Table 1).

As for the results, the successfully ($\Delta vol\% s = -57.09 \pm 13.75\%$, $p < 0.001$) and partly successfully cured ($\Delta vol ps = 48.45 \pm 14.35\%$, $p < 0.05$) showed a statistically significant difference in diminishing as compared to nodules volume before the treatment. Although the successfully cured, compared to the partly successfully cured ones, showed a higher level of volume diminishing, this difference was not statistically significant. However, if nodules volumes were expressed in milliliters, we would find a higher level of nodule size regression in the successfully cured than in the partly successfully cured ones. This difference is statistically significant ($s = 3.17 \pm 1.24$ vs $ps = 3.17 \pm 1.24$ mL $p < 0.01$) (Table 2; Figures 2a, b and 3 a, b and c).

After stopping ethanol injection, all the patients were followed during the next 18 months. Control examinations were done every 6 months. Nodules volume reduction after 18 months was $\Delta vol\% = -79.20 \pm 9.89\%$ as compared to the initial one ($p < 0.001$) (Table 3).

The function of the thyroid gland was estimated by measuring the levels of thyroid hormones: triiodothyronine (T3), thyroxine (T4), TSH and thyroglobulin (Tg). The values were controlled before, immediately after finishing the procedure and after 6, 12, and 18 months following finishing the injection (Table 4, Figure 4).

Table 1

Nodules volume before and after percutaneous ethanol injection in relation to echo structure

ECHO structure	Nodules volume, $\bar{x} \pm SD$ (mL)			Δvol (%), before/after
	Before	$\leftarrow p \rightarrow$	After	
Parenchymatous	7.90 \pm 3.31	0.001	3.78 \pm 1.99	-52.08 \pm 13.69
Cyst.degener.	12.84 \pm 6.11	0.01	5.57 \pm 3.47	-55.26 \pm 16.36
<i>p</i>	< 0.05		<i>ns</i>	<i>ns</i>

ns – non significant

Table 2

Nodules volume before and after percutaneous ethanol injection in relation to outcomes of the treatment

Treatment outcome	Nodules volume, $\bar{x} \pm SD$ (mL)			Δvol (%), before/after
	Before	$\leftarrow p \rightarrow$	After	
Successfull	7.91 \pm 3.68	0.001	3.17 \pm 1.24	-57.09 \pm 13.75
Partly successfull	12.70 \pm 6.39	0.05	6.20 \pm 3.11	-48.45 \pm 14.35
<i>p</i>	<i>ns</i>		< 0.01	<i>ns</i>

ns – non significant

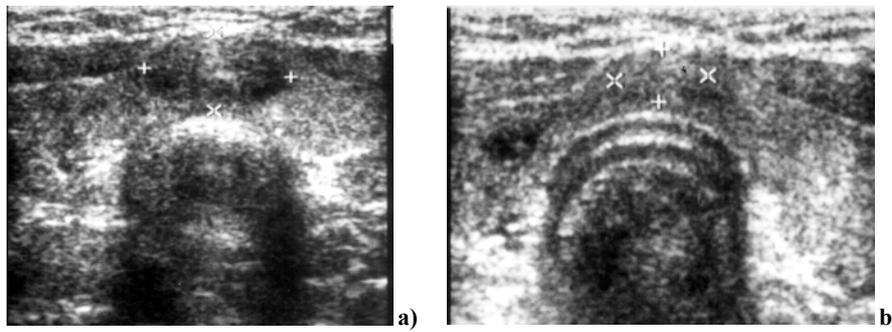

Fig. 2 – Echotomographic appearance of AFTN: a) before and b) after successful treatment with percutaneous ethanol injection

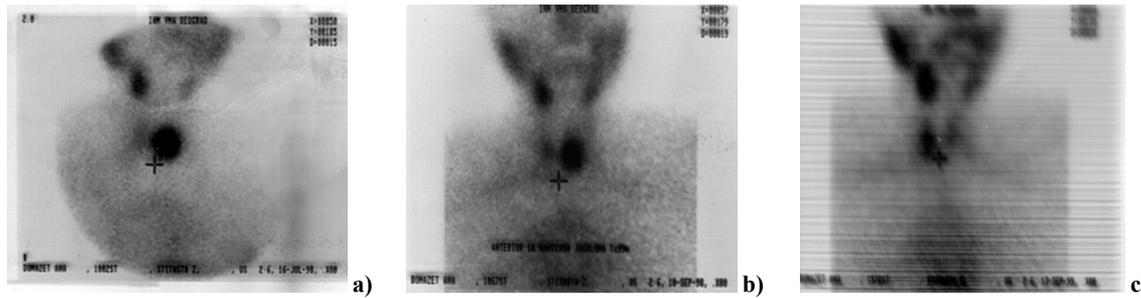

Fig. 3 – Scintigraphic appearance of a nodule in the left lobe of the thyroid before, immediately after percutaneous ethanol injection (a and b) and one year later (c)

Table 3

Nodules volume (%) at the begining and Δvol(%) during 18 month period

Time period (month)	Nodules volume (mL)	Δvol (%)
0	9.68 ± 5.01	–
6	3.55 ± 2.44 [‡]	63.00 ± 13.36
12	3.19 ± 2.21 [†]	70.70 ± 12.08
18	2.51 ± 2.51*	79.20 ± 9.89

**p* < 0.05; [†]*p* < 0.01; [‡]*p* < 0.001 in relation to the value at the begining (0)

Table 4

Function of the thyroid gland during 18 month period

Time period	Thyroid hormones levels			
	T3 (nmol/L)	T4 (nmol/L)	TSH (IJ/L)	Tg (μg/L)
Before	2.84 ± 0.97	156.32 ± 54.68	0.18 ± 0.16	62.84 ± 39.13
After	2.33 ± 0.49*	140.92 ± 31.52	0.34 ± 0.31 [†]	108.32 ± 44.70 [‡]
6 months	1.87 ± 0.40 [‡]	124.21 ± 14.96 [†]	0.69 ± 0.40 [‡]	38.49 ± 26.70 [†]
12 months	1.97 ± 0.28 [†]	128.17 ± 12.97	0.77 ± 0.44 [†]	33.50 ± 16.18 [†]
18 months	1.90 ± 0.38*	126.62 ± 15.26	1.12 ± 0.39*	25.95 ± 23.53*

**p* < 0.05; [†]*p* < 0.01; [‡]*p* < 0.001 in relation to levels at the begining
 Normal levels: T3 = 1.2 - 2.8; T4 = 60 - 160; TSH = 0 - 4; Tg = up to 50

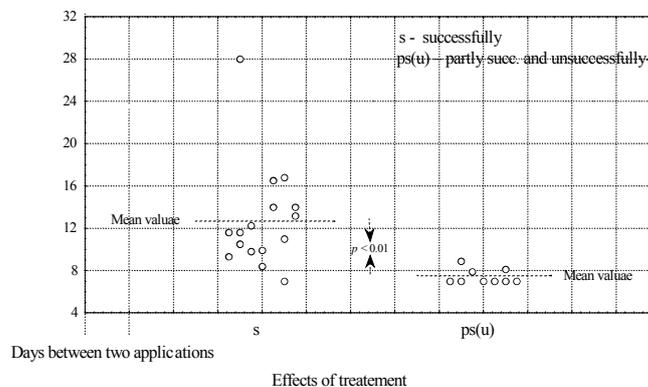

Fig. 4 – Treatment success in relation to the number of days between the two applications of etanol

Discussion

Autonomous thyroid nodules represent 5%–10% of all palpable or in other ways recognisable thyroid nodules. There are a few phases in the development of AFTN. First, there appears a functional nodule without an autonomy. In its further evolution it can grow into an autonomus hyperfunctional or toxic thyroid nodule. In the controlled, prospective clinical studies it is shown that after a 5-year follow up, 15%–20% of the autonomous nodules larger than 3 cm become toxic^{8,9}, and that they are treated with either surgery or therapeutical application of RA iodine. In treatment nontoxic AFTN is still a subject of discussion, with a number of objections. The opposite attitudes are problematic promoting either clinical following or surgical treatment. Those who are for clinical following base their attitude on the fact that only a small number of AFTNs evaluate into the toxic ones, as well as that the possibility of malignancy is slight^{10,11}.

During the last 20 years or so, ultrasound guided percutaneous ethanol injection has become a successful way of curing both malignant and benign soft tissue tumors. The principle of treatment is based on the knowledge that after injecting ethanol regularly spreads within the tumor lesion by diffusion and, then, it causes an inactivity of the oxidative enzymes, dehydration of the cells, denaturation of proteins, venous microthrombosis and coagulation necrosis followed by fibrosis¹². The surrounding tissue is saved since it appears that ethanol stays within the tumor lesion. The first reports of positive effects refer to local ethanol injection into hepatocellular carcinomas derived from cirrhosis of the liver². Inactivation of parathyroid adenomas by ethanol appeared to be successful in an important number of those having primary hyperparathyroidism and, in some cases, after an unsuccessful surgical exploration, it can be the only possible choice of treatment^{13,14}. Sclerosing of benign cystic nodules in the thyroid gland has been used for a long time, and there are more and more proofs of reduction in its size and therapeutical efficiency of PAE in the treatment of benign solid nodules¹⁵.

Percutaneous ethanol injection was introduced into clinical practice by Livraghi et al.¹⁶ in 1990. It was shown then that regression in nodule size, followed by disappearance of autonomy, was achieved, despite a small number of ethanol injections. Later examinations of a larger number of patients who were followed over longer time intervals proved positive effects of this way of curing with only a slight number of complications⁵⁻⁷. It was also shown that subclinical hyperthyreosis was corrected in all, while the manifested one was cured in 52%–80% of patients, with only a slight number of recidives. The achieved nodule size regression was from 21% to 88% compared to the initial size.

In our group of patients there were 16 (64%) successfully treated, 7 (28%) partly successfully treated, while in 2 (8%) patients the treatment had no effect. Despite the fact that the criteria for estimation success in the results were very strict, looking for the reasons for such results we started with the question whether nodule volume had an effect on the results of treatment. The attitudes concerning the connection between nodule size and the results of treatment, ac-

ording to the current knowledge, are not completely unique. There prevails an attitude that nodule size only partly affects the results of treatment. Best results were achieved in nontoxic AFTN the volume of which was not bigger than 10–13 mL¹⁶⁻¹⁸. Average nodule volume in our patients was 9.68 ± 5.01 mL where the cystic degenerated nodules had quite a bigger volume compared to the parenchymatous ones. Regarding the results, the nodules which were partly cured and unsuccessfully cured were bigger in comparison with the successfully cured ones. This difference, however, was not statistically significant ($\text{Vol ps} + u > \text{Vol s}$; *ns*). The cited results led to a conclusion that the nodules of smaller volumes could be cured more easily. However, by linear regressive analysis the correlation between the nodule volume and the results of treated was not proved. It was shown that the degree of nodule vascularisation had far greater importance for a successful curing. It was noticed that during the treatment, at the time of the planned ultrasound controls, the shape of vascularisation changed in that way that the blood flow gradually weakened, first within parenchyma, and later around the edge of the nodule. At the end of the procedure, in the successfully cured, both types of vascularisation completely disappeared. Together with the lower blood flow we noticed a regression in nodule size and appearance of fibrosis in parenchyma. The explanation for this could lie in the noticed occurrence that the well vascularised nodules made possible a quicker and a more regular distribution of the injected ethanol, so that even the small amounts of the injected ethanol reached evenly all the parts of nodules and caused the tissue degradation.

Reduction in nodules size was expressed in percents at the end of treatment compared to their initial volume ($\Delta\text{vol}\%$). We first noticed the good effects of ethanol injecting by the signs of reducing in nodules volume, and we also took into consideration the personal sensation of the patients at control examinations. Size regression represents the occurrence about which there is the smallest number of disagreements in the literature. There is a generally accepted attitude that the direct effect of ethanol is first to be recognised according to the nodules size reduction which, depending on the duration of the follow-up, was from 20%¹⁹ even up to 81%–93%^{20,21} compared to their initial size. Does $\Delta\text{vol}\%$ have an effect on the results of treatment? Similar to some other authors²⁰, by following our patients we noticed that nodules with the positive results of curing had a bigger $\Delta\text{vol}\%$ in comparison with the nodules with the partly successful and unsuccessful results of treatment. We started with the supposition that if a greater size reduction was achieved during therapy there was a greater possibility of getting positive results of curing. We checked our supposition by linear regressive analysis and proved a linear correlation between the degree of regression and the nodule size and, hence, the success of curing ($r = -0.2594$, $p < 0.05$). Despite the proved linear correlation between the degree of regression and nodule size and the success of curing, comparisons within the group offered us some interesting ideas and conclusions. Out of 25 patients, 16 (64%) were successfully cured, 7 (28%) were partly successfully cured and 2 (8%)

were unsuccessfully cured. After comparing $\Delta vol\%$ of the successfully cured with the partly successfully and unsuccessfully cured there was found no statistically significant difference. Looking for the reasons of curing to be successful in some patients, but partly successful or unsuccessful in other we analysed some characteristics of nodules and the curing procedures. Nodules in the subgroup of the successfully treated were of smaller dimensions compared to the unsuccessfully treated but this difference was not statistically significant. So, we could not accept nodule size as a reason for the unsuccessful results of curing. Both subgroups did not differ in ultrasound structure of the nodules, the ways of vascularisation, the quantity of the injected ethanol and the number of injections. A statistically significant difference was noticed in only the time intervals between the two injections. In the successfully cured, a period between the two injections was 12.7 days on average, and in the partly successfully treated and unsuccessfully treated 7.43 days ($p < 0.01$). The difference in a period between the two ethanol injections was made on purpose as the result of the first experiences during the introduction of the procedure into practical work. Namely, very early it was noticed that the nodule size regression continued even after ceasing ethanol injection. It appeared that a year following ceasing ethanol injection nodules regressed another 16% in comparison with their volume at the end of curing. We supposed that for the occurrence of a number of involutive changes, from cytochemical to fibrosal ones, a certain period of time was necessary. Having that in mind, there is a small possibility that a larger quantity of the injected ethanol would fasten, or that a smaller quantity would slow down this process which has its logical sequence, from functional to definite morphological changes. We supposed that the newly injected quantity of ethanol only perpetuated the process of degradation and continued progression towards final necrosis and replacement by a fibrotic tissue. Considering the first noticing in mind and thinking in this way, we controlled all the patients weekly, but we adjusted ethanol injection individually to a period from 2 to 3 weeks, giving chance to the previously injected ethanol to do its function of destruction. We followed our patients 18 months after finishing the treatment. Despite stopping ethanol injections, further regression in size was noticed, which proved the cited suppositions and conclusions.

In the patient with the results of curing initially defined as unsuccessful, with already described clinical findings, after a year, during repeated scintigraphy, the nodule was not visible any more. We suppose that quite probably, after a period of time, in all the patients who were partially treated (as they were classified at the end of ethanol injection), the results of scintigraphy approved the disappearance of the autonomy.

By observing the thyroid gland function, an increase in TSH was noticed as a sign of autonomy disappearance, and as the proof of a successful treatment. The values of Tg immediately after the end of curing showed an increase in value which we considered was due to degeneration in nodule tissue. In the later course, with the development of fibrosis and regression of the size, Tg values lowered, too.

Carrying out PAE is primarily based on the skill and experience of the doctor who applies the procedure which, to some extent, causes the appearance and content of side effects. Some of them, such as pain, overflowing of the thyroid hormones into circulation, and the development of thyroid antigen are justifiably present and are the consequence of a direct contact of ethanol with the nodule tissue. In our series of patients, the side effects of the procedure were milder and did not disturb further carrying out or possible ceasing of therapy. The degree of discomforts that appeared and the definition of the efficiency of treatment were estimated on the basis of the questionnaire which was filled in by the patients at the end of therapy, and their intensity was ranged by the index from 1 to 5. In 91.3% of the treated patients there was pain and burning at the site of injection of an average intensity of 2.7 index points. In nearly one half of the treated (43.47% to 52.17%) pain spreaded to the jaw, shoulder, chest and ear, and it was marked with the index from 1.08 to 1.26. The appearance of local and/or projected pain, as it can be seen, represents an inevitable manifestation of the procedure. Luckily, these manifestations which can, to some extent, complicate the procedure, had a very weak intensity. Nearly 10% of the treated did not feel pain, or, what was more likely, they did not consider it an important side effect. It seems that the intensity of pain and its eventual further spreading mostly depend on the location of the nodule, its ultrasound structure and its vicinity to the thyroid capsule. Pain was less severe in cystically degenerated nodules compared to the ones with parenchymal structure, but it became more intense as the number of injections grew and with the appearance of sclerosis within the nodule. Then, it was practically impossible to prevent overflowing of even small quantities of ethanol extranodally. Thyroid capsule seems to be the best innervated part of the thyroid since curing nodules in its vicinity was most painful, and pain always spreaded away, most often as far as the temporomandibular joint and ear. In nodules localized quite near the lower pole of the thyroid lobe propagation of pain went along the middle chest or into shoulder. The mentioned discomforts were temporary and mainly lasted short. Thus, in 86.9% of the treated the discomforts were present for only a few hours after injection while in 13.1% of patients they prolonged until the next day. A slight number of patients reported having difficulty with moving their neck, an occiput headache and a temporary sense of slackening of vigour, as described by other authors.

Conclusion

It can be concluded that repeated percutaneous ethanol injections into nontoxic solitary autonomous thyroid nodules lead to autonomy disappearance. Regression in nodule size for more than 50% as compared to the initial one, as well as the growth of concentration of TSH for more than 50% are the signs of success in therapy. Nodule size does not affect either the result of curing or the quantity of the injected ethanol. Side effects of the procedure are rare and directly depend on the experience of the doctor carrying out the procedure.

R E F E R E N C E S

1. *Hamburger JI*. Solitary autonomously functioning thyroid lesions. Diagnosis, clinical features and pathogenetic considerations. *Am J Med* 1975; 58(6): 740–8.
2. *Bastid C, Azar C, Sabel J*. Ultrasound guided percutaneous ethanol treatment of hepatic neoplasms: a therapeutic alternative in the nineties. *Ultrasound Med Biol* 1995; 21(1): 129–31.
3. *Verde G, Papini E, Pacella CM, Gallotti C, Delpiano S, Strada S*, et al. Ultrasound guided percutaneous ethanol injection in the treatment of cystic thyroid nodules. *Clin Endocrinol (Oxf)* 1994; 41(6): 719–24.
4. *Livraghi T, Paracchi A, Ferrari C, Bergonzzi M, Garavaglia G, Raineri P*, et al. Treatment of autonomous thyroid nodules with percutaneous ethanol injection: preliminary results. Work in progress. *Radiology* 1990; 175(3): 827–9.
5. *Monzani F, Caraccio N, Goletti O, Casolaro A, Lippolis PV, Cavina E*, et al. Treatment of hyperfunctioning thyroid nodules with percutaneous ethanol injection: Eight years' experience. *Exp Clin Endocrinol Diabetes* 1998; 106(Suppl 4): S54–8.
6. *Tarantino L, Francica G, Sordelli I, Sperlongano P, Parmeggiani D, Ripa C*, et al. Percutaneous ethanol injection of hyperfunctioning thyroid nodules: long-term follow-up in 125 patients. *AJR Am J Roentgenol* 2008; 190(3): 800–8.
7. *Tarantino L, Giorgio A, Mariniello N, de Stefano G, Perrotta A, Aloisio V*, et al. Percutaneous ethanol injection of large autonomous hyperfunctioning thyroid nodules. *Radiology* 2000; 214(1): 143–8.
8. *Hamburger JI*. Evolution of toxicity in solitary nontoxic autonomously functioning thyroid nodules. *J Clin Endocrinol Metab* 1980; 50(6): 1089–93.
9. *Fumarola A, Sciacchitano S, Danese D, Andreoli M*. The autonomous nodule. Clinical aspects. *Minerva Endocrinol* 1993; 18(4): 147–54. (Italian)
10. *Terzioğlu T, Tezelman S, Onaran Y, Tanakol R*. Concurrent hyperthyroidism and thyroid carcinoma. *Br J Surg* 1993; 80(10): 1301–2.
11. *Mizukami Y, Michigishi T, Nonomura A, Yokoyama K, Noguchi M, Hashimoto T*, et al. Autonomously functioning (hot) nodule of the thyroid gland. A clinical and histopathologic study of 17 cases. *Am J Clin Pathol* 1994; 101(1): 29–35.
12. *Crescenzi A, Papini E, Pacella CM, Rinaldi R, Panunzi C, Petrucci L*, et al. Morphological changes in a hyperfunctioning thyroid adenoma after percutaneous ethanol injection: histological, enzymatic and sub-microscopical alterations. *J Endocrinol Invest* 1996; 19(6): 371–6.
13. *Karstrup S, Holm HH, Glenthoj A, Hegedus L*. Nonsurgical treatment of primary hyperparathyroidism with sonographically guided percutaneous injection of ethanol: results in a selected series of patients. *AJR Am J Roentgenol* 1990; 154(5): 1087–90.
14. *Cappelli C, Pelizzari G, Pirola I, Gandossi E, De Martino E, Delbarba A*, et al. Modified percutaneous ethanol injection of parathyroid adenoma in primary hyperparathyroidism. *QJM* 2008; 101(8): 657–62.
15. *Zingrillo M, Collura D, Ghiggi MR, Nirchio V, Trischitta V*. Treatment of large cold benign thyroid nodules not eligible for surgery with percutaneous ethanol injection. *J Clin Endocrinol Metab* 1998; 83(11): 3905–7.
16. *Livraghi T, Paracchi A, Ferrari C, Reschini E, Macchi RM, Bonifacino A*. Treatment of autonomous thyroid nodules with percutaneous ethanol injection: 4-year experience. *Radiology* 1994; 190(2): 529–33.
17. *Di Lelío A, Rivolta M, Casati M, Capra M*. Treatment of autonomous thyroid nodules: value of percutaneous ethanol injection. *AJR Am J Roentgenol* 1995; 164(1): 207–13.
18. *Ferrari C, Reschini E, Paracchi A*. Treatment of the autonomous thyroid nodule: a review. *Eur J Endocrinol* 1996; 135(4): 383–90.
19. *Paracchi A, Ferrari C, Livraghi T, Reschini E, Macchi RM, Bergonzzi M*, et al. Percutaneous intranodular ethanol injection: a new treatment for autonomous thyroid adenoma. *J Endocrinol Invest* 1992; 15(5): 353–62.
20. *Monzani F, Goletti O, Caraccio N, Del Guerra P, Ferdeghini M, Pucci E*, et al. Percutaneous ethanol injection treatment of autonomous thyroid adenoma: hormonal and clinical evaluation. *Clin Endocrinol (Oxf)* 1992; 36(5): 491–7.
21. *Nakada K, Katoh C, Kanegae K, Tsukamoto E, Itob K, Tamaki N*. Percutaneous ethanol injection therapy for autonomously functioning thyroid nodule. *Ann Nucl Med* 1996; 10(2): 171–6.

Received on February 23, 2010.

Accepted on March 1, 2010.