

# Pneumoscotum: report of two different cases and review of the literature

Giovanni Cochetti<sup>1</sup>  
Francesco Barillaro<sup>1</sup>  
Emanuele Cottini<sup>1</sup>  
Francesco D'Amico<sup>1</sup>  
Alberto Pansadoro<sup>1</sup>  
Solajd Pohja<sup>1</sup>  
Andrea Boni<sup>1</sup>  
Roberto Cirocchi<sup>2</sup>  
Veronica Grassi<sup>2</sup>  
Rosa Mancuso<sup>1</sup>  
Elisa Silvi<sup>1</sup>  
Katifenia Ioannidou<sup>1</sup>  
Maria Giulia Egidì<sup>1</sup>  
Giulia Poli<sup>1</sup>  
Ettore Mearini<sup>1</sup>

<sup>1</sup>Department of Surgical and Biomedical Science, Institute of Urological, Andrological Surgery and Minimally Invasive Techniques, University of Perugia, Terni, Italy;  
<sup>2</sup>Department of Surgical Sciences, University of Perugia, Terni, Italy

Correspondence: Veronica Grassi  
Department of Surgical Sciences,  
University of Perugia, Str Tristano di  
Joannuccio, I, 05100 Terni, Italy  
Tel +39 07 4420 5459  
Email veronicagrassi@hotmail.it

**Abstract:** Pneumoscotum is the term used to describe the presence of air within the scrotum and includes scrotal emphysema as well as pneumatocele. The etiology varies; in some cases, pneumoscotum may be due to life-threatening disease like pneumothorax or Fournier gangrene. Despite this, pneumoscotum is a rarely debated issue. We present two different cases of pneumoscotum and a review of the literature. The first case report is about a 29 year old male patient affected by Duchenne syndrome who showed pneumoscotum after cardiopulmonary resuscitation that was performed for asphyxic crisis and cardiovascular arrest. We carried out local puncture with an 18-gauge needle, and the pneumoscotum was successfully solved. The second case report is about a 56 year old male with pneumoscotum due to Fournier gangrene who underwent radical exeresis of all necrotic tissues and drainage. This is why most of the scrotal skin and all of the penis skin were removed; as a result, the testicles, epididymis, and cavernosa corpora were externalized. On postoperative day one, the patient was feverless and underwent hyperbaric chamber therapy. No postoperative complications occurred. Accurate evaluation of the pneumoscotum is always needed. Despite the benign course of most of the clinically evident pneumoscotum cases, this condition should never be underestimated.

**Keywords:** cardiopulmonary resuscitation, Fournier gangrene, pneumoscotum, spontaneous causes, traumatic causes

## Introduction

Pneumoscotum is the term used to describe the presence of air within the scrotum. The incidence of pneumoscotum is not clear, and probably the real incidence is underestimated because the condition is often not reported. Pneumoscotum includes scrotal emphysema as well as pneumatocele. Scrotal emphysema is palpable and typically shows clinical signs such as swelling of the scrotum and palpable crepitus. Pneumatocele is not palpable because the air is present within the tunica vaginalis of the testicle.<sup>1</sup> Intrascrotal gas may not manifest as crepitus or as classic subcutaneous emphysema but more often may appear as diffuse swelling and, eventually, edema. The lack of subcutaneous emphysema in pneumoscotum may be due to gas tracking along the transversalis fascia, which forms the innermost layer of the covering of the spermatic cord.<sup>2</sup> The etiologies vary; in some cases pneumoscotum may be due to a life-threatening disease, such as pneumothorax or Fournier gangrene (FG). Despite this, pneumoscotum is a rarely debated issue. We present two different cases of pneumoscotum and a review of the literature.

## Case I presentation

A 29 year old male affected by Duchenne syndrome with mild left systolic dysfunction and chronical respiratory distress arrived on trans-tracheostomic jet-ventilation

(continuous positive airway pressure [CPAP]: inspiratory pressure [PI] 20 cm H<sub>2</sub>O; positive end-expiratory pressure [PEEP] 3 cm H<sub>2</sub>O; breathing rate [BR] 13 breaths/minute; inspiratory time [TI] 1–2 seconds) and was admitted to our emergency room for cyanosis, asphyxic crisis, and cardiovascular arrest due to the obstruction of the tracheostomic tube by necrotic tissue after home care substitution. The patient underwent cardiopulmonary resuscitation with success. After this maneuver, pneumoscrotum occurred. At the time of the clinical examination, massive subcutaneous emphysema had spread through the anterior wall of the abdomen to the scrotum, where pneumoscrotum was evident. An electrocardiogram taken after the resuscitation showed sinus tachycardia with aspecific abnormalities of the repolarizing phase. The high resolution X-ray computed tomography scan of the chest showed a marked ectasia of the trachea, in correspondence with the endotracheal tube, with thin fluid level in the context; a basal pneumothorax on the left base with major thickness of 28 mm and a secondary 7 mm flap of apical pneumothorax on the right side were also highlighted. Apical emphysematous blebs of the left lung and scar tissue were also present. Pneumoperitoneum was evident. A flap allowed air to diffuse through the abdominal wall to the scrotum bilaterally; this resulted in pneumoscrotum (Figure 1). We carried out local puncture with an 18-gauge needle, and the pneumoscrotum was successfully resolved. The patient died 2 days after the resuscitation from acute respiratory distress syndrome due to the progression of the Duchenne syndrome.



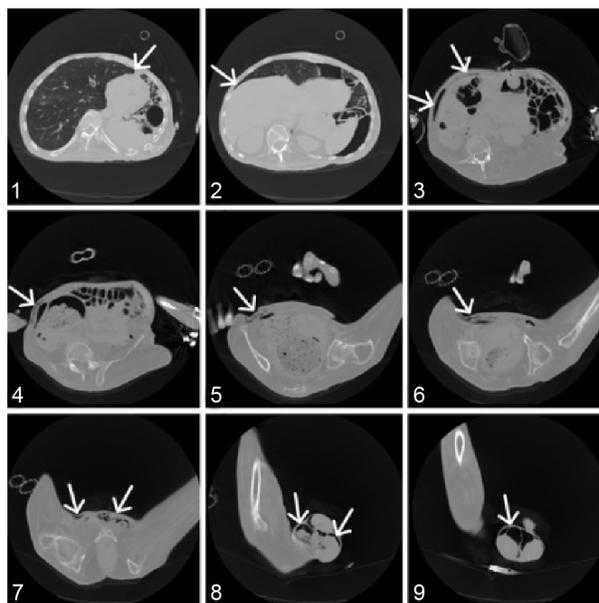

**Figure 1** Computed tomography scans of pneumoscrotum in the patient in case report 1. **Note:** The arrows show the air-path of the pneumoscrotum.

## Case 2 presentation

A 56 year old male patient was referred to the emergency room of our hospital with a fever (39°C), scrotal swelling, necrotic areas of the scrotum, and penis skin swelling from necrosis. During a clinical exam, it was discovered that an irreducible, bilateral, tension pneumoscrotum associated with edema of the scrotum and the penis had developed. The patient did not report pain. The patient was also affected by severe diabetes mellitus with poor medical control due to the patient's low compliance. Cultural specimens of blood, urine, and dermal surfaces were collected, and the blood was analyzed. The leucocyte count was  $14.29 \times 10^3/\text{mm}^3$ ; 87% of the leukocytes were neutrophils and 2.9% were basophils. The concentration of hemoglobin was 8.9 g/dL, and the concentration of glucose was 247 mg/dL. Sodium was 134 mEq/L. Serum creatinine was 2.24 mg/dL with an estimated glomerular filtration rate of 32.36 mL/min. Inflammation markers were collected, too. The erythrocyte sedimentation rate was 120 mm/h. The concentration of pseudocolinesterase was 4,187 units/L, and the concentration of procalcitonine was 13.79 ng/mL. The C-reactive protein concentration was 30.23 mg/dL. The cultural specimen of urine was negative. The specimen of the dermal surface was positive for *Staphylococcus warneri*. The diagnosis of FG was done, and 6 hours later the patient underwent surgical toilet with antibiotic therapy including trimethoprim–sulfamethoxazole, meropenem, tigecycline, and an antimycotic prophylaxis with micafungin (Figure 2). We performed radical debriding of all necrotic tissues and drained the pus. For this purpose, the most of scrotal skin and all of the penis skin were removed; this procedure externalized the testicles, epididymis, and cavernosa corpora (Figure 3). A second procedure within 48 hours was not necessary because of the adequacy of the initial debridement. On the first postoperative day, the fever disappeared, and the patient was transferred to another hospital in order to undergo hyperbaric chamber therapy. No postoperative complications occurred. After 1 month, the patient was in good health without progression of necrotic areas or signs of local or systemic infection. As of this writing, the patient is undergoing reconstructive surgery of the scrotum wall. Written informed consent was obtained from this patient for the publication of this case report and the accompanying images.

## Discussion

The most common causes of pneumoscrotum include traumatic factors, such as thoracic trauma, and iatrogenic factors, such as the colonic perforation after endoscopic polypectomy.



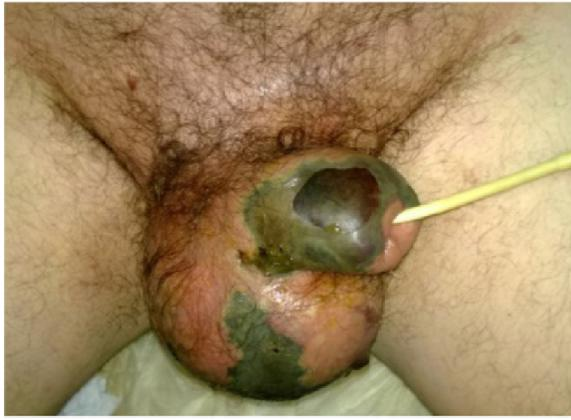

**Figure 2** Necrotic tissues of the patient in case report 2.

Pneumosrotum is also due to spontaneous causes including spontaneous pneumothorax, perforation of hollow abdominal organs, and gas-producing bacterial infections.<sup>2</sup> Three pathophysiological mechanisms may explain pneumosrotum. One is that the infection could be caused by gas-producing bacteria, which cause the diffusion of air through the subcutaneous tissues (eg, FG) or the direct access of the air to the scrotum. Another mechanism could include the presence of an air layer in the abdominal hollow; this air could spread by diffusion



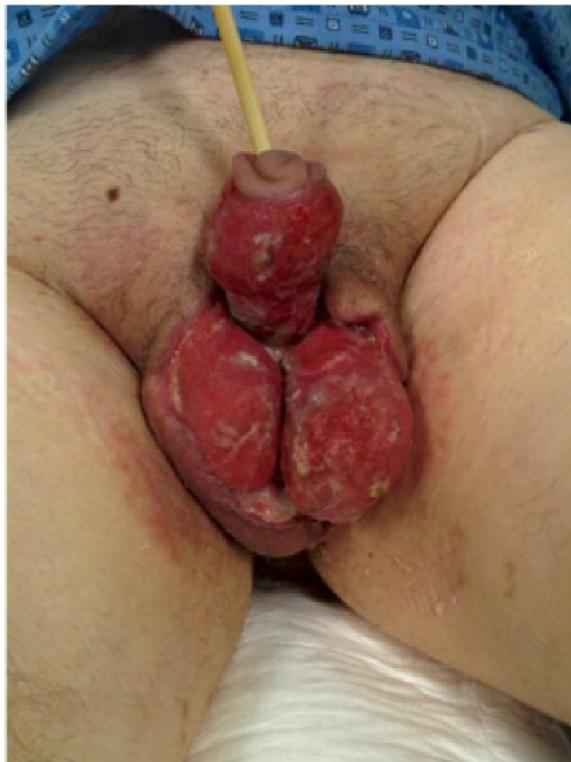

**Figure 3** For the patient in the second case report, most of the scrotal skin and all of the penis skin were removed; this externalized the testes, epididymides, and cavernosa corpora.

through the fascial planes or across different peritoneal defects into the scrotum. An embryological defect of the processus vaginalis is present in 15%–30% of the male adults and in 60% of the infants. This anatomy is generally the result of visceral perforations either in a case of spontaneous perforation due to infections or in a case of iatrogenic perforation. Colonic perforation secondary to operative colonoscopy is uncommon, and its reported incidence range is 0.073%–2.14%.<sup>3,4</sup> The third possible mechanism is the air spreading from the lungs due to pneumothorax, pneumomediastinum, or thoracic traumas. In the case of pneumothorax, the air disseminates through Camper's fascia and Scarpa's fascia up to the scrotum via a connective tissue across the abdominal segments. The superficial and deep fascial planes of the Camper's and Scarpa's fascia are distinct in the abdomen but fuse at the corona of the penis, where they form the Colles fascia; even in the testicles, they blend together and generate the Dartos' fascia. Pneumomediastinum, too, may cause air to spread through periesophageal and periaortic fascial planes and then to the diaphragmatic hiatus, where air is allowed direct access into the perinephric space and can cause pneumoretroperitoneum. The air can diffuse through the inguinal canal and along the spermatic fascia to the scrotum. Lastly, the sternocostal margin of the diaphragm may allow the diffusion of an air layer to the abdominal hollow and pelvis through direct communication. The first case of pneumosrotum was described in 1912 after a nephrostomy.<sup>5</sup> Until now, few cases have been reported to be caused by pathological, traumatic, or iatrogenic processes. A systematic bibliographic research from January 1972 until December 2013 was conducted in PubMed and Scopus. Two authors (GC, FB) independently performed online bibliographic searches in order to identify titles and abstracts of interest. Full texts of relevant articles were further assessed for inclusion in this study. In this way we included 58 articles. To our knowledge, 59 cases of pneumosrotum were described (Table 1). Traumatic and iatrogenic causes accounted for 66% of all pneumosrotum cases (39 cases out of 58 total). Spontaneous causes accounted for 29% (17 of 58), and the reasons for the remaining 5% (3 of 58) of the reviewed cases are unknown (Figure 4). By themselves, the endoscopic colonic procedures and the abdominal endoscopy accounted for 32% (13 of 39) of all the reported cases of pneumosrotum caused by iatrogenic complications. Laparotomic surgery accounted for 15% (6/39), and blunt chest trauma accounts for 13% (5/39) of all of the traumatic or iatrogenic cases. Chest drainage insertion affected 10% (4/39) of these cases, while thoracic surgery, laparoscopic surgery, and assisted or jet ventilation each account for 8% (3/39). Only one case of

**Table 1** The 59 reported cases of pneumoscotum from the literature search

	Author	Age	Year	Cause	Traumatic	Spontaneous
1	Lostoridis et al <sup>6</sup>	82	2013	Blunt chest trauma	X	
2	Khan and Narasimhan <sup>7</sup>	0	2012	Enterocolitis		X
3	Boumans et al <sup>8</sup>	65	2012	Cholangiography	X	
4	Wilson et al <sup>9</sup>	46	2012	Jet ventilation	X	
5	Netsch et al <sup>10</sup>	59	2012	Long term ventilation	X	
6	Hill et al <sup>11</sup>	81	2012	Jejunum perforation		X
7	Cakmak et al <sup>12</sup>	70	2011	Colonoscopy	X	
8	Silák et al <sup>13</sup>		2011	ERCP	X	
9	Khan and Akhtar <sup>14</sup>	0	2010	Abdominal perforation		X
10	Patel and Barnacle <sup>15</sup>	12	2011	Abdominal perforation		X
11	Su et al <sup>16</sup>	44	2011	Blunt chest trauma	X	
12	Toro et al <sup>17</sup>	17	2010	Perforated peptic ulcer		X
13	Akdogan et al <sup>18</sup>	66	2010	Flexible rectosigmoidoscopy	X	
14	Heiner et al <sup>19</sup>	16	2009	Blunt chest trauma	X	
15	De'Ath <sup>20</sup>	N/A	2008	Sigmoid diverticulum perforation	X	
16	Simaioforidis et al <sup>21</sup>	22	2008	Traumatic pneumothorax	X	
17	Di Capua Sacoto et al <sup>22</sup>		2008	Bilateral tension pneumotorax		X
18	Das and Tappoun <sup>23</sup>	55	2007	Duodenal ulcer perforation		X
19	Singh and Thakur <sup>24</sup>	81	2008	Colonoscopic polypectomy	X	
20	Yang et al <sup>25</sup>	66	2007	Colonic perforation		X
21	Graepler et al <sup>26</sup>	65	2007	Colonoscopic polypectomy	X	
22	Casey and Al-Dousari <sup>27</sup>		2006	Multiple chest drain insertion	X	
23	Fu et al <sup>28</sup>	52	2005	Colonoscopy	X	
24	Martínez-Ordaz et al <sup>29</sup>		2005	Colonic surgery	X	
25	Mazraany et al <sup>30</sup>		2004	Laparotomic gastrostomy	X	
26	Golpe Gómez et al <sup>31</sup>		2002	Chest trocar insertion	X	
27	Kono et al <sup>32</sup>		2002	Chest drainage insertion	X	
28	Koh and Sheu <sup>33</sup>	0	2002	Intestinal atresia		X
29	Sy et al <sup>34</sup>	2	2001	Necrotizing fasciitis		X
30	Aslan et al <sup>35</sup>	0	1999	Gastric perforation		X
31	Katkhouda et al <sup>36</sup>	N/A	1999	Laparoscopic herniorrhaphy	X	
32	Trübel et al <sup>37</sup>	0	1998	Tension pneumothorax		X
33	Raudat et al <sup>38</sup>	53	1996	Pulmonary resection	X	
34	Stavem and Høivik <sup>39</sup>		1996	Tension pneumothorax		X
35	Di Vita et al <sup>40</sup>		1996	Laparoscopic abdominal procedure	X	
36	Tan et al <sup>41</sup>		1995	Laparoscopic varicolectomy	X	
37	Wakabayashi and Bush <sup>42</sup>		1994	Blunt chest trauma	X	
38	Heimbach et al <sup>43</sup>		1993	Thoracic surgery	X	
39	Firman et al <sup>1</sup>	79	1993	Fournier gangrene		X
40	Hasel et al <sup>44</sup>		1993	Cholecystectomy	X	
41	Watson et al <sup>45</sup>		1992	Two unknown cases	N/A	N/A
42	Coppes et al <sup>46</sup>	0	1991	Meckel's diverticulum perforation		X
43	Millmond and Goldman <sup>47</sup>		1991	Chest drainage insertion	X	
44	Menzies et al <sup>48</sup>		1991	Cardiopulmonary resuscitation	X	
45	Klimach et al <sup>49</sup>		1990	Endoscopic sphincterectomy	X	
46	Garcia and Markowitz <sup>50</sup>		1987	Gastric perforation		X
47	Zikrillaev and Zikrillaev <sup>51</sup>		1985	Kidney surgery	X	
48	Redman and Pahl <sup>52</sup>		1985	Tracheal intubation	X	
49	Humphreys et al <sup>53</sup>		1984	Colonoscopy	X	
50	Andreani and Buffet <sup>54</sup>		1984	Colonoscopic polypectomy	X	
51	Bray <sup>55</sup>		1982	Pneumoperitoneum	X	
52	Fishman and Goldman <sup>56</sup>		1981	Colonoscopy	X	
53	Engelhard et al <sup>57</sup>	5	1981	Percutaneous liver biopsy	X	
54	Christenson et al <sup>58</sup>		1980	Peritoneoscopy	X	
55	Archer <sup>59</sup>		1974	Surgical thoracic emphysema	X	
56	Williams and Simmons <sup>60</sup>		1974	Perinephric abscess		X
57	Castellanos et al <sup>61</sup>		1973	Unknown	N/A	N/A
58	Dencker <sup>62</sup>		1972	Colonic anastomotic leakage	X	

**Abbreviations:** N/A, not assessed; ERCP, endoscopic retrograde cholangiopancreatography.

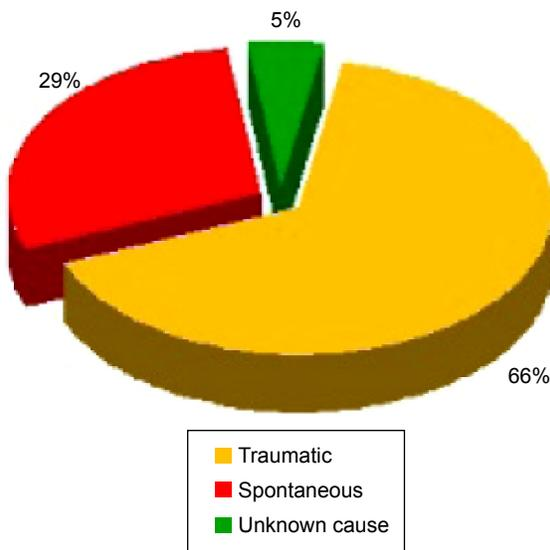

Figure 4 Etiopathogenetic classification and incidence of pneumoscrotum.

pneumoscrotum secondary to percutaneous liver biopsy was reported, which amounted to 3% in our series (Figure 5). The first case that we described is the second case of pneumoscrotum secondary to cardiopulmonary resuscitation reported in literature. In our case, the pneumothorax caused by the chest compression resulted in air diffusing via a flap through the abdominal wall to the scrotum bilaterally, as shown by the arrows in Figure 1. High quality chest compression has been emphasized to improve the survival of patients with cardiac arrest, and various skeletal injuries were reported. Rib fractures and sternal fractures were the most common skeletal injuries; rib fractures account for 13%–97% of these injuries,

and sternal fractures for 1%–43%.<sup>6–8</sup> Vertebral fractures have been seen less frequently. Pulmonary complications such as hemothorax, pneumothorax, and pneumomediastinum are infrequent but also possible. In this case, a conservative approach was carried out, and the pneumoscrotum was finally resolved. Spontaneous pneumoscrotum is reported less often in literature than is traumatic pneumoscrotum. In our series, 17 cases due to spontaneous causes were described. Of these, 46% (8/17) were due to gastroenteric perforation. Newborns presented a high incidence of pneumoscrotum due to gastric and bowel perforation. The causes were various: congestion of the bowel wall secondary to asphyxia or septicemia, trauma coincident with delivery, excessive gastric acidity, direct or indirect mechanical injury from gavage tubes or resuscitation maneuver, congenital mural defects of the gastrointestinal tract, meconium stasis, rupture of a diverticulum, and coincident central nervous system abnormalities (Figure 6). Although speculation concerning the precise etiology of these perforations is intriguing, it is of far less importance than early recognition of the condition and early and appropriate treatment. Tension pneumothorax accounted for 18% (3/17) of all cases of reported spontaneous pneumoscrotum. Tension pneumothorax preferably affects young adults; the incidence of pneumothorax is 0.16% among the entire perinatal population. Therefore, it is worth considering that spontaneous pneumoscrotum is more common among newborns, among whom the incidence of gastrointestinal infection presenting as necrotizing enterocolitis accounted for 12% (2/17) of the spontaneous pneumoscrotum cases in the literature. Necrotizing enterocolitis is the most common gastrointestinal emergency and is the reason for

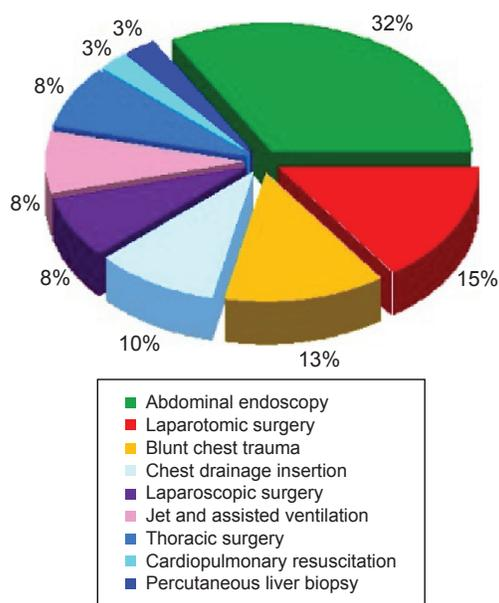

Figure 5 Causes of traumatic pneumoscrotum.

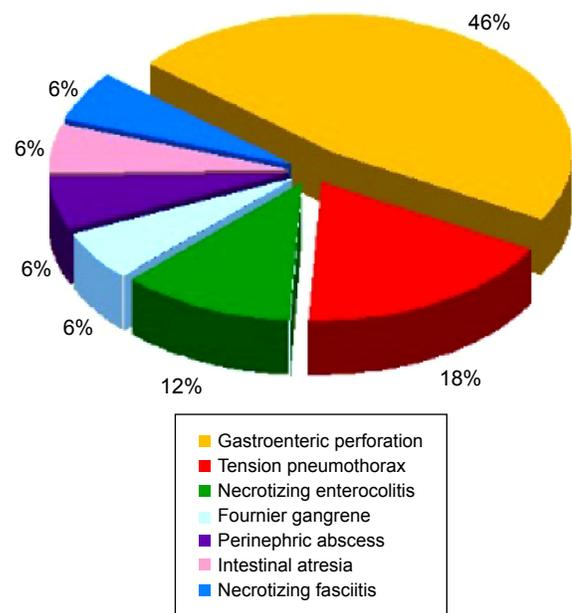

Figure 6 Causes of spontaneous pneumoscrotum.

Therapeutics and Clinical Risk Management downloaded from https://www.dovepress.com/ by 54.191.40.80 on 06-Apr-2017 For personal use only.

1%–8% of neonatal intensive care unit admissions; the mortality rate for this condition is between 20% and 40%.<sup>9</sup> The most consistent risk factors are prematurity, enteral feeding, hypoxia, and bacterial colonization.<sup>10</sup>

Other rare conditions that may occur with pneumoscrotum are the perinephric abscess, the complication of intestinal atresia, and the rare necrotizing fasciitis; each of these represented 6% of the spontaneous pneumoscrotum cases in our review because there was only one case of each described in our literature search. In our bibliographic research, we found only case reports because no other types of studies on spontaneous pneumoscrotum were available. Furthermore, there are no standardized methods to quantify the grades of the pneumoscrotum cases that are reported. We feel that pneumoscrotum is an underestimated issue; nevertheless, it is often a clinical sign of a life-threatening disease. FG was described in 6% (1/17) of the reported spontaneous pneumoscrotum cases. However, FG is a rare condition; it has an incidence of 1.6 cases per 100,000 males per year (<0.02% of hospitals admissions). The mean age of patients with FG is 50.9 years with a major difference in incidence between males and females (male: female ratio for FG is 10:1).<sup>11,12</sup> The mortality rate varies from 0% to 88% and depends on the severity of FG at the time of diagnosis. A diagnosis of FG is clinical, but blood analysis and radiological examinations may be helpful in establishing the severity and in identifying the extent of the necrotic process. In our second case, pneumoscrotum was a sequela of the bacterial infection. The management of FG was consistent with the diagnostic and therapeutic strategies reported in recent literature.<sup>11,12</sup> Prompt diagnosis and an aggressive surgical debridement with hyperbaric oxygen therapy and broad-spectrum antibiotic combinations guarantee the best outcome.

## Conclusion

In cases of pneumoscrotum, correct evaluation is needed. Some conditions such as torsion, neoplasms, epididymitis and orchitis, hydrocele, spermatocele, hematocele, hernia, and urine extravasation must be considered. Despite the benign course of most of the clinically evident pneumoscrotum cases, this condition should never be underestimated. A careful medical history that considers any thoracic or abdominal trauma or surgery, history of spontaneous pneumothorax, and recent endoscopic procedures is strongly suggested. Surgical puncture can be considered only if a correct diagnosis has been made.

## Author contributions

All authors made substantial contributions to conception and design, acquisition of data, or analysis and interpretation of

data; took part in either drafting the article or revising it critically for important intellectual content; gave final approval of the version to be published; agree to be accountable for all aspects of the work in ensuring that questions related to the accuracy or integrity of any part of the work are appropriately investigated and resolved.

## Disclosure

The authors declare that they have no conflicts of interest in this work.

## References

1. Firman R, Heiselman D, Lloyd T, Mardesich P. Pneumoscrotum. *Ann Emerg Med.* 1993;22(8):1353–1356.
2. Klimach OE, Defriend DJ, Foster DN. Pneumoscrotum following endoscopic sphincterotomy. *Surg Endosc.* 1990;4(4):230–231.
3. Ghazi A, Grossman M. Complications of colonoscopy and polypectomy. *The Surgical Clinics of North America.* 1982;62(5):889–896.
4. Lo AY, Beaton HL. Selective management of colonoscopic perforations. *J Am Coll Surg.* 1994;179(3):333–337.
5. Keyes EL. Two cases of pneumo-scrotum following nephrectomy. *Am J Urol.* 1912;8(4):68–71.
6. Losteridis E, Gkagkalidis K, Varsamis N et al. Pneumoscrotum as complication of blunt thoracic trauma: a case report. *Case Rep Surg.* 2013;2013:392869.
7. Khan RA, Narasimhan KL. Spontaneous intestinal perforation. *Ann Ital Chir.* 2012;83(5):437–439.
8. Boumans D, van Zanten RA, Schot BW. A man with painless scrotal swelling. Scrotal emphysema (pneumoscrotum). *Neth J Med.* 2012;70(4):194–198.
9. Wilson C, Green A, Bader S, Graf D. Pneumoscrotum as the presenting symptom of pneumothorax and pneumoperitoneum after jet ventilation. *Anesthesiology.* 2012;117(2):408.
10. Netsch C, Bach T, Gross AJ. [Pneumoscrotum as a consequence of long-term ventilation]. *Urologe A.* 2012;51(2):242–244. German.
11. Hill TW, Mills LD, Butts CJ. Pneumoscrotum after jejunal perforation: a case report. *J Emerg Med.* 2012;42(3):279–282.
12. Cakmak E, Koyuncu A, Yilmaz A et al. Iatrogenic pneumoscrotum after colonoscopy. *Turk J Gastroenterol.* 2011;22(4):443–444.
13. Silák J, Nemeč L, Ondrák M, Seř R. [Pneumoscrotum: uncommon sign in duodenal perforation (a case review)]. *Rozhl Chir.* 2011;90(4):237–239. Czech [with English abstract].
14. Khan YA, Akhtar J. Pneumoscrotum: a rare presentation of gastric perforation in a neonate. *APSP J Case Rep.* 2010;1(2):15.
15. Patel C, Barnacle AM. Pneumoscrotum: a complication of pneumatosis intestinalis. *Pediatr Radiol.* 2011;41(1):129.
16. Su JT, Hsia JY, Hu SY, Tsan YT, Lin TC, Wang LM. Pneumoscrotum after blunt chest trauma. *Urology.* 2011;77(1):75–76.
17. Toro A, Pulvirenti E, Di Carlo I. Pneumoscrotum due to perforated peptic ulcer previously sutured by laparoscopy. *J Laparoendosc Adv Surg Tech A.* 2010;20(4):359–361.
18. Akdogan M, Onal IK, Kurt M, et al. Pneumoscrotum associated with nontherapeutic lower gastrointestinal endoscopy. *Endoscopy.* 2010;42(Suppl 2):E7–E8.
19. Heiner JD, Skeins EC, Devita D, Litner JS. Scrotal swelling after penetrating chest trauma. *West J Emerg Med.* 2009;10(4):297.
20. De'Ath HD. Perforation of a sigmoid diverticulum presenting with a pneumoscrotum and surgical emphysema. *BMJ Case Rep.* 2008;2008:bcr0820080834.
21. Simaioforidis V, Kontos S, Fokitis I, Lefakis G, Koritsiadis S. Subcutaneous emphysema of the scrotum (pneumoscrotum) due to traumatic pneumothorax: a case report. *Cases J.* 2008;1(1):293.

22. Di Capua Sacoto C1, Bahilo Mateu P, Ramírez Backhaus M, Gimeno Argente V, Pontones Moreno JL, Jiménez Cruz JF. [Pneumoscrotum secondary to bilateral tension pneumothorax]. *Actas Urol Esp*. 2008;32(7):756–758. Spanish [with English abstract].
23. Das D, Tappouni R, Houghton R. Renal colic associated with pneumoscrotum. *Br J Radiol*. 2007;80(960):1025–1027.
24. Singh S, Thakur M. Pneumoscrotum after colonoscopy. *Can J Gastroenterol*. 2008;22(4):411–413.
25. Yang B, Jiang SX, Fan ZL. [Pneumoscrotum induced by spontaneous colon perforation: a case report and review of the literature]. *Zhonghua Nan Ke Xue*. 2007;13(8):744–745. Chinese [with English abstract].
26. Graepler F, Lauer UM, Horger MS, Ladurner R, Gregor M. Pneumoscrotum after colonoscopic polypectomy. *Endoscopy*. 2007;39 (Suppl 1):E90.
27. Casey RG, Al-Dousari S, Murphy D, Power RE. Chest drain insertion may result in the acute scrotum. *Scand J Urol Nephrol*. 2006;40(1):78–79.
28. Fu KI, Sano Y, Kato S, et al. Pneumoscrotum: a rare manifestation of perforation associated with therapeutic colonoscopy. *World J Gastroenterol*. 2005;11(32):5061–5063.
29. Martínez-Ordaz JL, Suárez-Romero MA, Monter-Carreola GA, Blanco-Benavides R. Pneumoscrotum after colon surgery. *Gac Med Mex*. 2005;141(2):155–156. Spanish [with English abstract].
30. Mazraany W, Kohli H, Gabriel A, Machado GR, Bojalian MO, Reeves ME. Massive pneumoscrotum following open gastrotomy. *Contemp Surg*. 2004;60:219–221.
31. Golpe Gómez R, Mateos Colino A, Docasar Bertolo L, Miguélez Vara C. [Spontaneous pneumomediastinum associated with anxiety state]. *An Med Interna*. 2002;19(7):378–379. Spanish.
32. Kono M, Mizuno T, Kobayashi T, et al. [Scrotal emphysema: a case report]. *Hinyokika Kyo*. 2002;48(1):37–39. Japanese [with English abstract].
33. Koh CC, Sheu JC. Intestinal atresia presenting as bilateral scrotal pneumatocele: A case report. *J Pediatr Surg*. 2002;37(1):E2.
34. Sy ED, Liu CS, Huang SM, Shan YS. Cecal perforation presenting as abdominal-wall necrotizing fasciitis. *Pediatr Surg Int*. 2001;17(2–3): 215–217.
35. Aslan Y, Sarihan H, Dinç H, Gedik Y, Aksoy A, Dereci S. Gastric perforation presenting as bilateral scrotal pneumatoceles. *Turk J Pediatr*. 1999;41(2):267–271.
36. Katkhouda N, Campos GM, Mavor E, Trussler A, Khalil M, Stoppa R. Laparoscopic extraperitoneal inguinal hernia repair. A safe approach based on the understanding of rectus sheath anatomy. *Surg Endosc*. 1999; 13(12):1243–1246.
37. Trübel H, Huth R, Krämer W. Sudden pneumoscrotum in a ventilated infant. Sudden pneumoscrotum as clinical sign of a tension pneumothorax in an infant with tracheal stenosis. *Eur J Pediatr*. 1998; 157(8):689–690.
38. Raudat CW, Katris F, Woodhall D. Pneumoscrotum: an unusual complication of pulmonary resection. *J Am Osteopath Assoc*. 1996; 96(6):362–363.
39. Stavem K, Høivik B. [Pneumoscrotum after air leak from tension pneumothorax]. *Tidsskr Nor Laegeforen*. 1996;116(10):1214–1215. Norwegian [with English abstract].
40. Di Vita G, Frazzetta M, Cortese E, Damiano A. Complications of the laparoscopic access. *G Chir*. 1996;17(1–2):31–36. Italian [with English abstract].
41. Tan SM, Ng FC, Ravintharan T, Lim PH, Chng HC. Laparoscopic varicocelectomy: technique and results. *Br J Urol*. 1995;75(4): 523–528.
42. Wakabayashi Y, Bush WH Jr. Pneumoscrotum after blunt chest trauma. *J Emerg Med*. 1994;12(5):603–605.
43. Heimbach D, Hofmockel G, Wirth M, Frohmüller H. Pneumoscrotum. Case report and review of the literature. *Urologe A*. 1993;32(6):503–506. German [with English abstract].
44. Hasel R, Arora SK, Hickey DR. Intraoperative complications of laparoscopic cholecystectomy. *Can J Anaesth*. 1993;40(5 Pt 1): 459–464.
45. Watson HS, Klugo RC, Coffield KS. Pneumoscrotum: report of two cases and review of mechanisms of its development. *Urology*. 1992; 40(6):517–521.
46. Coppes MJ, Roukema JA, Bax NM. Scrotal pneumatocele: a rare phenomenon. *J Pediatr Surg*. 1991;26(12):1428–1429.
47. Millmond SH, Goldman SM. Pneumoscrotum after spontaneous pneumothorax with air leak. *J Urol*. 1991;145(6):1271–1272.
48. Menzies D, Noble JG, Dent CM, Cox PJ. Pneumoscrotum – an unusual complication of cardiopulmonary resuscitation. *Br J Urol*. 1991;67(4):440–441.
49. Klimach OE, Defriend DJ, Foster DN. Pneumoscrotum following endoscopic sphincterotomy. *Surg Endosc*. 1990;4(4):230–231.
50. Garcia C, Markowitz RI. Pneumoperitoneum and pneumoscrotum caused by gastric perforation. *Am J Perinatol*. 1987;4(1):75–77.
51. Zikrillaez V, Zikrillaez MZ. Acute pneumoscrotum after kidney surgery. *Urol Nefrol (Mosk)*. 1985;(4):64. Russian.
52. Redman JF, Pahls WL. Pneumoscrotum following tracheal intubation. *J Urol*. 1985;133(6):1056–1057.
53. Humphreys F, Hewetson KA, Dellipiani AW. Massive subcutaneous emphysema following colonoscopy. *Endoscopy*. 1984;16(4): 160–161.
54. Andreani T, Buffet C. [Subcutaneous abdominal emphysema and pneumoscrotum after endoscopic resection of rectal polyps]. *Gastroenterol Clin Biol*. 1984;8(4):387. French.
55. Bray JF. Pneumoscrotum with testicular delineation—a new sign of pneumoperitoneum. *Br J Radiol*. 1982;55(659):867–868.
56. Fishman EK, Goldman SM. Pneumoscrotum after colonoscopy. *Urology*. 1981;18(2):171–172.
57. Engelhard D, Ornoy A, Deckelbaum RJ. Pneumoscrotum complicating percutaneous liver biopsy. *Gastroenterology*. 1981;80(2):390–392.
58. Christenson PJ, O'Connell KJ, Albert P, Knuff TE. Pneumoscrotum after diagnostic peritonoscopy. *Urology*. 1980;16(1):78–79.
59. Archer GJ. Pneumoscrotum complicating pneumothorax and surgical emphysema. *Br J Urol*. 1974;46(3):343.
60. Williams RD, Simmons RL. Citrobacter perinephric abscess presenting as pneumoscrotum in transplant recipient. *Urology*. 1974;3(4): 478–480.
61. Castellanos R, Rege PR, Evans AT. Pneumoscrotum: a case report and review of the literature. *J Urol*. 1973;110(2):225–226.
62. Dencker H. Pneumoscrotum as an early sign of anastomotic leakage after anterior resection of the colon. *Surg Gynecol Obstet*. 1972; 134(6):1005.

## Therapeutics and Clinical Risk Management

### Publish your work in this journal

Therapeutics and Clinical Risk Management is an international, peer-reviewed journal of clinical therapeutics and risk management, focusing on concise rapid reporting of clinical studies in all therapeutic areas, outcomes, safety, and programs for the effective, safe, and sustained use of medicines. This journal is indexed on PubMed Central, CAS,

Submit your manuscript here: <http://www.dovepress.com/therapeutics-and-clinical-risk-management-journal>

Dovepress

EMBASE, Scopus and the Elsevier Bibliographic databases. The manuscript management system is completely online and includes a very quick and fair peer-review system, which is all easy to use. Visit <http://www.dovepress.com/testimonials.php> to read real quotes from published authors.