246

Minimally-invasive LVAD Implantation: State of the Art

Jasmin S. Hanke, Sebastian V. Rojas, Murat Avsar, Axel Haverich and Jan D. Schmitto*

Department of Cardiac, Thoracic, Transplantation and Vascular Surgery, Hannover Medical School, Hannover, Germany

Abstract: Nowadays, the worldwide number of left ventricular assist devices (LVADs) being implanted per year is higher than the number of cardiac transplantations. The rapid developments in the field of mechanical support are characterized by continuous miniaturization and enhanced performance of the pumps, providing increased device durability and a prolonged survival of the patients. The miniaturization process enabled minimally-invasive implantation methods, which are associated with generally benefitting the overall outcome of patients. Therefore, these new implantation strategies are considered the novel state of the art in LVAD surgery.



J. D. Schmitto

In this paper we provide a comprehensive review on the existing literature on minimally-invasive techniques with an emphasis on the different implantation approaches and their individual surgical challenges.

Keywords: Ventricular Assist Device, VAD, Left Ventricular Assist Device, LVAD, Minimal-invasive surgery, cardiac surgery, implantation techniques.

INTRODUCTION

According to today's definition, the first left ventricular assist device was implanted minimally-invasively. In July of 1963, Stanley Crawford and Domingo Liotta implanted the first intrathoracic LVAD in a human bypassing the left ventricle from the left atrium to the descending thoracic aorta via left thoracotomy [1-4]. Mankind long dreamed of creating a total artificial heart (TAH) that could replace the failing human heart [5, 6]. Left ventricular assist devices (LVAD) evolved due to further clinical findings on terminal heart failure and its profound impact on the left ventricle, creating another milestone towards the development of the TAH. Three years after the first LVAD implantation in April 1966, DeBakey and Liotta implanted the first clinical LVAD in a paracorporal position, bypassing the left ventricle from the left atrium to the ascending aorta via full sternotomy. In both cases the patients died of perioperative complications [3, 4]. The first successful treatment by a LVAD took place in October 1966 when DeBakey and Liotta implanted a temporary support in a patient in postcardiotomy shock - again via full sternotomy [2-4]. Eventually, the first TAH implantation in man was performed by Denton A. Cooley in April of 1969 two years after Christian Barnard performed the first human heart transplantation and three months before Apollo 11 landed on the moon [5-9].

The following rapid developments in the field of mechanical support are characterized by continuous miniaturization and enhanced performance, providing increased device durability and a prolonged survival of the patients. Yet, despite all mechanical advances, heart transplantation is still the gold standard for the therapy of end stage heart failure [10-13].

However, transplantation is limited by donor shortage, which is causing mortality rates of approximately 30% on the waiting lists. Subsequently, the total amount of transplanted hearts has been continuously decreasing in the past years [14, 15].

Implanting LVADs "off the shelf" is an attractive alternative to transplantation. This applies especially to emergency cases as a bridge-to-transplant, or for patients who do not fulfill the transplantation requirements. Nowadays, the worldwide number of LVADs being implanted per year is higher than the number of cardiac transplantations.

LVADs clinical success is based on the shift from pulsatile to continuous flow pumps [16, 17]. With this change in paradigm, the durability of the pumps increased, while simultaneously the size and weight of the devices decreased. This has enabled minimally-invasive surgery for the implantation, explantation and exchange of ventricular assist devices [18-22]. Minimally-invasive cardio surgical procedures are known to be generally associated with many positive effects, e.g. reduction of trauma, blood loss and infection, decrease in intensive care unit and in-hospital stay as well as better outcomes [21-24]. The new developments and implantation techniques of LVADs equally contribute to the improvement of therapy outcomes by reducing important operative complication rates such as right ventricular failure by avoiding pericardial opening [18]. Since the miniaturization process of LVADs steadily continues, it is certainly possible that soon the majority of implantations will be performed using less invasive techniques.

^{*}Address correspondence to this author at the Department of Cardiothoracic, Transplantation and Vascular, Surgery, Hannover Medical School, Carl-Neuberg-Str.1, 30625 Hannover, Germany; Tel: +49-511-532-3373; Fax: +49-511-532-18581; E-mail: schmitto.jan@mh-hannover.de

This paper reviews the literature on minimal-invasive implantation techniques for the most common adult left ventricular assist devices (HVAD, HeartWare Inc., USA; HeartMate II (HMII), Thoratec Cooperation, USA).

METHOD

A systematic review of the literature was carried out using the Medline database and the search terms "left ventricular assist device", "LVAD", "minimal-invasive", "lessinvasive", "HVAD", "HeartWare", "HeartMate II" and "new approach". The literature search was carried out in October 2014. Only English language papers were incorporated in this review.

DEFINING MINIMAL-INVASIVENESS IN LVAD SURGERY

To this present day there is no common definition of minimal invasiveness existing. In this review, *minimallyinvasive* LVAD surgery is defined as "non-sternotomy approach" which is associated with reduced trauma, thereby representing less invasive surgery compared to the conventional implantation technique via full sternotomy. Yet, miniaturization of the approach in LVAD surgery is limited due to the size of the devices.

CONVENTIONAL LVAD IMPLANTATION TECHNIQUE

The conventional access for LVAD implantation is a full median sternotomy with Heart-Lung-Machine cannulation sites in the ascending aorta and the right atrium (RA). The prominent advantages of this approach are the exemplary anatomical overview and the basic access to the left ventricle (LV). Thus, disadvantages include risks for sternal instabilities and infection as well as postoperative bleedings. It is also prone to secondary right heart failure and especially challenging in re-operative cases [10, 18, 24].

New implantation methods derived from the conventional technique alternating the access paths to pump positioning, outflow graft anastomosis and cannulation site in order to avoid full sternotomy. The major variations will be described in the following passages.

VARIATIONS OF PUMP POSITIONING

The size restraining incision of LVAD implantation is the access path to the left ventricle due to the corpus size of the VADs.

Schmitto *et al.* use an anterolateral thoracotomy to place the sewing ring of the HVAD onto the left ventricle [Figure 1]. The pump is inserted and the outflow graft tunneled through the pleural cavity to the ascending aorta. Then, the outflow graft is anastomosed through an upper hemisternotomy [18]. The Viennese approach also uses the left lateral mini-thoracotomy to place the HVAD or a left subcostal incision for the placement of the HeartMate II [24]. Popov *et al.* describe an implantation technique via bilateral anterior thoracotomy incisions [25].

The dominating minimal-invasive technique to implant the corpus of the HeartMate II (HMII) is a left subcostal incision [26]. Due to its size a subcostal pump pocket is needed to fit the pump into the thorax. Gregoric *et al.* perform a subcostal incision and separate the interfering muscles stopping extraperitoneally above the transverse muscle fascia. Then the pleura is opened in order o allow access to the pericardium and the left ventricular apex below [27]. LVAD exchange is also described via this technique [28]. Anyanwu *et al.* modified this technique and use it as their routine implantation strategy [29]. Samuels *et al.* also alternated the approach, combining a left-sided lateral thoracotomy and a partial midline upper abdominal pre-peritoneal laparotomy to form the pump pocket [30].

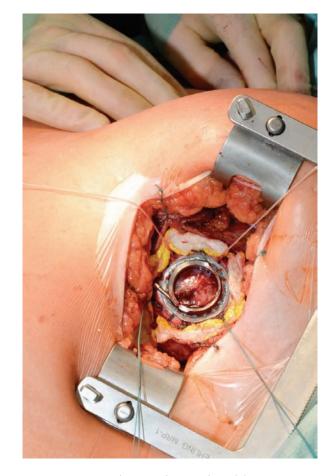

Fig. (1) LVAD Pump placement in anterolateral thoracotomy.

VARIATIONS OF OUTFLOW GRAFT ANASTOMO-SIS

The positioning of the outflow-graft plays an important role in the long term outcome of the patient. False positioning leads to turbulences in the blood flow, resulting in a high risk of outflow graft thrombosis or kinking [31-33].

Schmitto *et al.* chose an upper mini sternotomy to perform the cannulation and the placement of the outflow graft by tunneling it through the right pleural cavity, leaving the pericardium closed and reducing the risk for right heart failure [18] (Figs. 2 and 3).

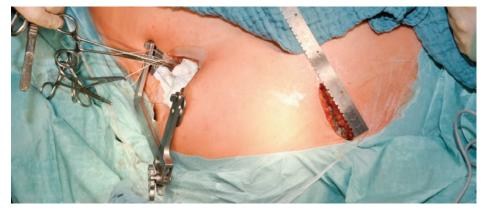

Fig. (2). Hannover LVAD implantation technique combining an upper hemi sternotomy with an anterolateral thoracotomy [18].

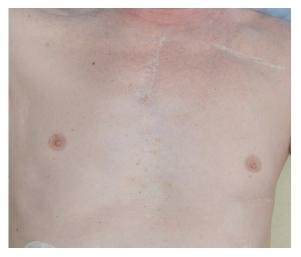

Fig. (3). Cosmetic result three years after minimal-invasive LVAD implantation.

Other approaches avoid sternotomy completely and place the outflow graft to other major arteries. Possible options are the subclavian artery, the innominate artery or the descending aorta.

Strueber *et al.* use a left clavicular incision to suture the outflow graft onto the left sublavian artery [34]. The London Harefield group uses a combination of bilateral anterior thoracotomies to implant the HVAD, using the left subclavian artery for the graft placement [35].

The Viennese group uses a right mini-thoracotomy in the second intercostals space but if additional valve procedures are necessary they switch to mini-sternotomy [24]. Zimpfer *et al.* described a minimally-invasive HeartMate II implantation in the setting of severe aortic calcification in which the outflow graft is tunneled through the diaphragm, the right thoracic cavity, and the second intercostal space, and is anastomosed to the right subclavian artery [36]. A variation of this approach is the anastomosis of the graft to the bracheocephalical trunk. Endoscopic techniques to suture the outflow graft to the subclavian artery are currently in development to further increase the incision sites. Khalpey *et al.* introduced the technique of robotic-assisted LVAD implantation after pectoral muscle flap, thereby preserving the flap for transplantation [37].

Less prevalently used than the anastomosis to the ascending aorta is the alternate anastomosis to the descending aorta. Some studies suggest neither outflow-graft location to be inferior to the other. Yet, by the use of this technique the aortic arch remains a region without net flow and is prone to stasis resulting in thrombogenesis [38-40].

VARIATIONS OF CARDIOPULMONARY BYPASS

The conventional cannulation sites for cardiopulmonary bypass (CPB) are the ascending aorta and the right atrium (RA). Variations include the percutaneus or open cannulation of the femoral artery and vein as well as the combination of mini-sternotomy and cannulation of the ascending aorta and the femoral vein [18, 24]. Biventricular cannulation has been described in biventricular assist device implantation [42].

LVAD surgery can also be performed without the use of CPB. The "Off-pump" technique has been described by several groups in device implant, explant and exchange settings [20, 24, 43-50]. Positive assets of the "On-pump" technique are the possibility to inspect the left ventricle (LV) and the superior hemodynamic management options which permits combined cardiac procedures e.g. valve replacements or closing septal defects [24, 41, 51, 52].

VARIATION OF DRIVELINE EXIT SITES

The external driveline is the Achilles' heel of assist devices. It is prone to infection and mechanical stress, causing major complications in VAD therapy [53-56]. The conventional technique is the short and straight driveline tunnel. A modification of this approach is a double subfascial tunneling [57, 58]. Singh *et al.* describe advantages in externalization of only the silicone portion of the driveline regarding infections [59]. The Hannover group prefers their own double tunnel technique [58] and decides on left or right driveline exit side based on the patients' history, e.g. sleeping side preferences as well as the handedness of the patient [60].

DISCUSSION

The described minimal-invasive approaches are the novel state of the art in LVAD surgery. Systemic literature review showed, that compared to the conventional approach they are

Reference	Device	Outflow graft position	Pump placement
Schmitto JD [18] J Thorac Cardiovasc Surg. 2012	Heart Ware "HVAD"	Ascending aorta via mini sternotomy	Anterolateral thoracotomy
Haberl T [24] Eur J Cardiothorac Surg. 2014	Heart Ware "HVAD"	Ascending aorta via mini sternotomy	Left lateral mini-thoracotomy or subcostal incision
Popov AF [25] Ann Thorac Surg. 2012	Heart Ware "HVAD"	Ascending aorta via bilat- eral thoracotomy	Bilateral thoracotomy incisions
Strueber M [34] J Heart Lung Transplant. 2014	Heart Ware "HVAD"	Left subclavian artery	Left lateral mini thoracotomy
Hanke JS, Schmitto JD [35] J Thorac Cardiovasc Surg	Heart Ware "HVAD"	Innominate artery	Anterolateral thoracotomy
Gregoric ID [27] J Heart Lung Transplant. 2008	Thoratec "Heart Mate II"	Ascending aorta via mini sternotomy	Left subcostal incision and separate the interfering muscles stopping extraperitoneally above the transverse muscle fascia
Anyanwu AC [29] Semin Thorac Cardiovasc Surg. 2011	Thoratec "Heart Mate II"	Ascending aorta via mini sternotomy	Left subcostal incision
Samuels LE [30] J Car- diothorac Surg 2012	Thoratec "Heart Mate II"	Ascending aorta via mini- sternotomy	Left-sided lateral thoracotomy and partial midline upper abdominal pre-peritoneal laparotomy
Riebandt J [36] Ann Thorac Surg. 2013	Thoratec "Heart Mate II"	Right subclavian artery	Left subcostal incision with preperitoneal creation of the pump pocket
Khalpey Z, Schmitto JD [37]	Heart Ware "HVAD"	Robotic anastomosis to the Ascending aorta	Anterolateral thoracotomy

Table 1. Overview of Minimal-invasive Left Ventricular Assist Device Implantation	on techniques.
---	----------------

associated with many positive effects, e.g. reduction of trauma, blood loss and infection, decrease in intensive care unit and in-hospital stay as well as better outcomes [19-24]. The new developments and implantation techniques of LVADs contribute to the improvement of therapy outcomes by reducing important operative complication rates such as right ventricular failure by avoiding pericardial opening [18]. Yet, long-term results are still missing.

Based on the literature review, the common denominator of the various minimal-invasive implantation techniques is the avoidance of full sternotomy, which represents a common trend in cardiac surgery. Minimalinvasive LVAD implantation is a combination of accessing the apex of the left ventricle via thoracotomy, creating a pump pocket [18, 24-26, 28-30] and a choice of possible outflow graft anastomosis positions [18, 24, 34-37]. The choice of procedure is contingent upon the anatomical situation of the patient.

Since the anatomy of re-operative cases is often dominated by adhesions, minimally-invasive techniques offer less traumatic access to the target regions. Furthermore, fewer adhesions are caused, benefitting the anatomical situation in bridge-to-transplant cases [18, 24].

A variation of outflow graft anastomosis positions, to major arteries of the aortic arch or the descending aorta, offer alternative approaches in challenging cases e.g. porcelain aorta [18, 24, 34-37]. Yet, placing the outflow graft to other structures than the ascending aorta may result in flow turbulences or stasis leading to thrombogenesis [38-40].

Robotic-assisted implantation of ventricular assist devices is another step towards further minimizing the surgical trauma of LVAD implantation [37].

Minimal-invasive LVAD implantation may be combined with other procedures e.g. aortic valve repair or closing septal defects [24, 41, 51, 52]. However, the extension of major surgery is limited by the reduced sight and access possibilities and requires highly experienced surgeons.

"On-" or "Off-pump" implantation offers another variation of the approach, providing the opportunity to reduce the operating time and the negative effects of the heart-lungmachine [20, 24, 34, 43-48] or increase the hemodynamic safety of the operation and the chance to fully inspect the heart e.g. for ventricular thrombus or perform combined procedures [24, 51, 52]. Recently, on June 25th, 2014, the worldwide first-in-man-Implantation of the novel centrifugal LVAD Heartmate III (Thoratec Corp., Pleasanton, CA, USA) was performed in Hannover, Germany [60]. It is expected to be possibly minimally-invasively impanted soon, too.

Despite the many benefits of this method, there is no gold standard in minimally-invasive LVAD surgery as long-term results of the outcomes are still missing. Consequently, the surgeon needs to combine the mentioned implantation strategies to fit individually to the patient in order to guarantee the best results. In summary, minimally-invasive LVAD implantation is the novel state of the art in LVAD surgery due to its association with multiple positive effects compared to the conventional implantation method.

CONFLICT OF INTEREST

The authors confirm that this article content has no conflict of interest.

ACKNOWLEDGEMENTS

Declared none

REFERENCES

- Liotta D, Hall CW, Henly WS, *et al.* Prolonged assisted circulation during and after cardiac or aortic surgery. Prolonged partial left ventricular bypass by means of intracorporeal circulation. Am J Cardiol 1963; 12: 399-405.
- [2] Liotta D, Hall CW, Maness JH, DeBakey ME. The implantable intrathoracic circulatory pump: surgical technique. Cardiovasc Res Cent Bull 1964; 92: 54-61.
- [3] DeBakey M. Research in the Service of Man: Biomedical Knowledge. Development and Use. Committee of Government Operations. United States Senate, USA. Government Printing Office, Washington, DC., 1967
- [4] Liotta D. Artificial Heart Left Ventricular Assist Devices (LVADs): A Bridge-to-Recovery- The Novel LVAD IIIintrathoracic small blood pump with atriostomy drainage for combination therapies, Editorial, Ann Thorac Cardiovasc Surg 2008; 14(5): 271-3.
- [5] Cooley DA, Liotta D, Hallman GL, et al. Orthotopic cardiac prosthesis for two-staged cardiac replacement. Am J Cardio 1969; 24(5): 723-30.
- [6] Cooley DA. 100,000 hearts: a surgeon's memoir. Austin (TX): Dolph Briscoe Center for American History; 2012. p. xi.
- [7] Cooley DA. Some thoughts about the historic events that led to the first clinical implantation of a total artificial heart. Tex Heart Inst J 2013; 40(2): 117-9.
- [8] Barnard CN. The operation. A human cardiac transplant: an interim report of a successful operation performed at Groote Schuur Hospital, Cape Town. S Afr Med J 1967; 41: 1271-4.
- [9] Strueber M, Schmitto JD, Kutschka I, Haverich A. Placement of 2 implantable centrifugal pumps to serve as a total artificial heart after cardiectomy. J Thorac Cardiovasc Surg 2012; 143(2): 507-9.
- [10] Strueber M, O'Driscoll G, Jansz P, Khaghani A, Levy WC, Wieselthaler GM. Multicenter Evaluation of an Intrapericardial Left Ventricular Assist System. J Am Coll Cardiol 2011; 57: 1375-82.
- [11] Slaughter MS, Rogers JG, Milano CA, et al. Advanced heart failure treated with continuous-flow left ventricular assist device. N Engl J Med 2009; 361: 2241-51.
- [12] Mazzucotelli J-P, Leprince P, Litzler P-Y, et al. Results of mechanical circulatory support in France. Eur J Cardiothorac Surg 2011; 40: e112-7.

- [13] Rose EA, Gelijns AC, Moskowitz AJ, et al. Long-term use of a left ventricular assist device for end-stage heart failure. N Engl J Med 2001; 345: 1435-43.
- [14] Stehlik J, Edwards LB, Kucheryavaya AY, et al. The Registry of the International Society for Heart and Lung Transplantation: Twenty-eighth Adult Heart Transplant Report—2011. J Heart Lung Transplant 2011; 30: 1078-94.
- [15] Schmid C, Schmitto JD, Scheld HH. Herztransplantation in Deutschland. Steinkopf Darmstadt; 2003; ISBN No. 3-7985-1390-2.
- [16] Schima H, Schlöglhofer T, Zu Dohna R, et al. Usability of ventricular assist devices in daily experience: a multicenter study. Artif Organs 2014; 38(9): 751-60.
- [17] Strueber M, Larbalestier R, Jansz P, et al. J Results of the postmarket Registry to Evaluate the HeartWare Left Ventricular Assist System (ReVOLVE). Heart Lung Transplant 2014; 33(5): 486-91.
- [18] Schmitto JD, Molitoris U, Haverich A, Strueber M. Implantation of a centrifugal pump as a left ventricular assist device through a novel, minimized approach: Upper hemisternotomy combined with anterolateral thoracotomy. J Thorac Cardiovasc Surg 2012; 143(2): 511-3.
- [19] Schmitto JD, Rojas SV, Hanke JS, Avsar M, Haverich A. Minimally Invasive Left Ventricular Assist Device Explantation After Cardiac Recovery: Surgical Technical Considerations. Artif Organs 2013; 38(6): 507-10.
- [20] Rojas SV, Avsar M, Khalpey Z, Hanke JS, Haverich A, Schmitto JD. Minimally invasive off-pump left ventricular assist device exchange: anterolateral thoracotomy. Artif Organs 2014; 38(7): 539-42.
- [21] Schmitto JD, Mohr FW, Cohn LH. Minimally invasive aortic valve replacement: how does this perform in high-risk patients? Curr Opin Cardiol 2011; 26(2): 118-22.
- [22] Schmitto JD, Mokashi SA, Cohn LH. Minimally-Invasive Valve Operations. J Am Coll Cardiol 2010; 56(6): 455-62.
- [23] Schmitto JD, Mokashi SA, Cohn LH. Past, present, and future of minimally invasive mitral valve surgery. J Heart Valve Dis 2011; 20(5): 493-8.
- [24] Haberl T, Riebandt J, Mahr S, et al. Viennese approach to minimize the invasiveness of ventricular assist device implantation. Eur J Cardiothorac Surg 2014; 46(6): 991-6.
- [25] Popov AF, Hosseini MT, Zych B, Simon AR, Bahrami T. HeartWare left ventricular assist device implantation through bilateral anterior thoracotomy. Ann Thorac Surg 2012; 93(2): 674-6.
- [26] Hill JD, Avery GJ, Egrie G, Turley K, Reichenbach S. Less invasive Thoratec LVAD insertion: a surgical technique. Heart Surg Forum 2000; 3: 218-223.
- [27] Gregoric ID, La Francesca S, Myers T, *et al.* A less invasive approach to axial flow pump insertion. J Heart Lung Transplant 2008; 27: 423-6.
- [28] Gregoric ID, Bruckner BA, Jacob L, et al. Clinical experience with sternotomy versus subcostal approach for exchange of the HeartMate XVE to the HeartMate II ventricular assist device. Ann Thorac Surg 2008; 85(5): 1646-9.
- [29] Anyanwu AC. Technique for less invasive implantation of Heartmate II left ventricular assist device without median sternotomy. Semin Thorac Cardiovasc Surg 2011; 23(3): 241-4.
- [30] Samuels LE, Casanova-Ghosh E, Rodriguez R, Droogan C. Left ventricular assist device implantation in high risk destination therapy patients: an alternative surgical approach. J Cardiothorac Surg 2012; 7: 21.
- [31] Kar B, Delgado RM 3rd, Frazier OH, et al. The effect of LVAD aortic outflow-graft placement on hemodynamics and flow: Implantation technique and computer flow modeling. Tex Heart Inst J 2005; 32(3): 294-8.
- [32] Benk C, Mauch A, Beyersdorf F, *et al.* Effect of cannula position in the thoracic aorta with continuous left ventricular support: fourdimensional flow-sensitive magnetic resonance imaging in an in vitro model. Eur J Cardiothorac Surg 2013; 44(3): 551-8.
- [33] Schmitto JD, Avsar M, Haverich A. Increase in left ventricular assist device thrombosis. N Engl J Med 2014; 370(15): 1463-4.
- [34] Strueber M, Meyer AL, Feussner M, Ender J, Correia JC, Mohr FW. A minimally invasive off-pump implantation technique for continuous-flow left ventricular assist devices: early experience. J Heart Lung Transplant 2014; 33(8): 851-6.

- [35] Hanke JS, Rojas SV, Martens A, Schmitto JD. Minimally invasive left ventricular assist device implantation with outflow graft anastomosis to the innominate artery. J Thorac Cardiovasc Surg 2015; pii: S0022-5223.
- [36] Riebandt J, Sandner S, Mahr S, et al. Minimally invasive thoratec Heartmate II implantation in the setting of severe thoracic aortic calcification. Ann Thorac Surg 2013; 96(3): 1094-6.
- [37] Khalpey Z, Riaz IB, Marsh KM, Ansari MZ, Bilal J, Cooper A, Paidy S, Schmitto JD, Smith R, Friedman M, Slepian MJ, Poston R.Robotic Left Ventricular Assist Device (LVAD) Implantation Using Left Thoracotomy Approach In Patients With Previous Sternotomies. ASAIO J 2015; [Epub ahead of print].
- [38] Nawata K, Nishimura T, Kyo S, *et al.* Outcomes of midterm circulatory support by left ventricular assist device implantation with descending aortic anastomosis. J Artif Organs 2010; 13(4): 197-201.
- [39] Tuzun E, Narin C, Gregoric ID, Cohn WE, Frazier OH. Ventricular assist device outflow-graft site: effect on myocardial blood flow. J Surg Res 2011; 171(1): 71-5.
- [40] Kar B, Delgado RM 3rd, et al. The effect of LVAD aortic outflowgraft placement on hemodynamics and flow: Implantation technique and computer flow modeling. Tex Heart Inst J 2005; 32(3): 294-8.
- [41] Mokashi SA, Schmitto JD, Lee LS, Rawn JD, Bolman RM 3rd, Shekar PS. Couper Ventricular assist device in patients with prosthetic heart valves. Artif Organs 2010; 34(11): 1030-4.
- [42] Schlensak C, Schibilsky D, Siepe M, et al. Biventricular cannulation is superior regarding hemodynamics and organ recovery in patients on biventricular assist device support. J Heart Lung Transplant 2011; 30(9): 1011-7.
- [43] Cohn WE, Frazier OH. Off-pump insertion of an extracorporeal LVAD through a left upper-quadrant incision. Tex Heart Inst J 2006; 33: 48-50.
- [44] Strueber M, Meyer AL, Feussner M, et al. A minimally invasive off-pump implantation technique for continuous-flow left ventricular assist devices: early experience. J Heart Lung Transplant 2014; 33(8): 851-6.
- [45] Cohn WE, Mallidi HR, Frazier OH. Safe, effective off-pump sternal sparing approach for HeartMate II exchange. Ann Thorac Surg 2013; 96(6): 2259-61.
- [46] Cheung A, Bashir J, Kaan A, Kealy J, Moss R, Shayan H. Minimally invasive, off-pump explant of a continuous-flow left ventricular assist device. J Heart Lung Transplant 2010; 29(7): 808-10.
- [47] Rojas SV, Avsar M, Hanke JS, et al. Minimally Invasive Ventricular Assist Device Surgery Artif Organs 2015 Mar 4. [Epub ahead of print]

Received: November 08, 2014

Revised: January 13, 2015

Accepted: January 16, 2015

- [48] Rojas SV, Haverich A, Schmitto JD. Off-Pump Versus On-Pump Left Ventricular Assist Device Exchange. Artif Organs 2014; 38(11): 992.
- [49] Rojas SV, Avsar M, Uribarri A, et al. A new era of ventricular assist device surgery: less invasive procedures. Minerva Chir 2015; 70(1): 63-8.
- [50] Collart F, Feier H, Metras D, Mesana TG. A safe, alternative technique for off-pump left ventricular assist device implantation in high-risk reoperative cases. Interact Cardiovasc Thorac Surg 2004; 3: 286-8.
- [51] Robertson JO, Grau-Sepulveda MV, Okada S, et al. Concomitant tricuspid valve surgery during implantation of continuous-flow left ventricular assist devices: a Society of Thoracic Surgeons database analysis. J Heart Lung Transplant 2014; 33(6): 609-17.
- [52] Fujita T, Kobayashi J, Hata H, et al. Right heart failure and benefits of adjuvant tricuspid valve repair in patients undergoing left ventricular assist device implantation[†]. Eur J Cardiothorac Surg 2014; 46(5): 802-7.
- [53] Walter V, Stock UA, Soriano-Romero M, et al. Eradication of a chronic wound and driveline infection after redo-LVAD implantation. J Cardiothorac Surg 2014; 9: 63.
- [54] Baronetto A, Centofanti P, Attisani M, et al. A simple device to secure ventricular assist device driveline and prevent exit-site infection. Interact Cardiovasc Thorac Surg 2014; 18(4): 415-7
- [55] Nienaber JJ, Kusne S, Riaz T, et al. Mayo Cardiovascular Infections Study Group. Clinical manifestations and management of left ventricular assist device-associated infections. Clin Infect Dis 2013; 57(10): 1438-48.
- [56] Goldstein DJ, Naftel D, Holman W, et al. Continuous-flow devices and percutaneous site infections: clinical outcomes. J Heart Lung Transplant 2012; 31(11): 1151-7.
- [57] Schibilsky D, Benk C, Haller C, et al. Double tunnel technique for the LVAD driveline: improved management regarding driveline infections. J Artif Organs 2012; 15(1): 44-8.
- [58] Fleissner F, Avsar M, Malehsa D, *et al.* Reduction of driveline infections through doubled driveline tunneling of left ventricular assist devices. Artif Organs 2013; 37(1): 102-7.
- [59] Singh A, Russo MJ, Valeroso TB, et al. Modified HeartMate II Driveline Externalization Technique Significantly Decreases Incidence of Infection and Improves Long-Term Survival. ASAIO J 2014.
- [60] Schmitto JD, Hanke JS, Rojas SV, Avsar M, Haverich A.First implantation in man of a new magnetically levitated left ventricular assist device (HeartMate III). J Heart Lung Transplant 2015; [Epub ahead of print].