

# Vascularity and VEGF/VEGFR2 Signaling in the Dentine–Pulp Complex of Immature and Mature Permanent Teeth

Lara T FRIEDLANDER, Dawn COATES, Gregory SEYMOUR, Mary CULLINAN, Alison M RICH

# ABSTRACT

**Objective:** To examine the microvessel density (MVD) and spatial distribution of endothelial cells and angiogenic activity in immature and mature permanent teeth using immunohistochemistry.

**Methods:** Healthy third molars with immature and mature root development were formalin-fixed, decalcified in 10% ethylenediaminetetraacetic acid, and processed for routine immunohistochemistry with endothelial cell markers anti-CD34 and anti-CD146 and angiogenic markers anti-vascular endothelial growth factor (VEGF) and anti-VEGF receptor-2 (VEGFR2). Staining was visualized with diaminobenzidine and examined using light microscopy. The distribution of markers was analyzed qualitatively and quantitatively in the coronal, middle, and apical regions of the dentine–pulp complex.

**Results:** There were spatial differences in protein expression for immature and mature teeth. The pulps of immature teeth were more vascular, had a greater number of CD34+ and CD146+ cells, and a significantly higher MVD in the coronal region than those of mature teeth (P=0.03). The apical papilla contained few blood vessels. VEGF/VEGFR2 activity was significantly greater for immature teeth (P=0.001). VEGF was expressed throughout the pulp-dentine complex, but there was significantly more growth factor coronally (immature P=0.04 and mature P=0.02). VEGFR2 was expressed less than VEGF but was seen on the endothelial cells and single cells unrelated to a vessel lumen.

**Conclusion:** The spatial distribution of vascular and angiogenic (VEGF/VEGFR2) markers indicates the potential for altered healing responses in the pulps of immature and mature teeth. Immature teeth have a greater MVD and VEGF/VEGFR2 expression than mature teeth, and the increased expression of these markers in the coronal region of both tooth types is important for pulp healing.

Keywords: Angiogenesis, histology, immature teeth, mature teeth, vascularity, VEGF, VEGFR2

# HIGHLIGHTS

- Immature teeth have greater vascularity and angiogenic potential than mature teeth with closed root apices.
- There are spatial differences in the distribution of blood vessels, and VEGF/VEGFR2 expression within permanent teeth suggests that there is a variable angiogenic potential in different regions of the pulp.
- The coronal pulp has increased vascularity and expression of VEGF than other regions that may contribute to favourable healing following reversible pulpitis and vital pulp therapy.
- The apical papilla of immature teeth is largely avascular, but this tissue may contribute to angiogenesis and healing by virtue of its rich expression of angiogenic markers and anatomical position.

#### INTRODUCTION

The loose connective tissue of the dental pulp is embryologically and histologically related to the dentine surrounding it, giving rise to the dentine-pulp complex. Furthermore, the pulp's main link with the surrounding tissues is via the root apex, and the ability of the dentine-pulp complex to respond to injury by reactionary and reparative dentine deposition is well accepted. Healing may occur by regeneration, but reparative healing involving fibroblast-like cells is more likely and is dependent on growth factors and blood supply (1). Pulp healing is often unpredictable as, although the tissue is richly vascular, it is vulnerable owing to a lack of collateral blood supply (2).

Injury to immature permanent

Please cite this article as: Friedlander LT, Coates D, Seymour G, Cullinan M, Rich AM. Vascularity and VEGF/VEGFR2 Signaling in the Dentine–Pulp Complex of Immature and Mature Permanent Teeth. Eur Endod J 2018; 3: 153-9

From the Department of Oral Rehabilitation (L.T.F. ⊠ Iara. friedlander@otago.ac.nz, D.C., A.M.R.) Sir John Walsh Research Institute, Faculty of Dentistry, University of Otago, New Zealand; Department of Oral Diagnostic and Surgical Sciences (G.S.) University of Queensland, Brisbane, Australia; Department of Periodontology (M.C.) University of Queensland, Brisbane, Australia

Received 16 July 2018, last revision received 04 September 2018, accepted 28 September 2018

Published online: 21 November 2018 DOI 10.14744/eej.2018.07269 teeth from trauma or dental caries can result in favourable healing. Factors influencing outcomes are largely unclear, but Hertwig's epithelial root sheath, progenitor cells, and a vascular supply are

important (3,4). These teeth have open apices that are adjacent to a blood supply, and most have a short distance from the crown to the root apex. Furthermore, the apical papilla tissue beneath the mature radicular pulp at the developing apex is unique to immature permanent teeth and has a recognized regenerative potential (5). It contains a rich source of stem cells and is thought to be the source of primary odontoblasts in root development (6). One report demonstrates healing and apexogenesis following vital pulp therapy for immature permanent teeth diagnosed with reversible and irreversible pulpitis, but this response can be variable (7). Conversely, in teeth with complete root development, the increased distance from a coronal pulp injury to the apical foramen, as well as the small size of the apical foramen in mature roots, limits the main vascular supply entering the pulp. Loss of pulp vitality is more frequent in teeth with fully developed tooth roots, with pulp healing dependent on the ability of the circulation to recover (8).

Angiogenesis involves the growth of new vessels from the pre-existing capillaries and is fundamental to normal development and healing (9). The endothelial cells lining the pulpal vasculature play a major role in the angiogenic process, and when injured, cytokine release stimulates the inflammatory response, resulting in the recruitment of progenitor cells to the site of injury to participate in the healing process (10). Vascular endothelial growth factor (VEGF) is a potent pro-angiogenic cytokine secreted by many cell types and is a key regulator in physiological and pathological angiogenesis. VEGF acts on the vasculature by inducing the proliferation, differentiation, and migration of vascular endothelial cells. It has been identified in the dental pulp cells and the dentine matrix, where under pathological conditions, the growth factor can be released to stimulate angiogenesis (11–13).

Understanding of angiogenesis in the pulp-dentine complex is still in its infancy, and most studies have considered the effects of angiogenic growth factors, but these responses depend on binding of growth factors to tyrosine receptors. Vascular epithelial growth factor receptor-2 (VEGFR2) has a dissociation constant (Kd) value of 75–125 pM, and as such, it is the highest affinity receptor for VEGF. This pro-angiogenic receptor is predominantly expressed on the surface of endothelial cells (14). Although VEGFR2 has been identified in the coronal pulp of primary and young permanent human teeth (15), there is limited knowledge about this receptor in the other regions of the pulp and apical papilla (16).

The endothelial cells have a primary role in angiogenic signaling between VEGF and VEGFR2. The aim of the present study was to examine the microvessel density (MVD) and spatial distribution of endothelial cells and the angiogenic activity in permanent teeth with immature and mature root development. Immunohistochemistry was performed using anti-CD34 and anti-CD146 antibodies to identify the endothelial cells and blood vessels and anti-VEGF and anti-VEGFR2 antibodies for the expression of these angiogenic markers in the dentine– pulp complex.

# MATERIALS AND METHODS

#### **Tissue specimens**

Twenty unerupted and impacted human third molar teeth were extracted for clinical reasons from patients aged 16-23 years. Samples were obtained from patients treated at the Faculty of Dentistry, University of Otago, Dunedin, New Zealand. All procedures were in compliance with the Lower South Regional Ethics Committee, New Zealand (Project no.: LRS/08/06/028). Samples with a history of local infection were excluded from the study. Ten immature permanent teeth had two-thirds root development with open root apices and attached apical papilla tissue, whereas the other ten teeth were mature and had fully developed root apices. After surgical removal, teeth were fixed in 10% neutral buffered formalin for 48 h prior to being decalcified in 10% ethylenediaminetetraacetic acid solution (pH 7.4). Specimens were routinely processed and paraffin embedded. Four micrometer longitudinal sections were cut and mounted on positively charged slides.

#### Immunohistochemistry methods

Monoclonal mouse primary antibodies anti-CD34 (3.1 µg/mL; Abcam, USA), anti-CD146 (20 µg/mL; Abcam), anti-VEGF (4 µg/ mL; Santa Cruz Biotechnologies, USA) and polyclonal rabbit anti-VEGFR2 (8 µg/mL; Abcam) were used to examine the protein expression in the tissue samples. Antigen retrieval using a preheated 0.01 M citrate buffer (pH 6) at 85 °C for 10-15 min was used for anti-CD146, anti-VEGF, and anti-VEGFR2 in order to break the protein crosslinks formed during formalin fixation. No retrieval was required for anti-CD34. Endogenous peroxidase activity and non-specific binding were inhibited by immersion of the sections in 0.3% hydrogen peroxide in methanol for 10 min, followed by 20% rabbit serum/1% BSA/PBS (anti-CD34, anti-CD146, and anti-VEGF) or 20% goat serum/1% BSA/PBS (anti-VEGFR2). The primary antibodies were incubated overnight at 4 °C. For negative control sections, non-specific mouse IgG (Santa Cruz Biotechnologies) replaced monoclonal mouse primary antibodies, whereas non-specific rabbit IgG (Santa Cruz Biotechnologies) replaced anti-VEGFR2. These markers have been identified in pyogenic granuloma tissue that was used as a positive control tissue (17,18).

Thereafter, the sections were incubated with the secondary reagent EnVision<sup>™</sup> HRP system (anti-mouse or anti-rabbit; Dako, Glostrup, Denmark) for 30 min at room temperature. Staining was visualized using diaminobenzidine (Sigma-Aldrich, St. Louis, MO, USA), and sections were counterstained with hematoxylin, and resin mounted (Entellan<sup>®</sup>; Electron Microscopy Sciences, Hatfield, USA).

#### Data analysis

Slides were evaluated using light microscopy at varying magnifications (up to 1000×), and the distribution of markers was analyzed in the coronal, middle, and apical regions. The coronal region was defined as the dentine–pulp tissue above the cementoenamel junction, whereas the apical region included 2–3 mm of apical root (dentine and mature pulp tissues). The apical region was defined as the apical cell rich zone (CRZ) of the mature pulp and the apical papilla in immature teeth. The middle region was between the coronal and the apical zones. Quantitative analysis of markers was performed on the coronal and middle pulp regions and apical papilla of immature teeth and the coronal and middle pulp regions of mature teeth to enable comparisons within samples and between the two tooth types. The apical regions of immature and mature teeth are not directly comparable for quantitative analysis. Immunopositivity for anti-CD34 and anti-CD146 was used to determine the MVD and to identify the endothelial cells. Morphological structures that had a lumen and were lined by CD34+ endothelial cells were deemed to be blood vessels. The cells expressing VEGF+ and VEGFR2+ were quantitatively analyzed, whereas the expression in the dentine matrix was analyzed semi-quantitatively using a similar method used by Artese et al. (11) for the evaluation of staining intensity in representative fields. VEGF expression in the dentine matrix was graded as -, +, and ++ representing absent, low intensity, and high intensity staining, respectively (11). The coronal, middle, and apical regions of each section were examined. Images (area: 0.45 mm<sup>2</sup>) of three fields per region were evaluated from 20 sections of immature (n=10) and mature (n=10) teeth. Images were captured at 400× magnification using the SPOT<sup>™</sup> Advanced Software, version 4.7 (SPOT<sup>™</sup> Imaging Solutions, MI, USA). The mean number of positive cells per image area was determined.

#### Statistical methods

Statistical analysis was made using descriptive statistics, Mann– Whitney two-tailed unpaired tests, Kruskal–Wallis test, and negative binomial mixed regression (to account for multiple counts per sample). A P value <0.05 was considered as statistically significant. Statistical analysis was performed using the IBM SPSS Statistics for Windows (2016) (version 24.0; IBM Corp., Armonk, NY, USA and GraphPad Software, San Diego, CA, USA).

## RESULTS

#### Controls

The positive controls for all markers indicated specific protein expression, whereas there was no specific immunostaining for the negative control sections (Figs. 1–4).

# CD34 and CD146

The pulp vasculature in all regions of immature and mature teeth was positive for CD34 and CD146, and there was a homogeneous staining pattern from the capillaries to the larger blood vessels. There was no significant difference between anti-CD34 and anti-CD146 for identifying endothelial cells (P=0.50) in immature and mature permanent teeth. Depending on the plane of section, staining was detected on the endothelial cells of the vessels with a distinct lumen, as well as single and clusters of cells devoid of a lumen (Figs. 1 and 2).

Both tooth types showed spatial differences in the distribution, orientation, and size of the blood vessels. The coronal pulp was most vascular for immature and mature teeth (Table 1) with numerous small vessels in the CRZ, especially in the region of the pulp horns, and larger round vessels in the central pulp (Figs. 1 and 2a, d). The vessels in mature teeth tended to be larger and often had thickened walls. In the middle region of both tooth types, the blood vessels appeared larger and move

consistently in an axial direction (Figs. 1 and 2b, e). There was very little pulp tissue present for the examination in the apical region of mature teeth, and samples were variable. Some specimens contained few blood vessels, whereas others showed numerous small immunopositive vessels (Figs. 1 and 2f). In immature teeth, the CRZ between the pulp and the apical papilla was richly vascular, containing a dense arrangement of small round blood vessels, whereas the apical papilla tissue was largely avascular with a few isolated vessels located centrally (Fig. 1c). Several sections showed isolated CD146+ single cells that were not associated with a lumen (Fig. 2c). At the periphery, in association with the periodontal ligament and residual dental follicle tissue, clusters of small immunopositive vessels were present.

Immature teeth had a similar vascular arrangement to mature teeth, but there were a greater MVD and more positive endothelial cells in teeth with incomplete root development (Table 1). Mann–Whitney tests showed that there were signif-

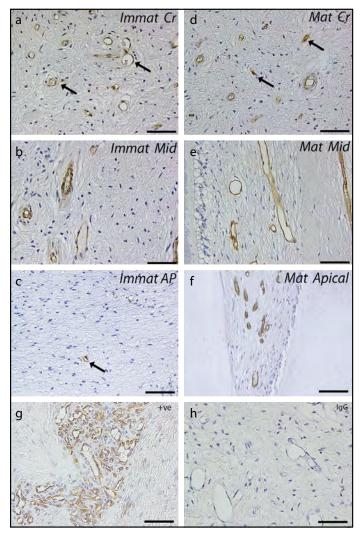

Figure 1. Immunohistochemistry with anti-CD34 showing vascular distribution in the coronal, middle, and AP of immature teeth (a–c) and the coronal (Cr), middle (Mid), and a pical pulpof mature teeth (d–f). Arrows indicate the positive cells lining the blood vessels. (g) Positive control pyogenic granuloma. (h) Negative control. Scale bar: 50 µm. AP, a pical papilla

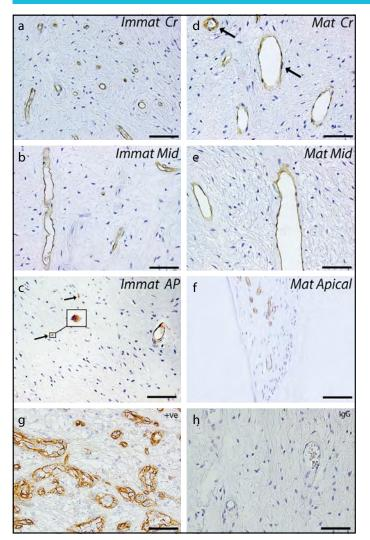

Figure2.Immunohistochemistrywithanti-CD146showingvasculardistributioninthecoronal,middle,andAPofimmatureteeth(a–c)andthe coronal(Cr),middle,(Mid),andapicalpulpofmatureteeth(d–f).Arrows indicatethepositivecellsliningthebloodvesselsorsinglepositivecells. Inset(c)showshigh-powerfieldviewofsinglepositivecell.(g)Positive control—pyogenicgranuloma.(h)Negativecontrol.Scalebar:50µm. AP, apical papilla

icantly more blood vessels in the coronal region of immature teeth than those of mature teeth (P=0.03), but there was no difference between the two tooth types in the middle region.

Spatial differences in expression were apparent within the pulps of immature teeth. Kruskal–Wallis statistics found significant differences in MVD between the coronal, middle, and apical papilla (P<0.001). Negative binomial mixed regression modeling indicated that the proportion of blood vessels in the middle was 0.72 times the proportion in the crown (P=0.002), and the proportion of vessels in the apical papilla was 0.27 times the crown (P<0.001). A similar pattern was observed in mature teeth where there was a significantly greater MVD in the coronal region than in the middle region (P=0.04), and regression analysis showed that there was a significantly greater proportion of blood vessels in the coronal pulp (1.32 times) than in the middle region (P=0.03).

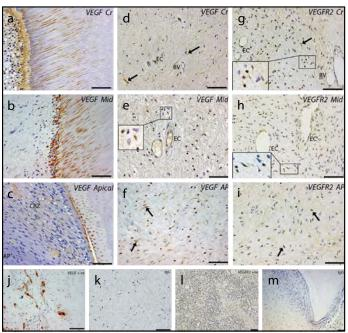

Figure 3. Immature teeth—immunohistochemistry with anti-VEGF (a-f) and anti-VEGFR2(g-i) in the coronal (Cr), middle (Mid), and apicalregions. Arrows indicate positively stained cells not associated with avessellumen. (jandl) Positive controls—pyogenic granuloma. (kand m) Negative controls. Scalebar: 50 µm. BV, blood vessel; EC, positive endothelial cell; CRZ, cell rich zone; AP, apical papilla

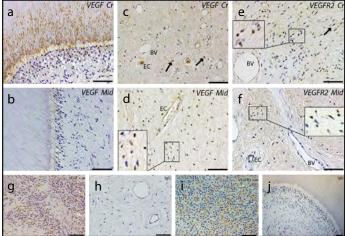

Figure 4. Mature teeth — immunohistochemistry with anti-VEGF (a–d) and anti-VEGFR2 (e, f) in the coronal (Cr) and middle (Mid) regions. Arrows indicate positively stained cells not associated with a vessellumen. (gandi) Positive controls — pyogenic granuloma. (handj) Negative controls. Scalebar: 50 µm. BV, blood vessel; EC, positive endothelial cell

Counting of CD34+ and CD146+ cells indicated that there were significantly more positive endothelial cells in the coronal (CD34 P<0.001 and CD146 P<0.001) and middle (CD34 P=0.03 and CD146 P=0.001) regions of immature teeth than those of mature teeth. Few positive cells were present in the apical papilla of immature teeth.

### VEGF and VEGFR2

VEGF and VEGFR2 activities were present in the dentine-pulp complex of immature and mature teeth. There were more

# **TABLE 1.** MVD and endothelial cell expression per 0.45 mm<sup>2</sup> for anti-CD34 and anti-CD146 in immature and mature permanent teeth (400×magnification)

	Ir	mmature teeth Mean (SD	Mature teeth Mean (SD)			
	Coronal	Middle	Apical papilla	Coronal	Middle	Apical
MVD	19.6 (7.1)	12.1 (3.5)	3.7 (2.8)	14.7 (6.8)	10.2 (3.9)	n/a
Minimum	10	7	0	3	3	
Maximum	37	21	10	24	17	
CD34	62.0 (18.3)	45.0 (15.2)	10.3 (6.8)	39.1 (11.4)	33.8 (9.9)	n/a
Minimum	36	21	0	19	13	
Maximum	98	82	26	59	48	
CD146	62.2 (20.1)	47.4 (17.0)	11.7 (7.0)	37.8 (9.2)	29.6 (9.6)	n/a
Minimum	37	14	1	23	14	
Maximum	98	75	25	58	45	

MVD, microvessel density; SD, standard deviation

**TABLE 2.** Cellular expression per 0.45 mm<sup>2</sup> for anti-VEGF and anti-VEGFR2 in pulp and apical papilla tissue of immature permanent teeth and pulp tissue of mature permanent teeth (400×magnification)

	Im	imature teeth Mean (S	D)	Mature teeth Mean (SD)			
	Coronal	Middle	Apical papilla	Coronal	Middle	Apical	
VEGF							
Endothelial cells	13.0 (8.7)	7.1 (3.7)	4.1 (3.2)	12.5 (5.8)	7.2 (7.0)	n/a	
Minimum	0	2	1	6	1		
Maximum	31	16	10	26	24		
Non-endothelial cells	20.8 (12.6)	15.2 (14.4)	21.1 (10.7)	9.3 (5.1)	7.4 (3.9)	n/a	
Minimum	4	0	10	0	0		
Maximum	50	51	48	17	15		
Total positive cells	33.8 (19.2)	22.3 (15.5)	25.1 (11.8)	21.8 (8.4)	14.6 (6.9)	n/a	
Minimum	4	6	11	6	4		
Maximum	81	61	50	38	31		
VEGFR2							
Endothelial cells	8.1 (5.6)	4.4 (3.4)	1.5 (1.2)	8.8 (4.0)	4.3 (3.1)	n/a	
Minimum	1	1	0	2	1		
Maximum	20	13	4	16	10		
Non-endothelial cells	17.8 (10.3)	5.8 (3.5)	11.2 (7.9)	6.7 (2.5)	4.5 (2.8)	n/a	
Minimum	1	1	2	3	0		
Maximum	37	12	25	11	9		
Total positive cells	26.0 (12.84)	10.13 (4.5)	12.7 (7.6)	15.5 (4.8)	8.8 (4.8)	n/a	
Minimum	5	4	2	8	1		
Maximum	51	20	27	23	16		

VEGF+ cells in the pulp and apical papilla of teeth with open apices (Table 2). VEGF was expressed in the dentine matrix, the cytoplasm of some endothelial cells, and most blood vessels but also seen in non-endothelial cells (Table 2). There were significantly more VEGF+ cells in the coronal pulp of immature teeth than those of mature teeth (P=0.04), but there was no significant difference in the expression in the middle regions (P=0.27).

There were spatial differences in staining for VEGF throughout the pulps of immature and mature teeth, and angiogenic activity was present in the apical papilla (Figs. 3a–f and 4a–d). Mann–Whitney tests found that the pulps in both tooth types had significantly greater VEGF expression in the coronal region than that in the middle region (immature teeth P=0.04 and mature teeth P=0.02). The apical papilla contained few endothelial cells, but VEGF was expressed extracellularly on the cells unassociated with a lumen in immature teeth (Fig. 3f). The total VEGF expression in the apical papilla was not significantly different from the total amount of protein observed in the coronal pulp (P=0.17).

VEGF was consistently observed within the dentine matrix of immature and mature teeth (Figs. 3a–c and 4a, b). Staining intensity in the coronal region was ++ in all cases. Within the middle region, the intensity was ++ in 90% of immature teeth compared with 60% of mature teeth. The remaining 40% had a dentine matrix staining intensity of + that was also observed in the apical region for both tooth types. There was no staining at the terminal root apex.

The expression of VEGFR2 in the pulp and apical papilla was less than that of VEGF in all samples (Table 2). The receptor was present in a similar spatial arrangement to VEGF in the coronal, middle, and apical regions (Figs. 3g–i and 4e, f). However, VEGFR2 was not expressed within the dentine matrix or on odontoblasts. Some endothelial cells expressed VEGFR2, but not all blood vessels were positive. Although there was variability between samples, there was a significantly greater expression in immature teeth than that in mature teeth (P=0.001). For both tooth types, VEGFR2+ cells were seen in the CRZ, particularly in the region of the pulp horns, but there was a significantly greater expression in the coronal region of immature teeth than that of mature teeth (P=0.001). There were similar numbers of VEGFR2+ pulp cells in the middle region of both tooth types. VEGFR2 was expressed in the apical CRZ and the apical papilla where the expression was approximately half of that of the coronal pulp in immature teeth (Table 2).

# DISCUSSION

The anatomical arrangement of the vascular system and the importance of endothelial cells within the pulp have been well described (19,20). It is accepted that teeth with open apices are associated with improved healing outcomes owing to a large pulp space and close proximity to the main vascular supply. However, recent studies demonstrated healing in the pulps of mature teeth following vital pulp therapy, and there is greater recognition of the importance of healthy pulp tissue, dental materials, cytokines, and angiogenesis in promoting the growth of new blood vessels for root development and pulp healing (21–23). Healthy tissue is necessary for healing. The present study has extended knowledge related to the spatial arrangement of the pulp vasculature and the distribution of key angiogenic factors within the dentine-pulp complex of teeth at different stages of root development. There is a greater vascularity in the pulps of immature permanent teeth, and the largely avascular apical papilla is adjacent to a vascular CRZ and dental follicle.

Morphological variability in the apical region is a recognized feature of mature teeth, and this limited the ability to draw conclusions about the vascularity and VEGF/VEGFR2 expression at the fully developed root-end (24). This region frequently contains anatomical anomalies and has a reduced pulp space with the deposition of secondary dentine that may explain in part the different clinical outcomes observed following injury. Gene expression studies of the apical pulp tissue from mature teeth are needed, but variability in pulp canal space and extraction of sufficient tissue for high quality RNA is challenging.

The ability of the dental pulp to respond to trauma with healing is determined by the local environment, but there is also a decline in its regenerative potential and vascularity with increasing age (20,25,26). While the findings from the present study indicate that healthy mature teeth have a lower MVD and fewer endothelial cells than immature teeth, the presence of VEGF and VEGFR2 in other studies in the dentine–pulp complex suggests that with appropriate signals, the tissue may still exert an angiogenic response. All mature tooth samples were obtained from participants of a similar age so it is unknown how pronounced these findings could be in an older age group and with continued physiological secondary dentine deposition.

Previous studies have demonstrated the presence of CD34 and CD146 and VEGF and VEGFR2 in the dental pulp (11, 13, 15, 20). However, it is not clear if clinical observations of pulp healing are related to stage of root development or spatial differences

in blood vessels and VEGF/VEGFR2 expression. The increased vascularity and angiogenic activity observed in the coronal pulp compared with the radicular pulp for both tooth types may in part explain the favourable healing that frequently follows stepwise caries excavation and direct pulp capping (23,27). Moreover, although clinical factors, including an accurate diagnosis of pulp health and careful case selection, are important predictors of healing, in the present study, the large ranges in immunopositivity have been observed by others and aid our understanding of why some pulps heal and others do not (11).

CD34 and CD146 were both accurate in identifying the endothelial cells lining the blood vessels, and the use of two markers increased the understanding of the functional role of these cells in the pulp. CD34 is a cell surface protein that has an important role in vasculogenesis and pulp homeostasis (20) and is expressed by hematopoietic progenitor cells and on endothelial cell membranes. CD146 expression by endothelial cells indicated the potential to contribute to leukocyte-endothelium interactions as part of healing (26). The plane of section frequently results in ambiguity when examining staining. However, consistent with the findings by Trubiani et al. (20), we observed small clusters of CD34+ cells that may have been hematopoietic progenitor cells or cells in the process of vessel development. Fewer blood vessels and CD34+ cells were identified in the subodontoblast region of mature teeth, which may reflect pulp and vascular maturation and partially explain why pulp healing following injury to teeth with closed apices is often poor.

The findings of the present study confirm VEGF expression in the dentine-pulp complex (11, 13, 28) and extend this knowledge to show that there are spatial differences in the distribution of VEGF and VEGFR2 proteins in immature and mature teeth. Similar methodology and analysis was used by Artese et al. (11) and identified VEGF positivity in the blood vessels, the cytoplasm of fibroblasts, and inflammatory cells, as well as some odontoblasts. This may indicate that when there is injury to a healthy pulp VEGF may exert different angiogenic effects and several cell types are involved. The expression of VEGF and VEGFR2 in the apical region of immature teeth and distinct from blood vessels indicates the potential of the tissue to facilitate angiogenesis when stimulated (29). The apical papilla of immature teeth contains a unique stem cell niche and cells that are able to show an angiogenic response, including an up-regulation of VEGF receptor genes (6). Therefore, although the papilla is largely avascular, the presence of protein in this region means that the tissue might contribute to angiogenesis independent of vascularity.

While the importance of VEGF in angiogenesis following pulpal injury is becoming clearer, there is a limited understanding of the role VEGFR2 may have in this process (15,30). Until now, differences in protein expression between immature and mature teeth have not been identified. In contrast to the findings by Grando Mattuella et al. (15) who used immunohistochemistry to examine primary and permanent teeth with closed apices, we found that mature teeth showed variable VEGFR2 expression in the pulp. VEGFR2 was consistently observed in teeth with open apices, particularly in the apical papilla where it is available to bind to VEGF. These findings support the growing evidence around the functional importance of VEGFR2 in immature teeth for pulp healing, root development, and maturation. Further studies at a molecular level are warranted to investigate VEGF/VEGFR2 signaling in mounting an angiogenic response to inflammation.

# CONCLUSION

In conclusion, there were spatial differences in the expression of vascular and angiogenic (VEGF/VEGFR2) markers in healthy immature and mature permanent teeth. Immature permanent teeth had a greater vascularity and angiogenic potential than teeth with complete root development, but the coronal pulp of both showed the greatest MVD and angiogenic protein expression that may contribute to favourable healing observed following some pulp injuries. VEGF/VEGFR2 expression was evident throughout the dentine–pulp complex, within the dentine matrix, the pulp, and the apical papilla. Spatial differences in expression suggest variability in the angiogenic potential in different regions of the pulp, and this process may be independent of the vascular arrangement.

#### Disclosures

**Acknowledgments:** This study was supported by funding from the New Zealand Dental Research Foundation and the University of Otago Research Grant.

**Conflict of interest:** The authors declare that there is no conflict of interest regarding the publication of this paper.

**Ethics Committee Approval:** All procedures were in compliance with the Lower South Regional Ethics Committee, New Zealand (Project no.: LRS/08/06/028).

Peer-review: Externally peer-reviewed.

**Financial Disclosure:** This study was supported by funding received from the New Zealand Dental Research Foundation.

Authorship contributions: Concept – L.F.; Design – L.F., G.S., A.M.R., D.C.; Supervision – A.M.R., G.S., M.C.; Data collection &/or processing – L.F., D.C.; Analysis and/or interpretation – L.F., D.C., A.M.R.; Literature search – L.F.; Writing – L.F.; Critical Review – L.F., D.C., A.M.R., G.S., M.C.

#### REFERENCES

- 1. Ricucci D, Loghin S, Lin LM, Spångberg LS, Tay FR. Is hard tissue formation in the dental pulp after the death of the primary odontoblasts a regenerative or a reparative process? J Dent 2014; 42(9):1156–70. [CrossRef]
- Kim S. Microcirculation of the dental pulp in health and disease. J Endod 1985; 11(11):465–71. [CrossRef]
- Aguilar P, Linsuwanont P. Vital pulp therapy in vital permanent teeth with cariously exposed pulp: a systematic review. J Endod 2011; 37(5):581–7.
- Guo Y, Guo W, Chen J, Chen G, Tian W, Bai D. Are Hertwig's epithelial root sheath cells necessary for periodontal formation by dental folliclecells? Arch Oral Biol 2018; 94:1–9. [CrossRef]
- Huang GT, Sonoyama W, Liu Y, Liu H, Wang S, Shi S. The hidden treasure in apical papilla: the potential role in pulp/dentin regeneration and bioroot engineering. J Endod 2008; 34(6):645–51. [CrossRef]
- Sonoyama W, Liu Y, Yamaza T, Tuan RS, Wang S, Shi S, et al. Characterization of the apical papilla and its residing stem cells from human immature permanent teeth: a pilot study. J Endod 2008; 34(2):166–71. [CrossRef]
- 7. Bogen G, Kim JS, Bakland LK. Direct pulp capping with mineral trioxide

aggregate: an observational study. J Am Dent Assoc 2008; 139(3):305–15; quiz 305-15. [CrossRef]

- Andreasen FM, Zhijie Y, Thomsen BL. Relationship between pulp dimensions and development of pulp necrosis after luxation injuries in the permanent dentition. Endod Dent Traumatol 1986; 2(3):90–8. [CrossRef]
- 9. Folkman J, Shing Y. Angiogenesis. J Biol Chem 1992; 267(16):10931-4.
- Mathieu S, El-Battari A, Dejou J, About I. Role of injured endothelial cells in the recruitment of human pulp cells. Arch Oral Biol 2005; 50(2):109–13.
- 11. Artese L, Rubini C, Ferrero G, Fioroni M, Santinelli A, Piattelli A. Vascular endothelial growth factor (VEGF) expression in healthy and inflamed human dental pulps. J Endod 2002; 28(1):20–3. [CrossRef]
- Tran-Hung L, Laurent P, Camps J, About I. Quantification of angiogenic growth factors released by human dental cells after injury. Arch Oral Biol 2008; 53(1):9–13. [CrossRef]
- 13. Zhang R, Cooper PR, Smith G, Nör JE, Smith AJ. Angiogenic activity of dentin matrix components. J Endod 2011; 37(1):26–30. [CrossRef]
- Holmes K, Roberts OL, Thomas AM, Cross MJ. Vascular endothelial growth factor receptor-2: structure, function, intracellular signalling and therapeutic inhibition. Cell Signal 2007; 19(10):2003–12. [CrossRef]
- Grando Mattuella L, Poli de Figueiredo JA, Nör JE, de Araujo FB, Medeiros Fossati AC. Vascular endothelial growth factor receptor-2 expression in the pulp of human primary and young permanent teeth. J Endod 2007; 33(12):1408–12. [CrossRef]
- Janebodin K, Zeng Y, Buranaphatthana W, leronimakis N, Reyes M. VEGFR2-dependent angiogenic capacity of pericyte-like dental pulp stem cells. J Dent Res 2013; 92(6):524–31. [CrossRef]
- Vasconcelos MG, Alves PM, Vasconcelos RG, da Silveira ÉJD, Medeiros AMC, de Queiroz LMG. Expression of CD34 and CD105 as markers for angiogenesis in oral vascular malformations and pyogenic granulomas. Eur Arch Otorhinolaryngol 2011; 268(8):1213–1217. [CrossRef]
- Yuan K, Jin YT, Lin MT. The detection and comparison of angiogenesisassociated factors in pyogenic granuloma by immunohistochemistry. J Periodontol 2000; 71(5):701–9. [CrossRef]
- 19. KRAMER IR. The vascular architecture of the human dental pulp. Arch Oral Biol 1960; 2:177–89. [CrossRef]
- Trubiani O, Tripodi D, Delle Fratte T, Caputi S, Di Primio R. Human dental pulp vasculogenesis evaluated by CD34 antigen expression and morphological arrangement. J Dent Res 2003; 82(9):742–7. [CrossRef]
- Simon S, Perard M, Zanini M, Smith AJ, Charpentier E, Djole SX, et al. Should pulp chamber pulpotomy be seen as a permanent treatment? Some preliminary thoughts. Int Endod J 2013; 46(1):79–87. [CrossRef]
- 22. Asgary S, Hassanizadeh R, Torabzadeh H, Eghbal MJ. Treatment Outcomes of 4 Vital Pulp Therapies in Mature Molars. J Endod 2018; 44(4):529–535.
- Kundzina R, Stangvaltaite L, Eriksen HM, Kerosuo E. Capping carious exposures in adults: a randomized controlled trial investigating mineral trioxide aggregate versus calcium hydroxide. Int Endod J 2017; 50(10):924–932. [CrossRef]
- Gao X, Tay FR, Gutmann JL, Fan W, Xu T, Fan B. Micro-CT evaluation of apical delta morphologies in human teeth. Sci Rep 2016; 6:36501. [CrossRef]
- Andreasen JO, Borum MK, Jacobsen HL, Andreasen FM. Replantation of 400 avulsed permanent incisors. 2. Factors related to pulpal healing. Endod Dent Traumatol 1995; 11(2):59–68. [CrossRef]
- Iohara K, Zheng L, Ito M, Ishizaka R, Nakamura H, Into T, et al. Regeneration of dental pulp after pulpotomy by transplantation of CD31(-)/CD146(-) side population cells from a canine tooth. Regen Med 2009; 4(3):377–85.
- Bjørndal L, Fransson H, Bruun G, Markvart M, Kjældgaard M, Näsman P, et al. Randomized Clinical Trials on Deep Carious Lesions: 5-Year Follow-up. J Dent Res 2017; 96(7):747–753. [CrossRef]
- El Karim IA, Linden GJ, Irwin CR, Lundy FT. Neuropeptides regulate expression of angiogenic growth factors in human dental pulp fibroblasts. J Endod 2009; 35(6):829–33. [CrossRef]
- Bletsa A, Virtej A, Berggreen E. Vascular endothelial growth factors and receptors are up-regulated during development of apical periodontitis. J Endod 2012; 38(5):628–35. [CrossRef]
- Matsushita K, Motani R, Sakuta T, Yamaguchi N, Koga T, Matsuo K, et al. The role of vascular endothelial growth factor in human dental pulp cells: induction of chemotaxis, proliferation, and differentiation and activation of the AP-1-dependent signaling pathway. J Dent Res 2000; 79(8):1596–603.